



National Comprehensive
Cancer Network®

NCCN Clinical Practice Guidelines in Oncology (NCCN Guidelines®)

Poland Edition

Head and Neck Cancers

Version 2.2022 — November 3, 2022

NCCN Guidelines for Patients® available at www.nccn.org/patients

NCCN.org

Continue



***David G. Pfister, MD † P/Chair**
Memorial Sloan Kettering Cancer Center

***Sharon Spencer, MD §/Vice-Chair**
O'Neal Comprehensive Cancer Center at UAB

***Douglas Adkins, MD †**
Siteman Cancer Center at Barnes-Jewish Hospital and Washington University School of Medicine

Andrew C. Birkeland, MD §
UC Davis Comprehensive Cancer Center

***David M. Brizel, MD §**
Duke Cancer Institute

Paul M. Busse, MD, PhD §
Massachusetts General Hospital Cancer Center

***Jimmy J. Caudell, MD, PhD §w**
Moffitt Cancer Center

Anthony J. Cmelak, MD §
Vanderbilt-Ingram Cancer Center

***A. Dimitrios Colevas, MD †**
Stanford Cancer Institute

***David W. Eisele, MD ¶ §**
The Sidney Kimmel Comprehensive Cancer Center at Johns Hopkins

Robert L. Foote, MD §
Mayo Clinic Cancer Center

Thomas Galloway, MD §
Fox Chase Cancer Center

Jessica L. Geiger, MD †
Case Comprehensive Cancer Center/
University Hospitals Seidman Cancer Center
and Cleveland Clinic Taussig Cancer Institute

***Maura L. Gillison, MD, PhD †**
The University of Texas
MD Anderson Cancer Center

***Robert I. Haddad, MD †**
Dana-Farber/Brigham and Women's Cancer Center

Wesley L. Hicks, Jr., MD ¶
Roswell Park Cancer Institute

Ying J. Hitchcock, MD §
Huntsman Cancer Institute
at the University of Utah

***Antonio Jimeno, MD, PhD †**
University of Colorado Cancer Center

Debra Leizman, MD P
Case Comprehensive Cancer Center/
University Hospitals Seidman Cancer Center
and Cleveland Clinic Taussig Cancer Institute

***Ellie Maghami, MD ¶ §**
City of Hope
National Medical Center

Loren K. Mell, MD §
UC San Diego Moores Cancer Center

Bharat B. Mittal, MD §
Robert H. Lurie Comprehensive Cancer
Center of Northwestern University

Harlan A. Pinto, MD † P
Stanford Cancer Institute

***James W. Rocco, MD, PhD ¶**
The Ohio State University Comprehensive
Cancer Center - James Cancer Hospital
and Solove Research Institute

***Cristina P. Rodriguez, MD †**
Fred Hutchinson Cancer Research Center/
Seattle Cancer Care Alliance

Panayiotis S. Savvides, MD, PhD †
Mayo Clinic Cancer Center

David Schwartz, MD §
The University of Tennessee
Health Science Center

***Jatin P. Shah, MD, PhD ¶**
Memorial Sloan Kettering Cancer Center

David Sher, MD, MPH §
UT Southwestern Simmons
Comprehensive Cancer Center

Maie St. John, MD, PhD ¶
UCLA Jonsson
Comprehensive Cancer Center

Randal S. Weber, MD ¶
The University of Texas
MD Anderson Cancer Center

Gregory Weinstein, MD ¶
Abramson Cancer Center
at the University of Pennsylvania

***Frank Worden, MD †**
University of Michigan
Rogel Cancer Center

Justine Yang Bruce, MD †
University of Wisconsin
Carbone Cancer Center

***Sue S. Yom, MD, PhD §**
UCSF Helen Diller Family
Comprehensive Cancer Center

Weining Zhen, MD §
Fred & Pamela Buffett Cancer Center

NCCN
Jennifer Burns, BS
Susan Darlow, PhD

P Internal medicine
† Medical oncology
§ Otolaryngology
§ Radiation oncology
¶ Surgery/Surgical oncology
* Discussion Writing Committee Member

Continue

**POLAND COMMITTEE MEMBERS**

Prof. Andrzej Kawecki, MD, PhD/Chair † §
Maria Skłodowska-Curie National Research
Institute of Oncology, Warsaw

Monika Durzyńska, MD ≠
Maria Skłodowska-Curie National Research
Institute of Oncology, Warsaw

Wojciech Golusiński, MD, PhD ¶
Poznan University of Medical Sciences; The
Greater Poland Cancer Center

Dorota Kiprian, MD §
Maria Skłodowska-Curie National Research
Institute of Oncology, Warsaw

Katarzyna Kozak, MD †
Maria Skłodowska-Curie National Research
Institute of Oncology, Warsaw

Romuald Krajewski, MD, PhD ¶
Maria Skłodowska-Curie National Research
Institute of Oncology, Warsaw

Dorota Księżniak-Baran, MD §
Maria Skłodowska-Curie National Research
Institute of Oncology, Gliwice

Sławomir Marszałek, D.P.T., PhD ¶
Marcinkowski University of Medical Sciences
Poznań

Prof. Włodzimierz Olszewski, MD, PhD ≠
The Maria Skłodowska-Curie
National Research Institute of Oncology

Ewa Osuch-Wójcikiewicz, MD, PhD ¶
Medical University of Warsaw

Piotr Rutkowski, MD, PhD † ¶
Maria Skłodowska-Curie National Research
Institute of Oncology, Warsaw

Tomasz Rutkowski MD, PhD † §
Maria Skłodowska-Curie National Research
Institute of Oncology, Gliwice

Prof. Krzysztof Skłodowski MD, PhD §
Maria Skłodowska-Curie National Research
Institute of Oncology, Gliwice

Bartosz Spławski, MD †
Maria Skłodowska-Curie National Research
Institute of Oncology, Warsaw

Agnieszka Trojanowska, MD, PhD † φ
Medical University in Lublin

Andrzej Wygoda, MD, PhD † §
Maria Skłodowska-Curie National Research
Institute of Oncology, Gliwice

Jakub Zwoliński, MD ¶
Maria Skłodowska-Curie National Research
Institute of Oncology, Warsaw

**ALLIANCE FOR INNOVATION (AFI)-
POLISH AMERICAN FOUNDATION**

George Handy

Michael Czekajlo, MD

Marcin Hańczaruk, MD

NCCN

Sharon Spencer, MD §
O'Neal Comprehensive Cancer Center at UAB

Frank Worden, MD †
University of Michigan Rogel Cancer Center

φ Diagnostic/Interventional radiology
† Medical oncology
≠ Pathology
¶ Physiotherapist
§ Radiation oncology/Radiotherapy
¶ Surgery/Surgical oncology

Continue



[NCCN Head and Neck Cancers Panel Members](#)

[Poland Committee Members](#)

[NCCN Guidelines: Poland Edition Definitions \(DEF-1\)](#)

[Multidisciplinary Team and Support Services \(TEAM-1\)](#)

[Cancer of the Oral Cavity \(Including Mucosal Lip\) \(OR-1\)](#)

[Cancer of the Oropharynx \(ORPH-1\)](#)

- [p16-negative \(ORPH-2\)](#)

- [p16 \(HPV\)-positive \(ORPHPV-1\)](#)

[Cancer of the Hypopharynx \(HYPO-1\)](#)

[Cancer of the Nasopharynx \(NASO-1\)](#)

- [Systemic Therapy for Nasopharyngeal Cancers \(NASO-B\)](#)

[Cancer of the Glottic Larynx \(GLOT-1\)](#)

[Cancer of the Supraglottic Larynx \(SUPRA-1\)](#)

[Ethmoid Sinus Tumors \(ETHM-1\)](#)

[Maxillary Sinus Tumors \(MAXI-1\)](#)

[Very Advanced Head and Neck Cancer \(ADV-1\)](#)

[Recurrent/Persistent Very Advanced Head and Neck Cancer \(ADV-3\)](#)

[Occult Primary \(OCC-1\)](#)

[Salivary Gland Tumors \(SALI-1\)](#)

- [Systemic Therapy for Salivary Gland Tumors \(SALI-B\)](#)

[Mucosal Melanoma \(MM-1\)](#)

[Follow-up Recommendations \(FOLL-A\)](#)

[Principles of Imaging \(IMG-A\)](#)

[Principles of Surgery \(SURG-A\)](#)

[Principles of Radiation Techniques \(RAD-A\)](#)

[Principles of Systemic Therapy For Non-Nasopharyngeal Cancers \(SYST-A\)](#)

[Principles of Nutrition: Management and Supportive Care \(NUTR-A\)](#)

[Principles of Oral/Dental Evaluation and Management \(DENT-A\)](#)

[Staging \(ST-1\)](#)

Clinical Trials: NCCN believes that the best management for any patient with cancer is in a clinical trial. Participation in clinical trials is especially encouraged.

Find an NCCN Member Institution:
<https://www.nccn.org/home/member-institutions>.

NCCN Categories of Evidence and Consensus: All recommendations are category 2A unless otherwise indicated.

See [NCCN Categories of Evidence and Consensus](#).

NCCN Categories of Preference: All recommendations are considered appropriate.

See [NCCN Categories of Preference](#).

[See International Adaptations Table of Contents for other NCCN Guidelines: Poland Edition.](#)

Most recent version of the NCCN Guidelines is available at www.NCCN.org.

The NCCN Guidelines® are a statement of evidence and consensus of the authors regarding their views of currently accepted approaches to treatment. Any clinician seeking to apply or consult the NCCN Guidelines is expected to use independent medical judgment in the context of individual clinical circumstances to determine any patient's care or treatment. The National Comprehensive Cancer Network® (NCCN®) makes no representations or warranties of any kind regarding their content, use or application and disclaims any responsibility for their application or use in any way. The NCCN Guidelines are copyrighted by National Comprehensive Cancer Network®. All rights reserved. The NCCN Guidelines and the illustrations herein may not be reproduced in any form without the express written permission of NCCN. ©2022.



NCCN GUIDELINES: POLAND EDITION — DEFINITIONS

THE NCCN GUIDELINES: POLAND EDITION IS REPRESENTED AS FOLLOWS:
Black Text: Recommendations that are applicable for the specific country/region
<i>Italicized Blue Text:</i> Regional modifications that are appropriate/feasible in the specific country/region
Gray Text with Strikethrough : Recommendations that are not feasible or available in the specific country/region at this time

Note: Drugs and biologics included in the NCCN Guidelines® are approved by the United States Food and Drug Administration (FDA). Alternate agents based on the local regulations and availability may be substituted provided evidence supports their efficacy and safety. Generic drugs should be used only when studies have proven bioequivalence and the drugs have met the same standards for identity, strength, purity, and quality as the innovator drugs. The WHO Model Lists of Essential Medicines can be found here: <http://www.who.int/medicines/publications/essentialmedicines/en/>.



MULTIDISCIPLINARY TEAM

The management of patients with head and neck cancers is complex. All patients need access to the full range of support services and specialists with expertise in the management of patients with head and neck cancer for optimal treatment and follow-up. Outcomes are improved when patients with head and neck cancers are treated in high-volume centers.

- Head and neck surgery
- Radiation oncology
- Medical oncology
- Plastic and reconstructive surgery
- Specialized nursing care
- Dentistry/prostodontics
- Physical medicine and rehabilitation (including therapy for lymphedema of the neck)
- Speech and swallowing therapy
- Clinical social work
- Clinical nutrition
- Pathology (including cytopathology)
- Diagnostic and interventional radiology
- Adjunctive services
 - ▶ Neurosurgery
 - ▶ Ophthalmology
 - ▶ Psychiatry
 - ▶ Addiction services
 - ▶ Audiology
 - ▶ Palliative care

SUPPORT SERVICES

Follow-up should be performed by a physician and other health care professionals with expertise in the management and prevention of treatment sequelae. It should include a comprehensive head and neck exam. The management of head and neck cancer patients may involve the following:

- General medical care
- Pain and symptom management
([See NCCN Guidelines for Adult Cancer Pain](#))
- Nutritional support
 - ▶ Enteral feeding
 - ▶ Oral nutrition
- Dental care for RT effects
- Xerostomia management
- Smoking and alcohol cessation
([See NCCN Guidelines for Smoking Cessation](#))
- Speech and swallowing therapy
- Audiology
- Tracheotomy care
- Wound management
- Depression assessment and management
([See NCCN Guidelines for Distress Management](#))
- Social work and case management
- Care coordination
- Supportive care
([See NCCN Guidelines for Palliative Care](#))
- *Psycho-oncology where available*

Buccal mucosa, floor of mouth, anterior tongue, alveolar ridge, retromolar trigone, hard palate^a

WORKUP

- H&P^{b,c} including a complete head and neck exam; mirror and fiberoptic examination as clinically indicated
- Biopsy^d
- **CT with contrast and/or MRI with contrast of primary and neck**
- As clinically indicated:
 - ▶ Chest CT (with or without contrast)^e
 - ▶ ~~CT with contrast and/or MRI with contrast of primary and neck~~
 - ▶ Consider FDG PET/CT^{e,f}
 - ▶ Examination under anesthesia (EUA) with endoscopy
 - ▶ Preanesthesia studies
 - ▶ Dental/prosthetic evaluation,^g including Panorex or dental CT without contrast^e
 - ▶ Nutrition, speech and swallowing evaluation/therapy^h
 - ▶ Smoking cessation counseling^b
 - ▶ Fertility/reproductive counselingⁱ
 - ▶ **Physiotherapy: range of movement**
- Multidisciplinary consultation* as indicated

CLINICAL STAGING



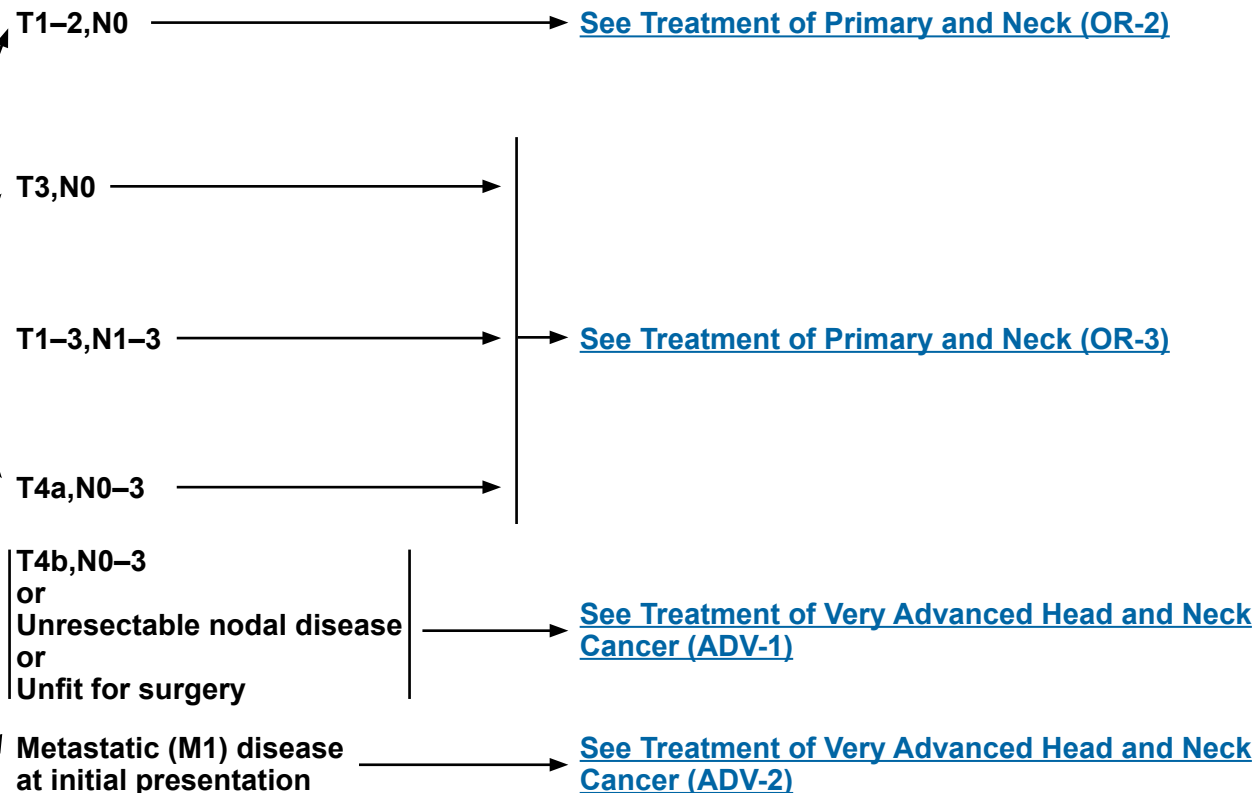

* In Poland, multidisciplinary consultation is required for all oncological patients by the National Health Fund.

^a Cutaneous squamous cell carcinoma of the vermilion lip is not included in this guideline. [See NCCN Guidelines for Squamous Cell Skin Cancer.](#)

^b H&P should include documentation and quantification (pack years smoked) of tobacco use history. All current smokers should be advised to quit smoking, and former smokers should be advised to remain abstinent from smoking. For additional cessation support, refer to the Patient/Provider Smoking Cessation Resources in the [NCCN Guidelines for Smoking Cessation.](#)

^c Screen for depression ([See NCCN Guidelines for Distress Management.](#))

^d Image-guided (US or CT) needle biopsy of cystic neck nodes may offer better diagnostic yield than fine-needle aspiration (FNA) by palpation alone for initial diagnosis in this setting.

^e [See Principles of Imaging \(IMG-A\).](#)

^f [See Discussion.](#)

^g [See Principles of Dental Evaluation and Management \(DENT-A\).](#)

^h [See Principles of Nutrition: Management and Supportive Care \(NUTR-A\).](#)

ⁱ See fertility and reproductive endocrine considerations in the [NCCN Guidelines for Adolescent and Young Adult \(AYA\) Oncology.](#)

Note: This is the NCCN Guidelines: Poland Edition. For definitions, see page DEF-1.

Note: All recommendations are category 2A unless otherwise indicated.

Clinical Trials: NCCN believes that the best management of any patient with cancer is in a clinical trial. Participation in clinical trials is especially encouraged.



NCCN Guidelines Version 2.2022: Poland Edition

Cancer of the Oral Cavity (Including Mucosal Lip)

Buccal mucosa, floor of mouth, anterior tongue, alveolar ridge, retromolar trigone, hard palate^a



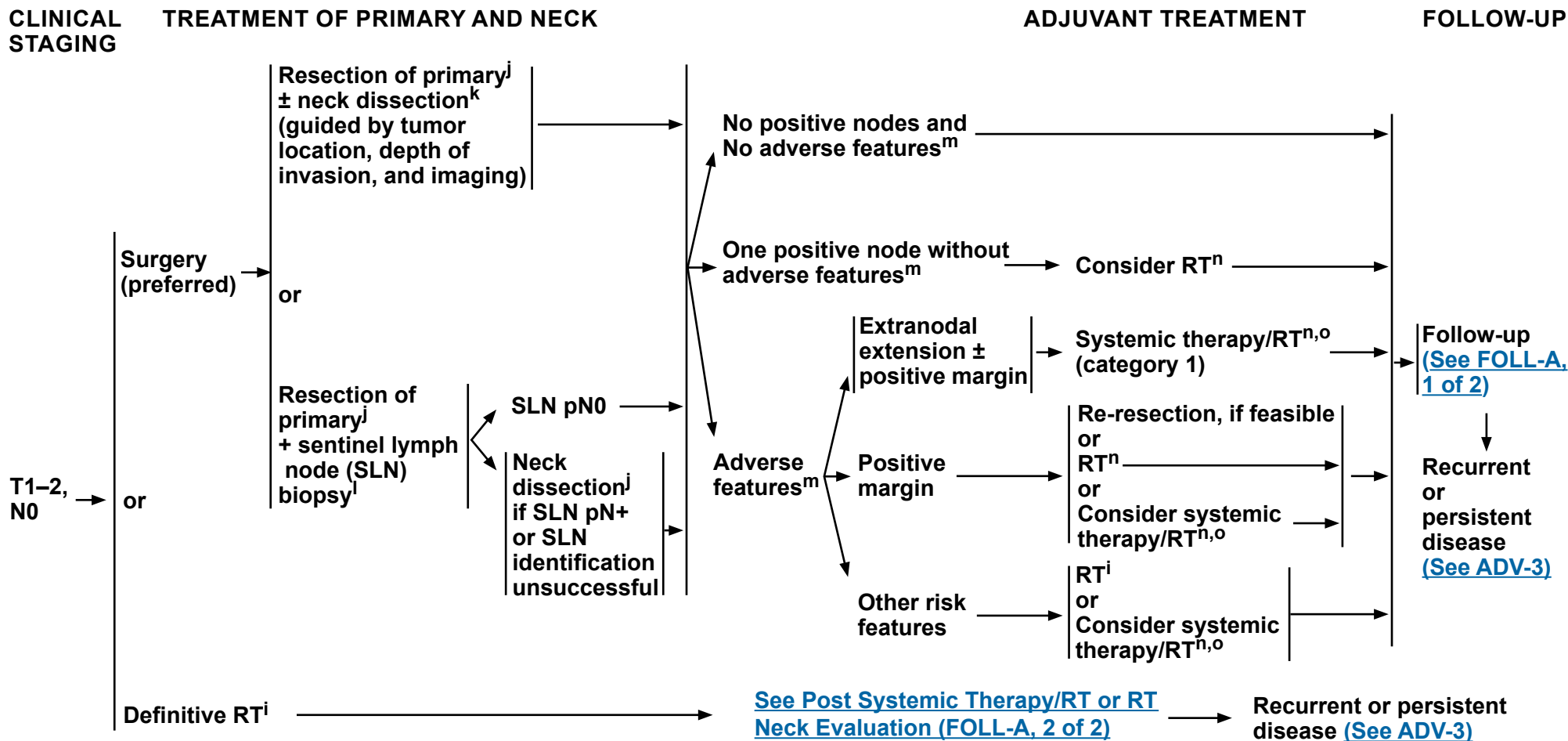

^a Cutaneous squamous cell carcinoma of the vermilion lip is not included in this guideline. [See NCCN Guidelines for Squamous Cell Skin Cancer.](#)

^j [See Principles of Surgery \(SURG-A\).](#)

^k Neck dissection is generally not indicated for T1-3,N0 mucosal lip.

^l Data are limited on the efficacy of SLN biopsy for oral cavity cancers. [See Sentinel Lymph Node Biopsy in Principles of Surgery \(SURG-A, 7 of 8\).](#)

^m Adverse features: extranodal extension, positive margins, close margins, pT3 or pT4 primary, pN2 or pN3 nodal disease, nodal disease in levels IV or V, perineural invasion, vascular invasion, lymphatic invasion ([See Discussion](#)).

ⁿ [See Principles of Radiation Therapy \(OR-A\).](#)

^o [See Principles of Systemic Therapy for Non-Nasopharyngeal Cancers \(SYST-A\).](#)

Note: This is the NCCN Guidelines: Poland Edition. For definitions, see page DEF-1.

Note: All recommendations are category 2A unless otherwise indicated.

Clinical Trials: NCCN believes that the best management of any patient with cancer is in a clinical trial. Participation in clinical trials is especially encouraged.



NCCN Guidelines Version 2.2022: Poland Edition

Cancer of the Oral Cavity (Including Mucosal Lip)

Buccal mucosa, floor of mouth, anterior tongue, alveolar ridge, retromolar trigone, hard palate^a



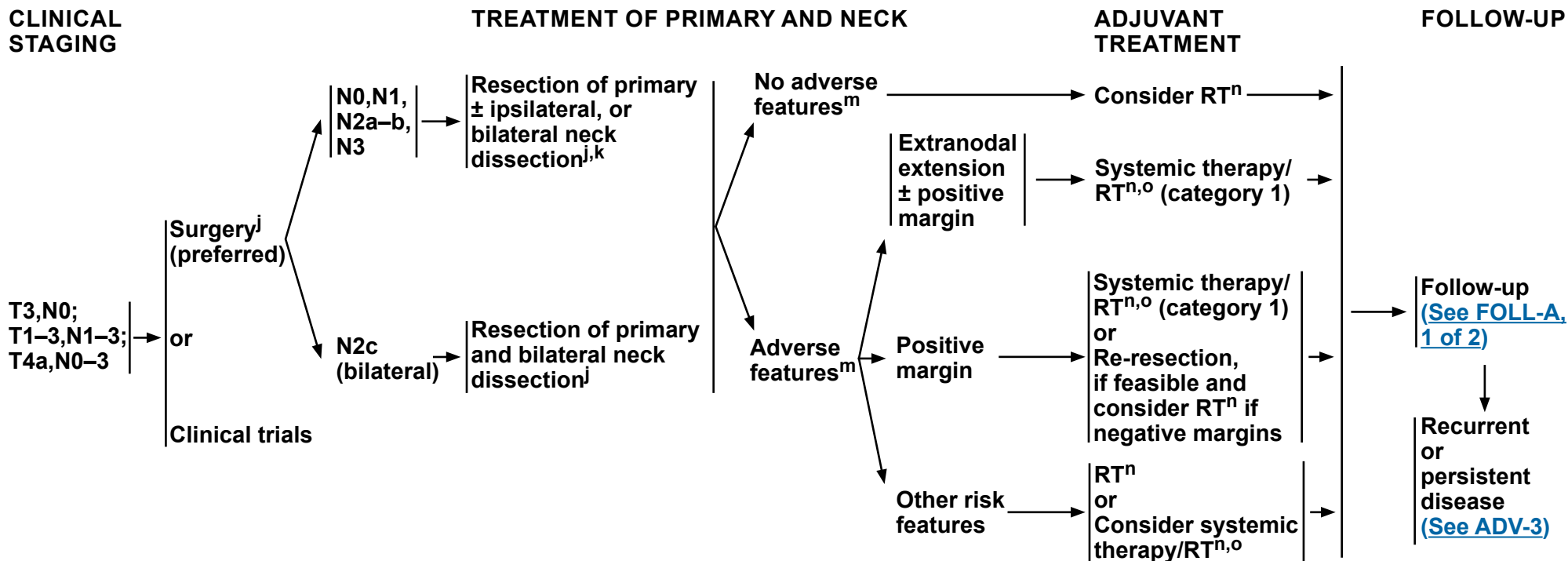

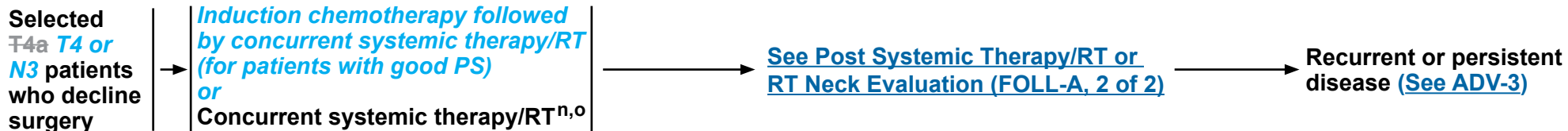

^a Cutaneous squamous cell carcinoma of the vermilion lip is not included in this guideline. See [NCCN Guidelines for Squamous Cell Skin Cancer](#).

^j See [Principles of Surgery \(SURG-A\)](#).

^k Neck dissection is generally not indicated for T1-3,N0 mucosal lip.

^m Adverse features: extranodal extension, positive margins, close margins, pT3 or pT4 primary, pN2 or pN3 nodal disease, nodal disease in levels IV or V, perineural invasion, vascular invasion, lymphatic invasion (See [Discussion](#)).

ⁿ See [Principles of Radiation Therapy \(OR-A\)](#).

^o See [Principles of Systemic Therapy for Non-Nasopharyngeal Cancers \(SYST-A\)](#).

Note: This is the NCCN Guidelines: Poland Edition. For definitions, see page DEF-1.

Note: All recommendations are category 2A unless otherwise indicated.

Clinical Trials: NCCN believes that the best management of any patient with cancer is in a clinical trial. Participation in clinical trials is especially encouraged.

**PRINCIPLES OF RADIATION THERAPY¹****DEFINITIVE:**

- RT Alone**
- **PTV**
 - ▶ **High risk: Primary tumor and involved lymph nodes [this includes possible local subclinical infiltration at the primary site and at the high-risk level lymph node(s)]:**
 - ◊ **Fractionation:**
 - 66 Gy (2.2 Gy/fraction) to 70 Gy (2.0 Gy/fraction); daily Monday–Friday in 6–7 weeks²
 - Concomitant boost accelerated RT:
 - 72 Gy/6 weeks (1.8 Gy/fraction, large field; 1.5 Gy boost as second daily fraction during last 12 treatment days)
 - 66–70 Gy (2.0 Gy/fraction; 6 fractions/wk accelerated)
 - Hyperfractionation: 81.6 Gy/7 weeks (1.2 Gy/fraction, twice daily)
 - ▶ **Low to intermediate risk: Sites of suspected subclinical spread**
 - ◊ ~~44–50 Gy (2.0 Gy/fraction) to 54–63 Gy (1.6–1.8~~ **1.7–2.0 Gy/fraction)**³
 - **Brachytherapy**
 - ▶ **Interstitial brachytherapy is considered for selected cases.**^{4,5}
 - ◊ **Low dose-rate (LDR) brachytherapy (0.4–0.5 Gy/h):**
 - Consider LDR boost 20–35 Gy if combined with 50 Gy external beam RT (EBRT) or 60–70 Gy over several days if using LDR as sole therapy.
 - ◊ **High dose-rate (HDR) brachytherapy:**
 - Consider HDR boost 21 Gy at 3 Gy/fraction if combined with 40–50 Gy EBRT or 45–60 Gy at 3–6 Gy/fraction if using HDR as sole therapy.

For unresectable disease, [see ADV-1](#).

Either IMRT or 3D conformal RT (3D-CRT) is recommended.

¹ See [Principles of Radiation Techniques \(RAD-A\)](#) and [Discussion](#).

² For doses >70 Gy, some clinicians feel that the fractionation should be slightly modified (eg, <2.0 Gy/fraction for at least some of the treatment) to minimize toxicity. An additional 2–3 doses can be added depending on clinical circumstances.

³ Suggest 44–50 Gy in 3D-CRT and sequentially planned intensity-modulated RT (IMRT) or 54–63 Gy with IMRT dose painting technique (dependent on dose per fraction).

⁴ Brachytherapy should be performed at centers where there is expertise in this modality. (Nag S, Cano ER, Demanes DJ, et al. The American Brachytherapy Society recommendations for high-dose-rate brachytherapy for head-neck carcinomas. *Int J Radiat Oncol Biol Phys* 2001;50:1190-1198; and Mazeron JJ, Ardiet JM, Hale-Meder C, et al. GEC-ESTRO recommendations for brachytherapy for head and neck squamous cell carcinomas. *Radiother Oncol* 2009;91:150-156.)

⁵ The interval between EBRT and brachytherapy should be as short as possible (1–2 weeks) depending on recovery from acute toxicity. The interval between HDR fractions should be at least 6 hours.

Note: This is the NCCN Guidelines: Poland Edition. For definitions, see page [DEF-1](#).

Note: All recommendations are category 2A unless otherwise indicated.

Clinical Trials: NCCN believes that the best management of any patient with cancer is in a clinical trial. Participation in clinical trials is especially encouraged.





PRINCIPLES OF RADIATION THERAPY¹

POSTOPERATIVE:

RT or Concurrent Systemic Therapy/RT⁶⁻¹⁰

- Preferred interval between resection and postoperative RT is ≤6 weeks.
- PTV
 - ▶ High risk: Adverse features such as positive margins (see footnote 1 on [OR-3](#))
 - ◊ 60–66 Gy (2.0 Gy/fraction); daily Monday–Friday in 6–6.5 weeks
 - ▶ Low to intermediate risk: Sites of suspected subclinical spread
 - ◊ ~~44–50 Gy (2.0 Gy/fraction)~~ to 54–63 Gy (1.6–1.8 **1.7–2.0** Gy/fraction)³

Either IMRT or 3D-CRT is recommended.

For T1–T2 simple lip lesions, treat with postoperative RT as per non-melanoma skin cancers.

- [See NCCN Guidelines for Basal Cell Skin Cancer](#)
- [See NCCN Guidelines for Squamous Cell Skin Cancer](#)

¹ [See Principles of Radiation Techniques \(RAD-A\)](#) and [Discussion](#).

³ Suggest 44–50 Gy in 3D-CRT and sequentially planned IMRT or 54–63 Gy with IMRT dose painting technique (dependent on dose per fraction).

⁶ [See Principles of Systemic Therapy for Non-Nasopharyngeal Cancers \(SYST-A\)](#).

⁷ Bernier J, Dommange C, Ozsahin M, et al. Postoperative irradiation with or without concomitant chemotherapy for locally advanced head and neck cancer. *N Engl J Med* 2004;350:1945-1952.

⁸ Cooper JS, Pajak TF, Forastiere AA, et al. Postoperative concurrent radiotherapy and chemotherapy for high-risk squamous-cell carcinoma of the head and neck. *N Engl J Med* 2004;350:1937-1944.

⁹ Bernier J, Cooper JS, Pajak TF, et al. Defining risk levels in locally advanced head and neck cancers: A comparative analysis of concurrent postoperative radiation plus chemotherapy trials of the EORTC (#22931) and RTOG (#9501). *Head Neck* 2005;27:843-850.

¹⁰ Cooper JS, Zhang Q, Pajak TF, et al. Long-term follow-up of the RTOG 9501/intergroup phase III trial: postoperative concurrent radiation therapy and chemotherapy in high-risk squamous cell carcinoma of the head and neck. *Int J Radiat Oncol Biol Phys* 2012;84:1198-1205.

Note: This is the NCCN Guidelines: Poland Edition. For definitions, see page [DEF-1](#).

Note: All recommendations are category 2A unless otherwise indicated.

Clinical Trials: NCCN believes that the best management of any patient with cancer is in a clinical trial. Participation in clinical trials is especially encouraged.



Base of Tongue/Tonsil/Posterior Pharyngeal Wall/Soft Palate WORKUP

- Tumor human papillomavirus (HPV) testing by p16 immunohistochemistry (IHC) required^a
- H&P^{b,c} including a complete head and neck exam; mirror and fiberoptic examination as clinically indicated
- Biopsy of primary site or ~~fine-needle aspiration (FNA)~~ of the neck^d
- CT with contrast and/or MRI with contrast of primary and neck^e
- As clinically indicated:
 - ▶ EUA with endoscopy^f
 - ▶ Preanesthesia studies
 - ▶ FDG PET/CT^e
 - ▶ Chest CT^e (with or without contrast)
 - ▶ Dental evaluation^g including Panorex
 - ▶ Nutrition, speech and swallowing evaluation/therapy, and audiogram^h
 - ▶ Smoking cessation counseling^b
 - ▶ Fertility/reproductive counselingⁱ

Multidisciplinary consultation* as clinically indicated



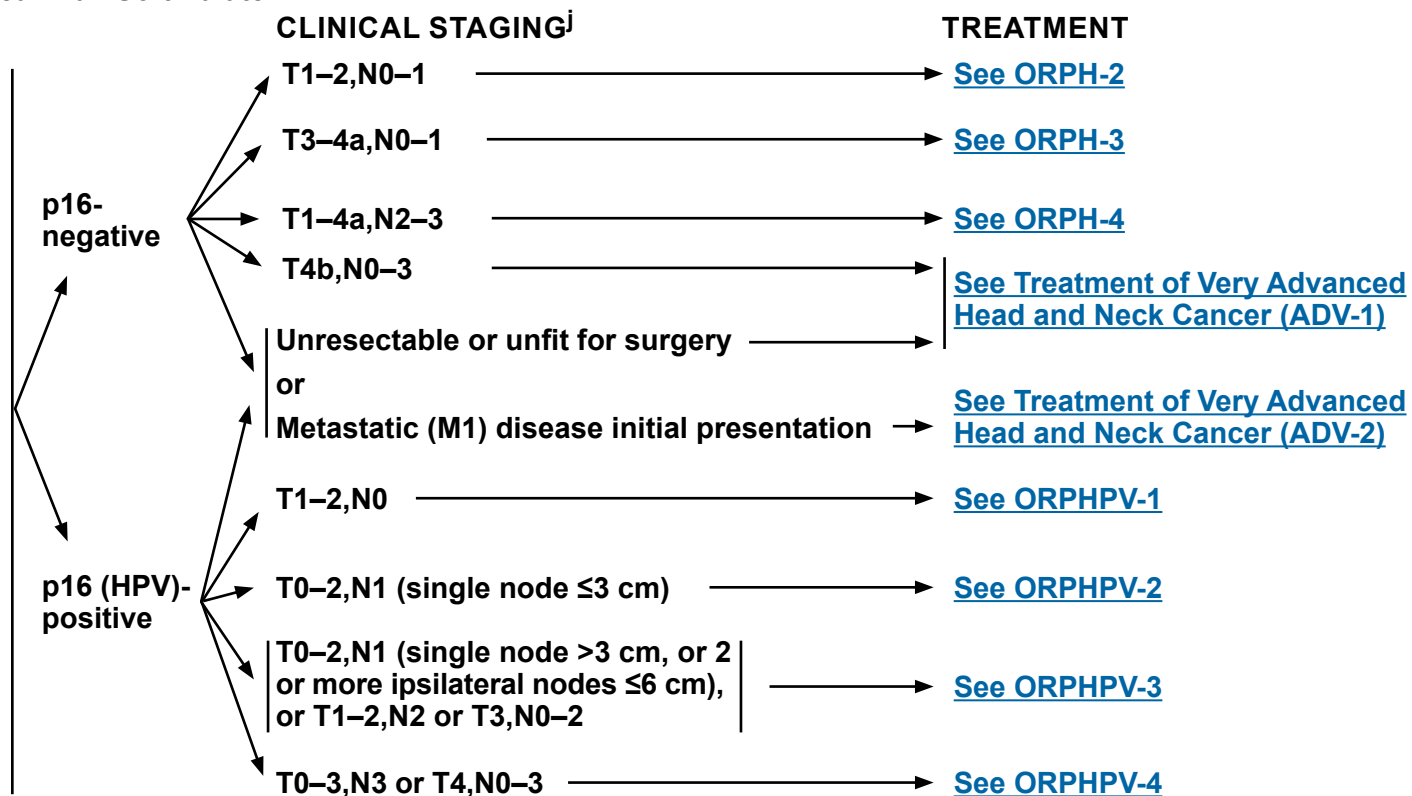

* In Poland, multidisciplinary consultation is required for all oncological patients by the National Health Fund.

^a See Principles of p16 Testing for HPV-Mediated Oropharyngeal Cancer ([ORPH-B](#)).

^b H&P should include documentation and quantification (pack years smoked) of tobacco use history. All current smokers should be advised to quit smoking, and former smokers should be advised to remain abstinent from smoking. For additional cessation support, refer to the Patient/Provider Smoking Cessation Resources in the [NCCN Guidelines for Smoking Cessation](#).

^c Screen for depression ([See NCCN Guidelines for Distress Management](#)).

^d Image-guided (US or CT) needle biopsy of cystic neck nodes may offer better diagnostic yield than FNA by palpation alone for initial diagnosis in this setting. [Before treatment, tissue biopsy should be obtained.](#)

^e [See Principles of Imaging \(IMG-A\).](#)

^f Prior to treatment, EUA with biopsy confirmation of the oropharyngeal primary site is recommended for patients presenting with a p16+ cervical lymph node. [See Principles of Surgical Management \(SURG-A\).](#)

^g [See Principles of Dental Evaluation and Management \(DENT-A\).](#)

^h [See Principles of Nutrition: Management and Supportive Care \(NUTR-A\).](#)

ⁱ See fertility and reproductive endocrine considerations in the [NCCN Guidelines for Adolescent and Young Adult \(AYA\) Oncology](#).

^j The clinical staging definitions take into consideration the new AJCC 8th edition staging for oropharynx cancer ([see ST-4](#) for p16-, and [see ST-7](#) for p16+) while referencing the staging criteria previously used in clinical trials on the management of oropharynx cancer.

Note: This is the NCCN Guidelines: Poland Edition. For definitions, see page [DEF-1](#).

Note: All recommendations are category 2A unless otherwise indicated.

Clinical Trials: NCCN believes that the best management of any patient with cancer is in a clinical trial. Participation in clinical trials is especially encouraged.



NCCN Guidelines Version 2.2022: Poland Edition

Cancer of the Oropharynx (p16-negative)

Base of Tongue/Tonsil/Posterior Pharyngeal Wall/Soft Palate



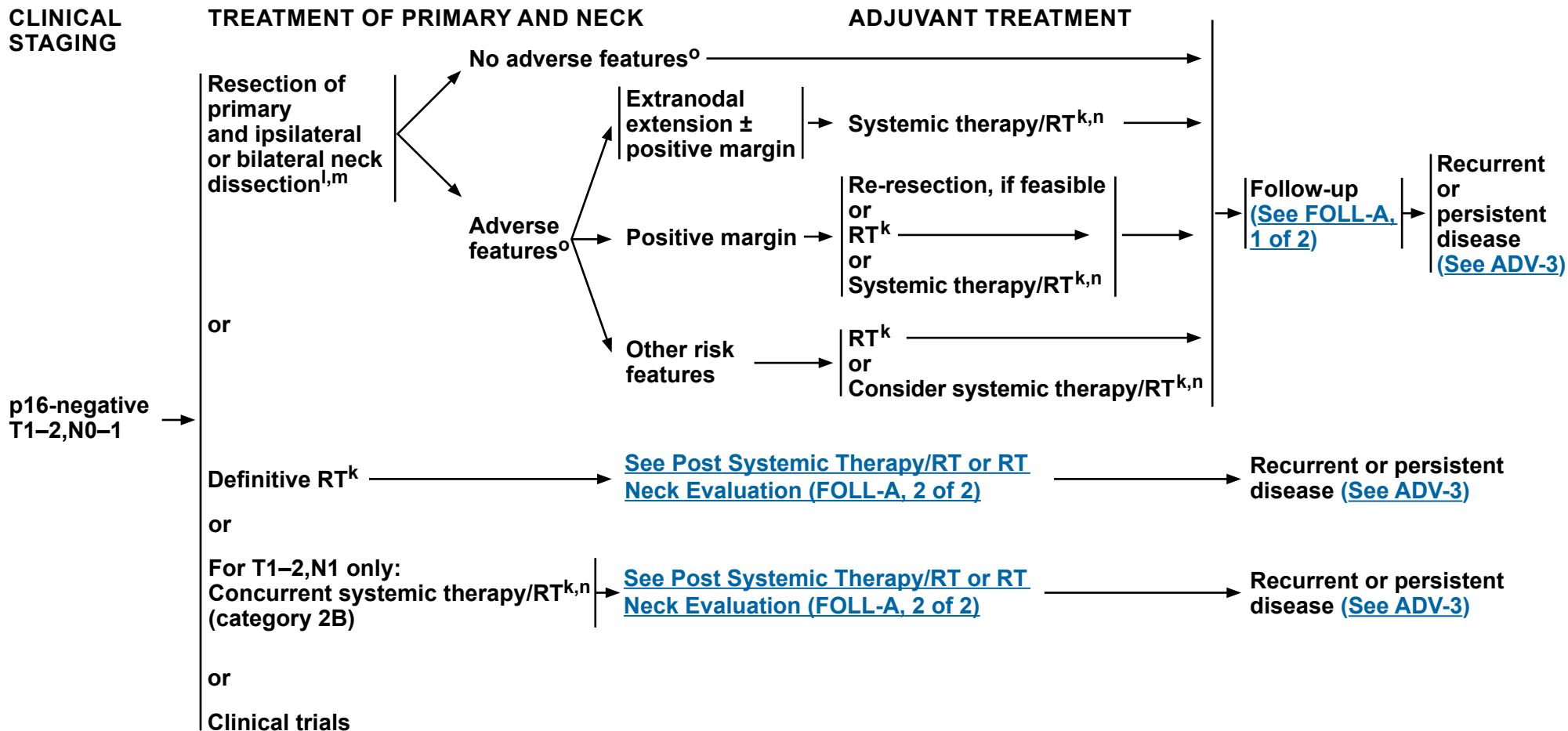

^k See Principles of Radiation Therapy (ORPH-A).

^l See Principles of Surgery (SURG-A).

^m Tumors in the base of tongue, posterior pharyngeal wall, and soft palate require consideration of bilateral neck treatment as do tumors of the tonsil invading the tongue base.

ⁿ See Principles of Systemic Therapy for Non-Nasopharyngeal Cancers (SYST-A).

^o Adverse features: extranodal extension, positive margins, close margins, pT3 or pT4 primary, pN2 or pN3 nodal disease, nodal disease in levels IV or V, perineural invasion, vascular invasion, lymphatic invasion (See Discussion).

Note: This is the NCCN Guidelines: Poland Edition. For definitions, see page DEF-1.

Note: All recommendations are category 2A unless otherwise indicated.

Clinical Trials: NCCN believes that the best management of any patient with cancer is in a clinical trial. Participation in clinical trials is especially encouraged.



NCCN Guidelines Version 2.2022: Poland Edition

Cancer of the Oropharynx (p16-negative)

Base of Tongue/Tonsil/Posterior Pharyngeal Wall/Soft Palate



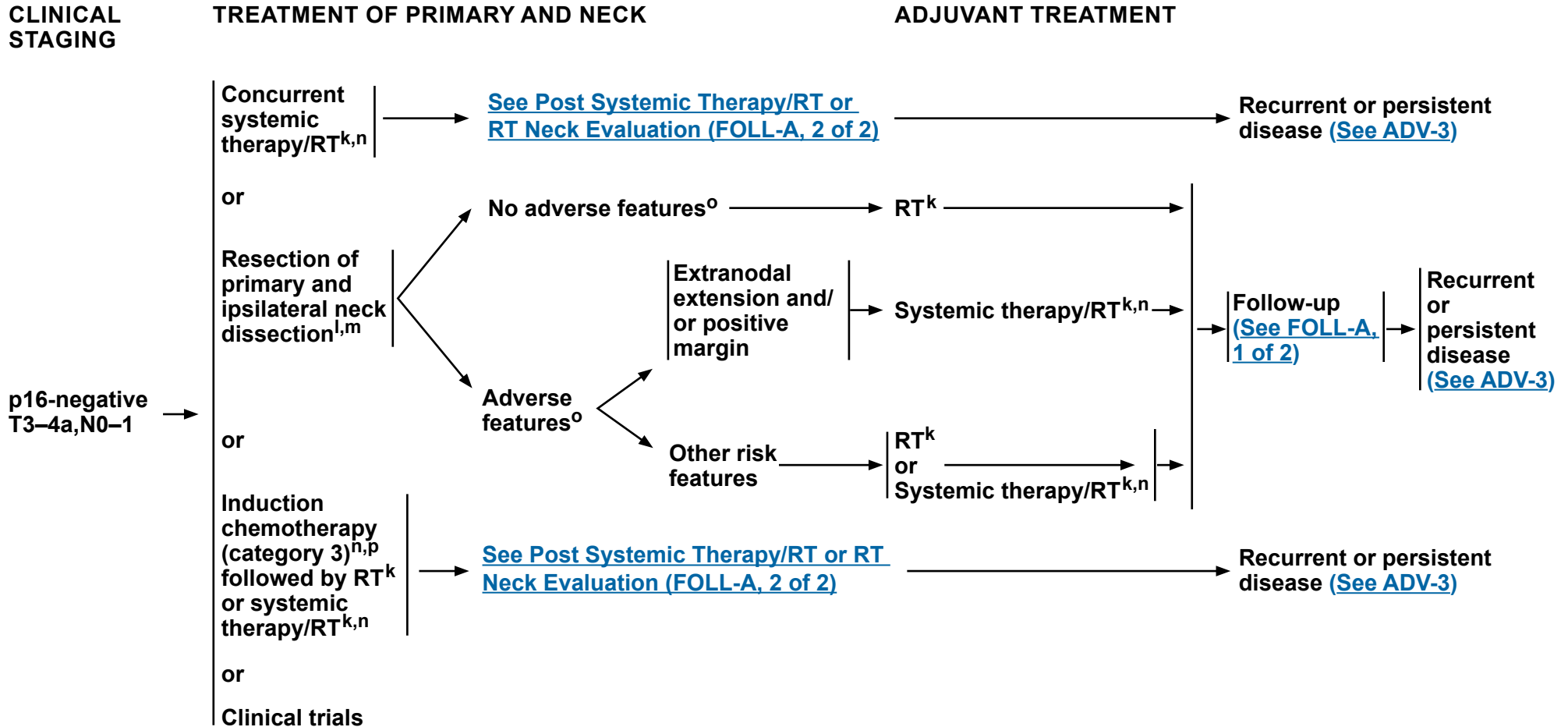

^k See Principles of Radiation Therapy (ORPH-A).

^l See Principles of Surgery (SURG-A).

^m Tumors in the base of tongue, posterior pharyngeal wall, and soft palate require consideration of bilateral neck treatment as do tumors of the tonsil invading the tongue base.

ⁿ See Principles of Systemic Therapy for Non-Nasopharyngeal Cancers (SYST-A).

^o Adverse features: extranodal extension, positive margins, close margins, pT3 or pT4 primary, pN2 or pN3 nodal disease, nodal disease in levels IV or V, perineural invasion, vascular invasion, lymphatic invasion (See Discussion).

^p See Discussion on induction chemotherapy.

Note: This is the NCCN Guidelines: Poland Edition. For definitions, see page DEF-1.

Note: All recommendations are category 2A unless otherwise indicated.

Clinical Trials: NCCN believes that the best management of any patient with cancer is in a clinical trial. Participation in clinical trials is especially encouraged.



NCCN Guidelines Version 2.2022: Poland Edition

Cancer of the Oropharynx (p16-negative)

Base of Tongue/Tonsil/Posterior Pharyngeal Wall/Soft Palate



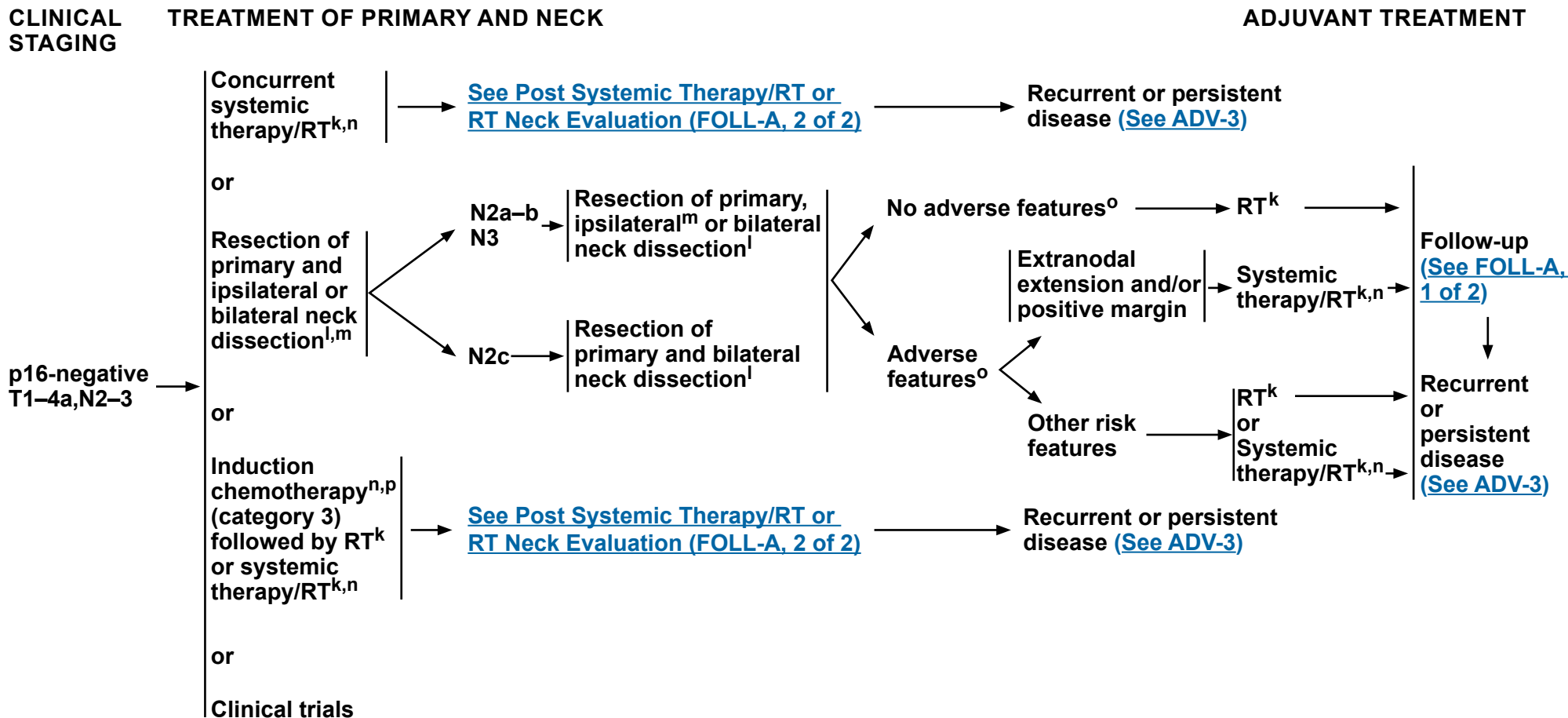

^k See Principles of Radiation Therapy (ORPH-A).

^l See Principles of Surgery (SURG-A).

^m Tumors in the base of tongue, posterior pharyngeal wall, and soft palate require consideration of bilateral neck treatment as do tumors of the tonsil invading the tongue base.

ⁿ See Principles of Systemic Therapy for Non-Nasopharyngeal Cancers (SYST-A).

^o Adverse features: extranodal extension, positive margins, close margins, pT3 or pT4 primary, pN2 or pN3 nodal disease, nodal disease in levels IV or V, perineural invasion, vascular invasion, lymphatic invasion ([See Discussion](#)).

^p See Discussion on induction chemotherapy.

Note: This is the NCCN Guidelines: Poland Edition. For definitions, see page DEF-1.

Note: All recommendations are category 2A unless otherwise indicated.

Clinical Trials: NCCN believes that the best management of any patient with cancer is in a clinical trial. Participation in clinical trials is especially encouraged.



NCCN Guidelines Version 2.2022: Poland Edition

Cancer of the Oropharynx (p16 [HPV]-positive)



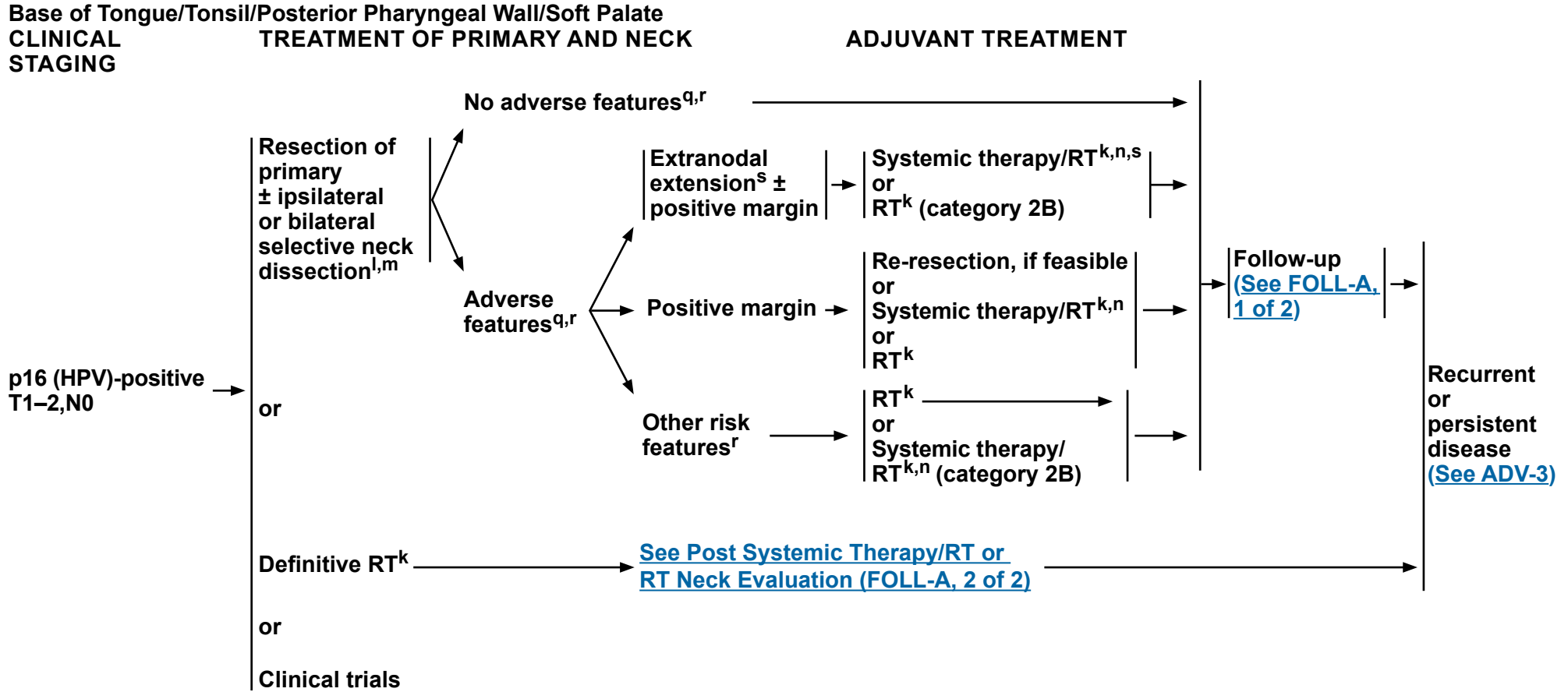

^k See Principles of Radiation Therapy (ORPH-A).

^l See Principles of Surgery (SURG-A).

^m Tumors in the base of tongue, posterior pharyngeal wall, and soft palate require consideration of bilateral neck treatment as do tumors of the tonsil invading the tongue base.

ⁿ See Principles of Systemic Therapy for Non-Nasopharyngeal Cancers (SYST-A).

^q Pathologic staging criteria differ from clinical staging criteria in HPV-mediated oropharyngeal cancer. For pathologic stage following resection, see AJCC 8th edition for appropriate staging criteria (ST-7).

^r Adverse features: extranodal extension, positive margins, close margins, pT3 or pT4 primary, one positive node >3 cm or multiple positive nodes, nodal disease in levels IV or V, perineural invasion, vascular invasion, lymphatic invasion (see Discussion). The definition of an adverse feature in the context of HPV+ disease is an area of active research. This includes the presence and extent of extranodal extension, and the number of involved nodes.

^s The recommendations for patients at high risk with extranodal extension + positive margins are based on randomized studies involving patients for whom the HPV status of their tumors was not specified.

Note: This is the NCCN Guidelines: Poland Edition. For definitions, see page DEF-1.

Note: All recommendations are category 2A unless otherwise indicated.

Clinical Trials: NCCN believes that the best management of any patient with cancer is in a clinical trial. Participation in clinical trials is especially encouraged.



NCCN Guidelines Version 2.2022: Poland Edition

Cancer of the Oropharynx (p16 [HPV]-positive)



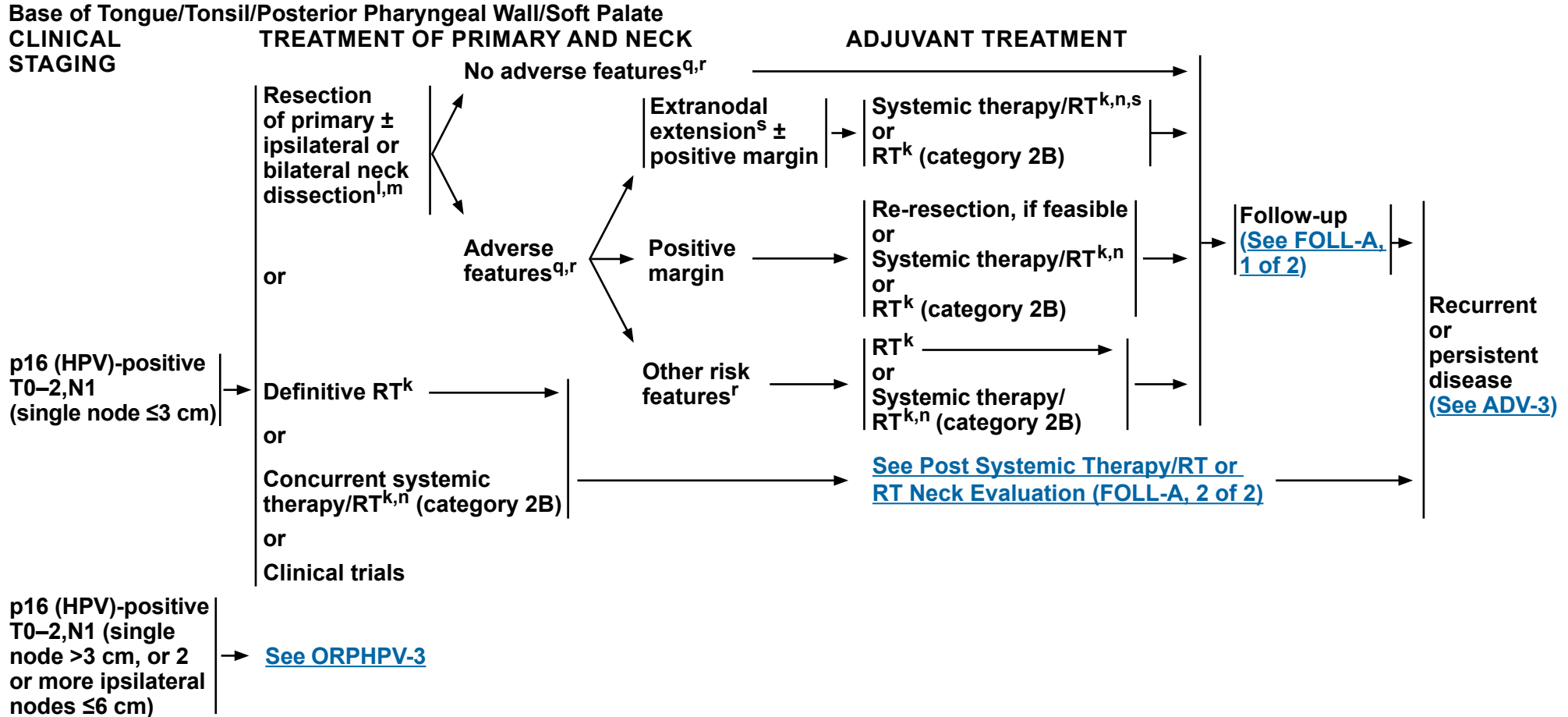

^k See Principles of Radiation Therapy (ORPH-A).

^l See Principles of Surgery (SURG-A).

^m Tumors in the base of tongue, posterior pharyngeal wall, and soft palate require consideration of bilateral neck treatment as do tumors of the tonsil invading the tongue base.

ⁿ See Principles of Systemic Therapy for Non-Nasopharyngeal Cancers (SYST-A).

^q Pathologic staging criteria differ from clinical staging criteria in HPV-mediated oropharyngeal cancer. For pathologic stage following resection, see AJCC 8th edition for appropriate staging criteria (ST-7).

^r Adverse features: extranodal extension, positive margins, close margins, pT3 or pT4 primary, one positive node >3 cm or multiple positive nodes, nodal disease in levels IV or V, perineural invasion, vascular invasion, lymphatic invasion (See Discussion). The definition of an adverse feature in the context of HPV+ disease is an area of active research. This includes the presence and extent of extranodal extension, and the number of involved nodes.

^s The recommendations for patients at high risk with extranodal extension + positive margins are based on randomized studies involving patients for whom the HPV status of their tumors was not specified.

Note: This is the NCCN Guidelines: Poland Edition. For definitions, see page DEF-1.

Note: All recommendations are category 2A unless otherwise indicated.

Clinical Trials: NCCN believes that the best management of any patient with cancer is in a clinical trial. Participation in clinical trials is especially encouraged.



NCCN Guidelines Version 2.2022: Poland Edition

Cancer of the Oropharynx (p16 [HPV]-positive)



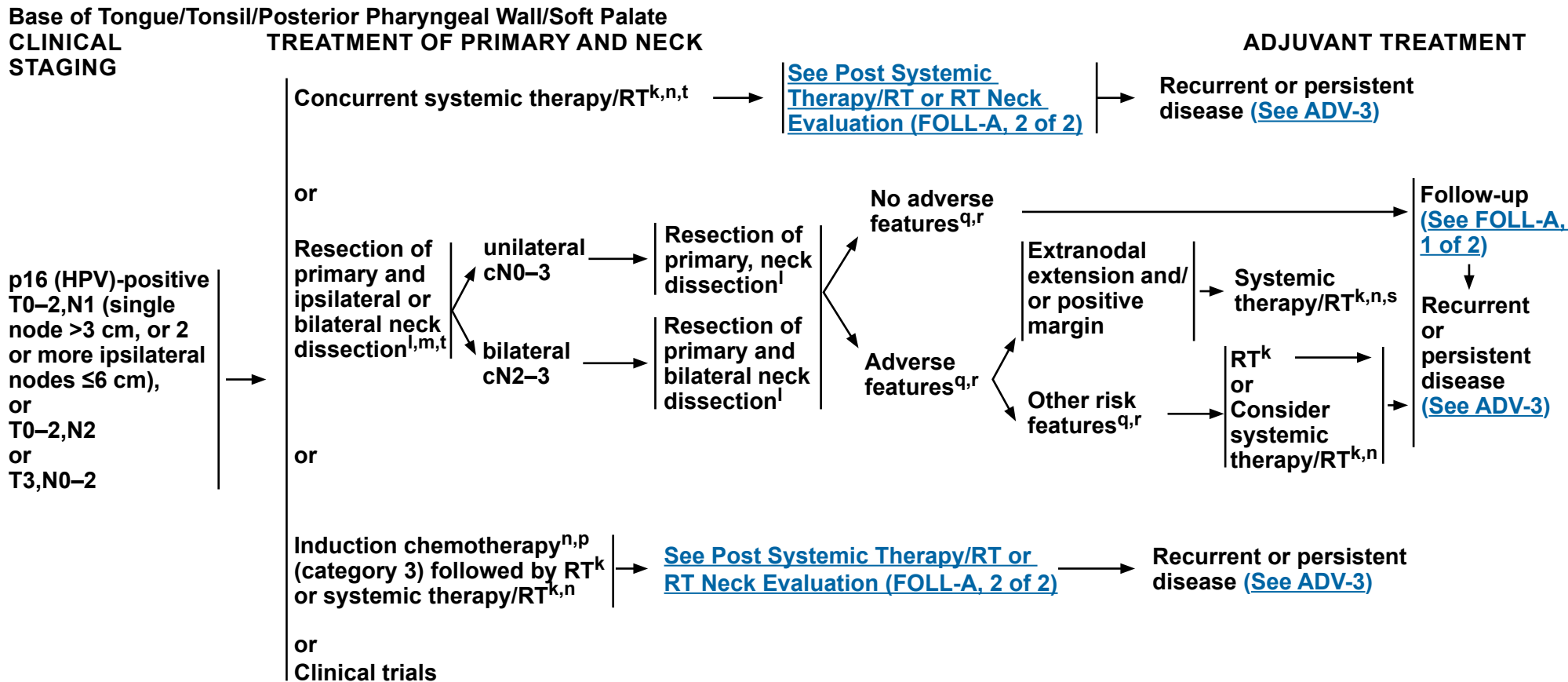

^k See Principles of Radiation Therapy (ORPH-A).

^l See Principles of Surgery (SURG-A).

^m Tumors in the base of tongue, posterior pharyngeal wall, and soft palate require consideration of bilateral neck treatment as do tumors of the tonsil invading the tongue base.

ⁿ See Principles of Systemic Therapy for Non-Nasopharyngeal Cancers (SYST-A).

^p See Discussion on induction chemotherapy.

^q Pathologic staging criteria differ from clinical staging criteria in HPV-mediated oropharyngeal cancer. For pathologic stage following resection, see AJCC 8th edition for appropriate staging criteria (ST-7).

^r Adverse features: extranodal extension, positive margins, close margins, pT3 or pT4 primary, one positive node >3 cm or multiple positive nodes, nodal disease in levels IV or V, perineural invasion, vascular invasion, lymphatic invasion (See Discussion). The definition of an adverse feature in the context of HPV+ disease is an area of active research. This includes the presence and extent of extranodal extension, and the number of involved nodes.

^s The recommendations for patients at high risk with extranodal extension + positive margins are based on randomized studies involving patients for whom the HPV status of their tumors was not specified.

^t For those with clinical evidence of fixed or matted nodes or obvious extranodal extension, resection is not recommended and concurrent systemic therapy/RT is preferred.

Note: This is the NCCN Guidelines: Poland Edition. For definitions, see page DEF-1.

Note: All recommendations are category 2A unless otherwise indicated.

Clinical Trials: NCCN believes that the best management of any patient with cancer is in a clinical trial. Participation in clinical trials is especially encouraged.



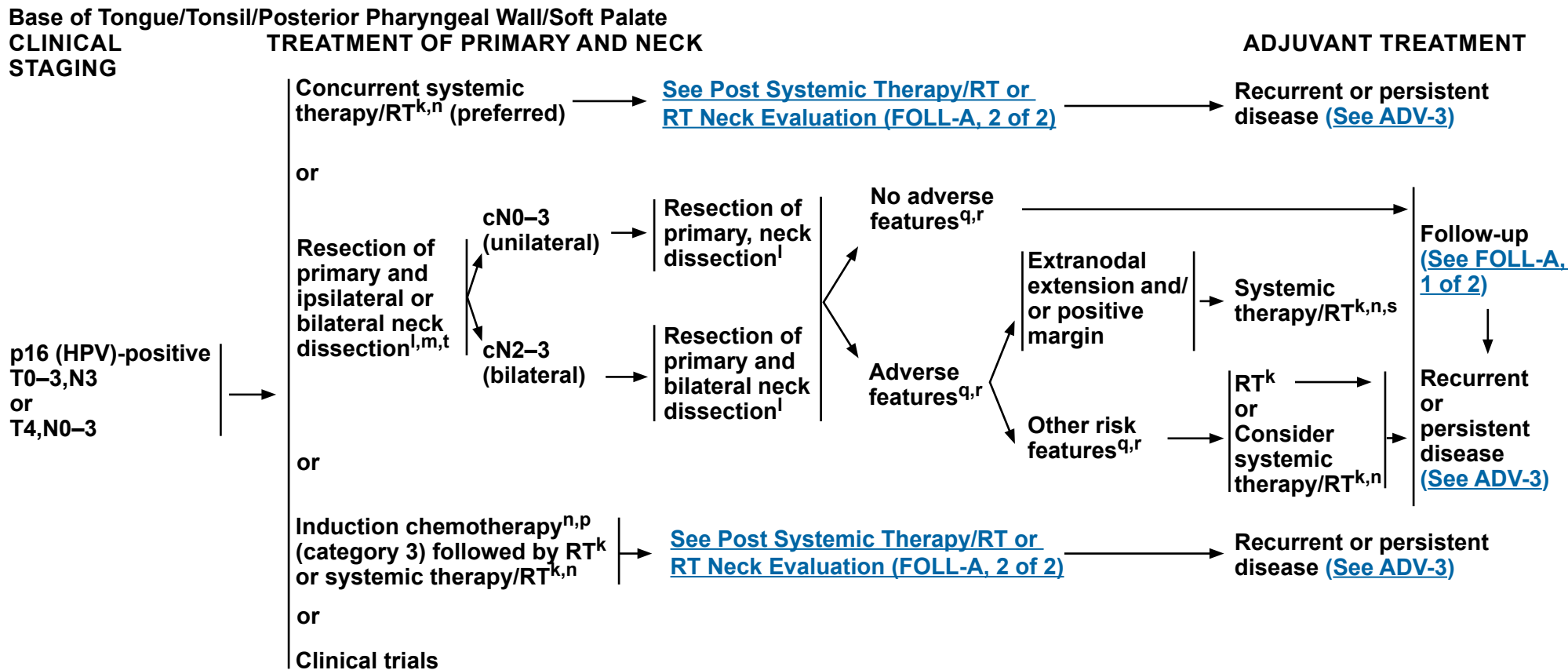

^k See Principles of Radiation Therapy (ORPH-A).

^l See Principles of Surgery (SURG-A).

^m Tumors in the base of tongue, posterior pharyngeal wall, and soft palate require consideration of bilateral neck treatment as do tumors of the tonsil invading the tongue base.

ⁿ See Principles of Systemic Therapy for Non-Nasopharyngeal Cancers (SYST-A).

^p See Discussion on induction chemotherapy.

^q Pathologic staging criteria differ from clinical staging criteria in HPV-mediated oropharyngeal cancer. For pathologic stage following resection, see AJCC 8th edition for appropriate staging criteria (ST-7).

^r Adverse features: extranodal extension, positive margins, close margins, pT3 or pT4 primary, one positive node >3 cm or multiple positive nodes, nodal disease in levels IV or V, perineural invasion, vascular invasion, lymphatic invasion (See Discussion). The definition of an adverse feature in the context of HPV+ disease is an area of active research. This includes the presence and extent of extranodal extension, and the number of involved nodes.

^s The recommendations for patients at high risk with extranodal extension + positive margins are based on randomized studies involving patients for whom the HPV status of their tumors was not specified.

^t For those with clinical evidence of fixed or matted nodes or obvious extranodal extension, resection is not recommended and concurrent systemic therapy/RT is preferred.

Note: This is the NCCN Guidelines: Poland Edition. For definitions, see page DEF-1.

Note: All recommendations are category 2A unless otherwise indicated.

Clinical Trials: NCCN believes that the best management of any patient with cancer is in a clinical trial. Participation in clinical trials is especially encouraged.

**PRINCIPLES OF RADIATION THERAPY¹****DEFINITIVE:****RT Alone**

- PTV
 - ▶ High risk: Primary tumor and involved lymph nodes [this includes possible local subclinical infiltration at the primary site and at the high-risk level lymph node(s)]
 - ◇ Fractionation:
 - IMRT planning can consist of sequential IMRT (S-IMRT) or simultaneous integrated boost (SIB) techniques. Equivalent doses in 2 Gy (EQD2) can be used to determine appropriate fractionation schemes when using SIB techniques.
 - 66 Gy (2.2 Gy/fraction) to 70 Gy (2.0 Gy/fraction);³ daily Monday–Friday in 6–7 weeks²
 - Concomitant boost accelerated RT:
 - 72 Gy/6 weeks (1.8 Gy/fraction, large field; 1.5 Gy boost as second daily fraction during last 12 treatment days)
 - 66–70 Gy (2.0 Gy/fraction; 6 fractions/wk accelerated)
 - Hyperfractionation for T2,N0–1 disease: 81.6 Gy/7 weeks (1.2 Gy/fraction, twice daily)
 - 69.96 Gy (2.12 Gy/fraction) daily Monday–Friday in 6–7 weeks
 - ▶ Low to intermediate risk: Sites of suspected subclinical spread
 - ◇ 44–50 Gy (2.0 Gy/fraction) used for S-IMRT ~~or the use of an anterior neck field~~ and to 54–63 Gy (1.6–1.8 1.7–2.0 Gy/fraction) when using SIB techniques⁴
 - Treatment de-intensification is an area of active research, with several published phase II studies demonstrating promising rates of progression-free survival with dose-reduced radiotherapy.⁵

CONCURRENT SYSTEMIC THERAPY/RT:^{6,7}

- PTV
 - ▶ High risk: Typically 70 Gy (2.0 Gy/fraction)
 - ▶ Low to intermediate risk: 44–50 Gy (2.0 Gy/fraction) to 54–63 Gy (1.6–1.8 1.7–2.0 Gy/fraction)⁴

Either IMRT (preferred) or 3D-CRT is recommended for cancers of the oropharynx in order to minimize dose to critical structures. Use of proton therapy is an area of active investigation. Proton therapy may be considered when normal tissue constraints cannot be met by photon-based therapy.

¹ See [Principles of Radiation Techniques \(RAD-A\)](#) and [Discussion](#).

² For doses >70 Gy, some clinicians feel that the fractionation should be slightly modified (eg, <2.0 Gy/fraction for at least some of the treatment) to minimize toxicity. An additional 2–3 doses can be added depending on clinical circumstances.

³ Eisbruch A, et al. *Int J Radiat Oncol Biol Phys* 2010;76:1333-1338.

⁴ Suggest 44–50 Gy in 3D-CRT and sequentially planned IMRT or 54–63 Gy with IMRT dose painting technique (dependent on dose per fraction).

⁵ Yom SS, et al. *J Clin Oncol* 2021;39:956-965; Chera BS, et al. *J Clin Oncol* 2019;37:2661-2669.

⁶ See [Principles of Systemic Therapy for Non-Nasopharyngeal Cancers \(SYST-A\)](#).

⁷ Based on published data, concurrent systemic therapy/RT most commonly uses conventional fractionation at 2.0 Gy per fraction to a typical dose of 70 Gy in 7 weeks with single-agent cisplatin given every 3 weeks at 100 mg/m²; 2–3 cycles of chemotherapy are used depending on the radiation fractionation scheme (RTOG 0129) (Ang KK, et al. *N Engl J Med* 2010;363:24-35). When carboplatin and 5-FU are used, the recommended regimen is standard fractionation plus 3 cycles of chemotherapy. [Bourhis J, et al. *Lancet Oncol* 2012;13:145-153]. Other fraction sizes (eg, 1.8 Gy, conventional), multiagent chemotherapy, other dosing schedules of cisplatin, or altered fractionation with chemotherapy are efficacious, and there is no consensus on the optimal approach. In general, the use of concurrent systemic therapy/RT carries a high toxicity burden; altered fractionation or multiagent chemotherapy will likely further increase the toxicity burden. For any systemic therapy/RT approach, close attention should be paid to published reports for the specific chemotherapy agent, dose, and schedule of administration. Systemic therapy/RT should be performed by an experienced team and should include substantial supportive care. See [Discussion](#).

Note: This is the NCCN Guidelines: Poland Edition. For definitions, see page DEF-1.

Note: All recommendations are category 2A unless otherwise indicated.

Clinical Trials: NCCN believes that the best management of any patient with cancer is in a clinical trial. Participation in clinical trials is especially encouraged.

**PRINCIPLES OF RADIATION THERAPY¹****POSTOPERATIVE:****RT or Concurrent Systemic Therapy/RT⁸⁻¹²**

- Preferred interval between resection and postoperative RT is ≤6 weeks.
- PTV
 - ▶ High risk: Adverse features such as positive margins^{13,14}
 - ◊ 60–66 Gy (2.0 Gy/fraction); daily Monday–Friday in 6–6.5 weeks
 - ▶ Low to intermediate risk: Sites of suspected subclinical spread
 - ◊ 44–50 Gy (2.0 Gy/fraction) to 54–63 Gy (1.6–1.8 1.8–2.0 Gy/fraction)⁴

Either IMRT (preferred) or 3D-CRT is recommended for cancers of the oropharynx in order to minimize dose to critical structures. Use of proton therapy is an area of active investigation. Proton therapy may be considered when normal tissue constraints cannot be met by photon-based therapy.

¹ See [Principles of Radiation Techniques \(RAD-A\)](#) and [Discussion](#).

⁴ Suggest 44–50 Gy in 3D-CRT and sequentially planned IMRT or 54–63 Gy with IMRT dose painting technique (dependent on dose per fraction).

⁸ See [Principles of Systemic Therapy for Non-Nasopharyngeal Cancers \(SYST-A\)](#).

⁹ Bernier J, et al. N Engl J Med 2004;350:1945-1952.

¹⁰ Cooper JS, et al. N Engl J Med 2004;350:1937-1944.

¹¹ Bernier J, et al. Head Neck 2005;27:843-850.

¹² Cooper JS, et al. Int J Radiat Oncol Biol Phys 2012;84:1198-1205.

¹³ Adverse features for p16(HPV)-negative disease: extranodal extension, positive margins, close margins, pT3 or pT4 primary, pN2 or pN3 nodal disease, nodal disease in levels IV or V, perineural invasion, vascular invasion, lymphatic invasion ([See Discussion](#)).

¹⁴ Adverse features for p16(HPV)-positive disease: extranodal extension, positive margins, close margins, pT3 or pT4 primary, one positive node >3 cm or multiple positive nodes, nodal disease in levels IV or V, perineural invasion, vascular invasion, lymphatic invasion ([see Discussion](#)). The definition of an adverse feature in the context of HPV+ disease is an area of active research. This includes the presence and extent of extranodal extension, and the number of involved nodes.

Note: This is the NCCN Guidelines: Poland Edition. For definitions, see page DEF-1.

Note: All recommendations are category 2A unless otherwise indicated.

Clinical Trials: NCCN believes that the best management of any patient with cancer is in a clinical trial. Participation in clinical trials is especially encouraged.





PRINCIPLES OF P16 TESTING FOR HPV-MEDIATED OROPHARYNGEAL CANCER

- **P16 expression is highly correlated with HPV status and prognosis and is widely available.**
- **A few HPV testing options are available for use in the clinical setting. Expression of p16 as detected by IHC is a widely available surrogate biomarker that has very good agreement with HPV status as determined by the gold standard of HPV E6/E7 mRNA expression.¹⁻³ Other tests include HPV detection through PCR and in situ hybridization (ISH).^{1,3}**
- **Sensitivity of IHC staining for p16 and PCR-based assay is high, although specificity is highest for ISH.³**
- **Due to variations in sensitivity and specificity values of testing options, multiple methods may be used in combination for HPV detection, but HPV detection through PCR and ISH may provide additional sensitivity for the former and specificity for the latter in the case of an equivocal p16 or unclear clinical scenario.³⁻⁶**
- **Sufficient pathologic material for HPV testing can be obtained through FNA.^{6,7}**
- **A small proportion of tumors at non-oropharyngeal sites (eg, paranasal sinus, oral cavity, larynx) are HPV-related. However, given the small proportion and lack of consistent evidence in support of prognostic significance, routine HPV testing or p16 testing of non-oropharyngeal cancers is not recommended.**
- **Guidelines for testing are available from the College of American Pathologists.⁸**

¹ Jordan RC, Lingen MW, Perez-Ordóñez B, et al. Validation of methods for oropharyngeal cancer HPV status determination in US cooperative group trials. *Am J Surg Pathol* 2012;36:945-954.

² Weinberger PM, Yu Z, Haffty BG, et al. Molecular classification identifies a subset of human papillomavirus-associated oropharyngeal cancers with favorable prognosis. *J Clin Oncol* 2006;24:736-747.

³ Cantley RL, Gabrielli E, Montebelli F, et al. Ancillary studies in determining human papillomavirus status of squamous cell carcinoma of the oropharynx: a review. *Pathology Res Int* 2011;2011:138469.

⁴ Singhi AD, Westra WH. Comparison of human papillomavirus in situ hybridization and p16 immunohistochemistry in the detection of human papillomavirus-associated head and neck cancer based on a prospective clinical experience. *Cancer* 2010;116:2166-2173.

⁵ Thavaraj S, Stokes A, Guerra E, et al. Evaluation of human papillomavirus testing for squamous cell carcinoma of the tonsil in clinical practice. *J Clin Pathol* 2011;64:308-312.

⁶ Snow AN, Laudadio J. Human papillomavirus detection in head and neck squamous cell carcinomas. *Adv Anat Pathol* 2010;17:394-403.

⁷ Begum S, Gillison ML, Nicol TL, Westra WH. Detection of human papillomavirus-16 in fine-needle aspirates to determine tumor origin in patients with metastatic squamous cell carcinoma of the head and neck. *Clin Cancer Res* 2007;13:1186-1191.

⁸ Lewis JS, Jr., Beadle B, Bishop JA, et al. Human papillomavirus testing in head and neck carcinomas: Guideline from the College of American Pathologists. *Arch Pathol Lab Med* 2018;142:559-597.

Note: This is the NCCN Guidelines: Poland Edition. For definitions, see page DEF-1.

Note: All recommendations are category 2A unless otherwise indicated.

Clinical Trials: NCCN believes that the best management of any patient with cancer is in a clinical trial. Participation in clinical trials is especially encouraged.

WORKUP

- H&P^{a,b} including a complete head and neck exam; ~~mirror and/or~~ fiberoptic examination as clinically indicated with high-definition narrow band and imaging (HD-NBI)
- Biopsy of primary site or FNA of neck^c
- CT with contrast and/or MRI with contrast of primary and neck^d
- EUA with endoscopy
- As clinically indicated:
 - ▶ Chest CT (with or without contrast)^d
 - ▶ Consider FDG PET/CT^d
 - ▶ Preanesthesia studies
 - ▶ Consider pulmonary function tests for conservation surgery candidates
- Dental/prosthetic evaluation^e
 - ▶ Nutrition, speech and swallowing evaluation/therapy, and audiogram^f
 - ▶ Smoking cessation counseling^a
 - ▶ Fertility/reproductive counseling^g

Multidisciplinary consultation* as clinically indicated

CLINICAL STAGING



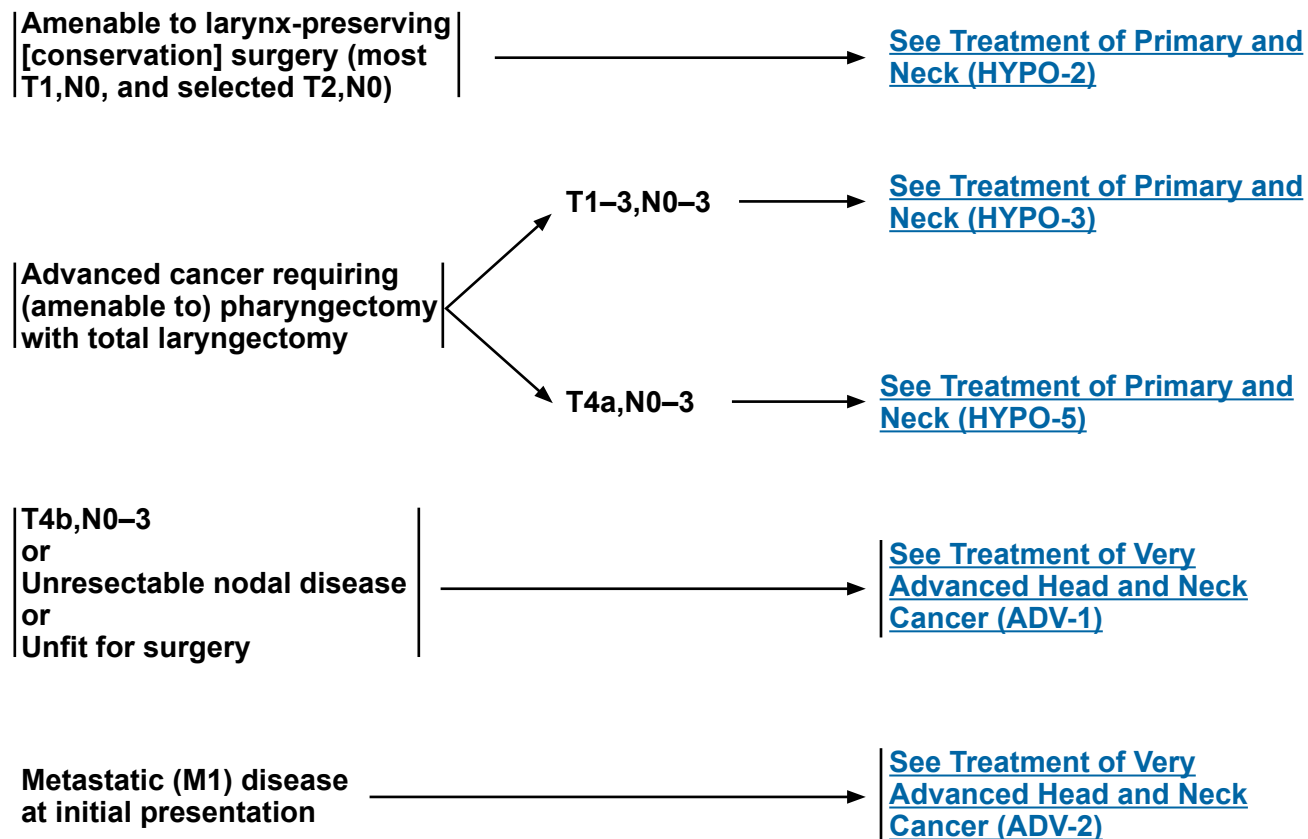

* In Poland, multidisciplinary consultation is required for all oncological patients by the National Health Fund.

^a H&P should include documentation and quantification (pack years smoked) of tobacco use history. All current smokers should be advised to quit smoking, and former smokers should be advised to remain abstinent from smoking. For additional cessation support, refer to the Patient/Provider Smoking Cessation Resources in the [NCCN Guidelines for Smoking Cessation](#).

^b Screen for depression ([See NCCN Guidelines for Distress Management](#)).

^c Image-guided (US or CT) needle biopsy of cystic neck nodes may offer better diagnostic yield than FNA by palpation alone for initial diagnosis in this setting. *Before treatment, tissue biopsy should be obtained.*

^d [See Principles of Imaging \(IMG-A\)](#).

^e [See Principles of Dental Evaluation and Management \(DENT-A\)](#).

^f [See Principles of Nutrition: Management and Supportive Care \(NUTR-A\)](#).

^g See fertility and reproductive endocrine considerations in the [NCCN Guidelines for Adolescent and Young Adult \(AYA\) Oncology](#).

Note: This is the NCCN Guidelines: Poland Edition. For definitions, see page DEF-1.

Note: All recommendations are category 2A unless otherwise indicated.

Clinical Trials: NCCN believes that the best management of any patient with cancer is in a clinical trial. Participation in clinical trials is especially encouraged.



NCCN Guidelines Version 2.2022: Poland Edition

Cancer of the Hypopharynx

CLINICAL STAGING

TREATMENT OF PRIMARY AND NECK

ADJUVANT TREATMENT



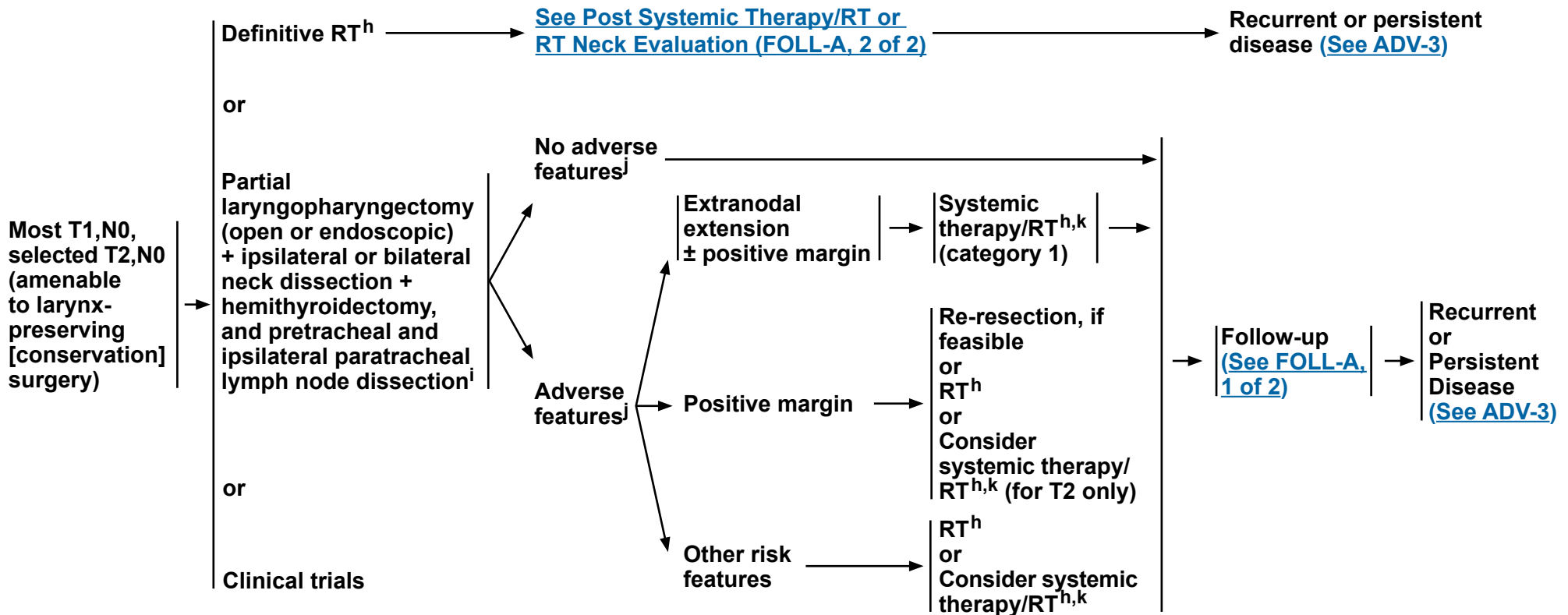

^h See Principles of Radiation Therapy (HYPO-A).

ⁱ See Principles of Surgery (SURG-A).

^j Adverse features: extranodal extension, positive margins, close margins, pT3 or pT4 primary, pN2 or pN3 nodal disease, perineural invasion, vascular invasion, lymphatic invasion (See Discussion).

^k See Principles of Systemic Therapy for Non-Nasopharyngeal Cancers (SYST-A).

Note: This is the NCCN Guidelines: Poland Edition. For definitions, see page DEF-1.

Note: All recommendations are category 2A unless otherwise indicated.

Clinical Trials: NCCN believes that the best management of any patient with cancer is in a clinical trial. Participation in clinical trials is especially encouraged.



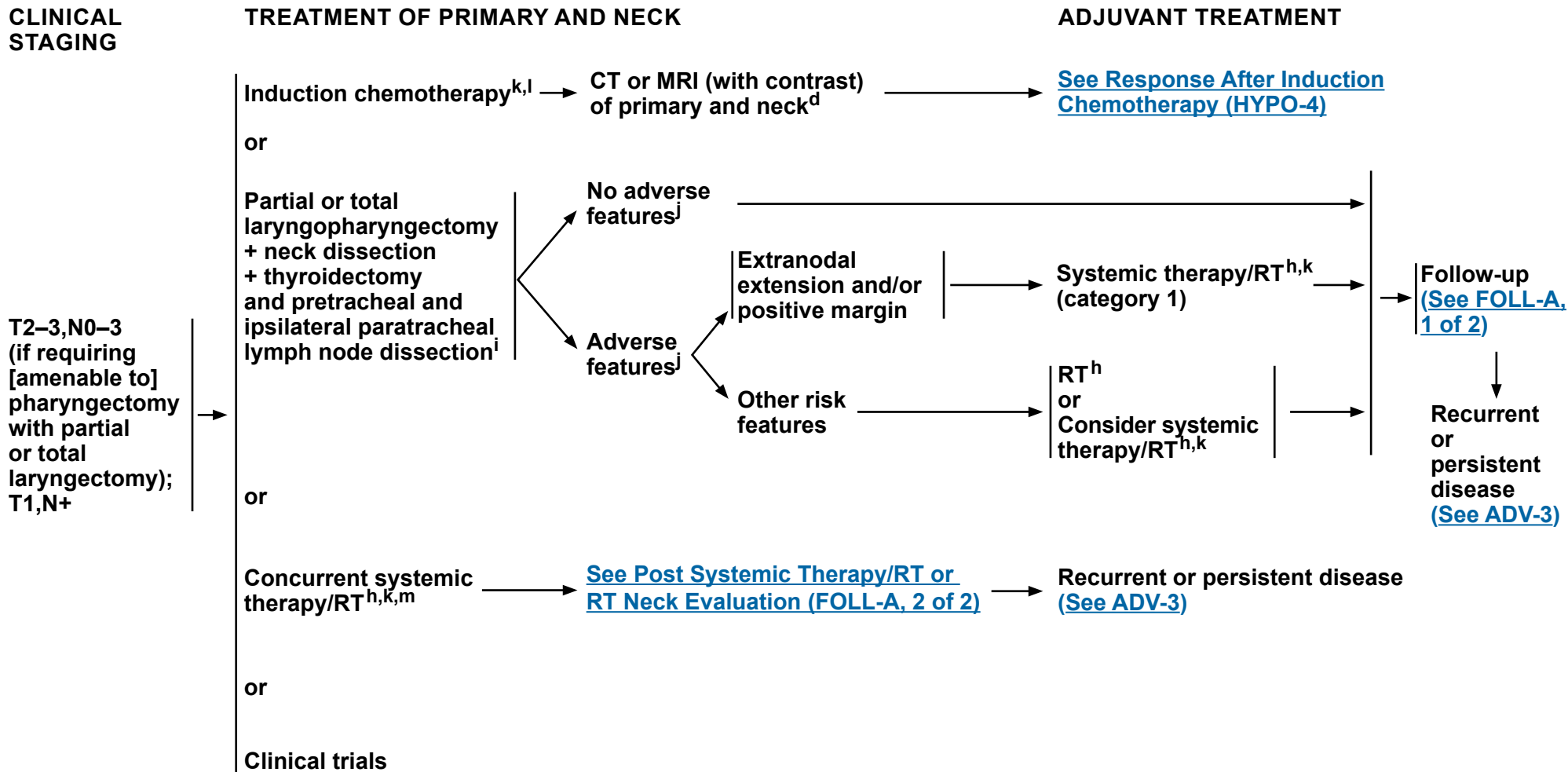

^d See Principles of Imaging (IMG-A).

^h See Principles of Radiation Therapy (HYPO-A).

ⁱ See Principles of Surgery (SURG-A).

^j Adverse features: extranodal extension, positive margins, close margins, pT3 or pT4 primary, pN2 or pN3 nodal disease, perineural invasion, vascular invasion, lymphatic invasion (See Discussion).

^k See Principles of Systemic Therapy for Non-Nasopharyngeal Cancers (SYST-A).

^l In randomized clinical trials, assessment of response has been done after 2 or 3 cycles.

^m When using concurrent systemic therapy/RT, the preferred agent is cisplatin (category 1). See Principles of Systemic Therapy for Non-Nasopharyngeal Cancers (SYST-A).

Note: This is the NCCN Guidelines: Poland Edition. For definitions, see page DEF-1.

Note: All recommendations are category 2A unless otherwise indicated.

Clinical Trials: NCCN believes that the best management of any patient with cancer is in a clinical trial. Participation in clinical trials is especially encouraged.



NCCN Guidelines Version 2.2022: Poland Edition

Cancer of the Hypopharynx



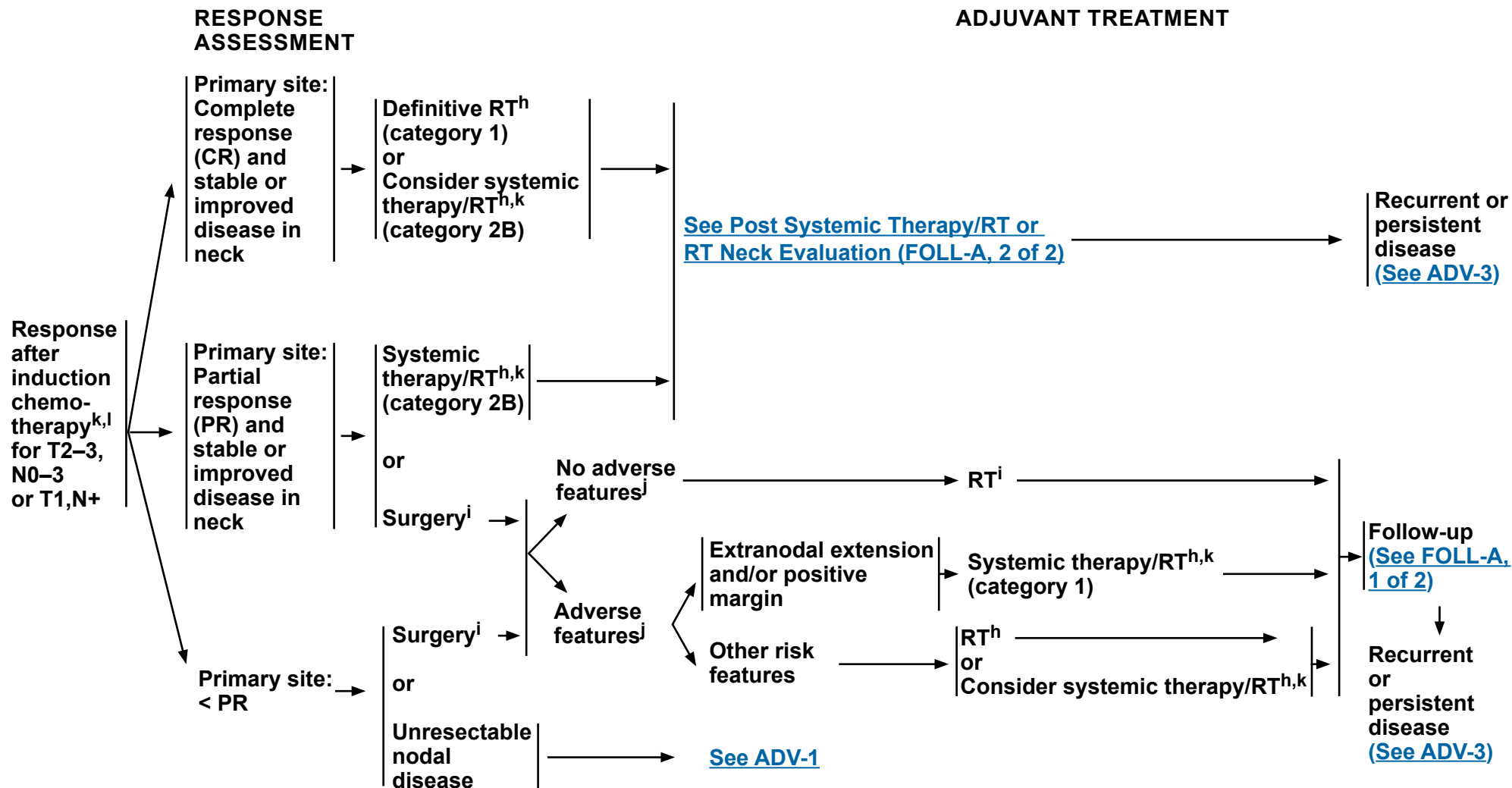

^h See Principles of Radiation Therapy (HYPO-A).

ⁱ See Principles of Surgery (SURG-A).

^j Adverse features: extranodal extension, positive margins, close margins, pT3 or pT4 primary, pN2 or pN3 nodal disease, perineural invasion, vascular invasion, lymphatic invasion (See Discussion).

^k See Principles of Systemic Therapy for Non-Nasopharyngeal Cancers (SYST-A).

^l In randomized clinical trials, assessment of response has been done after 2 or 3 cycles.

Note: This is the NCCN Guidelines: Poland Edition. For definitions, see page DEF-1.

Note: All recommendations are category 2A unless otherwise indicated.

Clinical Trials: NCCN believes that the best management of any patient with cancer is in a clinical trial. Participation in clinical trials is especially encouraged.



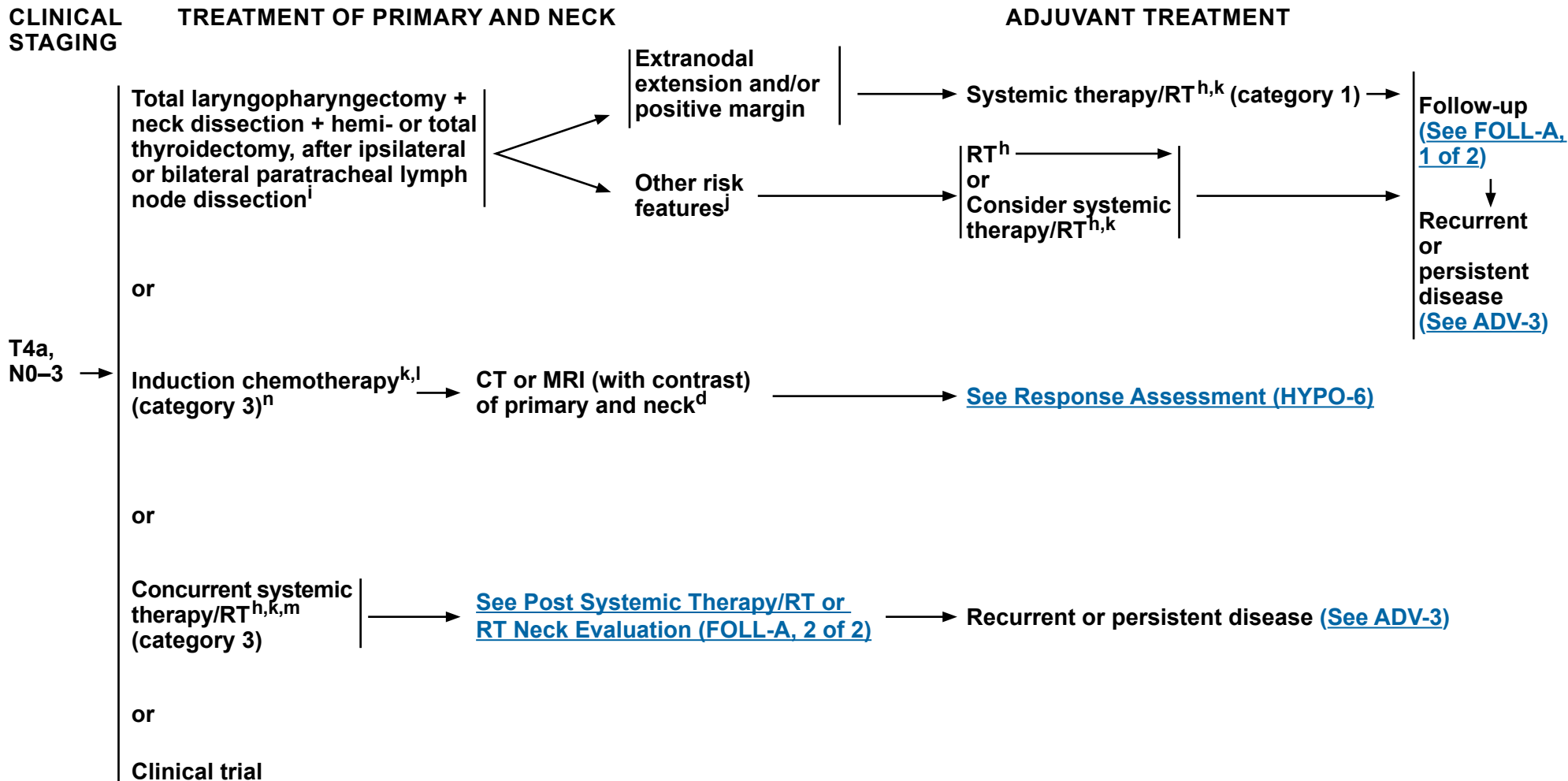

^d See Principles of Imaging (IMG-A).

^h See Principles of Radiation Therapy (HYPO-A).

ⁱ See Principles of Surgery (SURG-A).

^j Adverse features: extranodal extension, positive margins, close margins, pT3 or pT4 primary, pN2 or pN3 nodal disease, perineural invasion, vascular invasion, lymphatic invasion (See Discussion).

^k See Principles of Systemic Therapy for Non-Nasopharyngeal Cancers (SYST-A).

^l In randomized clinical trials, assessment of response has been done after 2 or 3 cycles.

^m When using concurrent systemic therapy/RT, the preferred agent is cisplatin (category 1). See Principles of Systemic Therapy for Non-Nasopharyngeal Cancers (SYST-A).

ⁿ See Discussion on induction chemotherapy.

Note: This is the NCCN Guidelines: Poland Edition. For definitions, see page DEF-1.

Note: All recommendations are category 2A unless otherwise indicated.

Clinical Trials: NCCN believes that the best management of any patient with cancer is in a clinical trial. Participation in clinical trials is especially encouraged.



RESPONSE ASSESSMENT

ADJUVANT TREATMENT



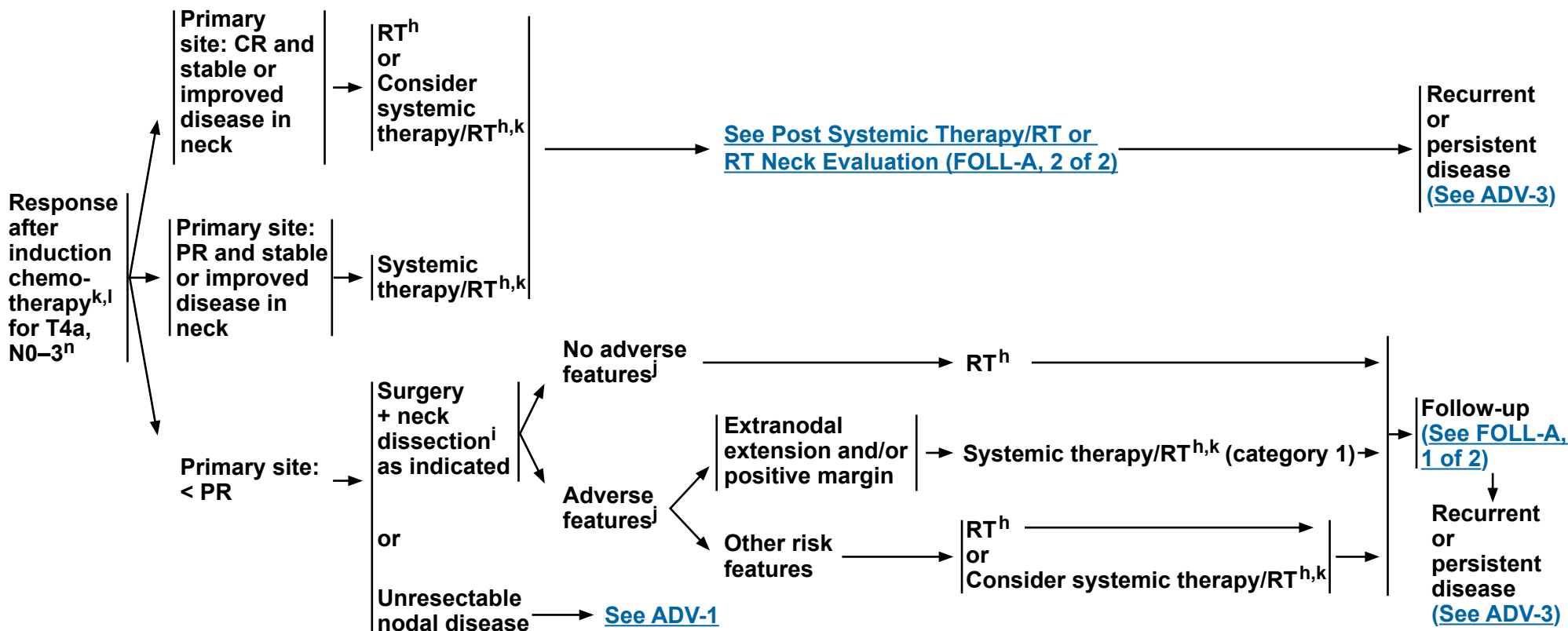

^h See Principles of Radiation Therapy (HYPO-A).

ⁱ See Principles of Surgery (SURG-A).

^j Adverse features: extranodal extension, positive margins, close margins, pT3 or pT4 primary, pN2 or pN3 nodal disease, perineural invasion, vascular invasion, lymphatic invasion (See Discussion).

^k See Principles of Systemic Therapy for Non-Nasopharyngeal Cancers (SYST-A).

^l In randomized clinical trials, assessment of response has been done after 2 or 3 cycles.

ⁿ See Discussion on induction chemotherapy.

Note: This is the NCCN Guidelines: Poland Edition. For definitions, see page DEF-1.

Note: All recommendations are category 2A unless otherwise indicated.

Clinical Trials: NCCN believes that the best management of any patient with cancer is in a clinical trial. Participation in clinical trials is especially encouraged.



**PRINCIPLES OF RADIATION THERAPY^{1,2}****DEFINITIVE:****RT Alone****• PTV**

- ▶ **High risk: Primary tumor and involved lymph nodes [this includes possible local subclinical infiltration at the primary site and at the high-risk level lymph node(s)]**

◊ **Fractionation:**

- **66 Gy (2.2 Gy/fraction) to 70 Gy (2.0 Gy/fraction); daily Monday–Friday in 6–7 weeks^{3,4}**
- **69.96 Gy (2.12 Gy/fraction) daily Monday–Friday in 6–7 weeks**
- **Concomitant boost accelerated RT:**
 - **72 Gy/6 weeks (1.8 Gy/fraction, large field; 1.5 Gy boost as second daily fraction during last 12 treatment days)**
 - **66–70 Gy (2.0 Gy/fraction; 6 fractions/wk accelerated)**
- **Hyperfractionation: 81.6 Gy/7 weeks (1.2 Gy/fraction, twice daily)**

- ▶ **Low to intermediate risk: Sites of suspected subclinical spread**

◊ **44–50 Gy (2.0 Gy/fraction) to 54–63 Gy (1.6–1.8 1.7–2.0 Gy/fraction)⁵****CONCURRENT SYSTEMIC THERAPY/RT:^{6,7}****• PTV**

- ▶ **High risk: Typically 70 Gy (2.0 Gy/fraction); *SIB-IMRT: 66 Gy (2.2 Gy/fraction)***
- ▶ **Low to intermediate risk: 44–50 Gy (2.0 Gy/fraction) to 54–63 Gy (1.6–1.8 1.7–2.0 Gy/fraction)⁵**

Either IMRT or 3D-CRT is recommended.

¹ See [Principles of Radiation Techniques \(RAD-A\)](#) and [Discussion](#).

² Particular attention to speech and swallowing is needed during therapy.

³ For doses >70 Gy, some clinicians feel that the fractionation should be slightly modified (eg, <2.0 Gy/fraction for at least some of the treatment) to minimize toxicity. An additional 2–3 doses can be added depending on clinical circumstances.

⁴ Eisbruch A, Harris J, Garden AS, et al. Multi-institutional trial of accelerated hypofractionated intensity-modulated radiation therapy for early-stage oropharyngeal cancer (RTOG 00-22). *Int J Radiat Oncol Biol Phys* 2010;76:1333-1338.

⁵ Suggest 44–50 Gy in 3D-CRT and sequentially planned IMRT or 54–63 Gy with IMRT dose painting technique (dependent on dose per fraction).

⁶ See [Principles of Systemic Therapy for Non-Nasopharyngeal Cancers \(SYST-A\)](#).

⁷ Based on published data, concurrent systemic therapy/RT most commonly uses conventional fractionation at 2.0 Gy per fraction to a typical dose of 70 Gy in 7 weeks with single-agent cisplatin given every 3 weeks at 100 mg/m²; 2–3 cycles of chemotherapy are used depending on the radiation fractionation scheme (RTOG 0129) (Ang KK, Harris J, Wheeler R, et al. Human papillomavirus and survival of patients with oropharyngeal cancer. *N Engl J Med* 2010;363:24-35). When carboplatin and 5-FU are used, the recommended regimen is standard fractionation plus 3 cycles of chemotherapy. [Bourhis J, Sire C, Graff P, et al. Concomitant chemoradiotherapy versus acceleration of radiotherapy with or without concomitant chemotherapy in locally advanced head and neck carcinoma (GORTEC 99-02): an open-label phase 3 randomised trial. *Lancet Oncol* 2012;13:145-153]. Other fraction sizes (eg, 1.8 Gy, conventional), multiagent chemotherapy, other dosing schedules of cisplatin, or altered fractionation with chemotherapy are efficacious, and there is no consensus on the optimal approach. In general, the use of concurrent systemic therapy/RT carries a high toxicity burden; altered fractionation or multiagent chemotherapy will likely further increase the toxicity burden. For any systemic therapy/RT approach, close attention should be paid to published reports for the specific chemotherapy agent, dose, and schedule of administration. Systemic therapy/RT should be performed by an experienced team and should include substantial supportive care.

Note: This is the NCCN Guidelines: Poland Edition. For definitions, see page DEF-1.

Note: All recommendations are category 2A unless otherwise indicated.

Clinical Trials: NCCN believes that the best management of any patient with cancer is in a clinical trial. Participation in clinical trials is especially encouraged.





PRINCIPLES OF RADIATION THERAPY^{1,2}

POSTOPERATIVE:

RT or Concurrent Systemic Therapy/RT^{6,8-11}

- Preferred interval between resection and postoperative RT is ≤6 weeks.
- PTV
 - ▶ High risk: Adverse features such as positive margins (See footnote j on [HYPO-3](#))
 - ◊ 60–66 Gy (2.0 Gy/fraction; daily Monday–Friday) in 6–6.5 weeks
 - ▶ Low to intermediate risk: Sites of suspected subclinical spread
 - ◊ 44–50 Gy (2.0 Gy/fraction) to 54–63 Gy (1.6–1.8 1.7–2.0 Gy/fraction)⁵

Either IMRT or 3D-CRT is recommended.

¹ See [Principles of Radiation Techniques \(RAD-A\)](#) and [Discussion](#).

² Particular attention to speech and swallowing is needed during therapy.

⁵ Suggest 44–50 Gy in 3D-CRT and sequentially planned IMRT or 54–63 Gy with IMRT dose painting technique (dependent on dose per fraction).

⁶ See [Principles of Systemic Therapy for Non-Nasopharyngeal Cancers \(SYST-A\)](#).

⁸ Bernier J, Dometge C, Ozsahin M, et al. Postoperative irradiation with or without concomitant chemotherapy for locally advanced head and neck cancer. *N Engl J Med* 2004;350:1945-1952.

⁹ Cooper JS, Pajak TF, Forastiere AA, et al. Postoperative concurrent radiotherapy and chemotherapy for high-risk squamous-cell carcinoma of the head and neck. *N Engl J Med* 2004;350:1937-1944.

¹⁰ Bernier J, Cooper JS, Pajak TF, et al. Defining risk levels in locally advanced head and neck cancers: A comparative analysis of concurrent postoperative radiation plus chemotherapy trials of the EORTC (#22931) and RTOG (#9501). *Head Neck* 2005;27:843-850.

¹¹ Cooper JS, Zhang Q, Pajak TF, et al. Long-term follow-up of the RTOG 9501/intergroup phase III trial: postoperative concurrent radiation therapy and chemotherapy in high-risk squamous cell carcinoma of the head and neck. *Int J Radiat Oncol Biol Phys* 2012;84:1198-1205.

Note: This is the NCCN Guidelines: Poland Edition. For definitions, see page [DEF-1](#).

Note: All recommendations are category 2A unless otherwise indicated.

Clinical Trials: NCCN believes that the best management of any patient with cancer is in a clinical trial. Participation in clinical trials is especially encouraged.





WORKUP

- H&P^{a,b} including a complete head and neck exam; mirror examination as clinically indicated
- Nasopharyngeal fiberoptic examination
- Biopsy of primary site or FNA of the neck^c
- MRI with contrast of skull base to clavicle ± CT of skull base/neck with contrast to evaluate skull base erosion
- Imaging for distant metastases with FDG PET/CT and/or chest CT with contrast^d
- Consider Epstein-Barr virus (EBV)/DNA testing^e
- As clinically indicated:
 - ▶ Dental/prosthetic evaluation^f
 - ▶ Nutrition, speech and swallowing evaluations/therapy^g
 - ▶ Audiogram
 - ▶ Consider ophthalmologic and endocrine evaluation
 - ▶ Smoking cessation counseling^a
 - ▶ Fertility/reproductive counseling^h

Multidisciplinary consultation* as clinically indicated

CLINICAL STAGING



* In Poland, multidisciplinary consultation is required for all oncological patients by the National Health Fund.

^a H&P should include documentation and quantification (pack years smoked) of tobacco use history. All current smokers should be advised to quit smoking, and former smokers should be advised to remain abstinent from smoking. For additional cessation support, refer to the Patient/Provider Smoking Cessation Resources in the [NCCN Guidelines for Smoking Cessation](#).

^b Screen for depression ([See NCCN Guidelines for Distress Management](#)).

^c Image-guided (US or CT) needle biopsy of cystic neck nodes may offer better diagnostic yield than FNA by palpation alone for initial diagnosis in this setting.

^d [See Principles of Imaging \(IMG-A\)](#). Before treatment, tissue biopsy should be obtained.

^e For nonkeratinizing or undifferentiated histology, consider testing for EBV in tumor and blood. Common means for detecting EBV in pathologic specimens include ISH for EBV-encoded RNA (EBER) or immunohistochemical staining for latent membrane protein (LMP). The EBV DNA load within the serum or plasma may be quantified using polymerase chain reaction (PCR) targeting genomic sequences of the EBV DNA such as BamHI-W, EBNA, or LMP; these tests vary in their sensitivity. The EBV DNA load may reflect prognosis and change in response to therapy.

^f [See Principles of Dental Evaluation and Management \(DENT-A\)](#).

^g [See Principles of Nutrition: Management and Supportive Care \(NUTR-A\)](#).

^h See fertility and reproductive endocrine considerations in the [NCCN Guidelines for Adolescent and Young Adult \(AYA\) Oncology](#).

Note: This is the NCCN Guidelines: Poland Edition. For definitions, see page DEF-1.

Note: All recommendations are category 2A unless otherwise indicated.

Clinical Trials: NCCN believes that the best management of any patient with cancer is in a clinical trial. Participation in clinical trials is especially encouraged.





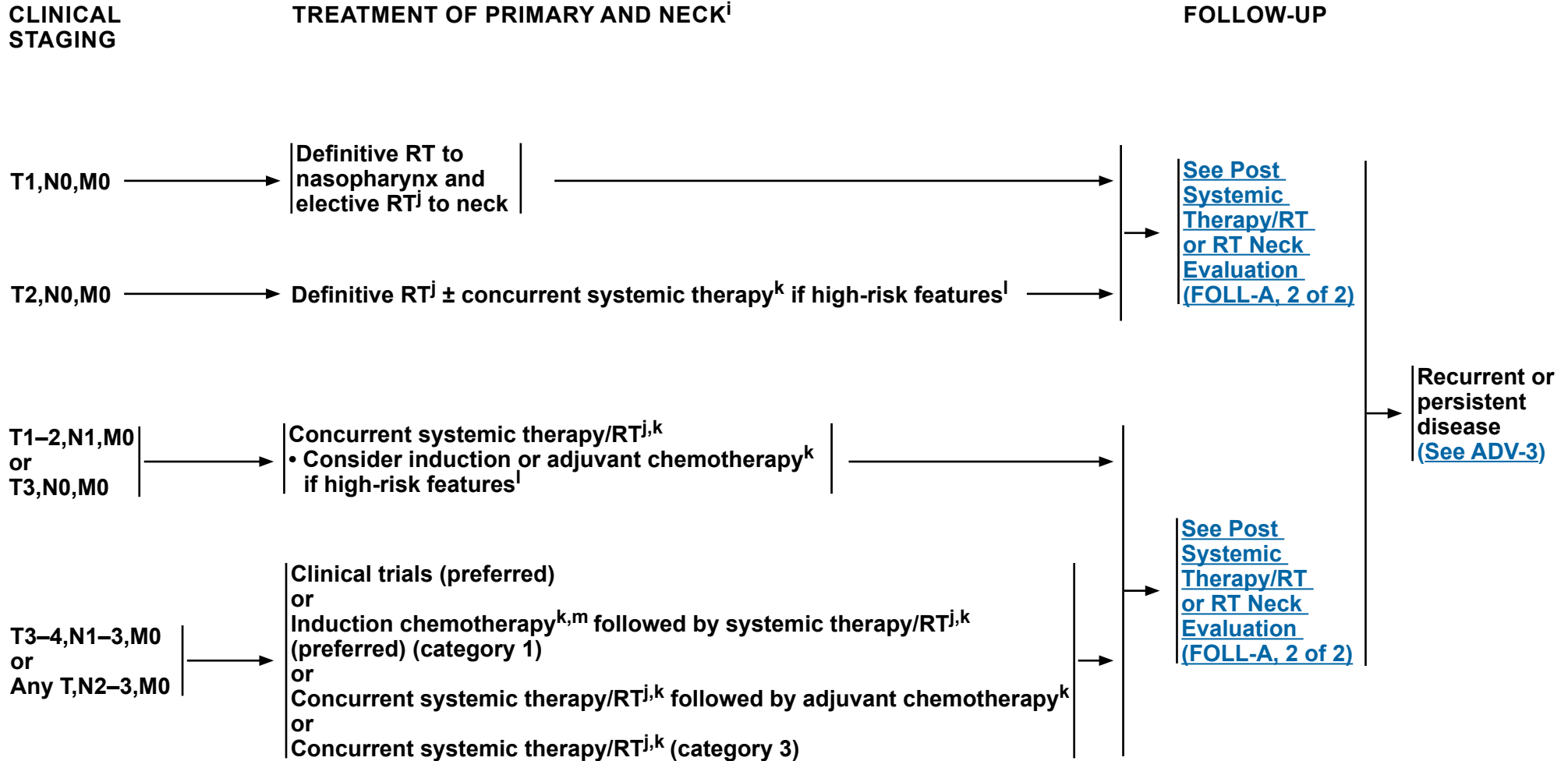

ⁱ The recommendations are based on clinical trial data for those with EBV-associated nasopharynx cancer.

^j See Principles of Radiation Therapy (NASO-A).

^k See Systemic Therapy for Nasopharyngeal Cancers (NASO-B).

^l High risk features include bulky tumor volume, high serum EBV DNA copy number.

^m See Discussion on induction chemotherapy.

Note: This is the NCCN Guidelines: Poland Edition. For definitions, see page DEF-1.

Note: All recommendations are category 2A unless otherwise indicated.

Clinical Trials: NCCN believes that the best management of any patient with cancer is in a clinical trial. Participation in clinical trials is especially encouraged.



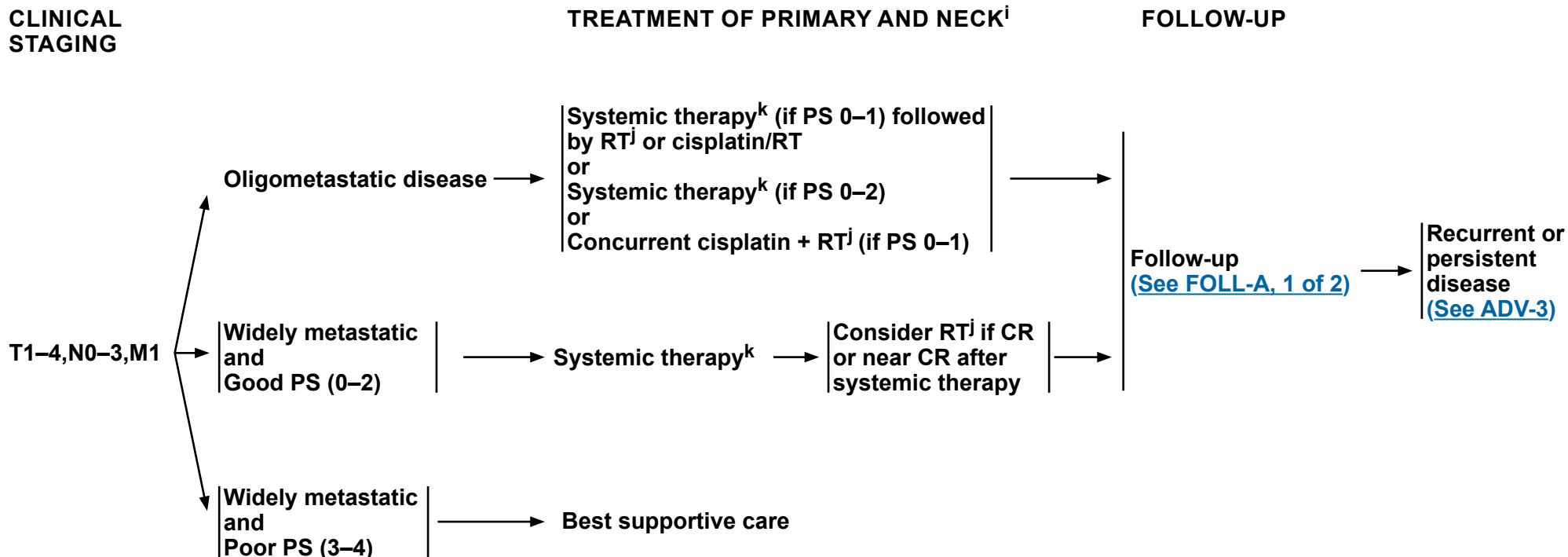

ⁱ The recommendations are based on clinical trial data for those with EBV-associated nasopharynx cancer.

^j See Principles of Radiation Therapy (NASO-A).

^k See Systemic Therapy for Nasopharyngeal Cancers (NASO-B).

Note: This is the NCCN Guidelines: Poland Edition. For definitions, see page DEF-1.

Note: All recommendations are category 2A unless otherwise indicated.

Clinical Trials: NCCN believes that the best management of any patient with cancer is in a clinical trial. Participation in clinical trials is especially encouraged.



**PRINCIPLES OF RADIATION THERAPY¹****DEFINITIVE:****RT Alone (for T1,N0 or patients who are not eligible to receive chemotherapy)****• PTV**

- ▶ **High risk: Primary tumor and involved lymph nodes [this includes possible local subclinical infiltration at the primary site and at the high-risk level lymph node(s)]**
 - ◊ **70–70.2 Gy (1.8–2.0 Gy/fraction); daily Monday–Friday in 6–7 weeks^{2,3}**
 - ◊ **69.96 Gy (2.12 Gy/fraction) daily Monday–Friday in 6–7 weeks⁴**
- ▶ **Low to intermediate risk: Sites of suspected subclinical spread**
 - ◊ **44–50 Gy (2.0 Gy/fraction) to 54–63 Gy (1.6–1.8 1.7–2.0 Gy/fraction)⁵**

CONCURRENT SYSTEMIC THERAPY/RT:⁶**(preferred for patients eligible for chemotherapy)****• PTV**

- ▶ **High risk: Typically 70–70.2 Gy (1.8–2.0 Gy/fraction); daily Monday–Friday in 7–8 weeks²**
- ▶ **Low to intermediate risk: 44–50 Gy (2.0 Gy/fraction) to 54–63 Gy (1.6–1.8 Gy/fraction)⁵**

HYPERFRACTIONATED RADIO THERAPY***For >T1 and N+ and patient not eligible for concurrent systemic therapy/RT*****• PTV**

- ▶ **High risk: 76.6–81 Gy (1.1–1.2 Gy/fraction); twice daily Monday–Friday in ~7 weeks**
- ▶ **Low risk: 55 Gy (1.1 Gy/fraction); twice daily Monday–Friday in 5 weeks**

IMRT is recommended for cancers of the nasopharynx to minimize dose to critical structures. Proton therapy can be considered when normal tissue constraints cannot be met by photon-based therapy.¹ See [Principles of Radiation Techniques \(RAD-A\)](#) and [Discussion](#).² Care should be taken to avoid critical neural structures; therefore, 1.8 Gy/fraction can be considered.³ For doses >70 Gy, some clinicians feel that the fractionation should be slightly modified (eg, <2.0 Gy/fraction for at least some of the treatment) to minimize toxicity. An additional 2–3 doses can be added depending on clinical circumstances.⁴ Lee NY, Zhang Q, Pfister DG, et al. Addition of bevacizumab to standard systemic therapy/RT for locoregionally advanced nasopharyngeal carcinoma (RTOG 0615): a phase 2 multi-institutional trial. *Lancet Oncol* 2012;13:172-180.⁵ Suggest 44–50 Gy in sequentially planned IMRT or 54–63 Gy with IMRT dose painting technique (dependent on dose per fraction).⁶ See [Principles of Systemic Therapy for Non-Nasopharyngeal Cancers \(SYST-A\)](#).**Note: This is the NCCN Guidelines: Poland Edition. For definitions, see page DEF-1.****Note: All recommendations are category 2A unless otherwise indicated.****Clinical Trials: NCCN believes that the best management of any patient with cancer is in a clinical trial. Participation in clinical trials is especially encouraged.**

**SYSTEMIC THERAPY FOR NASOPHARYNGEAL CANCERS^a**

- The choice of systemic therapy should be individualized based on patient characteristics (eg, PS, goals of therapy).

Induction^b/Sequential Systemic Therapy**Preferred Regimens**

- Gemcitabine/cisplatin (category 1 for EBV-associated disease, category 2A for non-EBV-associated disease)¹
- Docetaxel/cisplatin/5-FU (dose-adjusted) (category 1 for EBV-associated disease, category 2A for non-EBV-associated disease)²⁻⁴

Other Recommended Regimens

- ▶ Cisplatin/5-FU⁵
- ▶ Docetaxel/cisplatin (category 2B)⁶
- ▶ Following induction, agents used with concurrent systemic therapy/RT typically include weekly cisplatin⁷ or carboplatin⁸

Systemic Therapy/RT Followed by Adjuvant Chemotherapy**Preferred Regimens**

- Cisplatin + RT followed by cisplatin/5-FU^{7,9}

Other Recommended Regimens

- Cisplatin + RT followed by carboplatin/5-FU¹⁰
- Cisplatin + RT without adjuvant chemotherapy^{c,11}
- Cisplatin + RT followed by capecitabine (for T4,N1-3 or any T,N2-3) (category 2B)¹²

Useful in Certain Circumstances

- [Cisplatin + RT followed by carboplatin/5-FU¹⁰](#)
- [Cisplatin + RT without adjuvant chemotherapy^{c,11}](#)
- If cisplatin ineligible or intolerant, carboplatin may be used as an alternative:
 - ▶ Carboplatin + RT followed by carboplatin/5-FU^{8,13}

Reirradiation + Concurrent Systemic Therapy

- Platinum-based regimens (eg, cisplatin, or carboplatin only if cisplatin ineligible/intolerant)^{14,15}

^a The recommendations are based on clinical trial data for those with EBV-associated nasopharynx cancer.

^b The categories of evidence and consensus for induction therapy vary depending on site. ([See disease-specific site in the Head and Neck Table of Contents](#))

Note: This is the NCCN Guidelines: Poland Edition. For definitions, see page DEF-1.

Note: All recommendations are category 2A unless otherwise indicated.

Clinical Trials: NCCN believes that the best management of any patient with cancer is in a clinical trial. Participation in clinical trials is especially encouraged.

Recurrent, Unresectable, Oligometastatic, or Metastatic Disease (with no surgery or RT option)**Preferred Regimens****First-Line^d**

- Cisplatin/gemcitabine (category 1)^{16,17}

Other Recommended Regimens**First-Line^d**

- Combination Therapy
 - ▶ Cisplatin/5-FU^{20,21}
 - ▶ Cisplatin or carboplatin/docetaxel²² or paclitaxel²⁰
 - ▶ Carboplatin/cetuximab²³
 - ▶ Gemcitabine/carboplatin¹
 - ▶ Cisplatin/gemcitabine + PD-1 inhibitor (eg, pembrolizumab or nivolumab)^{18,19}
- Single Agents
 - ▶ Cisplatin^{24,25}
 - ▶ Carboplatin²⁶
 - ▶ Paclitaxel²⁷
 - ▶ Docetaxel^{28,29}
 - ▶ 5-FU²⁵
 - ▶ Methotrexate^{21,30}
 - ▶ Gemcitabine³¹
 - ▶ Capecitabine³²

Subsequent-Line

- [Clinical trial participation](#)
- Immunotherapy
 - ▶ Nivolumab if previously treated, recurrent or metastatic non-keratinizing disease (category 2B)^{33,34}
 - ▶ Pembrolizumab if previously treated, PD-L1-positive, recurrent or metastatic disease (category 2B)³⁵

Useful in Certain Circumstances**Subsequent-Line**

- Pembrolizumab (for TMB-H tumors [≥10 mut/Mb])³⁶

^c Use of cisplatin + RT without adjuvant chemotherapy is a category 3 recommendation for stage T3-4,N1-3,M0 or any T,N2-3,M0 disease; it is a category 2A recommendation for all other stages when indicated.

^d If not previously used, these regimens may be considered in subsequent-line therapy as other recommended regimens.

References



**SYSTEMIC THERAPY FOR NASOPHARYNGEAL CANCERS**
REFERENCES

- ¹ Zhang Y, Chen L, Hu GQ, et al. Gemcitabine and cisplatin induction chemotherapy in nasopharyngeal carcinoma. *N Engl J Med* 2019;381:1124-1135.
- ² Bae WK, Hwang JE, Shim HJ, et al. Phase II study of docetaxel, cisplatin, and 5-FU induction chemotherapy followed by chemoradiotherapy in locoregionally advanced nasopharyngeal cancer. *Cancer Chemother Pharmacol* 2010;65:589-595.
- ³ Chen YP, Tang LL, Yang Q, et al. Induction chemotherapy plus concurrent chemoradiotherapy in endemic nasopharyngeal carcinoma: individual patient data pooled analysis of four randomized trials. *Clin Cancer Res* 2018;24:1824-1833.
- ⁴ Sun Y, Li WF, Chen NY, et al. Induction chemotherapy plus concurrent chemoradiotherapy versus concurrent chemoradiotherapy alone in locoregionally advanced nasopharyngeal carcinoma: a phase 3, multicentre, randomised controlled trial. *Lancet Oncol* 2016;17:1509-1520.
- ⁵ Posner MR, Hershock DM, Blajman CR, et al. Cisplatin and fluorouracil alone or with docetaxel in head and neck cancer. *N Engl J Med* 2007;357:1705-1715.
- ⁶ Hui EP, Ma BB, Leung SF, et al. Randomized phase II trial of concurrent cisplatin-radiotherapy with or without neoadjuvant docetaxel and cisplatin in advanced nasopharyngeal carcinoma. *J Clin Oncol* 2009;27:242-249.
- ⁷ Chan AT, Leung SF, Ngan RK, et al. Overall survival after concurrent cisplatin-radiotherapy compared with radiotherapy alone in locoregionally advanced nasopharyngeal carcinoma. *J Natl Cancer Inst* 2005;97:536-539.
- ⁸ Chitapanarux I, Lorvidhaya V, Kamnerdsupaphon P, et al. Systemic therapy/RT comparing cisplatin versus carboplatin in locally advanced nasopharyngeal cancer: randomised, non-inferiority, open trial. *Eur J Cancer* 2007;43:1399-1406.
- ⁹ Al-Sarraf M, LeBlanc M, Giri PG, et al. Chemoradiotherapy versus radiotherapy in patients with advanced nasopharyngeal cancer: phase III randomized Intergroup study 0099. *J Clin Oncol* 1998;16:1310-1317.
- ¹⁰ Dechaphunkul T, Pruegsanusak K, Sangthawan D, Sunpaweravong P. Concurrent chemoradiotherapy with carboplatin followed by carboplatin and 5-fluorouracil in locally advanced nasopharyngeal carcinoma. *Head Neck Oncol* 2011;3:30.
- ¹¹ Chen L, Hu CS, Chen XZ, et al. Concurrent chemoradiotherapy plus adjuvant chemotherapy versus concurrent chemoradiotherapy alone in patients with locoregionally advanced nasopharyngeal carcinoma: a phase 3 multicentre randomised controlled trial. *Lancet Oncol* 2012;13:163-171.
- ¹² Chen YP, Liu X, Zhou Q, et al. Metronomic capecitabine as adjuvant therapy in locoregionally advanced nasopharyngeal carcinoma: A multicentre, open-label, parallel-group, randomised, controlled, phase 3 trial. *Lancet* 2021;398:303-313.
- ¹³ Denis F, Garaud P, Bardet E, et al. Final results of the 94-01 French Head and Neck Oncology and Radiotherapy Group randomized trial comparing radiotherapy alone with concomitant radiochemotherapy in advanced-stage oropharynx carcinoma. *J Clin Oncol* 2004;22:69-76.
- ¹⁴ Kong F, Zhou J, Du C, et al. Long-term survival and late complications of intensity-modulated radiotherapy for recurrent nasopharyngeal carcinoma. *BMC Cancer* 2018;18:1139.
- ¹⁵ Lee VHF, Kwong DL, Leung T-W, et al. Hyperfractionation compared to standard fractionation in intensity-modulated radiation therapy for patients with locally advanced recurrent nasopharyngeal carcinoma. *Eur Arch Otorhinolaryngol* 2017;274:1067-1078.
- ¹⁶ Jin Y, Cai XY, Shi YX, et al. Comparison of five cisplatin-based regimens frequently used as the first-line protocols in metastatic nasopharyngeal carcinoma. *J Cancer Res Clin Oncol* 2012;138:1717-1725.
- ¹⁷ Hong S, Zhang Y, Yu G, et al. Gemcitabine plus cisplatin versus fluorouracil plus cisplatin as first-line therapy for recurrent or metastatic nasopharyngeal carcinoma: Final overall survival analysis of GEM20110714 phase III study. *J Clin Oncol* 2021;39:3273-3282.
- ¹⁸ Yang Y, Qu S, Li J, et al. Camrelizumab versus placebo in combination with gemcitabine and cisplatin as first-line treatment for recurrent or metastatic nasopharyngeal carcinoma (captain-1st): A multicentre, randomised, double-blind, phase 3 trial. *Lancet Oncol* 2021;22:1162-1174.
- ¹⁹ Mai H-Q, Chen Q-Y, Chen D, et al. Toripalimab or placebo plus chemotherapy as first-line treatment in advanced nasopharyngeal carcinoma: A multicenter randomized phase 3 trial. *Nat Med* 2021;27:1536-1543.
- ²⁰ Gibson MK, Li Y, Murphy B, et al. Randomized phase III evaluation of cisplatin plus fluorouracil versus cisplatin plus paclitaxel in advanced head and neck cancer (E1395): an intergroup trial of the Eastern Cooperative Oncology Group. *J Clin Oncol* 2005;23:3562-3567.

Note: This is the NCCN Guidelines: Poland Edition. For definitions, see page DEF-1.**Note:** All recommendations are category 2A unless otherwise indicated.**Clinical Trials:** NCCN believes that the best management of any patient with cancer is in a clinical trial. Participation in clinical trials is especially encouraged.[Continued](#)**NASO-B**
2 OF 3

**SYSTEMIC THERAPY FOR NASOPHARYNGEAL CANCERS**
REFERENCES

- ²¹ Forastiere AA, Metch B, Schuller DE, et al. Randomized comparison of cisplatin plus fluorouracil and carboplatin plus fluorouracil versus methotrexate in advanced squamous-cell carcinoma of the head and neck: a Southwest Oncology Group study. *J Clin Oncol* 1992;10:1245-1251.
- ²² Samlowski WE, Moon J, Kuebler JP, et al. Evaluation of the combination of docetaxel/carboplatin in patients with metastatic or recurrent squamous cell carcinoma of the head and neck (SCCHN): a Southwest Oncology Group Phase II study. *Cancer Invest* 2007;25:182-188.
- ²³ Chan ATC, Hsu M-M, Goh BC, et al. Multicenter, phase II study of cetuximab in combination with carboplatin in patients with recurrent or metastatic nasopharyngeal carcinoma. *J Clin Oncol* 2005;23:3568-3576.
- ²⁴ Burtress B, Goldwasser MA, Flood W, et al. Phase III randomized trial of cisplatin plus placebo compared with cisplatin plus cetuximab in metastatic/recurrent head and neck cancer: an Eastern Cooperative Oncology Group study. *J Clin Oncol* 2005;23:8646-8654.
- ²⁵ Jacobs C, Lyman G, Velez-Garcia E, et al. A phase III randomized study comparing cisplatin and fluorouracil as single agents and in combination for advanced squamous cell carcinoma of the head and neck. *J Clin Oncol* 1992;10:257-263.
- ²⁶ Al-Sarraf M, Metch B, Kish J, et al. Platinum analogs in recurrent and advanced head and neck cancer: a Southwest Oncology Group and Wayne State University Study. *Cancer Treat Rep* 1987;71:723-726.
- ²⁷ Grau JJ, Caballero M, Verger E, et al. Weekly paclitaxel for platin-resistant stage IV head and neck cancer patients. *Acta Otolaryngol* 2009;129:1294-1299.
- ²⁸ Catimel G, Verweij J, Mattijssen V, et al. Docetaxel (Taxotere): an active drug for the treatment of patients with advanced squamous cell carcinoma of the head and neck. EORTC Early Clinical Trials Group. *Ann Oncol* 1994;5:533-537.
- ²⁹ Guardiola E, Peyrade F, Chaigneau L, et al. Results of a randomised phase II study comparing docetaxel with methotrexate in patients with recurrent head and neck cancer. *Eur J Cancer* 2004;40:2071-2076.
- ³⁰ Stewart JS, Cohen EE, Licitra L, et al. Phase III study of gefitinib compared with intravenous methotrexate for recurrent squamous cell carcinoma of the head and neck [corrected]. *J Clin Oncol* 2009;27:1864-1871.
- ³¹ Zhang L, Zhang Y, Huang P-Y, et al. Phase II clinical study of gemcitabine in the treatment of patients with advanced nasopharyngeal carcinoma after the failure of platinum-based chemotherapy. *Cancer Chemother Pharmacol* 2008;61:33-38.
- ³² Martinez-Trufero J, Isla D, Adansa JC, et al. Phase II study of capecitabine as palliative treatment for patients with recurrent and metastatic squamous head and neck cancer after previous platinum-based treatment. *Br J Cancer* 2010;102:1687-1691.
- ³³ Delord JP, Hollebecque A, de Boer JP, et al. An open-label, multicohort, phase I/II study to evaluate nivolumab in patients with virus-associated tumors (CheckMate 358): Efficacy and safety in recurrent or metastatic (R/M) nasopharyngeal carcinoma (NPC) [abstract]. *J Clin Oncol* 2017;35(suppl 15): Abstract 6025.
- ³⁴ Ma BBY, Lim WT, Goh BC, et al. Antitumor activity of nivolumab in recurrent and metastatic nasopharyngeal carcinoma: an international, multicenter study of the Mayo Clinic Phase 2 Consortium (NCI-9742). *J Clin Oncol* 2018;36:1412-1418.
- ³⁵ Hsu C, Lee SH, Ejadi S, et al. Safety and antitumor activity of pembrolizumab in patients with programmed death-ligand 1-positive nasopharyngeal carcinoma: results of the KEYNOTE-028 study. *J Clin Oncol* 2017;35:4050-4056.
- ³⁶ Marabelle A, Fakih M, Lopez J, et al. Association of tumour mutational burden with outcomes in patients with advanced solid tumours treated with pembrolizumab: prospective biomarker analysis of the multicohort, open-label, phase 2 KEYNOTE-158 study. *Lancet Oncol* 2020;21:1353-1365.

Note: This is the NCCN Guidelines: Poland Edition. For definitions, see page DEF-1.

Note: All recommendations are category 2A unless otherwise indicated.

Clinical Trials: NCCN believes that the best management of any patient with cancer is in a clinical trial. Participation in clinical trials is especially encouraged.

WORKUP^a

- H&P^{b,c} including a complete head and neck exam; mirror and/or fiberoptic examination as clinically indicated *with HD-NBI*
- Biopsy of primary site or FNA of the neck^d
- CT with contrast and thin angled cuts through larynx and/or MRI with contrast of primary and neck^e
- EUA with endoscopy
- As clinically indicated:
 - ▶ Chest CT (with or without contrast)^e
 - ▶ Consider FDG PET/CT^e
 - ▶ Preanesthesia studies
 - ▶ Pulmonary function evaluation for conservation surgery candidates
 - ▶ Consider videostrobe for select patients
 - ▶ Dental evaluation^f
 - ▶ Nutrition, speech and swallowing evaluation/therapy^g
 - ▶ Audiogram
 - ▶ Smoking cessation counseling^b
 - ▶ Fertility/reproductive counseling^h

Multidisciplinary consultation* as clinically indicated

CLINICAL STAGING

Carcinoma in situ

Amenable to larynx-preserving (conservation) surgery (T1–T2,N0 or select T3,N0)ⁱ

T3 requiring (amenable to) total laryngectomy (N0–1)

T3 requiring (amenable to) total laryngectomy (N2–3)

T4a disease

T4b,N0–3 or Unresectable nodal disease or Unfit for surgery

Metastatic (M1) disease at initial presentation

TREATMENT OF PRIMARY AND NECK

[See Treatment \(GLOT-2\)](#)

[See Treatment \(GLOT-2\)](#)

[See Treatment of Primary and Neck \(GLOT-3\)](#)

[See Treatment of Primary and Neck \(GLOT-4\)](#)

[See Treatment of Primary and Neck \(GLOT-6\)](#)

[See Treatment of Very Advanced Head and Neck Cancer \(ADV-1\)](#)

[See Treatment of Very Advanced Head and Neck Cancer \(ADV-2\)](#)

* In Poland, multidisciplinary consultation is required for all oncological patients by the National Health Fund.

^a Complete workup may not be indicated for Tis,T1, but history and physical examination and biopsy are required. Direct laryngoscopy under anesthesia is generally recommended for all cases.

^b H&P should include documentation and quantification (pack years smoked) of tobacco use history. All current smokers should be advised to quit smoking, and former smokers should be advised to remain abstinent from smoking. For additional cessation support, refer to the Patient/Provider Smoking Cessation Resources in the [NCCN Guidelines for Smoking Cessation](#).

^c Screen for depression ([See NCCN Guidelines for Distress Management](#)).

^d Image-guided (US or CT) needle biopsy of cystic neck nodes may offer better diagnostic yield than FNA by palpation alone for initial diagnosis in this setting. *Before treatment, tissue biopsy should be obtained.*

^e [See Principles of Imaging \(IMG-A\)](#).

^f [See Principles of Dental Evaluation and Management \(DENT-A\)](#).

^g [See Principles of Nutrition: Management and Supportive Care \(NUTR-A\)](#).

^h See fertility and reproductive endocrine considerations in the [NCCN Guidelines for Adolescent and Young Adult \(AYA\) Oncology](#).

ⁱ Nodal disease in such glottic tumors is rare. [See Discussion](#).

Note: This is the NCCN Guidelines: Poland Edition. For definitions, see page DEF-1.

Note: All recommendations are category 2A unless otherwise indicated.

Clinical Trials: NCCN believes that the best management of any patient with cancer is in a clinical trial. Participation in clinical trials is especially encouraged.



NCCN Guidelines Version 2.2022: Poland Edition

Cancer of the Glottic Larynx



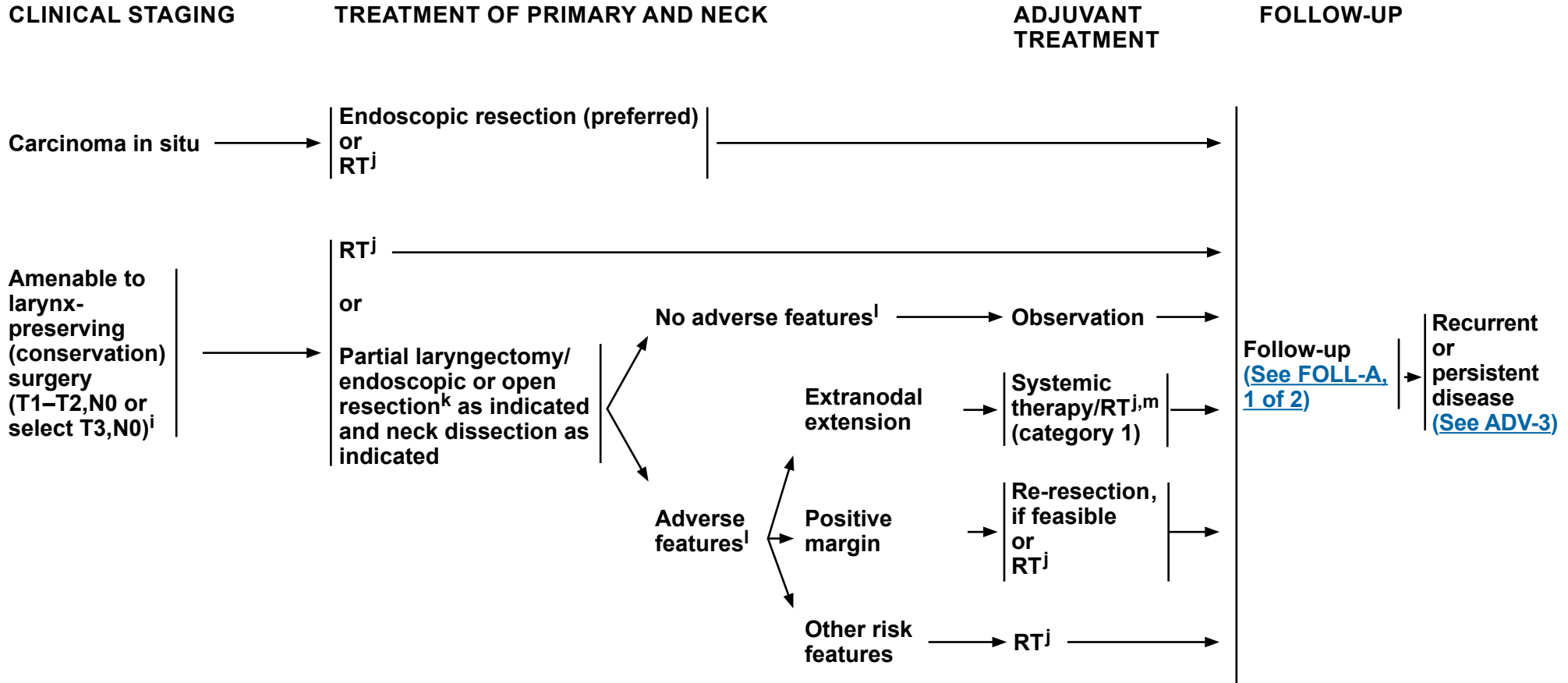

ⁱ Nodal disease in such glottic tumors is rare. [See Discussion](#).

^j [See Principles of Radiation Therapy \(GLOT-A\)](#).

^k [See Principles of Surgery \(SURG-A\)](#).

^l Adverse features: extranodal extension, positive margins, close margins, pT4 primary, pN2 or pN3 nodal disease, perineural invasion, vascular invasion, lymphatic invasion ([See Discussion](#)).

^m [See Principles of Systemic Therapy for Non-Nasopharyngeal Cancers \(SYST-A\)](#).

Note: This is the NCCN Guidelines: Poland Edition. For definitions, see page DEF-1.

Note: All recommendations are category 2A unless otherwise indicated.

Clinical Trials: NCCN believes that the best management of any patient with cancer is in a clinical trial. Participation in clinical trials is especially encouraged.





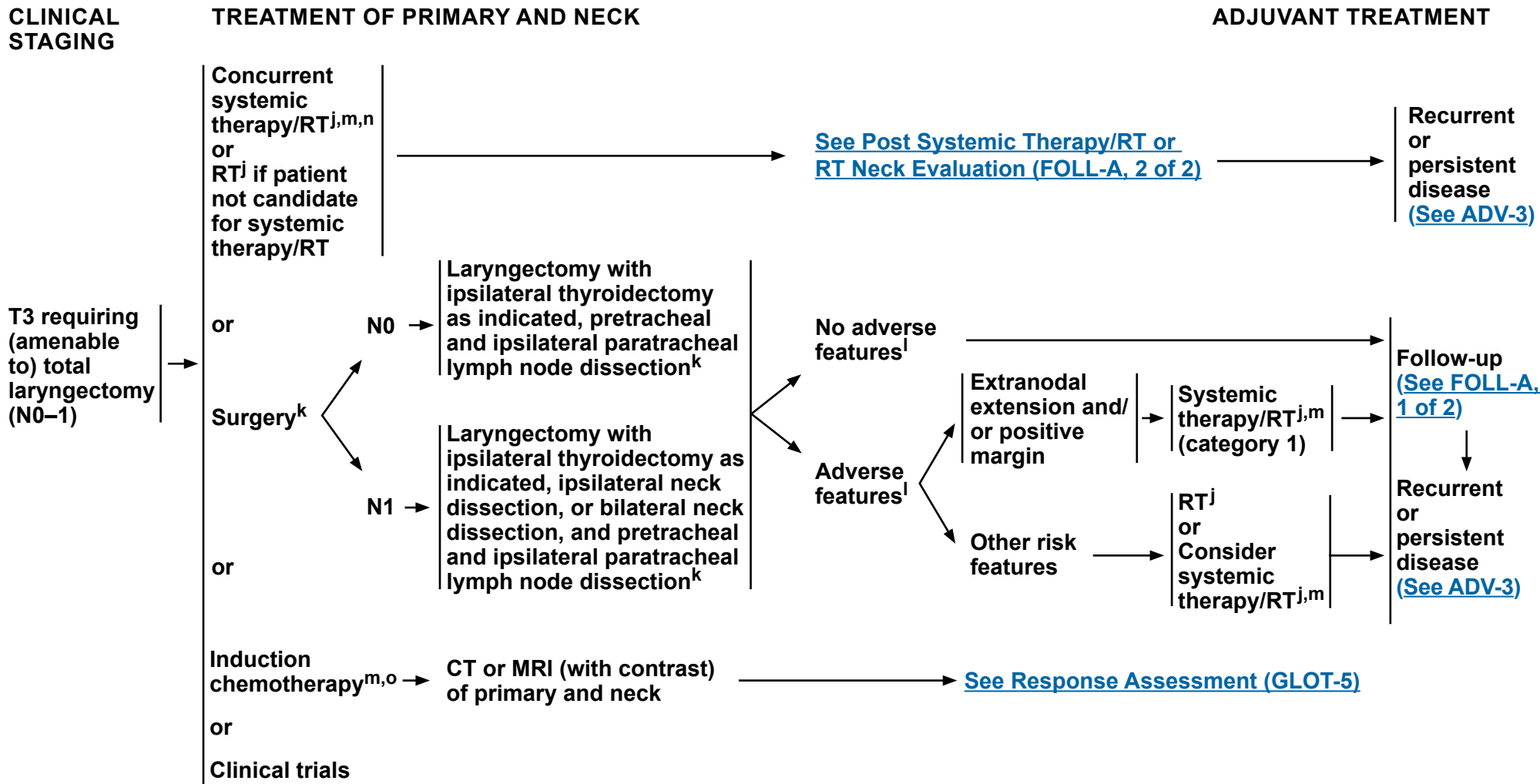

^j See Principles of Radiation Therapy (GLOT-A).

^k See Principles of Surgery (SURG-A).

^l Adverse features: extranodal extension, positive margins, close margins, pT4 primary, pN2 or pN3 nodal disease, perineural invasion, vascular invasion, lymphatic invasion (See Discussion).

^m See Principles of Systemic Therapy for Non-Nasopharyngeal Cancers (SYST-A).

ⁿ When using concurrent systemic therapy/RT, the preferred agent is cisplatin (category 1). See Principles of Systemic Therapy for Non-Nasopharyngeal Cancers (SYST-A).

^o See Discussion on induction chemotherapy.

Note: This is the NCCN Guidelines: Poland Edition. For definitions, see page DEF-1.

Note: All recommendations are category 2A unless otherwise indicated.

Clinical Trials: NCCN believes that the best management of any patient with cancer is in a clinical trial. Participation in clinical trials is especially encouraged.





CLINICAL STAGING

TREATMENT OF PRIMARY AND NECK

ADJUVANT TREATMENT



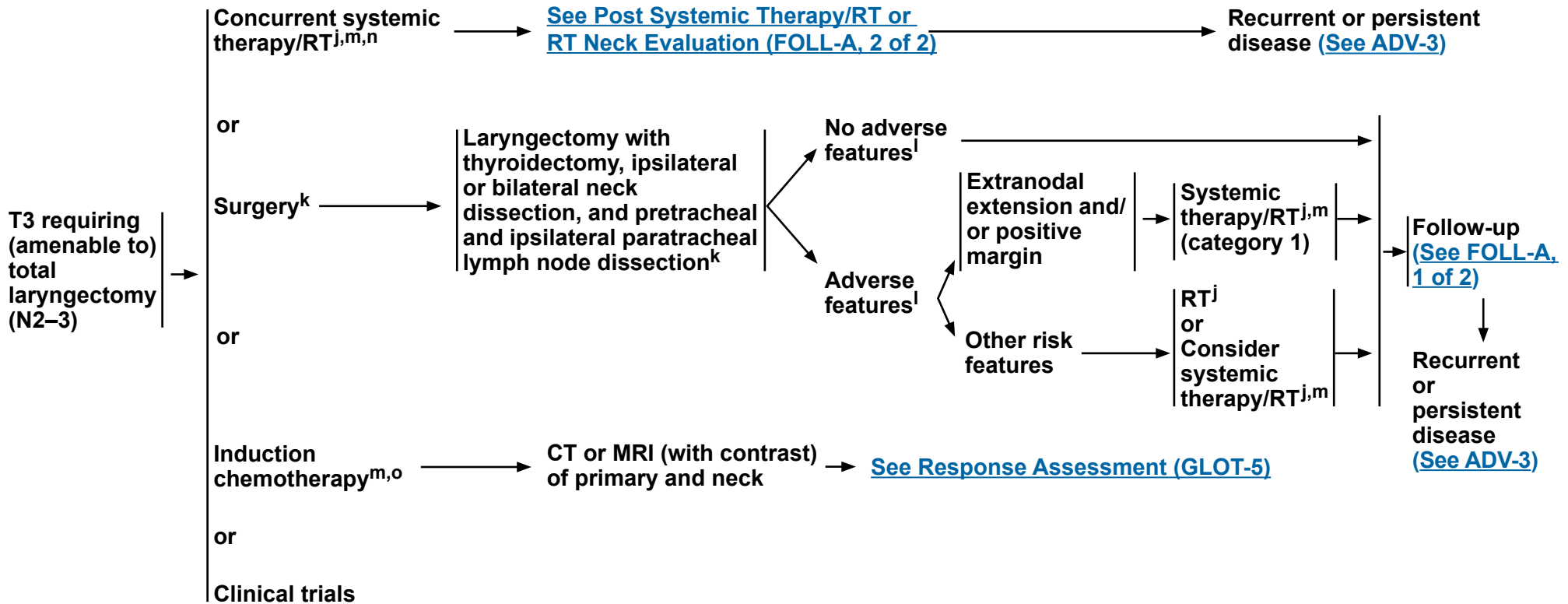

^j See Principles of Radiation Therapy (GLOT-A).

^k See Principles of Surgery (SURG-A).

^l Adverse features: extranodal extension, positive margins, close margins, pT4 primary, pN2 or pN3 nodal disease, perineural invasion, vascular invasion, lymphatic invasion (See Discussion).

^m See Principles of Systemic Therapy for Non-Nasopharyngeal Cancers (SYST-A).

ⁿ When using concurrent systemic therapy/RT, the preferred agent is cisplatin (category 1). See Principles of Systemic Therapy for Non-Nasopharyngeal Cancers (SYST-A).

^o See Discussion on induction chemotherapy.

Note: This is the NCCN Guidelines: Poland Edition. For definitions, see page DEF-1.

Note: All recommendations are category 2A unless otherwise indicated.

Clinical Trials: NCCN believes that the best management of any patient with cancer is in a clinical trial. Participation in clinical trials is especially encouraged.





RESPONSE ASSESSMENT



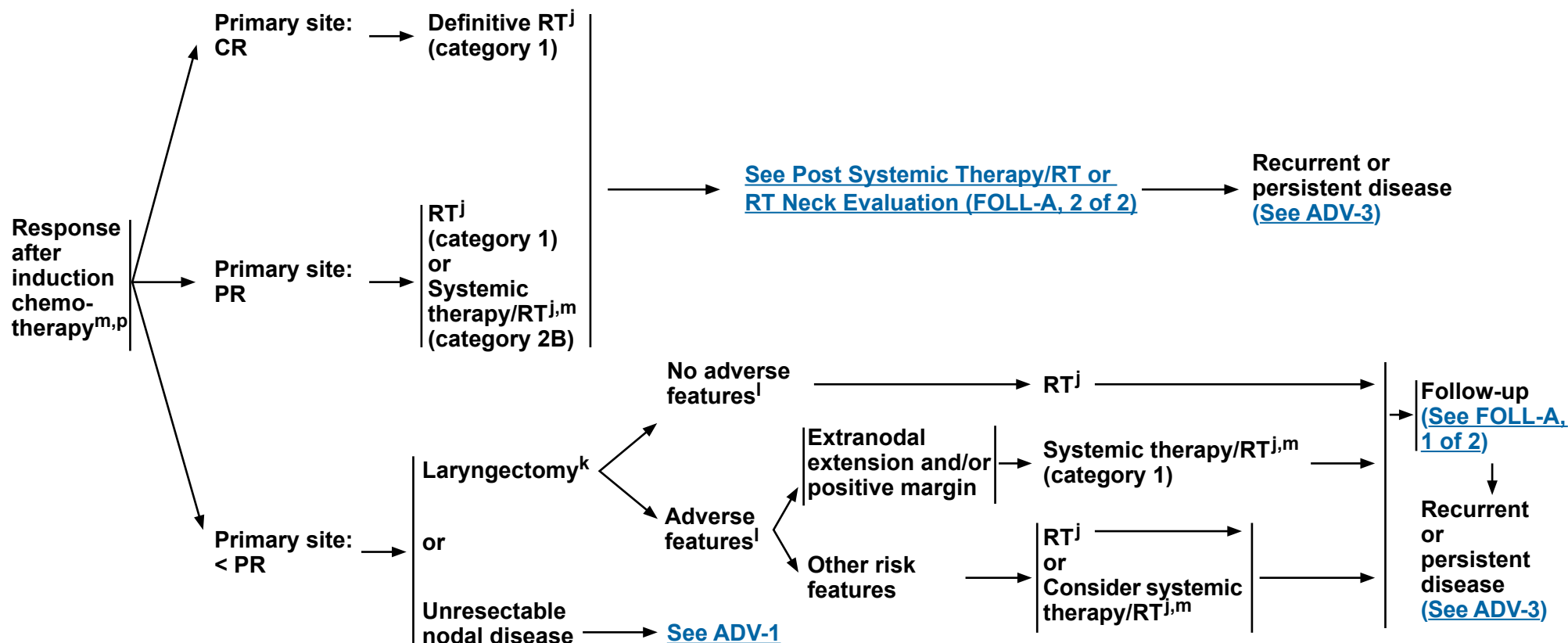

^j See Principles of Radiation Therapy (GLOT-A).

^k See Principles of Surgery (SURG-A).

^l Adverse features: extranodal extension, positive margins, close margins, pT4 primary, pN2 or pN3 nodal disease, perineural invasion, vascular invasion, lymphatic invasion (See Discussion).

^m See Principles of Systemic Therapy for Non-Nasopharyngeal Cancers (SYST-A).

^p In randomized clinical trials, assessment of response has been done after 2 or 3 cycles.

Note: This is the NCCN Guidelines: Poland Edition. For definitions, see page DEF-1.

Note: All recommendations are category 2A unless otherwise indicated.

Clinical Trials: NCCN believes that the best management of any patient with cancer is in a clinical trial. Participation in clinical trials is especially encouraged.





NCCN Guidelines Version 2.2022: Poland Edition

Cancer of the Glottic Larynx



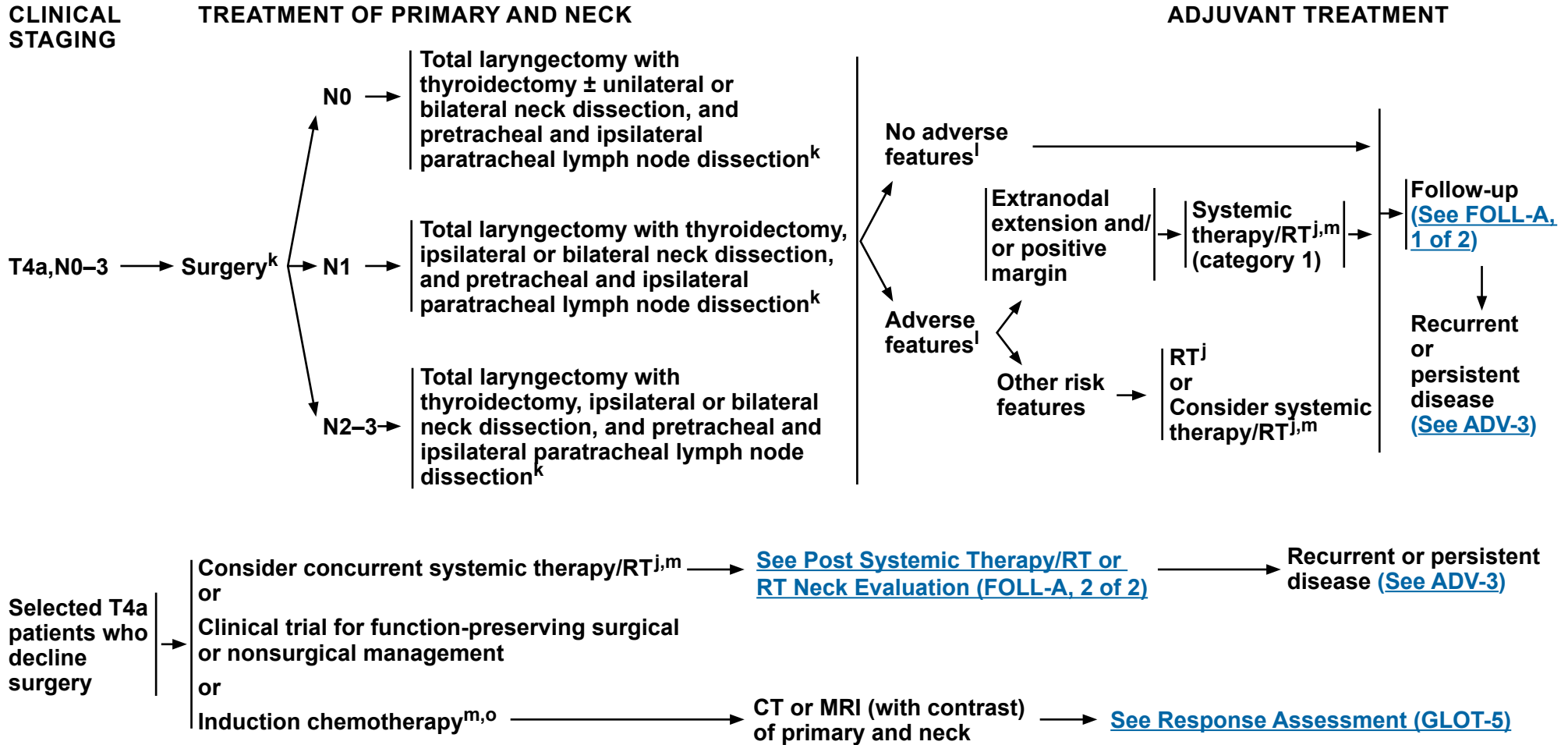

^j See Principles of Radiation Therapy (GLOT-A).

^k See Principles of Surgery (SURG-A).

^l Adverse features: extranodal extension, positive margins, close margins, pT4 primary, pN2 or pN3 nodal disease, perineural invasion, vascular invasion, lymphatic invasion (See Discussion).

^m See Principles of Systemic Therapy for Non-Nasopharyngeal Cancers (SYST-A).

^o See Discussion on induction chemotherapy.

Note: This is the NCCN Guidelines: Poland Edition. For definitions, see page DEF-1.

Note: All recommendations are category 2A unless otherwise indicated.

Clinical Trials: NCCN believes that the best management of any patient with cancer is in a clinical trial. Participation in clinical trials is especially encouraged.



**PRINCIPLES OF RADIATION THERAPY¹****DEFINITIVE:****RT Alone**

- Tis,N0: 60.75 Gy (2.25 Gy/fraction) to 66 Gy (2.0 Gy/fraction)
- T1,N0:
 - ▶ 63 Gy (2.25 Gy/fraction, preferred) to 66 Gy (2.0 Gy/fraction)
 - or
 - ▶ 50 Gy (3.12 Gy/fraction) to 52 Gy (3.28 Gy/fraction)²
- T2,N0: 65.25 (2.25 Gy/fraction) to 70 Gy (2.0 Gy/fraction)
- ≥T2,N1:
 - ▶ PTV
 - ◇ High risk: Primary tumor and involved lymph nodes [this includes possible local subclinical infiltration at the primary site and at the high-risk level lymph node(s)]
 - Fractionation: 66 Gy (2.2 Gy/fraction) to 70 Gy (2.0 Gy/fraction); daily Monday–Friday in 6–7 weeks³
 - Concomitant boost accelerated RT:
 - 72 Gy/6 weeks (1.8 Gy/fraction, large field; 1.5 Gy boost as second daily fraction during last 12 treatment days)
 - 66–70 Gy (2.0 Gy/fraction; 6 fractions/wk accelerated)
 - Hyperfractionation: 79.2–81.6 Gy/7 weeks (1.2 Gy/fraction, twice daily)
 - CTV for high risk: 60 Gy (2.0 Gy/fraction)

- ◇ Low to intermediate risk: Sites of suspected subclinical spread
 - 54–63 Gy (1.6–1.8 1.8–2.0 Gy/fraction)⁴
 - Intermediate risk: 60 Gy (2.0 Gy/fraction)
 - Low risk: 50 Gy (2.0 Gy/fraction)
 - CTV for low risk: 54 Gy (1.8 Gy/fraction)
- ◇ SIB-IMRT: 66 Gy (2.2 Gy/fraction)

CONCURRENT SYSTEMIC THERAPY/RT:^{5,6}**• PTV**

- ▶ High risk: Typically 70 Gy (2.0 Gy/fraction)
- ▶ Low to intermediate risk: ~~44–50 Gy (2.0 Gy/fraction)~~ to 54–63 Gy (1.6–1.8 1.8–2.0 Gy/fraction)⁴

Either IMRT or 3D-CRT is recommended.

¹ See [Principles of Radiation Techniques \(RAD-A\)](#) and [Discussion](#).

² Gowda RV, Henk JM, Mais KL, et al. Three weeks radiotherapy for T1 glottic cancer: the Christie and Royal Marsden Hospital Experience. *Radiother Oncol* 2003;68:105-111.

³ For doses >70 Gy, some clinicians feel that the fractionation should be slightly modified (eg, <2.0 Gy/fraction for at least some of the treatment) to minimize toxicity. An additional 2–3 doses can be added depending on clinical circumstances.

⁴ Suggest 44–50 Gy in 3D-CRT and sequentially planned IMRT or 54–63 Gy with IMRT dose painting technique (dependent on dose per fraction).

⁵ See [Principles of Systemic Therapy for Non-Nasopharyngeal Cancers \(SYST-A\)](#).

⁶ Based on published data, concurrent systemic therapy/RT most commonly uses conventional fractionation at 2.0 Gy per fraction to a typical dose of 70 Gy in 7 weeks with single-agent cisplatin given every 3 weeks at 100 mg/m²; 2–3 cycles of chemotherapy are used depending on the radiation fractionation scheme (RTOG 0129) (Ang KK, Harris J, Wheeler R, et al. Human papillomavirus and survival of patients with oropharyngeal cancer. *N Engl J Med* 2010;363:24-35). When carboplatin and 5-FU are used, then the recommended regimen is standard fractionation plus 3 cycles of chemotherapy. [Bourhis J, Sire C, Graff P, et al. Concomitant chemoradiotherapy versus acceleration of radiotherapy with or without concomitant chemotherapy in locally advanced head and neck carcinoma (GORTEC 99-02): an open-label phase 3 randomised trial. *Lancet Oncol* 2012;13:145-153]. Other fraction sizes (eg, 1.8 Gy, conventional), multiagent chemotherapy, other dosing schedules of cisplatin, or altered fractionation with chemotherapy are efficacious, and there is no consensus on the optimal approach. In general, the use of concurrent systemic therapy/RT carries a high toxicity burden; altered fractionation or multiagent chemotherapy will likely further increase the toxicity burden. For any systemic therapy/RT approach, close attention should be paid to published reports for the specific chemotherapy agent, dose, and schedule of administration. Systemic therapy/RT should be performed by an experienced team and should include substantial supportive care.

Note: This is the NCCN Guidelines: Poland Edition. For definitions, see page DEF-1.

Note: All recommendations are category 2A unless otherwise indicated.

Clinical Trials: NCCN believes that the best management of any patient with cancer is in a clinical trial. Participation in clinical trials is especially encouraged.





PRINCIPLES OF RADIATION THERAPY¹

POSTOPERATIVE:

RT or Concurrent Systemic Therapy/RT^{5,7-10}

- Preferred interval between resection and postoperative RT is ≤6 weeks.
- PTV
 - ▶ **Intermediate to high risk:** Adverse features such as positive margins (See footnote m on [GLOT-3](#)).
 - ◊ **60–66 Gy (2.0 Gy/fraction);** daily Monday–Friday in 6–6.5 weeks
 - ▶ **Low to intermediate risk:** Sites of suspected subclinical spread
 - ◊ **44–50 Gy (2.0 Gy/fraction) to 54–63 Gy (1.6–1.8 1.8–2.0 Gy/fraction)**⁴

Either IMRT or 3D-CRT is recommended.

¹ See [Principles of Radiation Techniques \(RAD-A\)](#) and [Discussion](#).

⁴ Suggest 44–50 Gy in 3D-CRT and sequentially planned IMRT or 54–63 Gy with IMRT dose painting technique (dependent on dose per fraction).

⁵ See [Principles of Systemic Therapy for Non-Nasopharyngeal Cancers \(SYST-A\)](#).

⁷ Bernier J, Domenge C, Ozsahin M, et al. Postoperative irradiation with or without concomitant chemotherapy for locally advanced head and neck cancer. *N Engl J Med* 2004;350:1945-1952.

⁸ Cooper JS, Pajak TF, Forastiere AA, et al. Postoperative concurrent radiotherapy and chemotherapy for high-risk squamous-cell carcinoma of the head and neck. *N Engl J Med* 2004;350:1937-1944.

⁹ Bernier J, Cooper JS, Pajak TF, et al. Defining risk levels in locally advanced head and neck cancers: A comparative analysis of concurrent postoperative radiation plus chemotherapy trials of the EORTC (#22931) and RTOG (#9501). *Head Neck* 2005;27:843-850.

¹⁰ Cooper JS, Zhang Q, Pajak TF, et al. Long-term follow-up of the RTOG 9501/intergroup phase III trial: postoperative concurrent radiation therapy and chemotherapy in high-risk squamous cell carcinoma of the head and neck. *Int J Radiat Oncol Biol Phys* 2012;84:1198-1205.

Note: This is the NCCN Guidelines: Poland Edition. For definitions, see page [DEF-1](#).

Note: All recommendations are category 2A unless otherwise indicated.

Clinical Trials: NCCN believes that the best management of any patient with cancer is in a clinical trial. Participation in clinical trials is especially encouraged.





WORKUP

- H&P^{a,b} including a complete head and neck exam; mirror and/or fiberoptic examination as clinically indicated *with HD-NBI*
- Biopsy of primary site or FNA of the neck^c
- CT with contrast and thin angled cuts through larynx and/or MRI of primary and neck^d
- Consider FDG PET/CT^d
- EUA with endoscopy
- Chest CT (with or without contrast) as clinically indicated^d
- As clinically indicated:
 - ▶ Preanesthesia studies
 - ▶ Consider pulmonary function tests for conservation surgery candidates
 - ▶ Consider videostrobe for select patients
 - ▶ Dental evaluation^e
 - ▶ Nutrition, speech and swallowing evaluation/therapy^f
 - ▶ Audiogram
 - ▶ Smoking cessation counseling^a
 - ▶ Fertility/reproductive counseling^g
- Multidisciplinary consultation* as indicated

CLINICAL STAGING



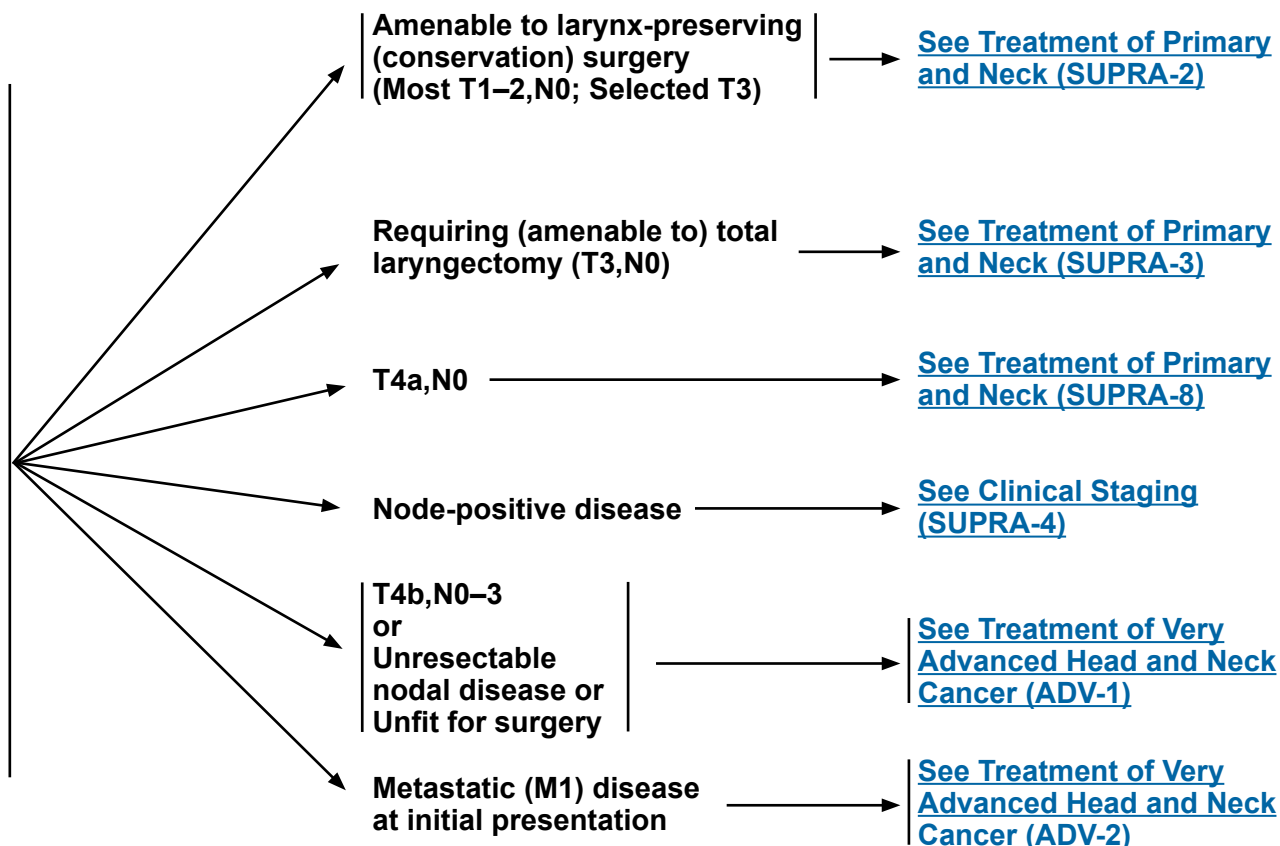

* In Poland, multidisciplinary consultation is required for all oncological patients by the National Health Fund.

^a H&P should include documentation and quantification (pack years smoked) of tobacco use history. All current smokers should be advised to quit smoking, and former smokers should be advised to remain abstinent from smoking. For additional cessation support, refer to the Patient/Provider Smoking Cessation Resources in the [NCCN Guidelines for Smoking Cessation](#).

^b Screen for depression ([See NCCN Guidelines for Distress Management](#)).

^c Image-guided (US or CT) needle biopsy of cystic neck nodes may offer better diagnostic yield than FNA by palpation alone for initial diagnosis in this setting. *Before treatment, tissue biopsy should be obtained.*

^d [See Principles of Imaging \(IMG-A\)](#).

^e [See Principles of Dental Evaluation and Management \(DENT-A\)](#).

^f [See Principles of Nutrition: Management and Supportive Care \(NUTR-A\)](#).

^g See fertility and reproductive endocrine considerations in the [NCCN Guidelines for Adolescent and Young Adult \(AYA\) Oncology](#).

Note: This is the NCCN Guidelines: Poland Edition. For definitions, see page DEF-1.

Note: All recommendations are category 2A unless otherwise indicated.

Clinical Trials: NCCN believes that the best management of any patient with cancer is in a clinical trial. Participation in clinical trials is especially encouraged.



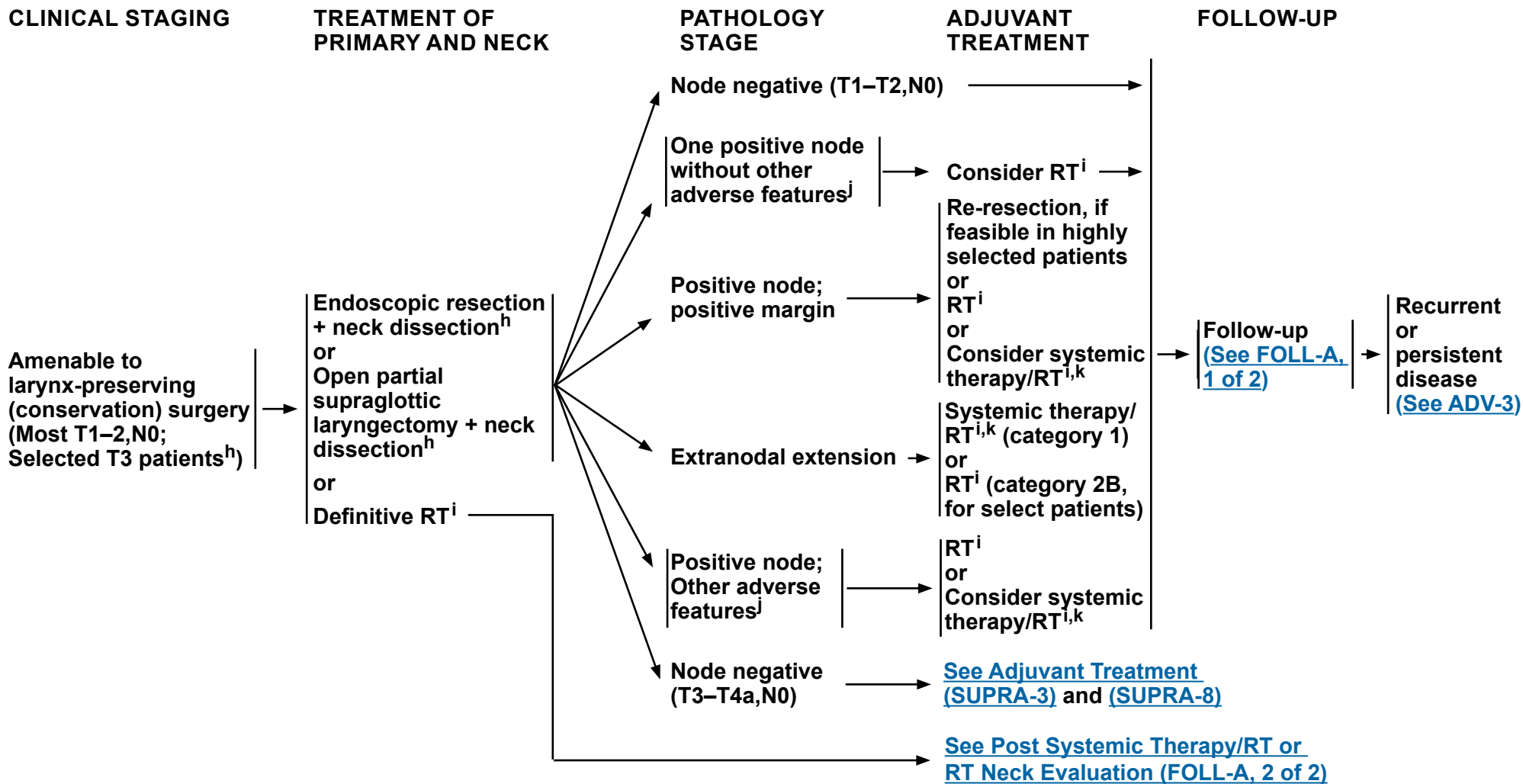

^h See [Principles of Surgery \(SURG-A\)](#).

ⁱ See [Principles of Radiation Therapy \(SUPRA-A\)](#).

^j Adverse features: extranodal extension, positive margins, close margins, pT3 or pT4 primary, pN2 or pN3 nodal disease, perineural invasion, vascular invasion, lymphatic invasion (See [Discussion](#)).

^k See [Principles of Systemic Therapy for Non-Nasopharyngeal Cancers \(SYST-A\)](#).

Note: This is the NCCN Guidelines: Poland Edition. For definitions, see page [DEF-1](#).

Note: All recommendations are category 2A unless otherwise indicated.

Clinical Trials: NCCN believes that the best management of any patient with cancer is in a clinical trial. Participation in clinical trials is especially encouraged.





NCCN Guidelines Version 2.2022: Poland Edition

Cancer of the Supraglottic Larynx

CLINICAL STAGING

TREATMENT OF PRIMARY AND NECK

ADJUVANT TREATMENT



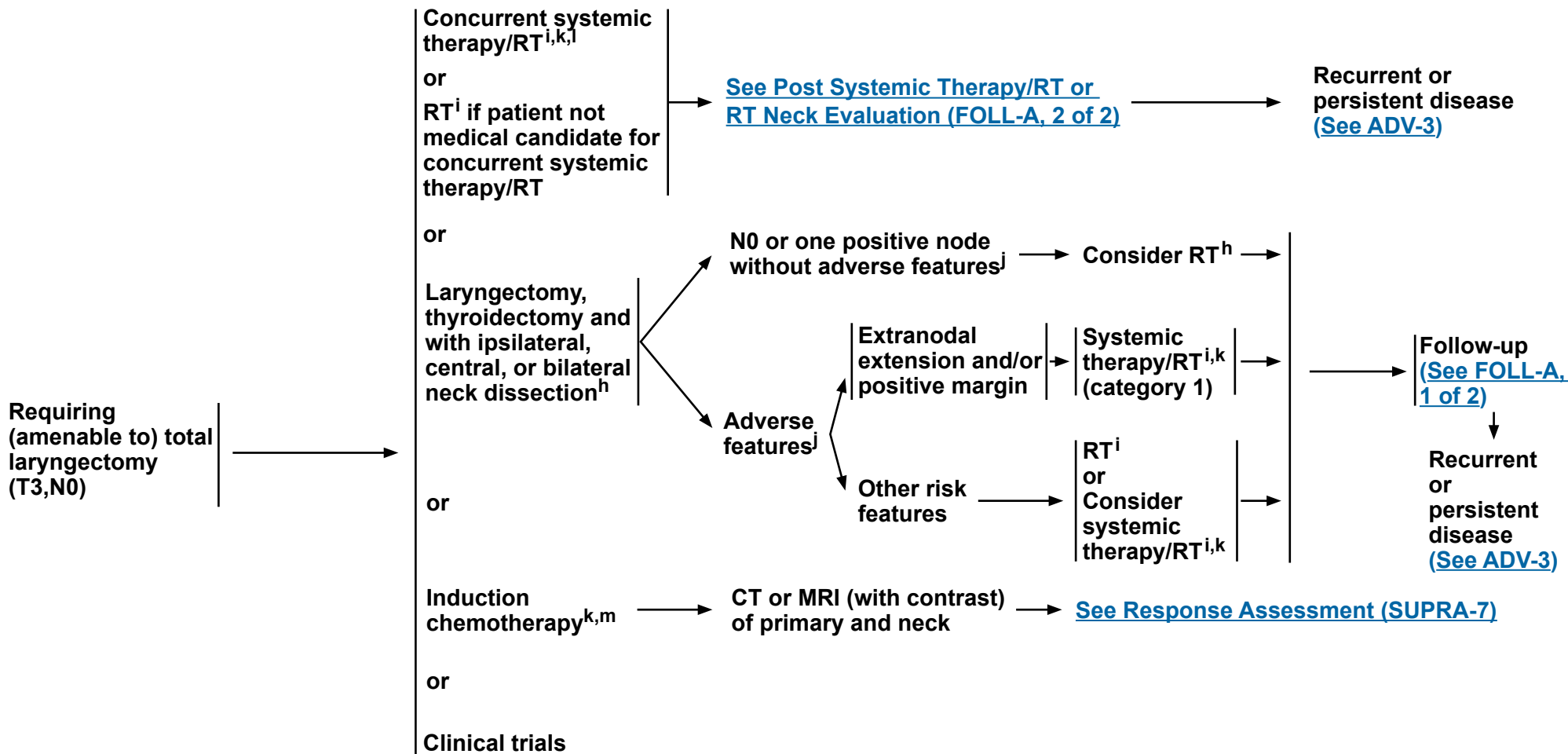

^h See Principles of Surgery (SURG-A).

ⁱ See Principles of Radiation Therapy (SUPRA-A).

^j Adverse features: extranodal extension, positive margins, close margins, pT3 or pT4 primary, pN2 or pN3 nodal disease, perineural invasion, vascular invasion, lymphatic invasion (See Discussion).

^k See Principles of Systemic Therapy for Non-Nasopharyngeal Cancers (SYST-A).

^l When using concurrent systemic therapy/RT, the preferred agent is cisplatin (category 1). See Principles of Systemic Therapy for Non-Nasopharyngeal Cancers (SYST-A).

^m See Discussion on induction chemotherapy.

Note: This is the NCCN Guidelines: Poland Edition. For definitions, see page DEF-1.

Note: All recommendations are category 2A unless otherwise indicated.

Clinical Trials: NCCN believes that the best management of any patient with cancer is in a clinical trial. Participation in clinical trials is especially encouraged.





CLINICAL STAGING



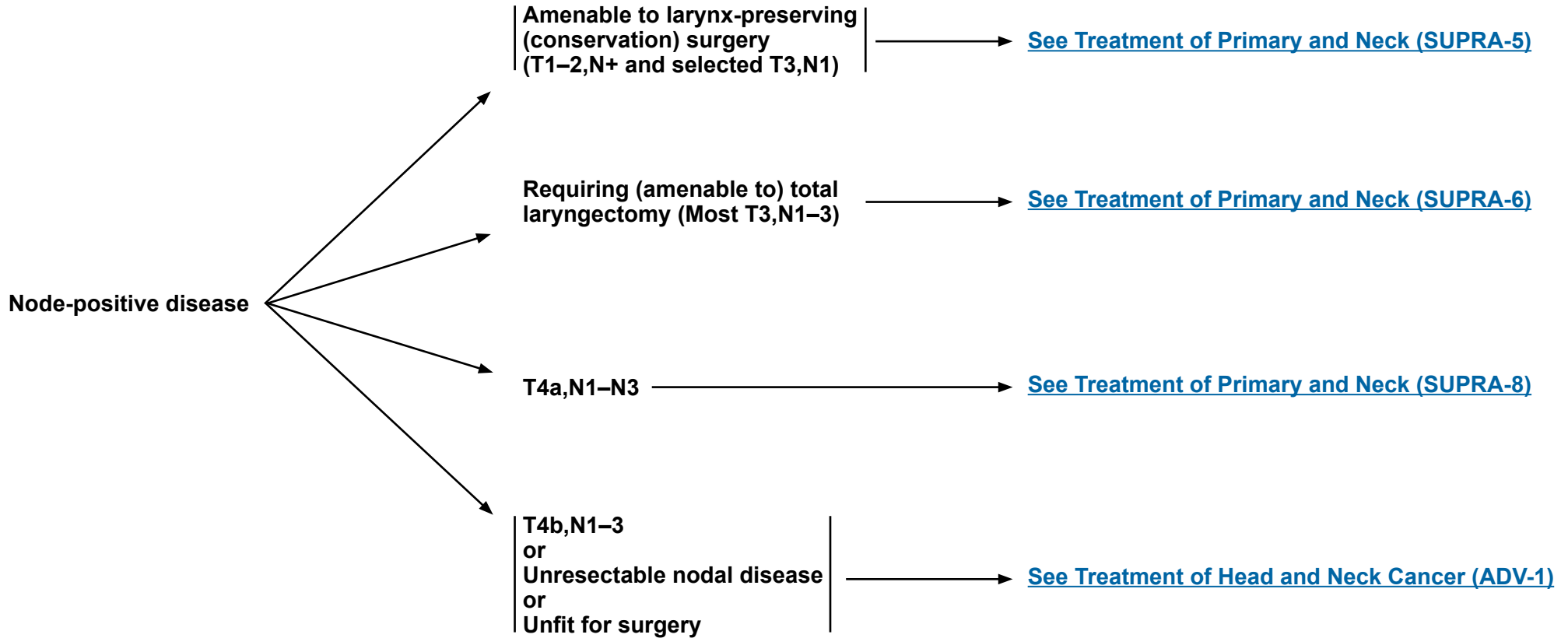

Note: This is the NCCN Guidelines: Poland Edition. For definitions, see page DEF-1.

Note: All recommendations are category 2A unless otherwise indicated.

Clinical Trials: NCCN believes that the best management of any patient with cancer is in a clinical trial. Participation in clinical trials is especially encouraged.



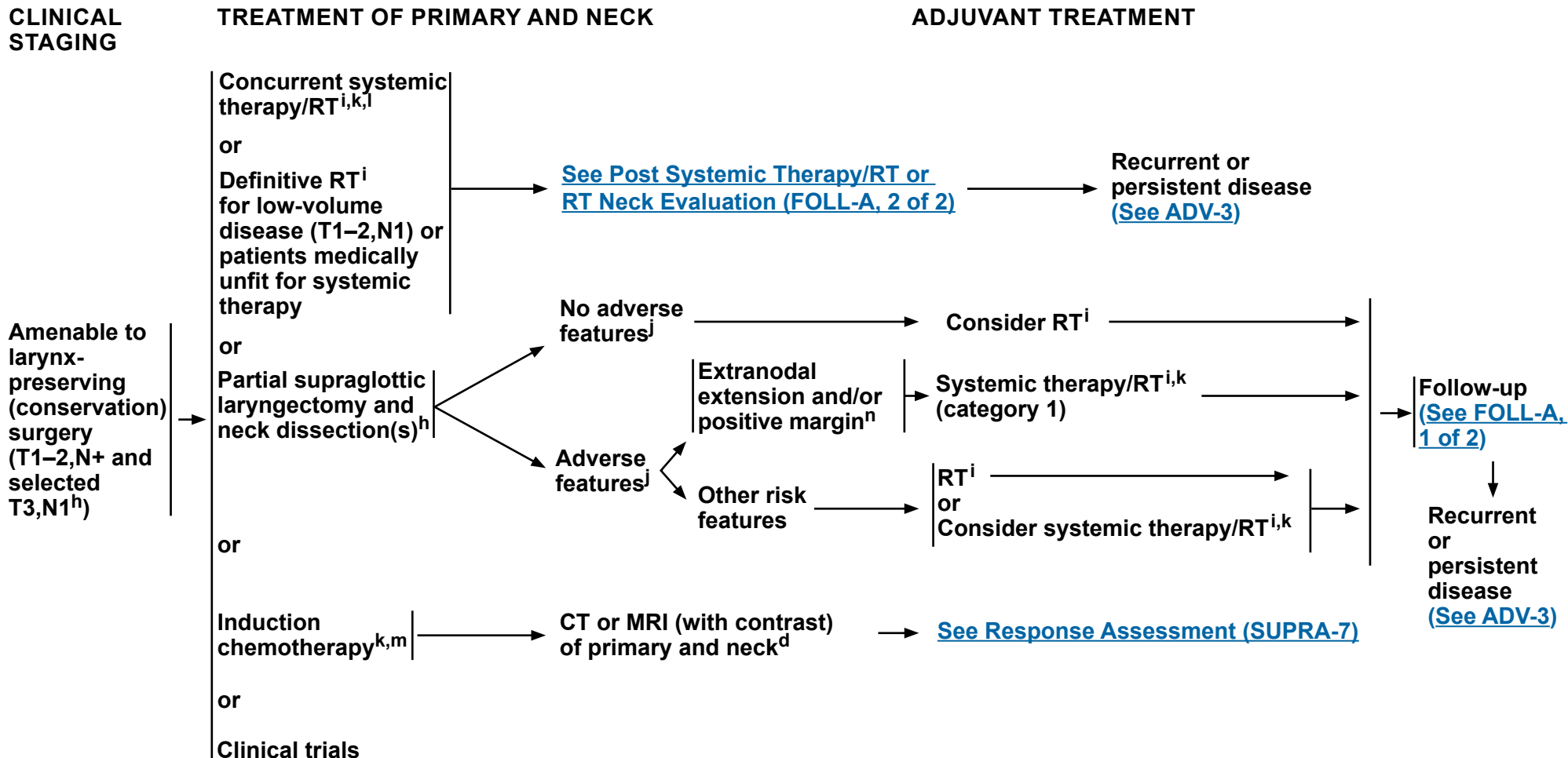

^d See Principles of Imaging (IMG-A).

^h See Principles of Surgery (SURG-A).

ⁱ See Principles of Radiation Therapy (SUPRA-A).

^j Adverse features: extranodal extension, positive margins, close margins, pT3 or pT4 primary, pN2 or pN3 nodal disease, perineural invasion, vascular invasion, lymphatic invasion (See Discussion).

^k See Principles of Systemic Therapy for Non-Nasopharyngeal Cancers (SYST-A).

^l When using concurrent systemic therapy/RT, the preferred agent is cisplatin (category 1). See Principles of Systemic Therapy for Non-Nasopharyngeal Cancers (SYST-A).

^m See Discussion on induction chemotherapy.

ⁿ In highly select patients, re-resection (if negative margins are feasible and can be achieved without total laryngectomy) where it would potentially change the subsequent indication for chemotherapy.

Note: This is the NCCN Guidelines: Poland Edition. For definitions, see page DEF-1.

Note: All recommendations are category 2A unless otherwise indicated.

Clinical Trials: NCCN believes that the best management of any patient with cancer is in a clinical trial. Participation in clinical trials is especially encouraged.



NCCN Guidelines Version 2.2022: Poland Edition

Cancer of the Supraglottic Larynx

CLINICAL STAGING

TREATMENT OF PRIMARY AND NECK

ADJUVANT TREATMENT



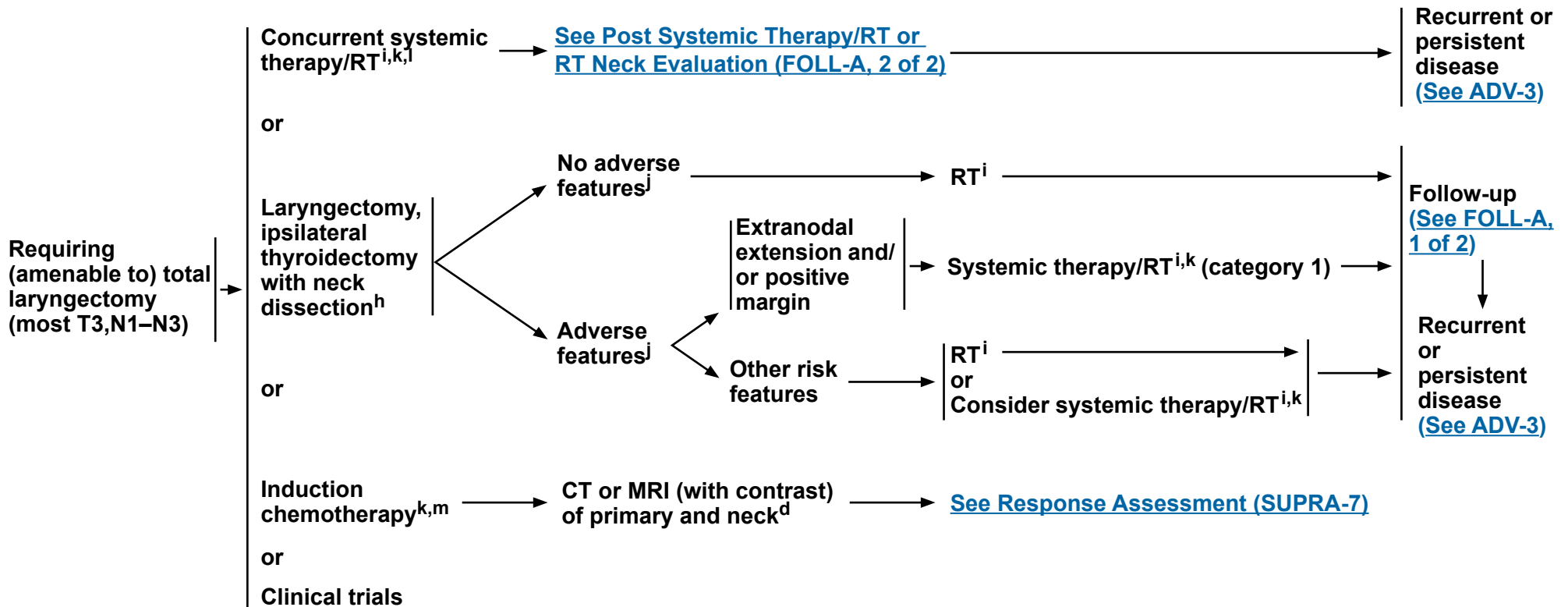

^d See Principles of Imaging (IMG-A).

^h See Principles of Surgery (SURG-A).

ⁱ See Principles of Radiation Therapy (SUPRA-A).

^j Adverse features: extranodal extension, positive margins, close margins, pT3 or pT4 primary, pN2 or pN3 nodal disease, perineural invasion, vascular invasion, lymphatic invasion (See Discussion).

^k See Principles of Systemic Therapy for Non-Nasopharyngeal Cancers (SYST-A).

^l When using concurrent systemic therapy/RT, the preferred agent is cisplatin (category 1). See Principles of Systemic Therapy for Non-Nasopharyngeal Cancers (SYST-A).

^m See Discussion on induction chemotherapy.

Note: This is the NCCN Guidelines: Poland Edition. For definitions, see page DEF-1.

Note: All recommendations are category 2A unless otherwise indicated.

Clinical Trials: NCCN believes that the best management of any patient with cancer is in a clinical trial. Participation in clinical trials is especially encouraged.





RESPONSE ASSESSMENT



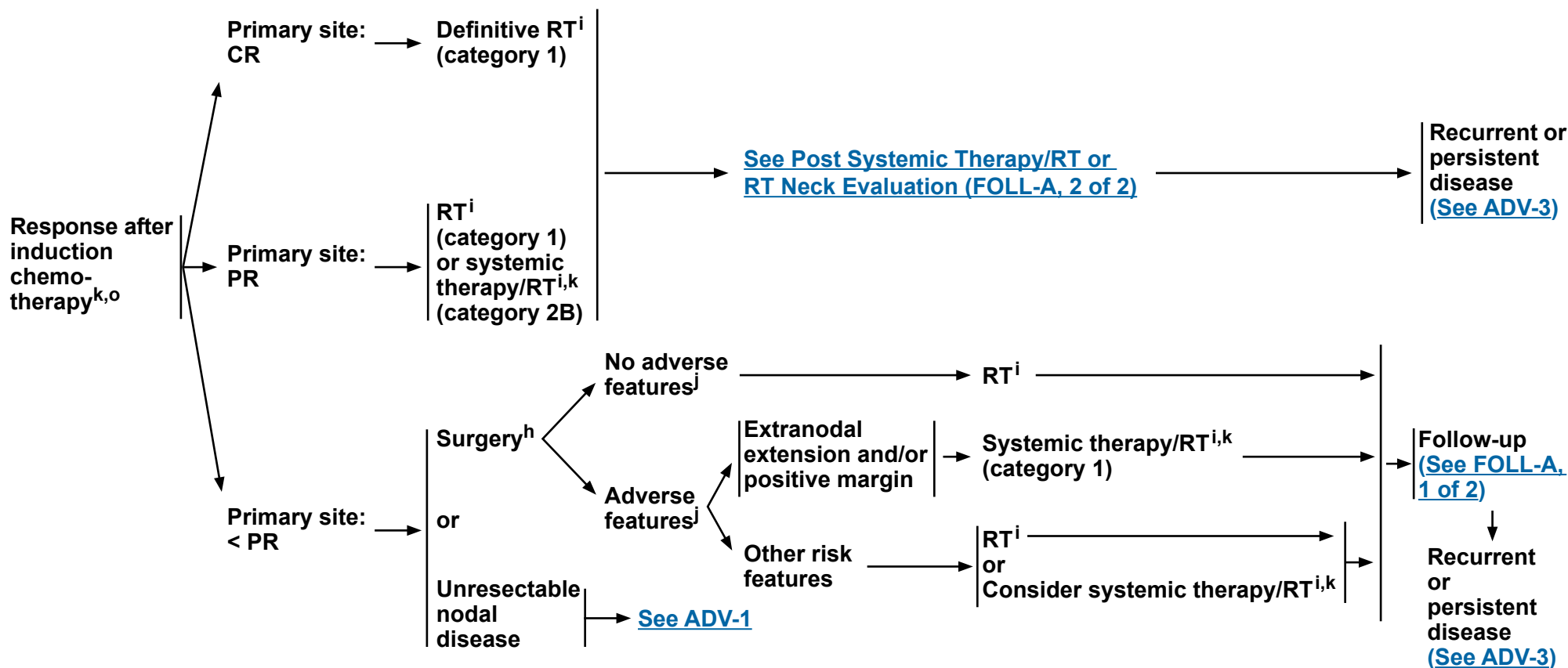

^h See Principles of Surgery (SURG-A).

ⁱ See Principles of Radiation Therapy (SUPRA-A).

^j Adverse features: extranodal extension, positive margins, close margins, pT3 or pT4 primary, pN2 or pN3 nodal disease, perineural invasion, vascular invasion, lymphatic invasion (See Discussion).

^k See Principles of Systemic Therapy for Non-Nasopharyngeal Cancers (SYST-A).

^o In randomized clinical trials, assessment of response has been done after 2 or 3 cycles.

Note: This is the NCCN Guidelines: Poland Edition. For definitions, see page DEF-1.

Note: All recommendations are category 2A unless otherwise indicated.

Clinical Trials: NCCN believes that the best management of any patient with cancer is in a clinical trial. Participation in clinical trials is especially encouraged.





NCCN Guidelines Version 2.2022: Poland Edition

Cancer of the Supraglottic Larynx



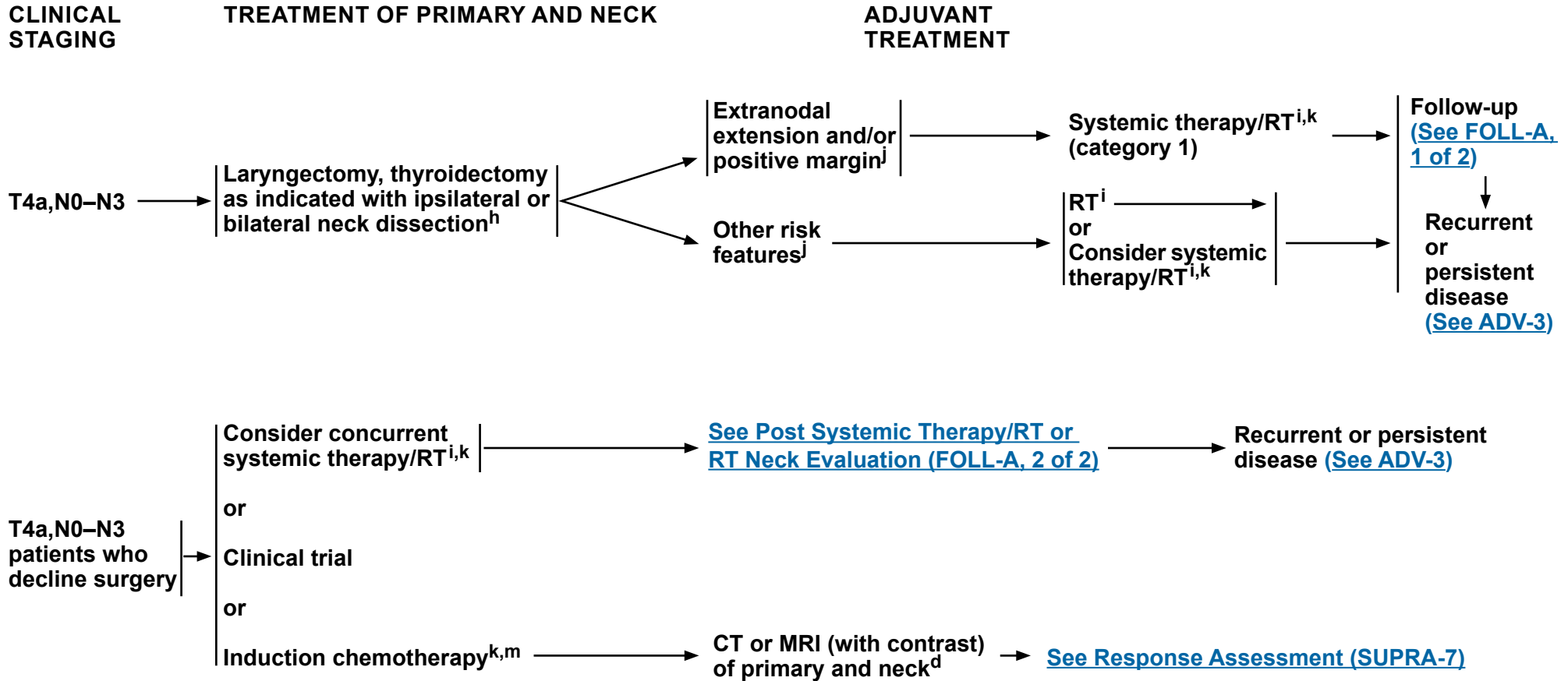

^d See Principles of Imaging (IMG-A).

^h See Principles of Surgery (SURG-A).

ⁱ See Principles of Radiation Therapy (SUPRA-A).

^j Adverse features: extranodal extension, positive margins, close margins, pT3 or pT4 primary, pN2 or pN3 nodal disease, perineural invasion, vascular invasion, lymphatic invasion (See Discussion).

^k See Principles of Systemic Therapy for Non-Nasopharyngeal Cancers (SYST-A).

^m See Discussion on induction chemotherapy.

Note: This is the NCCN Guidelines: Poland Edition. For definitions, see page DEF-1.

Note: All recommendations are category 2A unless otherwise indicated.

Clinical Trials: NCCN believes that the best management of any patient with cancer is in a clinical trial. Participation in clinical trials is especially encouraged.



**PRINCIPLES OF RADIATION THERAPY¹****DEFINITIVE:****RT Alone**

- T1–3,N0–1: 66–70 Gy conventional (2.0 Gy/fraction)²
- PTV
 - ▶ High risk: Primary tumor and involved lymph nodes [this includes possible local subclinical infiltration at the primary site and at the high-risk level lymph node(s)]
 - ◊ Fractionation: 66 Gy (2.2 Gy/fraction) to 70 Gy (2.0 Gy/fraction); daily Monday–Friday in 6–7 weeks³
 - ◊ Concomitant boost accelerated RT:
 - 72 Gy/6 weeks (1.8 Gy/fraction, large field; 1.5 Gy boost as second daily fraction during last 12 treatment days)
 - 66–70 Gy (2.0 Gy/fraction; 6 fractions/wk accelerated)
 - ◊ Hyperfractionation: 79.2–81.6 Gy/7 weeks (1.2 Gy/fraction twice daily)
 - ▶ Low to intermediate risk: Sites of suspected subclinical spread
 - ◊ ~~44–50 Gy (2.0 Gy/fraction)~~ to 54–63 Gy (1.6–1.8 **1.8–2.0** Gy/fraction)⁴

CONCURRENT SYSTEMIC THERAPY/RT:^{5,6}**• PTV**

- ▶ High risk: Typically 70 Gy (2.0 Gy/fraction)
- ▶ Low to intermediate and low risk: ~~44–50 Gy (2.0 Gy/fraction)~~ to 54–63 Gy (1.6–1.8 **1.8–2.0** Gy/fraction)⁴

Either IMRT or 3D-CRT is recommended. Use of proton therapy is an area of active investigation. Proton therapy may be considered when normal tissue constraints cannot be met by photon-based therapy.

¹ See [Principles of Radiation Techniques \(RAD-A\)](#) and [Discussion](#).

² For select T1–2,N0 tumors, accelerated fractionation may be used.

³ For doses >70 Gy, some clinicians feel that the fractionation should be slightly modified (eg, <2.0 Gy/fraction for at least some of the treatment) to minimize toxicity. An additional 2–3 doses can be added depending on clinical circumstances.

⁴ Suggest 44–50 Gy in 3D-CRT and sequentially planned IMRT or 54–63 Gy with IMRT dose painting technique (dependent on dose per fraction).

⁵ See [Principles of Systemic Therapy for Non-Nasopharyngeal Cancers \(SYST-A\)](#).

⁶ Based on published data, concurrent systemic therapy/RT most commonly uses conventional fractionation at 2.0 Gy per fraction to a typical dose of 70 Gy in 7 weeks with single-agent cisplatin given every 3 weeks at 100 mg/m²; 2–3 cycles of chemotherapy are used depending on the radiation fractionation scheme (RTOG) (Ang KK, Harris J, Wheeler R, et al. Human papillomavirus and survival of patients with oropharyngeal cancer. *N Engl J Med* 2010;363:24-35). When carboplatin and 5-FU are used, the recommended regimen is standard fractionation plus 3 cycles of chemotherapy [Bourhis J, Sire C, Graff P, et al. Concomitant chemoradiotherapy versus acceleration of radiotherapy with or without concomitant chemotherapy in locally advanced head and neck carcinoma (GORTEC 99-02): an open-label phase 3 randomised trial. *Lancet Oncol* 2012;13:145-153]. Other fraction sizes (eg, 1.8 Gy, conventional), multiagent chemotherapy, other dosing schedules of cisplatin, or altered fractionation with chemotherapy are efficacious, and there is no consensus on the optimal approach. In general, the use of concurrent systemic therapy/RT carries a high toxicity burden; altered fractionation or multiagent chemotherapy will likely further increase the toxicity burden. For any systemic therapy/RT approach, close attention should be paid to published reports for the specific chemotherapy agent, dose, and schedule of administration. Systemic therapy/RT should be performed by an experienced team and should include substantial supportive care.

Note: This is the NCCN Guidelines: Poland Edition. For definitions, see page DEF-1.

Note: All recommendations are category 2A unless otherwise indicated.

Clinical Trials: NCCN believes that the best management of any patient with cancer is in a clinical trial. Participation in clinical trials is especially encouraged.



PRINCIPLES OF RADIATION THERAPY¹

POSTOPERATIVE:

RT or Concurrent Systemic Therapy/RT^{5,7-10}

- Preferred interval between resection and postoperative RT is ≤6 weeks.
- PTV
 - ▶ High risk: Adverse features such as positive margins (See footnote j on [SUPRA-3](#)).
 - ◊ 60–66 Gy (2.0 Gy/fraction); daily Monday–Friday in 6–6.5 weeks
 - ▶ Low to intermediate risk: Sites of suspected subclinical spread
 - ◊ 44–50 Gy (2.0 Gy/fraction) to 54–63 Gy (1.6–1.8 **1.8–2.0** Gy/fraction)⁴

Either IMRT or 3D-CRT is recommended. Use of proton therapy is an area of active investigation. Proton therapy may be considered when normal tissue constraints cannot be met by photon-based therapy.

¹ See [Principles of Radiation Techniques \(RAD-A\)](#) and [Discussion](#).

⁴ Suggest 44–50 Gy in 3D-CRT and sequentially planned IMRT or 54–63 Gy with IMRT dose painting technique (dependent on dose per fraction).

⁵ See [Principles of Systemic Therapy for Non-Nasopharyngeal Cancers \(SYST-A\)](#).

⁷ Bernier J, Dommene C, Ozsahin M, et al. Postoperative irradiation with or without concomitant chemotherapy for locally advanced head and neck cancer. *N Engl J Med* 2004;350:1945-1952.

⁸ Cooper JS, Pajak TF, Forastiere AA, et al. Postoperative concurrent radiotherapy and chemotherapy for high-risk squamous-cell carcinoma of the head and neck. *N Engl J Med* 2004;350:1937-1944.

⁹ Bernier J, Cooper JS, Pajak TF, et al. Defining risk levels in locally advanced head and neck cancers: A comparative analysis of concurrent postoperative radiation plus chemotherapy trials of the EORTC (#22931) and RTOG (#9501). *Head Neck* 2005;27:843-850.

¹⁰ Cooper JS, Zhang Q, Pajak TF, et al. Long-term follow-up of the RTOG 9501/intergroup phase III trial: postoperative concurrent radiation therapy and chemotherapy in high-risk squamous cell carcinoma of the head and neck. *Int J Radiat Oncol Biol Phys* 2012;84:1198-1205.

Note: This is the NCCN Guidelines: Poland Edition. For definitions, see page [DEF-1](#).

Note: All recommendations are category 2A unless otherwise indicated.

Clinical Trials: NCCN believes that the best management of any patient with cancer is in a clinical trial. Participation in clinical trials is especially encouraged.



WORKUP

- H&P^{a,b} including a complete head and neck exam; nasal endoscopy as clinically indicated
- ~~CT with contrast~~ or MRI with contrast **and CT without contrast** of skull base and neck^c
- As clinically indicated:
 - ▶ Chest CT (with or without contrast)^c
 - ▶ Consider FDG PET/CT^c
 - ▶ Dental evaluation^d
 - ▶ Nutrition, speech and swallowing evaluation/therapy^e
 - ▶ Smoking cessation counseling^a
 - ▶ Fertility/reproductive counseling^f

Multidisciplinary consultation* as indicated

* In Poland, multidisciplinary consultation is required for all oncological patients by the National Health Fund.

^a H&P should include documentation and quantification (pack years smoked) of tobacco use history. All current smokers should be advised to quit smoking, and former smokers should be advised to remain abstinent from smoking. For additional cessation support, refer to the Patient/Provider Smoking Cessation Resources in the [NCCN Guidelines for Smoking Cessation](#).

^b Screen for depression ([See NCCN Guidelines for Distress Management](#)).

^c [See Principles of Imaging \(IMG-A\)](#).

^d [See Principles of Dental Evaluation and Management \(DENT-A\)](#).

PATHOLOGY

- Squamous cell carcinoma
- Adenocarcinoma
- Minor salivary gland tumor^h
- Esthesioneuroblastoma
- Undifferentiated carcinoma (sinonasal undifferentiated carcinoma [SNUC], small cell, or sinonasal neuroendocrine carcinoma [SNEC])ⁱ

Mucosal melanoma ([See NCCN Guidelines for Mucosal Melanoma MM-1](#))

Sarcoma ([See NCCN Guidelines for Soft Tissue Sarcoma](#))

Lymphoma ([See NCCN Guidelines for B-Cell Lymphomas](#) and [See NCCN Guidelines for T-Cell Lymphomas](#))

Newly diagnosed T1–T4, M0 disease

[See Primary Treatment \(ETHM-2\)](#)

Diagnosed after incomplete resection (eg, polypectomy)

[See Primary Treatment \(ETHM-3\)](#)

Metastatic (M1) disease at initial presentation

[See Treatment of Very Advanced Head and Neck Cancer \(ADV-2\)](#)

Biopsy^g

^e [See Principles of Nutrition: Management and Supportive Care \(NUTR-A\)](#).

^f See fertility and reproductive endocrine considerations in the [NCCN Guidelines for Adolescent and Young Adult \(AYA\) Oncology](#).

^g Image-guided (US or CT) needle biopsy of cystic neck nodes may offer better diagnostic yield than FNA by palpation alone for initial diagnosis in this setting.

^h Also see the [NCCN Guidelines for Salivary Gland Tumors \(SALI-1\)](#).

ⁱ For SNUC with neuroendocrine features, small cell, high-grade olfactory esthesioneuroblastoma, or SNEC histologies, systemic therapy should be a part of the overall treatment. Consider a clinical trial and referral to a major medical center that specializes in these diseases. [See SYST-A](#).

Note: This is the NCCN Guidelines: Poland Edition. For definitions, see page DEF-1.

Note: All recommendations are category 2A unless otherwise indicated.

Clinical Trials: NCCN believes that the best management of any patient with cancer is in a clinical trial. Participation in clinical trials is especially encouraged.



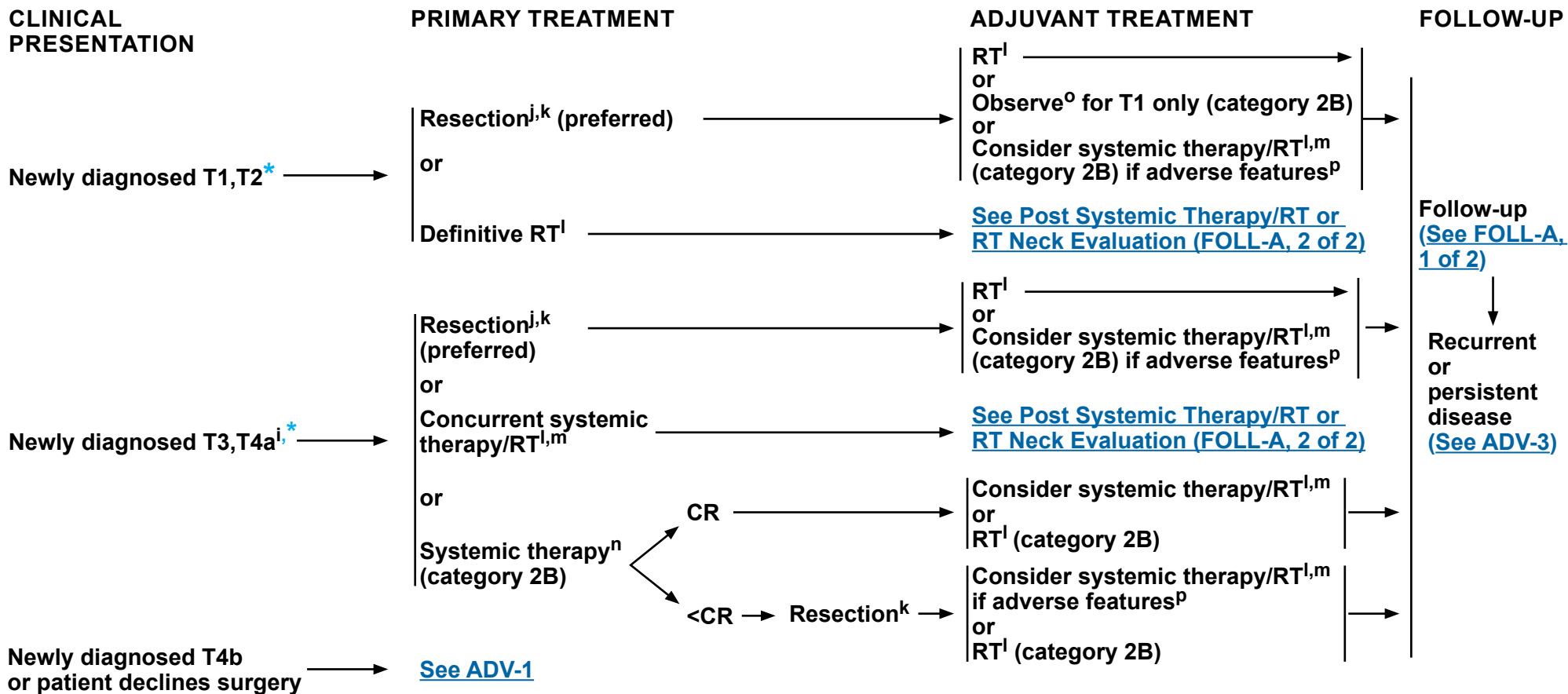

* All cases should be discussed in multidisciplinary tumor board.

ⁱ For SNUC with neuroendocrine features, small cell, high-grade olfactory esthesioneuroblastoma, or SNEC histologies, systemic therapy should be a part of the overall treatment. Consider a clinical trial and referral to a major medical center that specializes in these diseases. [See SYST-A](#).

^j N+ neck disease is uncommon in ethmoid cancers, but, if present, requires neck dissection and appropriate risk-based adjuvant therapy.

^k [See Principles of Surgery \(SURG-A\)](#).

^l [See Principles of Radiation Therapy \(ETHM-A\)](#). For minor salivary gland tumors, see [SALI-A](#).

^m [See Principles of Systemic Therapy for Non-Nasopharyngeal Cancers \(SYST-A\)](#).

ⁿ Primary systemic therapy options for newly diagnosed T3,T4a ethmoid sinus tumor include etoposide/cisplatin (category 2B), or docetaxel/ cisplatin/fluorouracil (category 2B).

^o Pathologic features: negative margins, favorable histology (including low grade), not located along the cribriform plate or medial wall of the orbit, no perineural invasion or lymphovascular space invasion.

^p Adverse features include positive margins, close margins (tumors adjacent to the cribriform plate and/or medial wall of the orbit), unfavorable histology (high grade, adenoid cystic), intracranial and/or intraorbital extension, cribriform plate location, medial wall of orbit location, perineural invasion, and lymphovascular space invasion. [\(See Discussion\)](#).

Note: This is the NCCN Guidelines: Poland Edition. For definitions, see page DEF-1.

Note: All recommendations are category 2A unless otherwise indicated.

Clinical Trials: NCCN believes that the best management of any patient with cancer is in a clinical trial. Participation in clinical trials is especially encouraged.



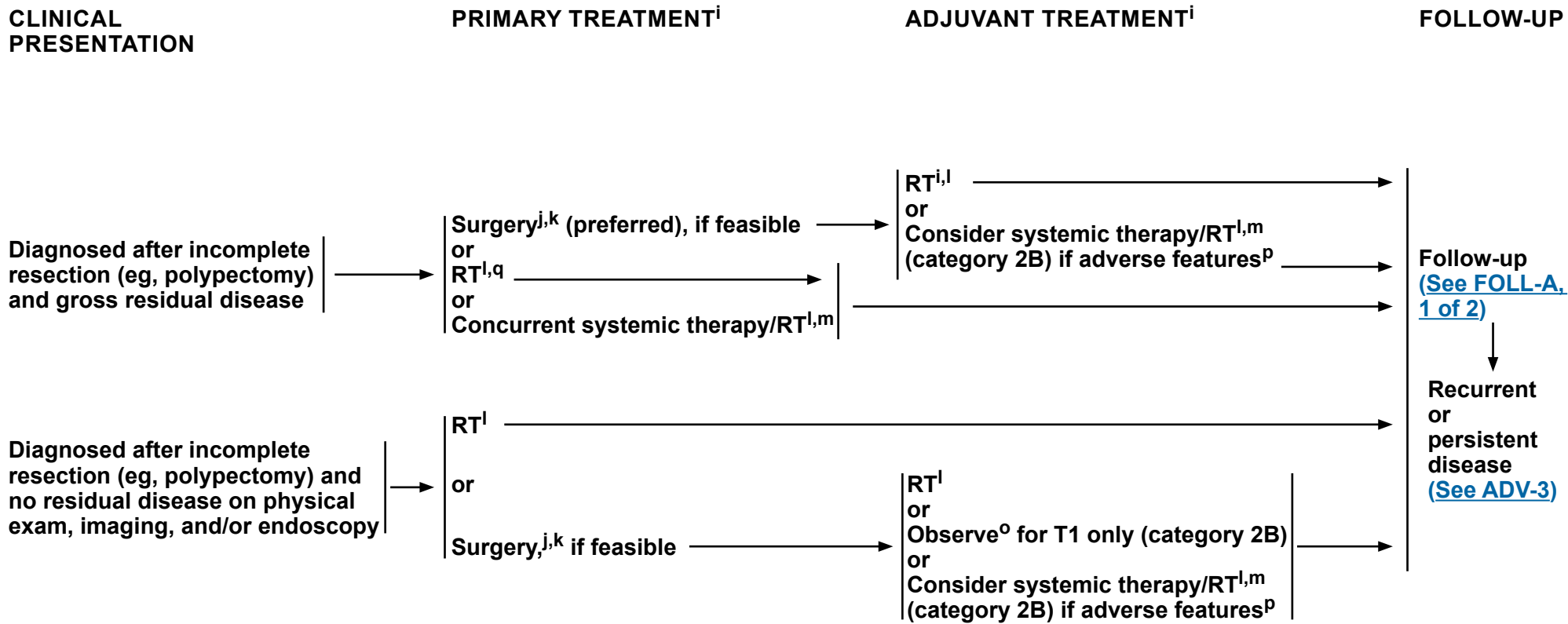

ⁱ For SNUC with neuroendocrine features, small cell, high-grade olfactory esthesioneuroblastoma, or SNEC histologies, systemic therapy should be a part of the overall treatment. Consider a clinical trial and referral to a major medical center that specializes in these diseases. [See SYST-A.](#)

^j N+ neck disease is uncommon in ethmoid cancers, but, if present, requires neck dissection and appropriate risk-based adjuvant therapy.

^k [See Principles of Surgery \(SURG-A\).](#)

^l [See Principles of Radiation Therapy \(ETHM-A\).](#) For minor salivary gland tumors, see [SALI-A.](#)

^m [See Principles of Systemic Therapy for Non-Nasopharyngeal Cancers \(SYST-A\).](#)

^o Pathologic features: negative margins, favorable histology (including low grade), not located along the cribriform plate or medial wall of the orbit, no perineural invasion or lymphovascular space invasion.

^p Adverse features include positive margins, close margins (tumors adjacent to the cribriform plate and/or medial wall of the orbit), unfavorable histology (high grade, adenoid cystic), intracranial and/or intraorbital extension, cribriform plate location, medial wall of orbit location, perineural invasion, and lymphovascular space invasion. [\(See Discussion\).](#)

^q Primary RT is an option for minimal residual squamous cell carcinoma.

Note: This is the NCCN Guidelines: Poland Edition. For definitions, see page DEF-1.

Note: All recommendations are category 2A unless otherwise indicated.

Clinical Trials: NCCN believes that the best management of any patient with cancer is in a clinical trial. Participation in clinical trials is especially encouraged.



**PRINCIPLES OF RADIATION THERAPY¹****DEFINITIVE:****RT Alone**

• PTV

- ▶ **High risk: Primary tumor and involved lymph nodes [this includes possible local subclinical infiltration at the primary site and at the high-risk level lymph node(s)]**
 - ◊ **Fractionation:**
 - 66 Gy (2.2 Gy/fraction) to 70–70.2 Gy (1.8–2.0 Gy/fraction); daily Monday–Friday in 6–7 weeks^{2,3}
 - Concomitant boost accelerated RT:
 - 72 Gy/6 weeks (2 Gy once daily and then 1.8 Gy/fraction, large field; 1.5 Gy boost as second daily fraction during last 12 treatment days)
 - 66–70 Gy (2.0 Gy/fraction; 6 fractions/wk accelerated)
 - Hyperfractionation: 81.6 Gy/7 weeks (1.2 Gy/fraction, twice daily)
 - ▶ **Low to intermediate risk: Sites of suspected subclinical spread**
 - ◊ 44–50 Gy (2.0 Gy/fraction) to 54–63 Gy (1.6–1.8 1.8–2.0 Gy/fraction)^{4,5}

CONCURRENT SYSTEMIC THERAPY/RT:⁶

• PTV

- ▶ **High risk: Typically 70–70.2 Gy (1.8–2.0 Gy/fraction); daily Monday–Friday in 7–8 weeks²**
- ▶ **Low to intermediate risk: 44–50 Gy (2.0 Gy/fraction) to 54–63 Gy (1.6–1.8 Gy/fraction)^{4,5}**

POSTOPERATIVE:**RT or Concurrent Systemic Therapy/RT⁶**

- Preferred interval between resection and postoperative RT is ≤6 weeks

• PTV

- ▶ **High risk: Adverse features such as positive margins⁷**
 - ◊ 60–66 Gy (1.8–2.0 Gy/fraction); daily Monday–Friday in 6–6.5 weeks²
- ▶ **Low to intermediate risk: Sites of suspected subclinical spread**
 - ◊ 44–50 Gy (2.0 Gy/fraction) to 54–63 Gy (1.6–1.8 1.8–2.0 Gy/fraction)^{4,5}

Either IMRT or proton therapy is recommended for maxillary sinus or paranasal/ethmoid sinus tumors to minimize dose to critical structures.

¹ See [Principles of Radiation Techniques \(RAD-A\)](#) and [Discussion](#).

² In the paranasal sinus area, care should be taken to avoid critical neural structures; therefore, 1.8 Gy/fraction can be considered.

³ For doses >70 Gy, some clinicians feel that the fractionation should be slightly modified (eg, <2.0 Gy/fraction for at least some of the treatment) to minimize toxicity. An additional 2–3 doses can be added depending on clinical circumstances.

⁴ Suggest 44–50 Gy in sequentially planned IMRT or 54–63 Gy with IMRT dose painting technique (dependent on dose per fraction).

⁵ Treatment to sites of suspected subclinical spread is not consistently performed at all institutions. (Le QT, Fu KK, Kaplan MJ, et al. Lymph node metastasis in maxillary sinus carcinoma. *Int J Radiat Oncol Biol Phys* 2000;46:541-549.)

⁶ See [Principles of Systemic Therapy for Non-Nasopharyngeal Cancers \(SYST-A\)](#).

⁷ Adverse features include positive margins, close margins (tumors adjacent to the cribriform plate and/or medial wall of the orbit), unfavorable histology (high grade, adenoid cystic), intracranial and/or intraorbital extension, cribriform plate location, medial wall of orbit location, perineural invasion, and lymphovascular space invasion. ([See Discussion](#)).

Note: This is the NCCN Guidelines: Poland Edition. For definitions, see page DEF-1.

Note: All recommendations are category 2A unless otherwise indicated.

Clinical Trials: NCCN believes that the best management of any patient with cancer is in a clinical trial. Participation in clinical trials is especially encouraged.

WORKUP

- H&P^{a,b} including a complete head and neck exam; nasal endoscopy as clinically indicated
- Complete head and neck CT with contrast and/or MRI with contrast^c
- As clinically indicated:
 - ▶ Chest CT (with or without contrast)^c
 - ▶ Consider FDG PET/CT^c
 - ▶ Dental/prosthetic evaluation^d
 - ▶ Nutrition, speech and swallowing evaluation/therapy^e
 - ▶ Smoking cessation counseling^a
 - ▶ Fertility/reproductive counseling^f

Multidisciplinary consultation* as indicated

* In Poland, multidisciplinary consultation is required for all oncological patients by the National Health Fund.

^a H&P should include documentation and quantification (pack years smoked) of tobacco use history. All current smokers should be advised to quit smoking, and former smokers should be advised to remain abstinent from smoking. For additional cessation support, refer to the Patient/Provider Smoking Cessation Resources in the [NCCN Guidelines for Smoking Cessation](#).

^b Screen for depression ([See NCCN Guidelines for Distress Management](#)).

^c [See Principles of Imaging \(IMG-A\)](#).

^d [See Principles of Dental Evaluation and Management \(DENT-A\)](#).

^e [See Principles of Nutrition: Management and Supportive Care \(NUTR-A\)](#).

PATHOLOGY



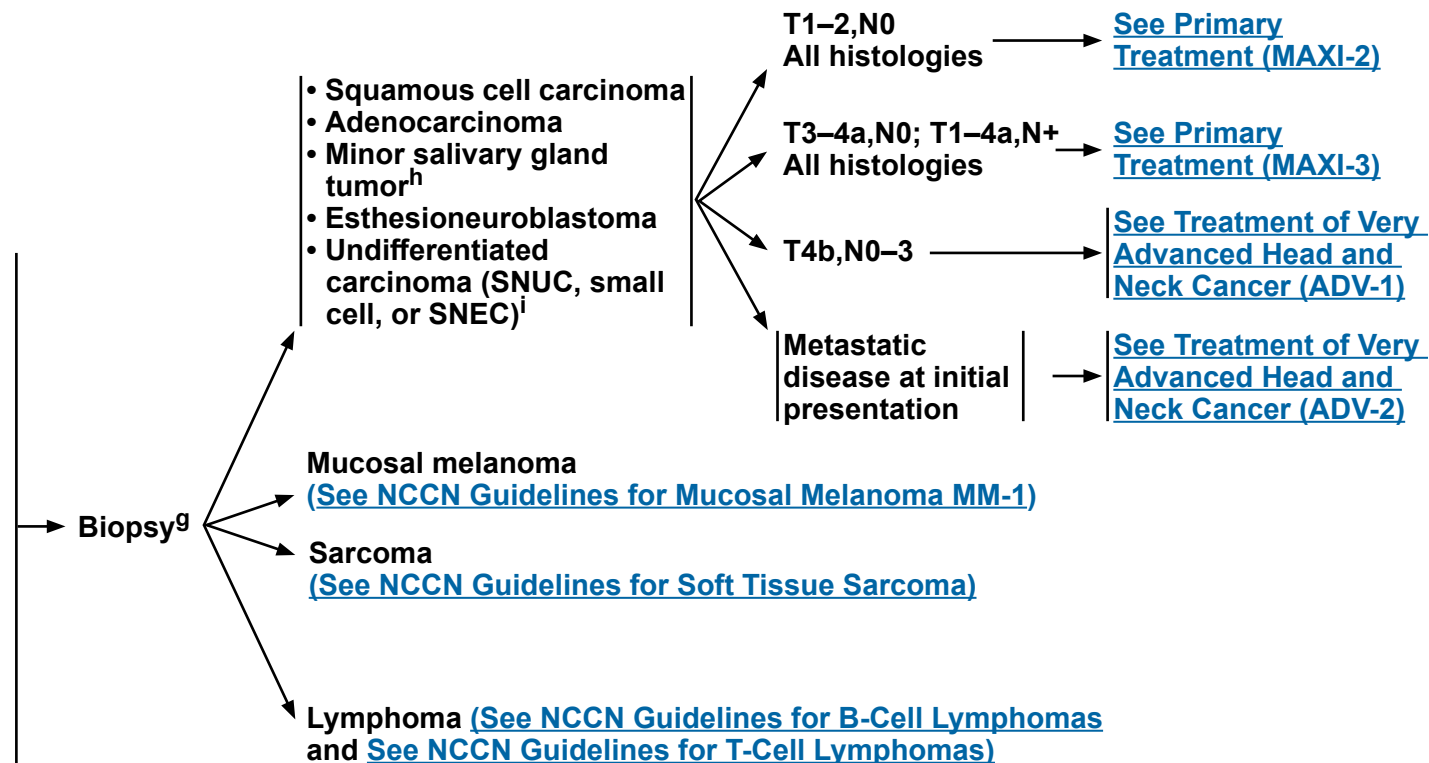

^f See fertility and reproductive endocrine considerations in the [NCCN Guidelines for Adolescent and Young Adult \(AYA\) Oncology](#).

^g Biopsy:

- Preferred route is transnasal.
- Needle biopsy may be acceptable.
- Avoid canine fossa puncture or Caldwell-Luc approach.

^h Also see the [NCCN Guidelines for Salivary Gland Tumors \(SALI-1\)](#).

ⁱ For SNUC with neuroendocrine features, small cell, high-grade olfactory esthesioneuroblastoma, or SNEC histologies, systemic therapy should be a part of the overall treatment. Consider a clinical trial and referral to a major medical center that specializes in these diseases. [See SYST-A](#).

Note: This is the NCCN Guidelines: Poland Edition. For definitions, see page DEF-1.

Note: All recommendations are category 2A unless otherwise indicated.

Clinical Trials: NCCN believes that the best management of any patient with cancer is in a clinical trial. Participation in clinical trials is especially encouraged.





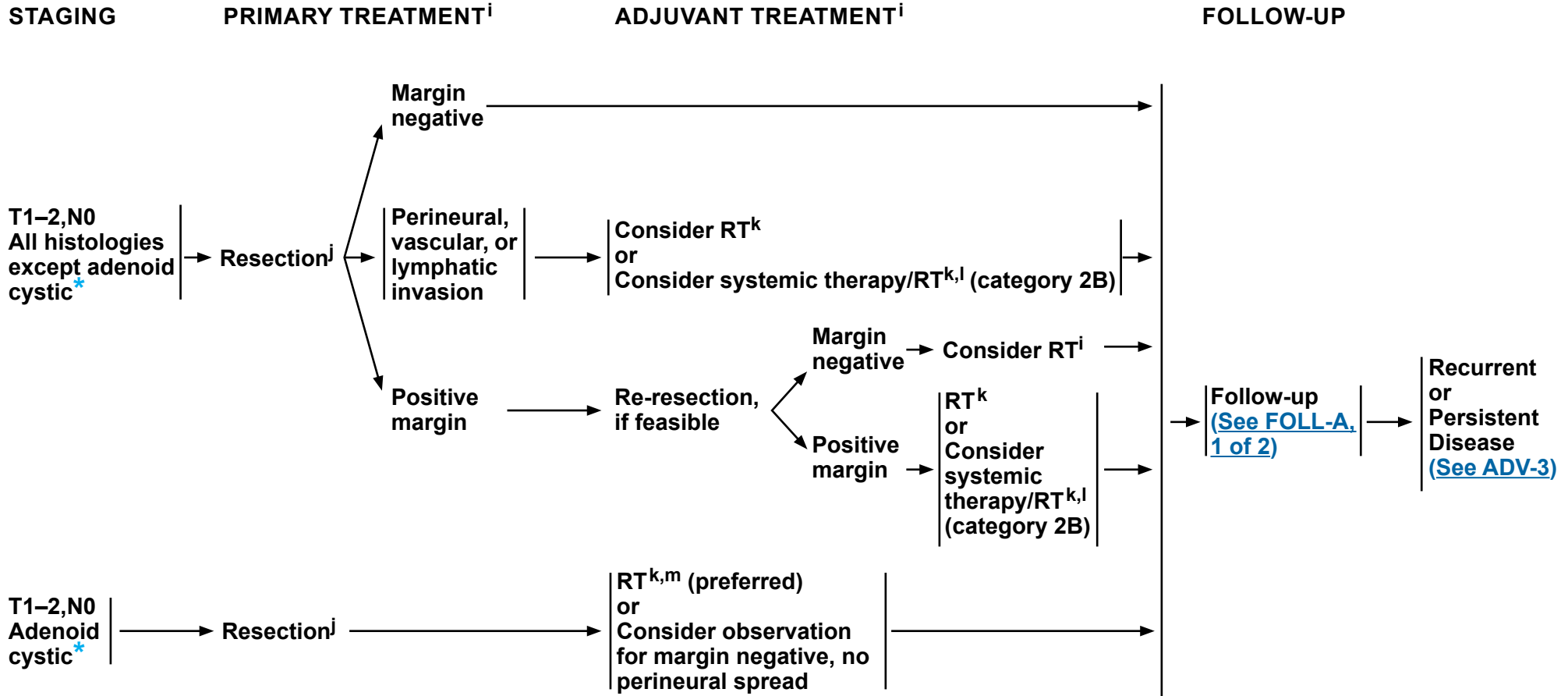

* All cases should be discussed in multidisciplinary tumor board.

ⁱ For SNUC with neuroendocrine features, small cell, high-grade olfactory esthesioneuroblastoma, or SNEC histologies, systemic therapy should be a part of the overall treatment. Consider a clinical trial and referral to a major medical center that specializes in these diseases. [See SYST-A.](#)

^j [See Principles of Surgery \(SURG-A\).](#)

^k [See Principles of Radiation Therapy \(MAXI-A\).](#)

^l [See Principles of Systemic Therapy for Non-Nasopharyngeal Cancers \(SYST-A\).](#)

^m For adenoid cystic tumors and minor salivary gland tumors, see [SALI-A.](#)

Note: This is the NCCN Guidelines: Poland Edition. For definitions, see page DEF-1.

Note: All recommendations are category 2A unless otherwise indicated.

Clinical Trials: NCCN believes that the best management of any patient with cancer is in a clinical trial. Participation in clinical trials is especially encouraged.



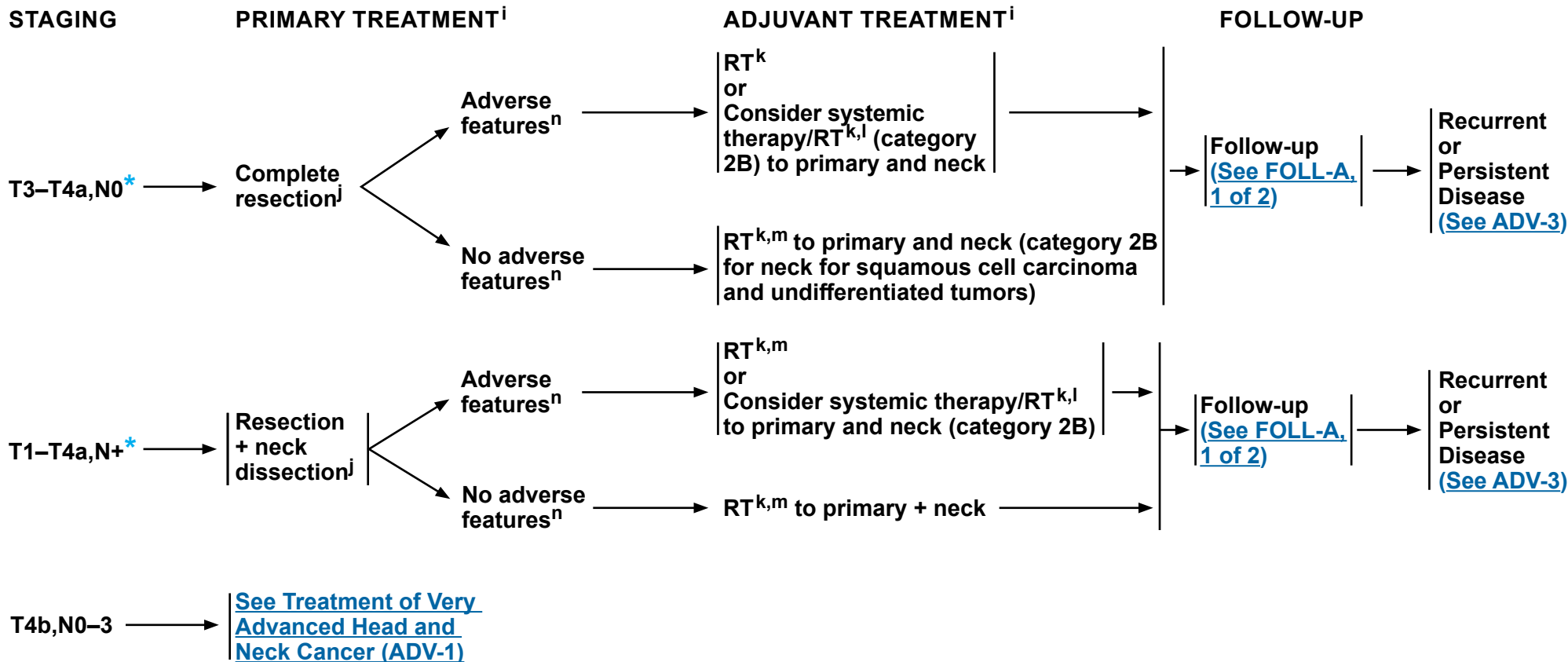

* All cases should be discussed in multidisciplinary tumor board.

ⁱ For SNUC with neuroendocrine features, small cell, high-grade olfactory esthesioneuroblastoma, or SNEC histologies, systemic therapy should be a part of the overall treatment. Consider a clinical trial and referral to a major medical center that specializes in these diseases. [See SYST-A.](#)

^j [See Principles of Surgery \(SURG-A\).](#)

^k [See Principles of Radiation Therapy \(MAXI-A\).](#)

^l [See Principles of Systemic Therapy for Non-Nasopharyngeal Cancers \(SYST-A\).](#)

^m For adenoid cystic tumors and minor salivary gland tumors, see [SALI-A.](#)

ⁿ Adverse features include positive margins, close margins, or extranodal extension ([See Discussion](#)).

Note: This is the NCCN Guidelines: Poland Edition. For definitions, see page DEF-1.

Note: All recommendations are category 2A unless otherwise indicated.

Clinical Trials: NCCN believes that the best management of any patient with cancer is in a clinical trial. Participation in clinical trials is especially encouraged.



**PRINCIPLES OF RADIATION THERAPY¹****DEFINITIVE:****RT Alone****• PTV**

- ▶ **High risk: Primary tumor and involved lymph nodes [this includes possible local subclinical infiltration at the primary site and at the high-risk level lymph node(s)]**
 - ◊ **Fractionation:**
 - 66 Gy (2.2 Gy/fraction) to 70–70.2 Gy (1.8–2.0 Gy/fraction) daily Monday–Friday in 6–7 weeks^{2,3}
 - Concomitant boost accelerated RT:
 - 72 Gy/6 weeks (2 Gy once daily and then 1.8 Gy/fraction, large field; 1.5 Gy boost as second daily fraction during last 12 treatment days)
 - 66–70 Gy (2.0 Gy/fraction; 6 fractions/wk accelerated)
 - Hyperfractionation: 81.6 Gy/7 weeks (1.2 Gy/fraction, twice daily)
 - ▶ **Low to intermediate risk: Sites of suspected subclinical spread**
 - ◊ 44–50 Gy (2.0 Gy/fraction) to 54–63 Gy (1.6–1.8 1.8–2.0 Gy/fraction)^{4,5}

CONCURRENT SYSTEMIC THERAPY/RT:⁶**• PTV**

- ▶ **High-risk: Typically 70–70.2 Gy (1.8–2.0 Gy/fraction); daily Monday–Friday in 7 weeks²**
- ▶ **Low to intermediate risk: 44–50 Gy (2.0 Gy/fraction) to 54–63 Gy (1.6–1.8 Gy/fraction)^{4,5}**

POSTOPERATIVE:**RT or Concurrent Systemic Therapy/RT⁶**

- **Preferred interval between resection and postoperative RT is ≤6 weeks**
- **PTV**
 - ▶ **High risk: Adverse features such as positive margins (See footnote n on [MAXI-3](#))**
 - ◊ 60–66 Gy (1.8–2.0 Gy/fraction); daily Monday–Friday in 6–6.5 weeks²
 - ▶ **Low to intermediate risk: Sites of suspected subclinical spread**
 - ◊ 44–50 Gy (2.0 Gy/fraction) to 54–63 Gy (1.6–1.8 1.8–2.0 Gy/fraction)^{4,5}

Either IMRT or proton therapy is recommended for maxillary sinus or paranasal/ethmoid sinus tumors to minimize dose to critical structures.

¹ [See Principles of Radiation Techniques \(RAD-A\)](#) and [Discussion](#).

² In the paranasal sinus area, care should be taken to avoid critical neural structures; therefore, 1.8 Gy/fraction can be considered.

³ For doses >70 Gy, some clinicians feel that the fractionation should be slightly modified (eg, <2.0 Gy/fraction for at least some of the treatment) to minimize toxicity. An additional 2–3 doses can be added depending on clinical circumstances.

⁴ Suggest 44–50 Gy in sequentially planned IMRT or 54–63 Gy with IMRT dose painting technique (dependent on dose per fraction).

⁵ Treatment to sites of suspected subclinical spread is not consistently performed at all institutions. (Le QT, Fu KK, Kaplan MJ, et al. Lymph node metastasis in maxillary sinus carcinoma. *Int J Radiat Oncol Biol Phys* 2000;46:541-549; and Jeremic B, Nguyen-Tan PF, Bamberg M. Elective neck irradiation in locally advanced squamous cell carcinoma of the maxillary sinus: a review. *J Cancer Res Clin Oncol* 2002;128:235-238.)

⁶ [See Principles of Systemic Therapy for Non-Nasopharyngeal Cancers \(SYST-A\)](#).

Note: This is the NCCN Guidelines: Poland Edition. For definitions, see page DEF-1.

Note: All recommendations are category 2A unless otherwise indicated.

Clinical Trials: NCCN believes that the best management of any patient with cancer is in a clinical trial. Participation in clinical trials is especially encouraged.

DIAGNOSIS

TREATMENT OF HEAD AND NECK CANCER



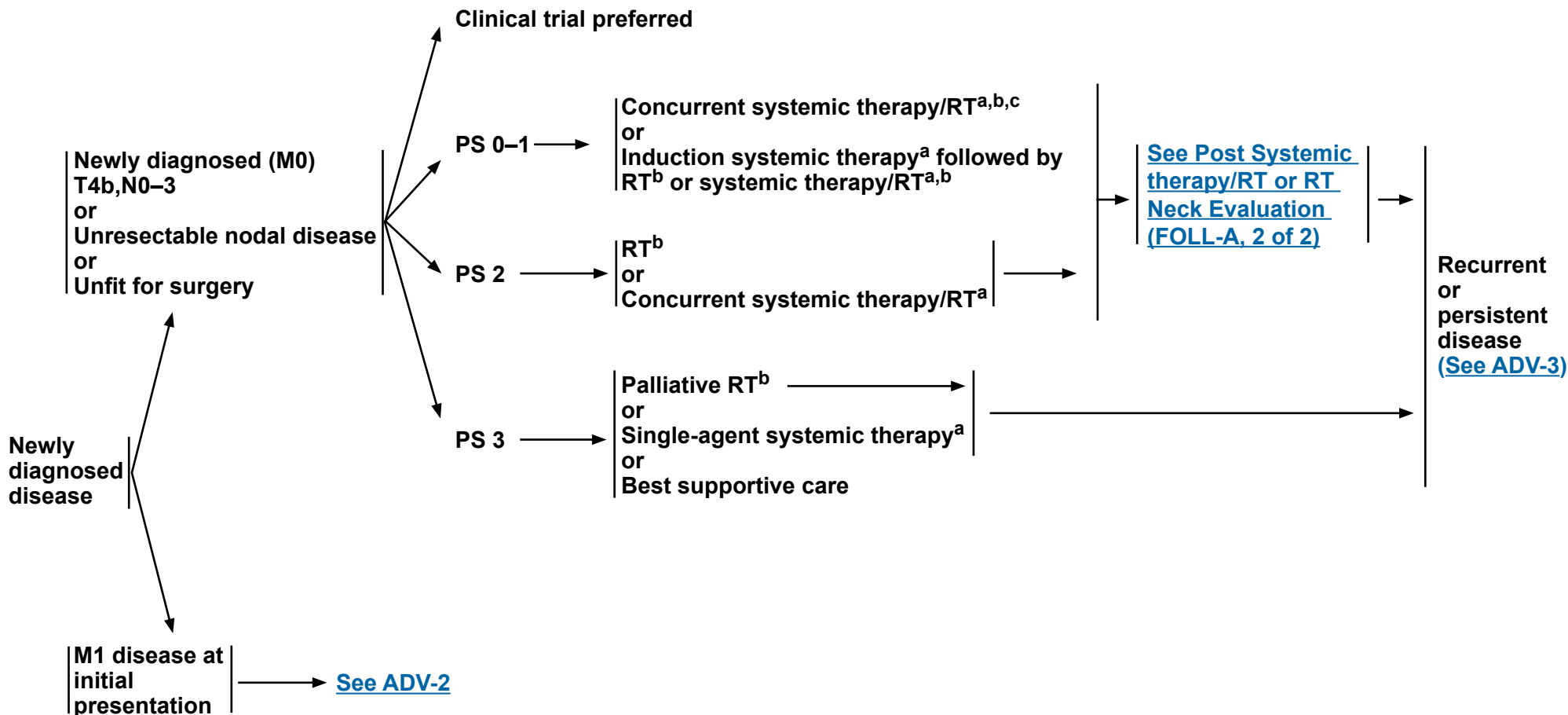

**PS = Performance Status
(Eastern Cooperative Oncology Group [ECOG])**

^a See Principles of Systemic Therapy for Non-Nasopharyngeal Cancers (SYST-A).

^b See Principles of Radiation Therapy (ADV-A).

^c When using concurrent systemic therapy/RT, the preferred agent is cisplatin (category 1). See Principles of Systemic Therapy for Non-Nasopharyngeal Cancers (SYST-A).

Note: This is the NCCN Guidelines: Poland Edition. For definitions, see page DEF-1.

Note: All recommendations are category 2A unless otherwise indicated.

Clinical Trials: NCCN believes that the best management of any patient with cancer is in a clinical trial. Participation in clinical trials is especially encouraged.

DIAGNOSIS

TREATMENT OF HEAD AND NECK CANCER

PERSISTENT DISEASE OR PROGRESSION



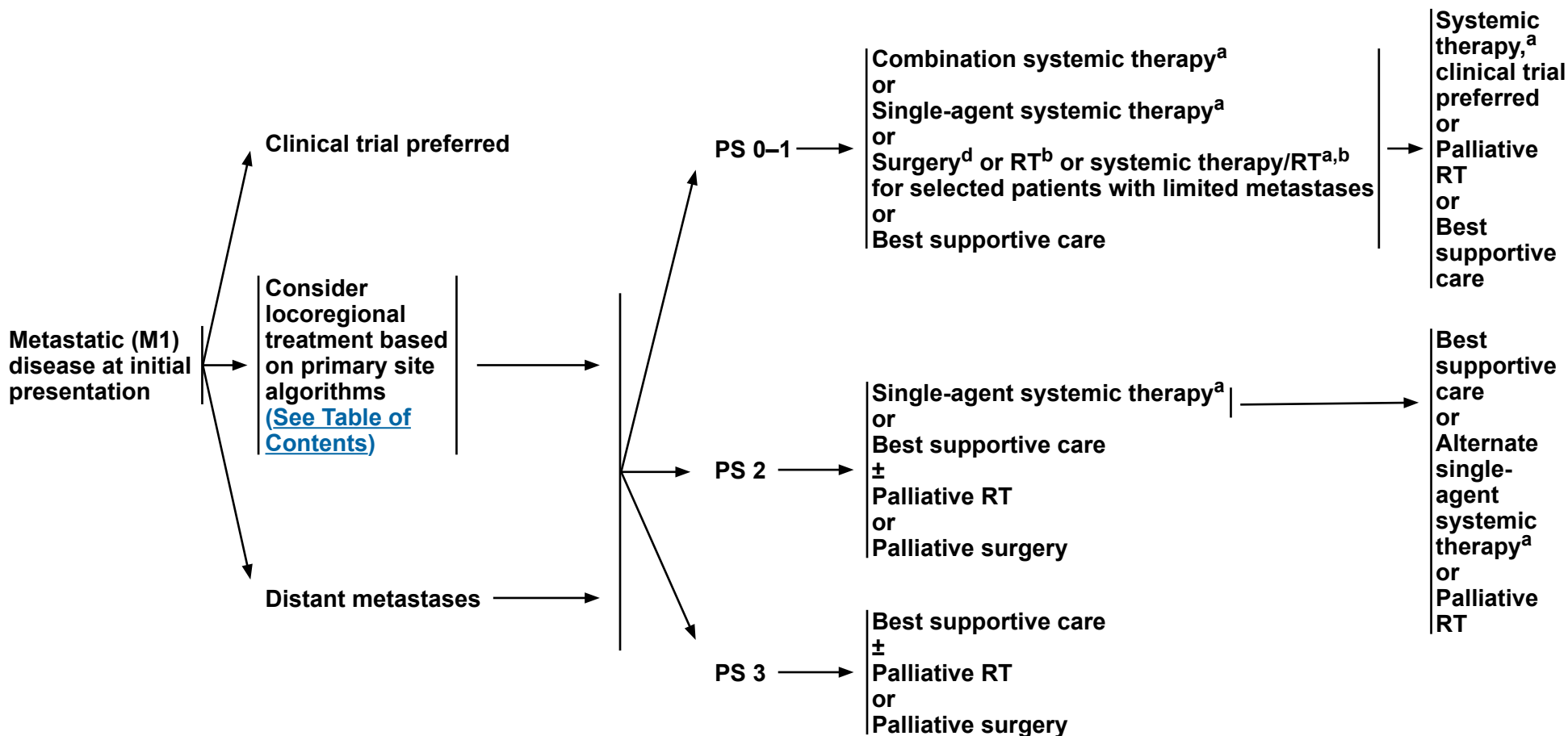

^a See Principles of Systemic Therapy for Non-Nasopharyngeal Cancers (SYST-A).

^b See Principles of Radiation Therapy (ADV-A).

^d See Principles of Surgery (SURG-A).

Note: This is the NCCN Guidelines: Poland Edition. For definitions, see page DEF-1.

Note: All recommendations are category 2A unless otherwise indicated.

Clinical Trials: NCCN believes that the best management of any patient with cancer is in a clinical trial. Participation in clinical trials is especially encouraged.

DIAGNOSIS

TREATMENT OF HEAD AND NECK CANCER



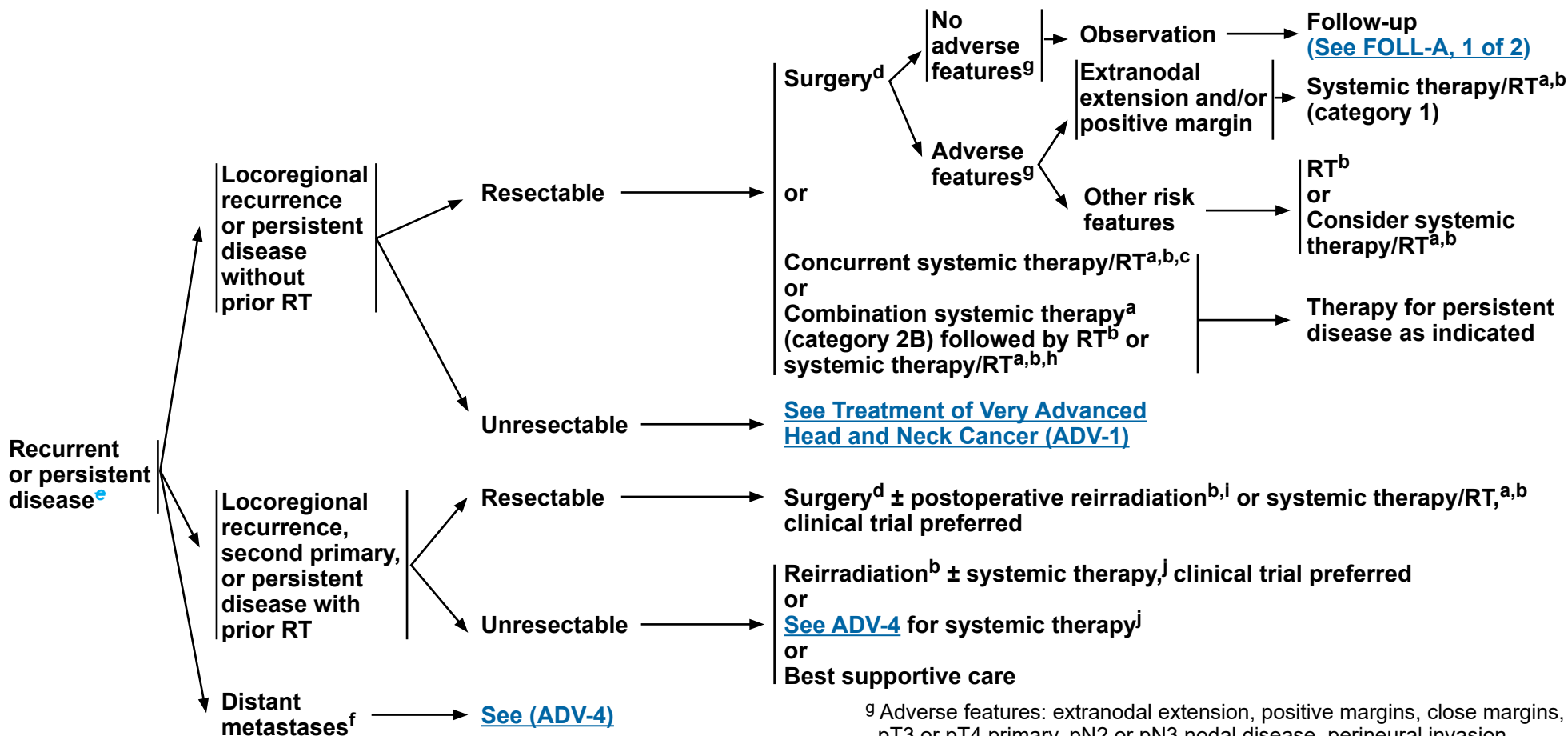

^a See Principles of Systemic Therapy for Non-Nasopharyngeal Cancers (SYST-A).

^b See Principles of Radiation Therapy (ADV-A).

^c When using concurrent systemic therapy/RT, the preferred agent is cisplatin (category 1).

See Principles of Systemic Therapy for Non-Nasopharyngeal Cancers (SYST-A).

^d See Principles of Surgery (SURG-A).

^e Consider next-generation sequencing (NGS) genomic profiling for biomarker identification.

^f Consider palliative RT as clinically indicated (eg, bone metastases) (See RAD-A).

^g Adverse features: extranodal extension, positive margins, close margins, pT3 or pT4 primary, pN2 or pN3 nodal disease, perineural invasion, vascular invasion, and lymphatic invasion (See Discussion).

^h Combination systemic therapy followed by RT or systemic therapy/RT may be considered for cytoreduction or symptom control followed by local therapy as indicated.

ⁱ Reirradiation should be limited to a highly select subset of patients (Janot F, et al. J Clin Oncol 2008;26:5518-5523).

^j See Principles of Systemic Therapy for Non-Nasopharyngeal Cancers (SYST-A) or See Systemic Therapy for Nasopharyngeal Cancers (NASO-B).

Note: This is the NCCN Guidelines: Poland Edition. For definitions, see page DEF-1.

Note: All recommendations are category 2A unless otherwise indicated.

Clinical Trials: NCCN believes that the best management of any patient with cancer is in a clinical trial. Participation in clinical trials is especially encouraged.

DIAGNOSIS

TREATMENT

PERSISTENT DISEASE OR PROGRESSION



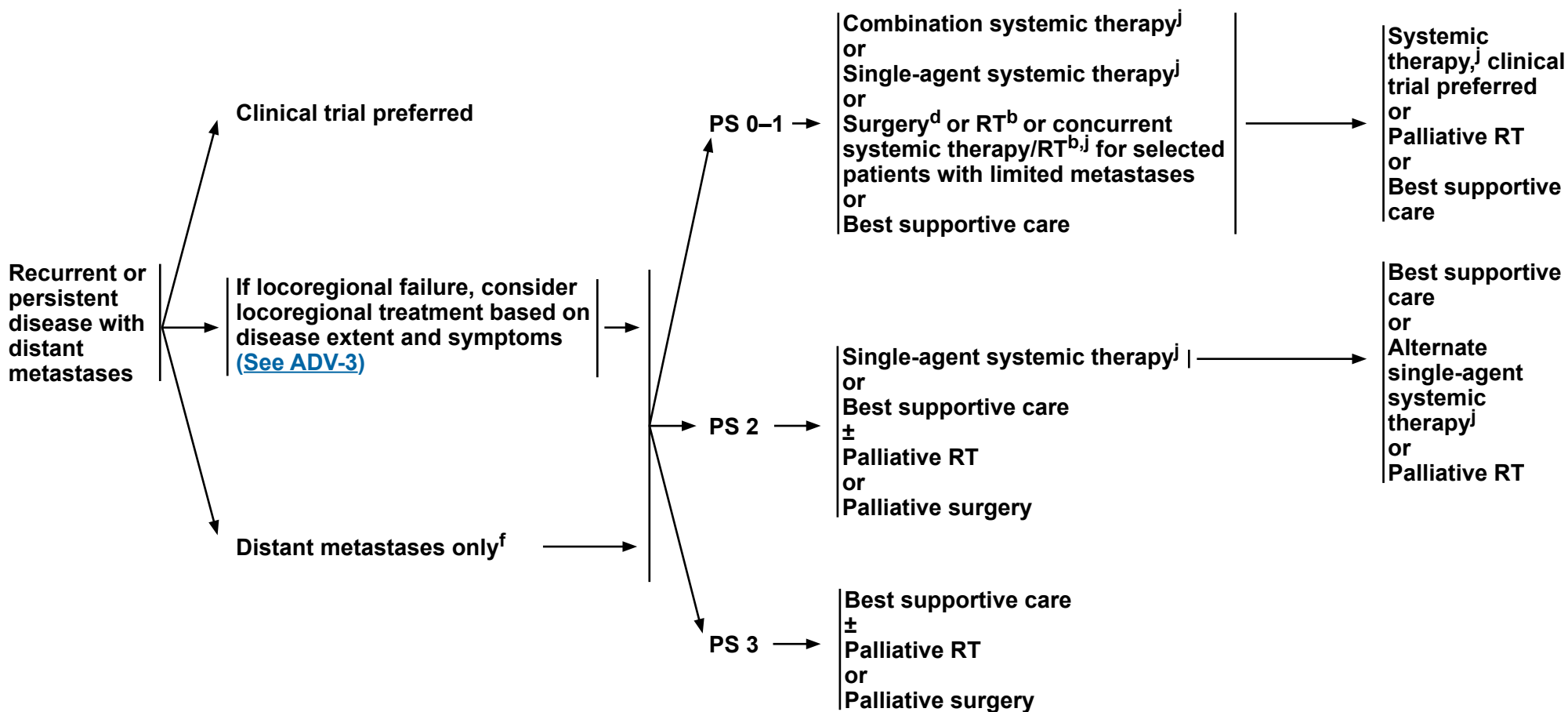

^b See Principles of Radiation Therapy (ADV-A).

^d See Principles of Surgery (SURG-A).

^f Consider palliative RT as clinically indicated (eg, bone metastases) (See RAD-A).

^j See Principles of Systemic Therapy for Non-Nasopharyngeal Cancers (SYST-A) or See Systemic Therapy for Nasopharyngeal Cancers (NASO-B).

Note: This is the NCCN Guidelines: Poland Edition. For definitions, see page DEF-1.

Note: All recommendations are category 2A unless otherwise indicated.

Clinical Trials: NCCN believes that the best management of any patient with cancer is in a clinical trial. Participation in clinical trials is especially encouraged.

**PRINCIPLES OF RADIATION THERAPY^{1,2}****CONCURRENT SYSTEMIC THERAPY/RT³ (PREFERRED FOR PATIENTS ELIGIBLE FOR CHEMOTHERAPY):****• PTV**

- ▶ **High risk: Typically 70 Gy (2.0 Gy/fraction)**
- ▶ **Low to intermediate risk: Sites of suspected subclinical spread**
 - ◊ **44–50 Gy (2.0 Gy/fraction) to 54–63 Gy (1.6–1.8 1.8–2.0 Gy/fraction)⁴**

SYSTEMIC THERAPY/RT:³

Based on published data, concurrent systemic therapy/RT most commonly uses conventional fractionation at 2.0 Gy per fraction to a typical dose of 70 Gy in 7 weeks with single-agent cisplatin given every 3 weeks at 100 mg/m²; 2–3 cycles of chemotherapy are used depending on the radiation fractionation scheme (RTOG 0129) (Ang KK, Harris J, Wheeler R, et al. Human papillomavirus and survival of patients with oropharyngeal cancer. *N Engl J Med* 2010;363:24-35). When carboplatin and 5-FU are used, then the recommended regimen is standard fractionation plus 3 cycles of chemotherapy [Bourhis J, Sire C, Graff P, et al. Concomitant chemoradiotherapy versus acceleration of radiotherapy with or without concomitant chemotherapy in locally advanced head and neck carcinoma (GORTEC 99-02): an open-label phase 3 randomised trial. *Lancet Oncol* 2012;13:145-53]. Other fraction sizes (eg, 1.8 Gy, conventional), multiagent chemotherapy, other dosing schedules of cisplatin, or altered fractionation with chemotherapy are efficacious, and there is no consensus on the optimal approach.⁵ Data indicate that accelerated fractionation does not offer improved efficacy over conventional fractionation.^{6,7} In general, the use of concurrent systemic therapy/RT carries a high toxicity burden; altered fractionation or multiagent chemotherapy will likely further increase the toxicity burden. For any systemic therapy/RT approach, close attention should be paid to published reports for the specific chemotherapy agent, dose, and schedule of administration. Systemic therapy/RT should be performed by an experienced team and should include substantial supportive care.

¹ See [Principles of Radiation Techniques \(RAD-A\)](#) and [Discussion](#).

² In general, the reirradiated population of head and neck cancer patients described in current literature represents a diverse but highly selected group of patients treated in centers where there is a high level of expertise and systems in place for managing acute and long-term toxicities. When the goal of treatment is curative and surgery is not an option, reirradiation strategies can be considered for patients who: develop locoregional failures or second primaries at ≥6 months after the initial radiotherapy; can receive additional doses of radiotherapy of at least 60 Gy; and can tolerate concurrent chemotherapy. Organs at risk for toxicity should be carefully analyzed through review of dose-volume histograms, and consideration for acceptable doses should be made on the basis of time interval since original radiotherapy, anticipated volumes to be included, and patient's life expectancy. For reirradiation dosing, see [Principles of Radiation Techniques \(RAD-A\)](#). Proton therapy can be considered when normal tissue constraints cannot be met by photon-based therapy. (Takiar V, Garden AS, Ma D, et al. Reirradiation of head and neck cancers with intensity modulated radiation therapy: Outcomes and analyses. *Int J Radiat Oncol Biol Phys* 2016;95:1117-1131.)

³ See [Principles of Systemic Therapy for Non-Nasopharyngeal Cancers \(SYST-A\)](#).

⁴ Suggest 44–50 Gy in 3D-CRT and sequentially planned IMRT or 54–63 Gy with IMRT dose painting technique (dependent on dose per fraction).

⁵ RTOG 0522: a randomized phase III trial of concurrent accelerated radiation and cisplatin versus concurrent accelerated radiation, cisplatin, and cetuximab [followed by surgery for selected patients] for stage III and IV head and neck carcinomas. *Clin Adv Hematol Oncol* 2007;5:79-81.

⁶ Ang K, Zhang Q, Wheeler RH, et al. A phase III trial (RTOG 0129) of two radiation-cisplatin regimens for head and neck carcinomas (HNC): Impact of radiation and cisplatin intensity on outcome [abstract]. *J Clin Oncol* 2010;28(suppl 15):Abstract 5507.

⁷ Bourhis J, Sire C, Graff P, et al. Concomitant chemoradiotherapy versus acceleration of radiotherapy with or without concomitant chemotherapy in locally advanced head and neck carcinoma (GORTEC 99-02): an open-label phase 3 randomised trial. *Lancet Oncol* 2012;13:145-153.

Note: This is the NCCN Guidelines: Poland Edition. For definitions, see page DEF-1.

Note: All recommendations are category 2A unless otherwise indicated.

Clinical Trials: NCCN believes that the best management of any patient with cancer is in a clinical trial. Participation in clinical trials is especially encouraged.



**PRINCIPLES OF RADIATION THERAPY^{1,2}****DEFINITIVE:****RT Alone**• **PTV**

- ▶ **High risk: Primary tumor and involved lymph nodes [this includes possible local subclinical infiltration at the primary site and at the high-risk level lymph node(s)]**

◊ **Fractionation:**

- **70–72 Gy (2.0 Gy/fraction) daily Monday–Friday in 7–7.5 weeks⁸**
- **Concomitant boost accelerated RT:**
 - **72 Gy/6 weeks (1.8 Gy/fraction, large field; 1.5 Gy boost as second daily fraction during last 12 treatment days)**
 - **66–70 Gy (2.0 Gy/fraction; 6 fractions/wk accelerated)**
- **Hyperfractionation: 81.6 Gy/7 weeks (1.2 Gy/fraction, twice daily)**
- **Modified fractionation: total dose >70 Gy and treatment course <7 weeks**

- ▶ **Low to intermediate risk: Sites of suspected subclinical spread**

◊ **44–50 Gy (2.0 Gy/fraction) to 54–63 Gy (1.6–1.8 1.7–2.0 Gy/fraction)⁴**

Either IMRT or 3D-CRT is recommended.

¹ See [Principles of Radiation Techniques \(RAD-A\)](#) and [Discussion](#).

² In general, the reirradiated population of head and neck cancer patients described in current literature represents a diverse but highly selected group of patients treated in centers where there is a high level of expertise and systems in place for managing acute and long-term toxicities. When the goal of treatment is curative and surgery is not an option, reirradiation strategies can be considered for patients who: develop locoregional failures or second primaries at ≥6 months after the initial radiotherapy; can receive additional doses of radiotherapy of at least 60 Gy; and can tolerate concurrent chemotherapy. Organs at risk for toxicity should be carefully analyzed through review of dose-volume histograms, and consideration for acceptable doses should be made on the basis of time interval since original radiotherapy, anticipated volumes to be included, and patient's life expectancy. For reirradiation dosing, see [Principles of Radiation Techniques \(RAD-A\)](#). Proton therapy can be considered when normal tissue constraints cannot be met by photon-based therapy. (Takiar V, Garden AS, Ma D, et al. Reirradiation of head and neck cancers with intensity modulated radiation therapy: Outcomes and analyses. *Int J Radiat Oncol Biol Phys* 2016;95:1117-1131.)

³ See [Principles of Systemic Therapy for Non-Nasopharyngeal Cancers \(SYST-A\)](#).

POSTOPERATIVE:**RT or Concurrent Systemic Therapy/RT^{3,9-11}**

- **Preferred interval between resection and postoperative RT is ≤6 weeks.**

• **PTV**

- ▶ **High risk: Adverse features such as positive margins**

(See footnote f on [ADV-3](#))

- ◊ **60–66 Gy (2.0 Gy/fraction); daily Monday–Friday in 6–6.5 weeks**

- ▶ **Low to intermediate risk: Sites of suspected subclinical spread**

- ◊ **44–50 Gy (2.0 Gy/fraction) to 54–63 Gy (1.6–1.8 1.7–2.0 Gy/fraction)⁴**

⁴ Suggest 44–50 Gy in 3D-CRT and sequentially planned IMRT or 54–63 Gy with IMRT dose painting technique (dependent on dose per fraction).

⁸ For doses >70 Gy, some clinicians feel that the fractionation should be slightly modified (eg, <2.0 Gy/fraction for at least some of the treatment) to minimize toxicity. An additional 2–3 doses can be added depending on clinical circumstances.

⁹ Bernier J, Dommange C, Ozsahin M, et al. Postoperative irradiation with or without concomitant chemotherapy for locally advanced head and neck cancer. *N Engl J Med* 2004;350:1945-1952.

¹⁰ Cooper JS, Pajak TF, Forastiere AA, et al. Postoperative concurrent radiotherapy and chemotherapy for high-risk squamous-cell carcinoma of the head and neck. *N Engl J Med* 2004;350:1937-1944.

¹¹ Bernier J, Cooper JS, Pajak TF, et al. Defining risk levels in locally advanced head and neck cancers: A comparative analysis of concurrent postoperative radiation plus chemotherapy trials of the EORTC (#22931) and RTOG (#9501). *Head Neck* 2005;27:843-850.

Note: This is the NCCN Guidelines: Poland Edition. For definitions, see page DEF-1.

Note: All recommendations are category 2A unless otherwise indicated.

Clinical Trials: NCCN believes that the best management of any patient with cancer is in a clinical trial. Participation in clinical trials is especially encouraged.

PRESENTATION

Neck mass →

- H&P^{a,b}
- Complete head and neck exam with attention to skin; palpation of the oropharynx; mirror and fiberoptic examination as clinically indicated to examine nasopharynx, oropharynx, hypopharynx, and larynx

→ FNA^c

PATHOLOGY

Squamous cell carcinoma, adenocarcinoma, and anaplastic/undifferentiated epithelial tumors^d

Lymphoma →

Thyroid →

Melanoma →

WORKUP

- CT with contrast or MRI with contrast (skull base through thoracic inlet)^e
- *if CT and/or MRI is negative*, FDG PET/CT as indicated (before EUA)^e
- Chest CT with contrast (if PET/CT not done)^e
- HPV, EBV testing for squamous cell or undifferentiated histology^f
- Thyroglobulin, calcitonin, PAX8, and/or TTF staining for adenocarcinoma and anaplastic/undifferentiated tumors
- As clinically indicated:
 - ▶ Dental evaluation^g
 - ▶ Nutrition, speech and swallowing evaluation/therapy^h
 - ▶ Smoking cessation counseling^a
 - ▶ Fertility/reproductive counselingⁱ

→ [See NCCN Guidelines for Non-Hodgkin Lymphomas](#)

→ [See NCCN Guidelines for Thyroid Carcinoma](#)

Workup and treatment per [NCCN Guidelines for Melanoma: Cutaneous](#)

- Skin exam, note regressing lesions

→ [See Workup for Mucosal Melanoma \(MM-1\)](#)

→ [See Primary Therapy for Mucosal Melanoma \(MM-4\)](#)

T0 and p16 (HPV)-positive →

Treat as oropharyngeal cancer ([see ORPH-1](#))

T0 and EBV+ or EBER+ →

Treat as nasopharyngeal cancer ([see NASO-1](#))

Primary found →

Treat as appropriate ([See NCCN Guidelines Index](#))

Primary not found^j →

[See Workup and Treatment \(OCC-2\)](#)

^a H&P should include documentation and quantification (pack years smoked) of tobacco use history. All current smokers should be advised to quit smoking, and former smokers should be advised to remain abstinent from smoking. For additional cessation support, refer to the Patient/Provider Smoking Cessation Resources in the [NCCN Guidelines for Smoking Cessation](#).

^b Screen for depression ([See NCCN Guidelines for Distress Management](#)).

^c Repeat FNA, core, or open biopsy may be necessary for uncertain or non-diagnostic histologies. Patient should be prepared for neck dissection at time of open biopsy, if indicated.

^d Determined with appropriate immunohistochemical stains.

^e [See Principles of Imaging \(IMG-A\)](#).

^f Whether HPV or EBV positive status may help to define the radiation fields is being investigated [[See Principles of Radiation Therapy \(OCC-A\)](#) and [Discussion](#)].

^g [See Principles of Dental Evaluation and Management \(DENT-A\)](#).

^h [See Principles of Nutrition: Management and Supportive Care \(NUTR-A\)](#).

ⁱ See fertility and reproductive endocrine considerations in the [NCCN Guidelines for Adolescent and Young Adult \(AYA\) Oncology](#).

^j Strongly consider referral to a high-volume, multidisciplinary cancer center.

Note: This is the NCCN Guidelines: Poland Edition. For definitions, see page DEF-1.

Note: All recommendations are category 2A unless otherwise indicated.

Clinical Trials: NCCN believes that the best management of any patient with cancer is in a clinical trial. Participation in clinical trials is especially encouraged.





PATHOLOGIC WORKUP FINDINGS

DEFINITIVE TREATMENT



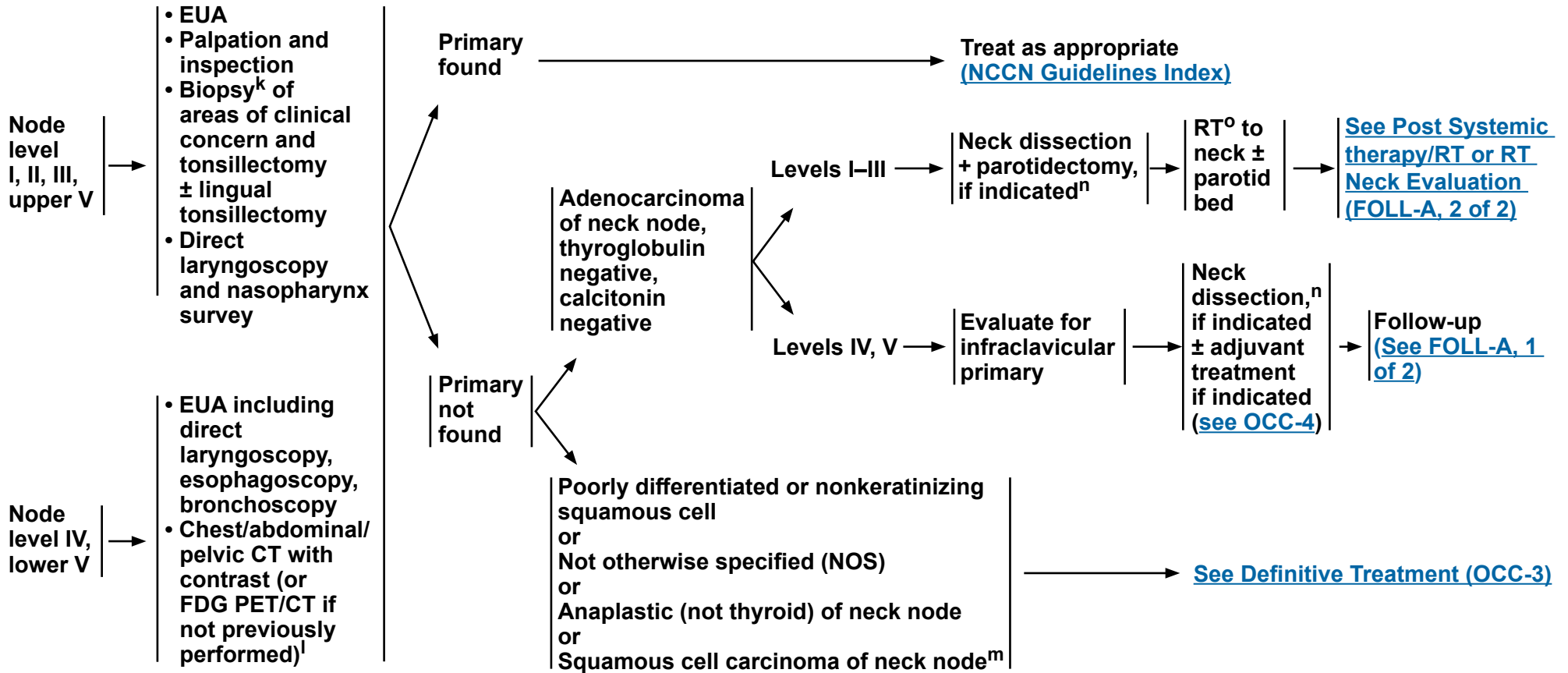

^k Image-guided (US or CT) needle biopsy of cystic neck nodes may offer better diagnostic yield than FNA by palpation alone for initial diagnosis in this setting.

^l See Principles of Imaging (IMG-A).

^m HPV and EBV testing are suggested if not yet done.

ⁿ See Principles of Surgery (SURG-A).

^o See Principles of Radiation Therapy (OCC-A).

Note: This is the NCCN Guidelines: Poland Edition. For definitions, see page DEF-1.

Note: All recommendations are category 2A unless otherwise indicated.

Clinical Trials: NCCN believes that the best management of any patient with cancer is in a clinical trial. Participation in clinical trials is especially encouraged.



HISTOLOGY

DEFINITIVE TREATMENT^P



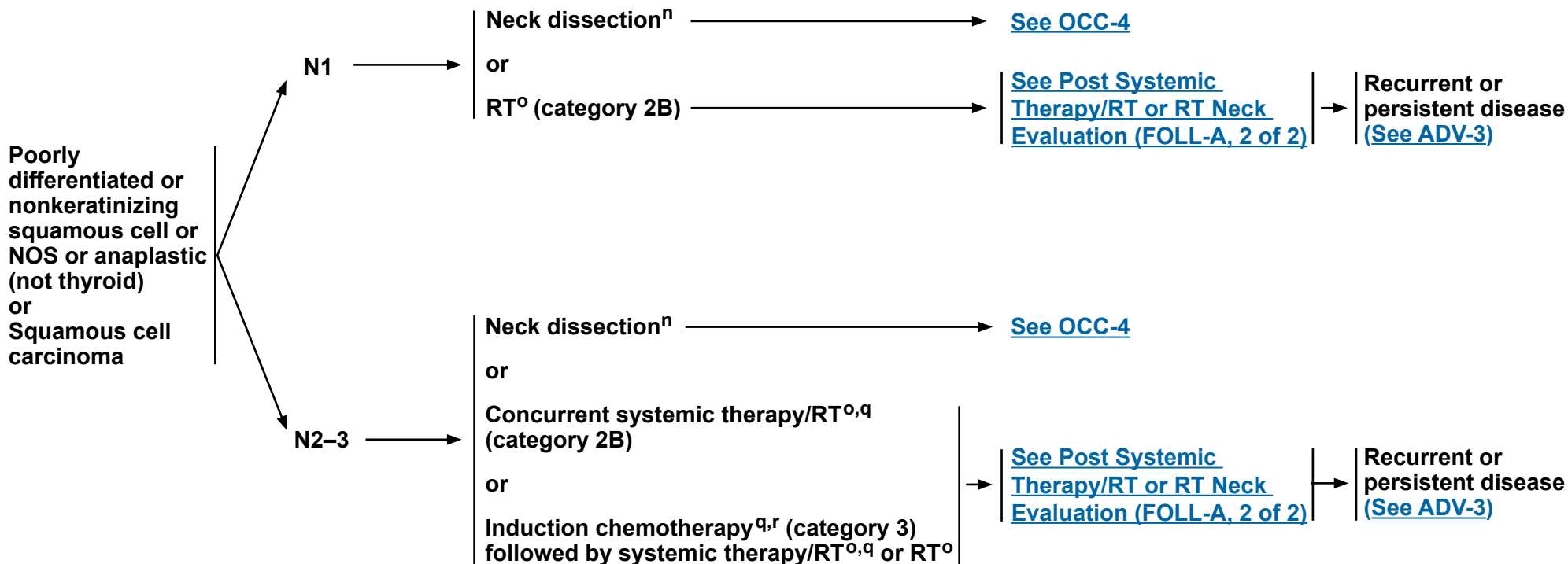

ⁿ See Principles of Surgery (SURG-A).

^o See Principles of Radiation Therapy (OCC-A).

^P Treatment for nasopharyngeal (NASO-2) and p16-positive oropharyngeal cancers (ORPHPV-3 and ORPHPV-4) may guide management of EBV-positive and p16-positive occult primary tumors.

^q See Principles of Systemic Therapy for Non-Nasopharyngeal Cancers (SYST-A).

^r See Discussion on induction chemotherapy.

Note: This is the NCCN Guidelines: Poland Edition. For definitions, see page DEF-1.

Note: All recommendations are category 2A unless otherwise indicated.

Clinical Trials: NCCN believes that the best management of any patient with cancer is in a clinical trial. Participation in clinical trials is especially encouraged.



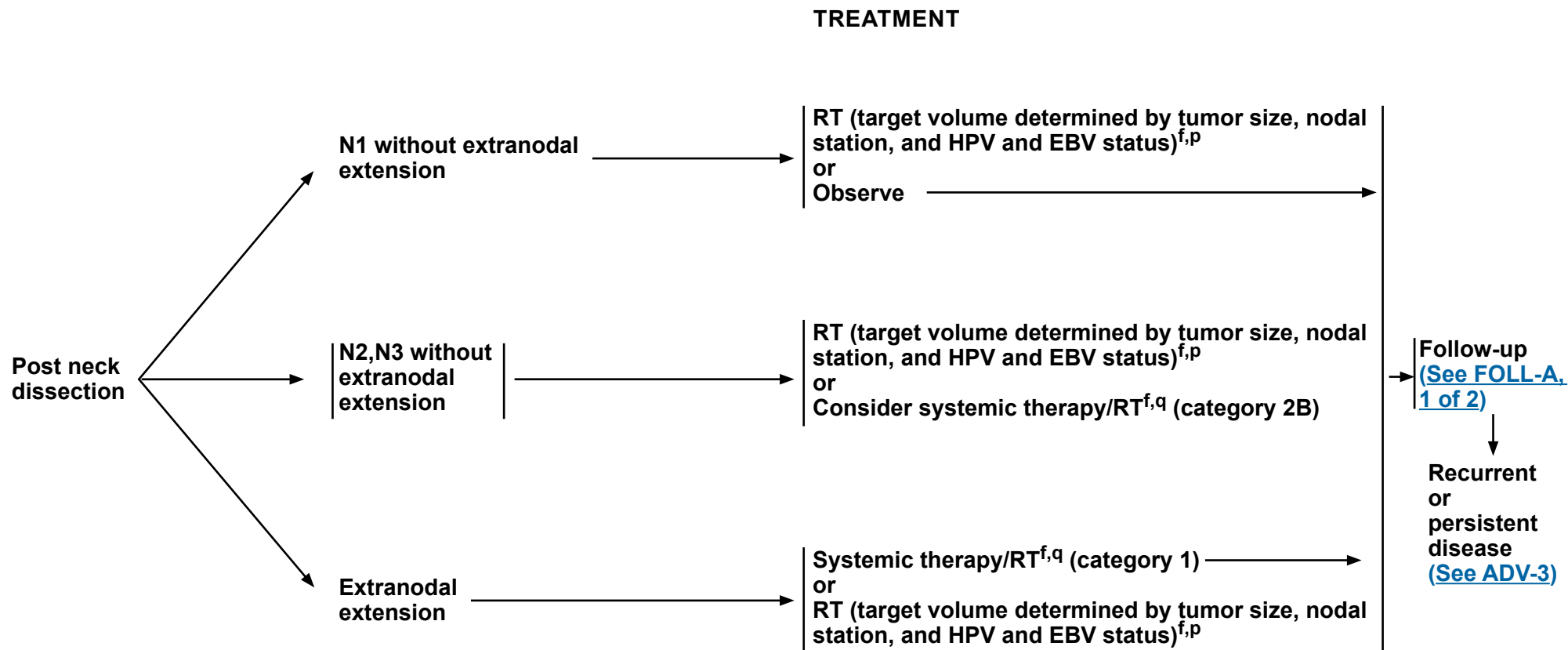

^f Whether HPV or EBV positive status may help to define the radiation fields is being investigated [[See Principles of Radiation Therapy \(OCC-A\)](#) and [Discussion](#)].

^P Treatment for nasopharyngeal ([NASO-2](#)) and p16-positive oropharyngeal cancers ([ORPHPV-3](#) and [ORPHPV-4](#)) may guide management of EBV-positive and p16-positive occult primary tumors.

^Q [See Principles of Systemic Therapy for Non-Nasopharyngeal Cancers \(SYST-A\)](#).

Note: This is the NCCN Guidelines: Poland Edition. For definitions, see page [DEF-1](#).

Note: All recommendations are category 2A unless otherwise indicated.

Clinical Trials: NCCN believes that the best management of any patient with cancer is in a clinical trial. Participation in clinical trials is especially encouraged.



**PRINCIPLES OF RADIATION THERAPY^{1,2}****DEFINITIVE:****RT Alone**• **PTV**

- ▶ **High risk: Involved lymph nodes [this includes possible local subclinical infiltration at the high-risk level lymph node(s)]**
 - ◊ **Fractionation:**
 - **66 Gy (2.2 Gy/fraction) to 70 Gy (2.0 Gy/fraction); daily Monday–Friday in 6–7 weeks³**
 - **Mucosal dosing: 50–66 Gy (2.0 Gy/fraction) to putative mucosal sites, depending on field size. Consider higher dose to 60–66 Gy to particularly suspicious areas**
- ▶ **Low to intermediate risk: Sites of suspected subclinical spread**
 - ◊ **44–50 Gy (2.0 Gy/fraction) to 54–63 Gy (1.6–1.8 1.7–2.0 Gy/fraction)⁴**

CONCURRENT SYSTEMIC THERAPY/RT:^{5,6}• **PTV**

- ▶ **High risk: Typically 70 Gy (2.0 Gy/fraction)**
- ▶ **Mucosal dosing: 50–60 Gy (2.0 Gy/fraction) to putative mucosal primary sites, depending on field size and use of chemotherapy. Consider higher dose to 60–66 Gy to particularly suspicious areas**
- ▶ **Low to intermediate risk: 44–50 Gy (2.0 Gy/fraction) to 54–63 Gy (1.6–1.8 1.7–2.0 Gy/fraction)⁴**

Either IMRT or 3D-CRT is recommended when targeting the pharyngeal axis to minimize the dose to critical structures. Use of proton therapy is an area of active investigation. Proton therapy may be considered when normal tissue constraints cannot be met by photon-based therapy.

¹ For squamous cell carcinoma, adenocarcinoma, and poorly differentiated carcinoma.

² [See Principles of Radiation Techniques \(RAD-A\)](#) and [Discussion](#).

³ For doses >70 Gy, some clinicians feel that the fractionation should be slightly modified (eg, <2.0 Gy/fraction for at least some of the treatment) to minimize toxicity. An additional 2–3 doses can be added depending on clinical circumstances.

⁴ Suggest 44–50 Gy in 3D-CRT and sequentially planned IMRT or 54–63 Gy with IMRT dose painting technique (dependent on dose per fraction).

⁵ [See Principles of Systemic Therapy for Non-Nasopharyngeal Cancers \(SYST-A\)](#).

⁶ Based on published data, concurrent systemic therapy/RT most commonly uses conventional fractionation at 2.0 Gy per fraction to a typical dose of 70 Gy in 7 weeks with single-agent cisplatin given every 3 weeks at 100 mg/m²; 2–3 cycles of chemotherapy are used depending on the radiation fractionation scheme (RTOG 0129) (Ang KK, Harris J, Wheeler R, et al. Human papillomavirus and survival of patients with oropharyngeal cancer. *N Engl J Med* 2010;363:24-35). When carboplatin and 5-FU are used, the recommended regimen is standard fractionation plus 3 cycles of chemotherapy. (Bourhis J, Sire C, Graff P, et al. Concomitant chemoradiotherapy versus acceleration of radiotherapy with or without concomitant chemotherapy in locally advanced head and neck carcinoma (GORTEC 99-02): an open-label phase 3 randomised trial. *Lancet Oncol* 2012;13:145-153). Other fraction sizes (eg, 1.8 Gy, conventional), multiagent chemotherapy, other dosing schedules of cisplatin, or altered fractionation with chemotherapy are efficacious, and there is no consensus on the optimal approach. In general, the use of concurrent systemic therapy/RT carries a high toxicity burden; altered fractionation or multiagent chemotherapy will likely further increase the toxicity burden. For any systemic therapy/RT approach, close attention should be paid to published reports for the specific chemotherapy agent, dose, and schedule of administration. Systemic therapy/RT should be performed by an experienced team and should include substantial supportive care.

Note: This is the NCCN Guidelines: Poland Edition. For definitions, see page DEF-1.

Note: All recommendations are category 2A unless otherwise indicated.

Clinical Trials: NCCN believes that the best management of any patient with cancer is in a clinical trial. Participation in clinical trials is especially encouraged.





PRINCIPLES OF RADIATION THERAPY^{1,2}

POSTOPERATIVE:

RT or Concurrent Systemic Therapy/RT^{5,7-10}

- Preferred interval between resection and postoperative RT is ≤6 weeks
- PTV
 - ▶ **High risk: Adverse features such as extranodal extension (See OCC-4)**
 - ◊ **Mucosal dose: 50–66 Gy (2.0 Gy/fraction) to putative mucosal sites, depending on field size. Consider higher dose to 60–66 Gy to particularly suspicious areas**
 - ▶ **Low to intermediate risk: Sites of suspected subclinical spread**
 - ◊ **44–50 Gy (2.0 Gy/fraction) to 54–63 Gy (1.6–1.8 1.7–2.0 Gy/fraction)⁴**

Either IMRT or 3D-CRT is recommended when targeting the pharyngeal axis to minimize the dose to critical structures. Use of proton therapy is an area of active investigation. Proton therapy may be considered when normal tissue constraints cannot be met by photon-based therapy.

¹ For squamous cell carcinoma, adenocarcinoma, and poorly differentiated carcinoma.

² See [Principles of Radiation Techniques \(RAD-A\)](#) and [Discussion](#).

⁴ Suggest 44–50 Gy in 3D-CRT and sequentially planned IMRT or 54–63 Gy with IMRT dose painting technique (dependent on dose per fraction).

⁵ See [Principles of Systemic Therapy for Non-Nasopharyngeal Cancers \(SYST-A\)](#).

⁷ Bernier J, Dommene C, Ozsahin M, et al. Postoperative irradiation with or without concomitant chemotherapy for locally advanced head and neck cancer. *N Engl J Med* 2004;350:1945-1952.

⁸ Cooper JS, Pajak TF, Forastiere AA, et al. Postoperative concurrent radiotherapy and chemotherapy for high-risk squamous-cell carcinoma of the head and neck. *N Engl J Med* 2004;350:1937-1944.

⁹ Bernier J, Cooper JS, Pajak TF, et al. Defining risk levels in locally advanced head and neck cancers: A comparative analysis of concurrent postoperative radiation plus chemotherapy trials of the EORTC (#22931) and RTOG (#9501). *Head Neck* 2005;27:843-850.

¹⁰ Cooper JS, Zhang Q, Pajak TF, et al. Long-term follow-up of the RTOG 9501/intergroup phase III trial: postoperative concurrent radiation therapy and chemotherapy in high-risk squamous cell carcinoma of the head and neck. *Int J Radiat Oncol Biol Phys* 2012;84:1198-1205.

Note: This is the NCCN Guidelines: Poland Edition. For definitions, see page DEF-1.

Note: All recommendations are category 2A unless otherwise indicated.

Clinical Trials: NCCN believes that the best management of any patient with cancer is in a clinical trial. Participation in clinical trials is especially encouraged.





CLINICAL PRESENTATION

WORKUP

Unresected salivary gland mass

- Parotid
- Submandibular
- Minor salivary gland^a

or

Incompletely resected salivary gland mass

- H&P^{b,c} including a complete head and neck exam; mirror and fiberoptic examination as clinically indicated
 - FNA biopsy^d
 - As clinically indicated:
 - ▶ CT/MRI with contrast of skull base to clavicle^e
 - ▶ Chest CT (with or without contrast)^e
 - ▶ Preanesthesia studies
 - ▶ Dental evaluation^f
 - ▶ Nutrition,^g speech and swallowing evaluation
 - ▶ Smoking cessation counseling^b
 - ▶ Fertility/reproductive counseling^h
- Multidisciplinary consultation* as clinically indicated

Clinically benignⁱ or Carcinoma

[See SALI-2](#)

Lymphoma

[See NCCN Guidelines for Non-Hodgkin Lymphomas](#)

* *In Poland, multidisciplinary consultation is required for all oncological patients by the National Health Fund.*

^a Site and stage determine therapeutic approaches.

^b H&P should include documentation and quantification (pack years smoked) of tobacco use history. All current smokers should be advised to quit smoking, and former smokers should be advised to remain abstinent from smoking. For additional cessation support, refer to the Patient/Provider Smoking Cessation Resources in the [NCCN Guidelines for Smoking Cessation](#).

^c Screen for depression ([See NCCN Guidelines for Distress Management](#)).

^d Image-guided (US or CT) needle biopsy of cystic neck nodes may offer better diagnostic yield than FNA by palpation alone for initial diagnosis in this setting.

^e [See Principles of Imaging \(IMG-A\)](#).

^f [See Principles of Dental Evaluation and Management \(DENT-A\)](#).

^g [See Principles of Nutrition: Management and Supportive Care \(NUTR-A\)](#).

^h See fertility and reproductive endocrine considerations in the [NCCN Guidelines for Adolescent and Young Adult \(AYA\) Oncology](#).

ⁱ Characteristics of a benign tumor include mobile superficial lobe, slow growth, painless, V and/or VII intact, and no neck nodes.

Note: This is the NCCN Guidelines: Poland Edition. For definitions, see page DEF-1.

Note: All recommendations are category 2A unless otherwise indicated.

Clinical Trials: NCCN believes that the best management of any patient with cancer is in a clinical trial. Participation in clinical trials is especially encouraged.



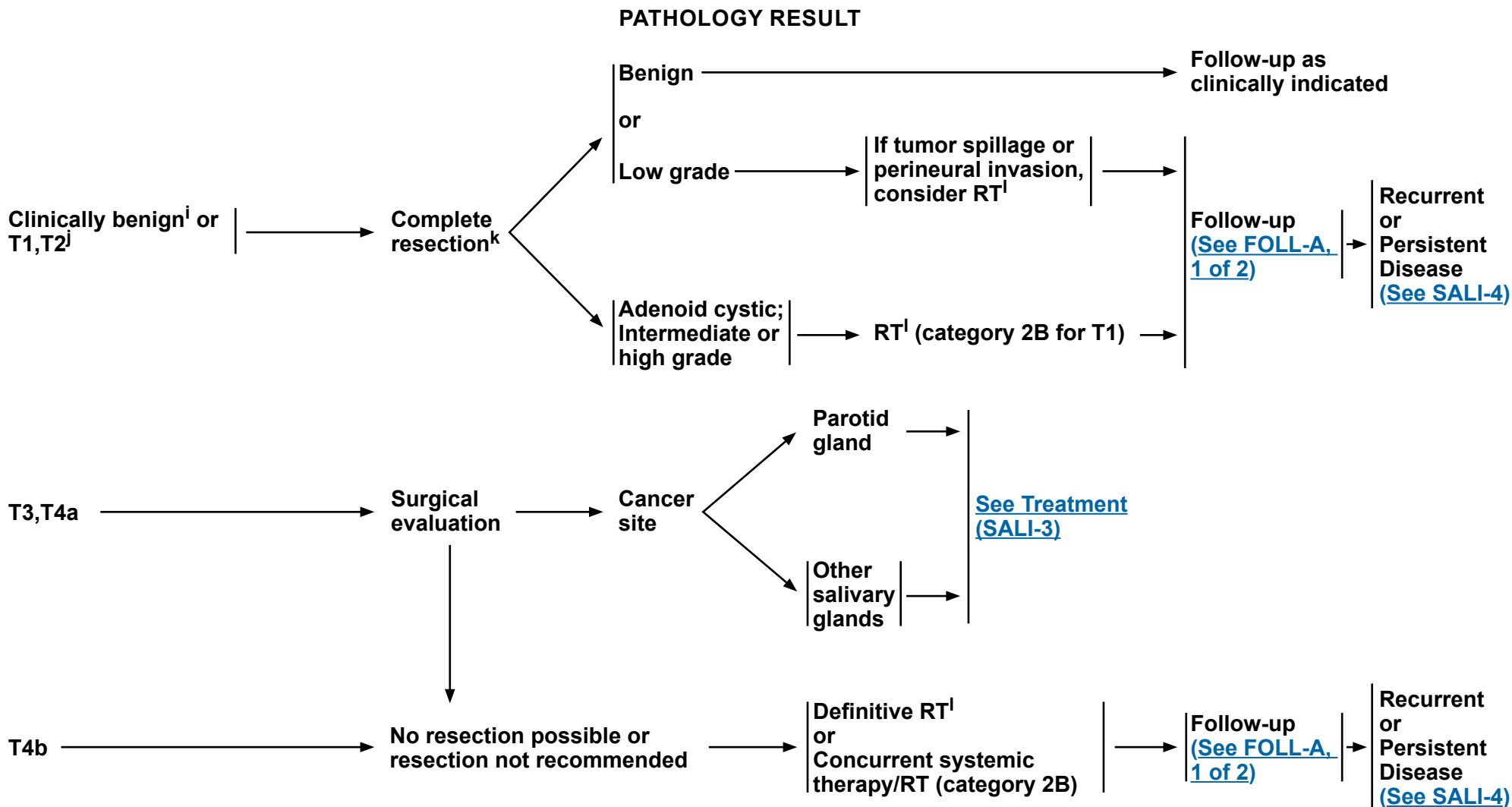

ⁱ Characteristics of a benign tumor include mobile superficial lobe, slow growth, painless, V and/or VII intact, and no neck nodes.

^j If incidental N+ disease is present go to [SALI-3](#).

^k Resection of a clinically benign tumor includes: no enucleation of lateral lobe and intraoperative communication with pathologist if indicated.

^l [See Principles of Radiation Therapy \(SALI-A\)](#).

Note: This is the NCCN Guidelines: Poland Edition. For definitions, see page [DEF-1](#).

Note: All recommendations are category 2A unless otherwise indicated.

Clinical Trials: NCCN believes that the best management of any patient with cancer is in a clinical trial. Participation in clinical trials is especially encouraged.



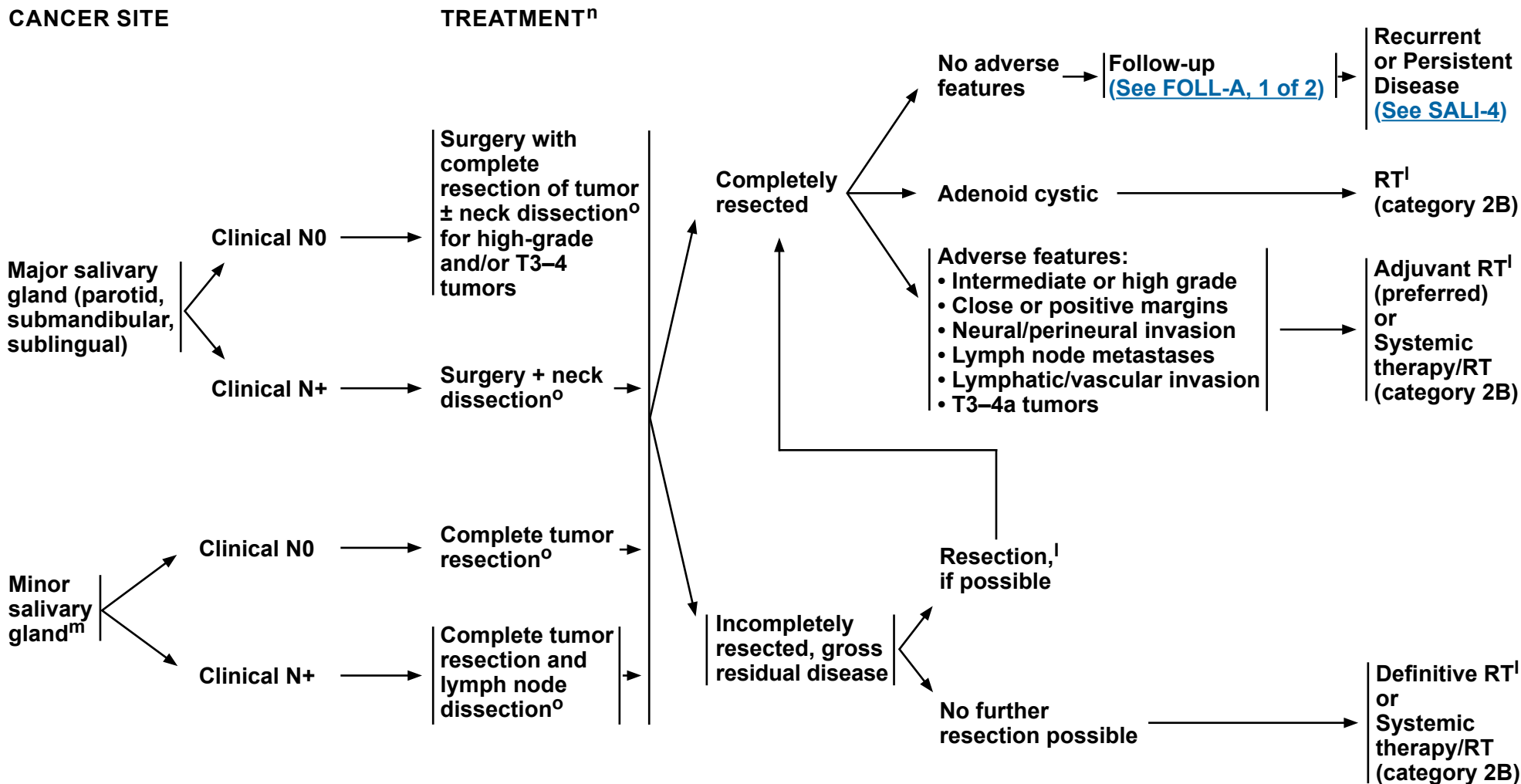

^l See Principles of Radiation Therapy (SALI-A).

^m For submandibular and sublingual gland tumors, complete gland and tumor resection is recommended.

ⁿ The facial nerve should be preserved if possible; strongly consider referral to a specialized center with reconstructive expertise.

^o See Principles of Surgery (SURG-A).

Note: This is the NCCN Guidelines: Poland Edition. For definitions, see page DEF-1.

Note: All recommendations are category 2A unless otherwise indicated.

Clinical Trials: NCCN believes that the best management of any patient with cancer is in a clinical trial. Participation in clinical trials is especially encouraged.



NCCN Guidelines Version 2.2022: Poland Edition

Salivary Gland Tumors



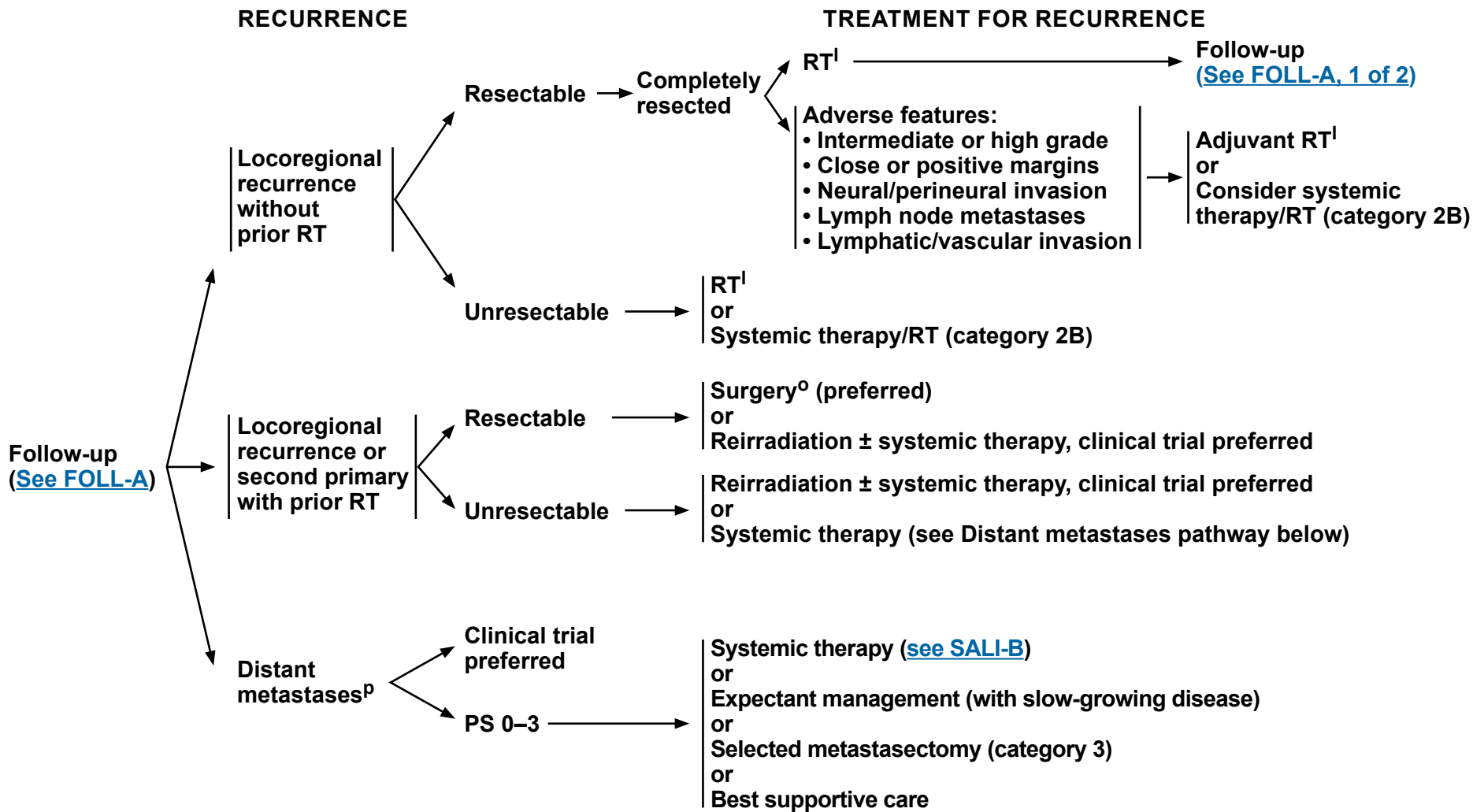

^I See Principles of Radiation Therapy (SALI-A).

^O See Principles of Surgery (SURG-A).

^P For salivary ductal carcinomas and adenocarcinomas, use NGS profiling and other appropriate biomarker testing to check status of androgen receptor (AR), HER2, *NTRK*, *HRAS*, *PIK3CA*, and tumor mutational burden (TMB) prior to treatment.

PS = Performance Status (ECOG)

Note: This is the NCCN Guidelines: Poland Edition. For definitions, see page DEF-1.

Note: All recommendations are category 2A unless otherwise indicated.

Clinical Trials: NCCN believes that the best management of any patient with cancer is in a clinical trial. Participation in clinical trials is especially encouraged.



**PRINCIPLES OF RADIATION THERAPY^{1,2,3}****DEFINITIVE:****RT Alone or Concurrent Systemic Therapy/RT**

- Photon or photon/electron therapy or highly conformal radiation therapy techniques
- PTV:
 - ▶ High risk: Primary tumor and involved lymph nodes [this includes possible local subclinical infiltration at the primary and at the high-risk level lymph node(s)]
 - ◊ Fractionation: 66 Gy (2.0 Gy/fraction) to 70–70.2 Gy (1.8–2.0 Gy/fraction); daily Monday–Friday in 6–7 weeks⁴
 - ▶ Low to intermediate risk: Sites of suspected subclinical spread
 - ◊ 44–50 Gy (2.0 Gy/fraction) to 54–63 Gy (1.6–1.8 Gy/fraction)⁵

POSTOPERATIVE RT:**RT Alone or Concurrent Systemic Therapy/RT**

- Preferred interval between resection and postoperative RT is ≤6 weeks
- Photon or photon/electron therapy
- PTV
 - ▶ High risk: Adverse features such as positive margins ([see SALI-3](#))
 - ◊ 60–66 Gy (2.0 Gy/fraction); daily Monday–Friday in 6–7 weeks
 - ▶ Low to intermediate risk: Sites of suspected subclinical spread
 - ◊ 44–50 Gy (2.0 Gy/fraction) to 54–63 Gy (1.6–1.8 Gy/fraction)⁵

Either IMRT or 3D-CRT is recommended. Proton therapy can be considered when normal tissue constraints cannot be met by photon-based therapy.

¹ [See Principles of Radiation Techniques \(RAD-A\)](#) and [Discussion](#).

² Neutron therapy was historically considered a promising solution for unresectable salivary gland cancers, but this therapy is currently offered at only one center in the United States. Pfister DG, Spencer S, Brizel DM, et al. NCCN Head and Neck Cancers, Version 1.2015. J Natl Compr Canc Netw 2015;13:847-855.

³ In general, the reirradiated population of head and neck cancer patients described in current literature represents a diverse but highly selected group of patients treated in centers where there is a high level of expertise and systems in place for managing acute and long-term toxicities. When the goal of treatment is curative and surgery is not an option, reirradiation strategies can be considered for patients who: develop locoregional failures or second primaries at ≥6 months after the initial radiotherapy; can receive additional doses of radiotherapy of at least 60 Gy; and can tolerate concurrent chemotherapy. Organs at risk for toxicity should be carefully analyzed through review of dose-volume histograms, and consideration for acceptable doses should be made on the basis of time interval since original radiotherapy, anticipated volumes to be included, and patient's life expectancy. For reirradiation dosing, [see Principles of Radiation Techniques \(RAD-A\)](#). Proton therapy can be considered when normal tissue constraints cannot be met by photon-based therapy. (Takiar V, Garden AS, Ma D, et al. Reirradiation of head and neck cancers with intensity modulated radiation therapy: Outcomes and analyses. Int J Radiat Oncol Biol Phys 2016;95:1117-1131.)

⁴ For doses >70 Gy, some clinicians feel that the fractionation should be slightly modified (eg, <2.0 Gy/fraction for at least some of the treatment) to minimize toxicity. An additional 2–3 doses can be added depending on clinical circumstances.

⁵ Suggest 44–50 Gy in 3D-CRT and sequentially planned IMRT or 54–63 Gy with IMRT dose painting technique (dependent on dose per fraction).

Note: This is the NCCN Guidelines: Poland Edition. For definitions, see page DEF-1.

Note: All recommendations are category 2A unless otherwise indicated.

Clinical Trials: NCCN believes that the best management of any patient with cancer is in a clinical trial. Participation in clinical trials is especially encouraged.

SYSTEMIC THERAPY FOR SALIVARY GLAND TUMORS

<p>Recurrent, Unresectable, or Metastatic Salivary Gland Tumors (with no surgery or RT option)</p> <ul style="list-style-type: none"> The choice of systemic therapy should be individualized based on patient characteristics (eg, PS, goals of therapy). 	
<p>Preferred Regimens</p> <ul style="list-style-type: none"> None 	
<p>Other Recommended Regimens</p> <ul style="list-style-type: none"> Cisplatin/vinorelbine¹ Cisplatin/doxorubicin/cyclophosphamide² [category 2B] Paclitaxel (category 2A for non-adenoid cystic carcinoma [ACC]; category 2B for ACC)³ Carboplatin/paclitaxel^{4,5} Carboplatin/gemcitabine⁶ 	<p>Useful in Certain Circumstances</p> <ul style="list-style-type: none"> Participation in clinical trials or possibly upon individual request for Rescue Access to Drug Technology (RDTL) Androgen-receptor therapy for AR+ tumors <ul style="list-style-type: none"> Leuprolide⁷ Bicalutamide^{8,9} NTRK therapy for NTRK-gene fusion-positive tumors <ul style="list-style-type: none"> Larotrectinib^{9,10} Entrectinib¹¹ HER2-targeted therapy for HER2+ tumors^a <ul style="list-style-type: none"> Trastuzumab^{b,12} Ado-trastuzumab emtansine (TDM-1)¹³ Trastuzumab/pertuzumab^{b,14} Docetaxel/trastuzumab^{b,15} Fam-trastuzumab deruxtecan-nxki (category 2B)¹⁶ Lenvatinib (category 2B) for adenoid cystic carcinoma¹⁷ Axitinib (category 2B)¹⁸ Sorafenib (category 2B)¹⁹ Pembrolizumab (for TMB-H tumors [≥10 mut/Mb])²⁰

^a Refer to ASCO/CAP guidelines for HER2 testing (Wolff AC, Hammond MEH, Allison KH, et al. Human epidermal growth factor receptor 2 testing in breast cancer: American Society of Clinical Oncology/College of American Pathologists clinical practice guideline focused update. J Clin Oncol 2018;36:2105-2122).

^b An FDA-approved biosimilar is an appropriate substitute for trastuzumab.

Note: This is the NCCN Guidelines: Poland Edition. For definitions, see page DEF-1.

Note: All recommendations are category 2A unless otherwise indicated.

Clinical Trials: NCCN believes that the best management of any patient with cancer is in a clinical trial. Participation in clinical trials is especially encouraged.

References



**SYSTEMIC THERAPY FOR SALIVARY GLAND TUMORS**

- ¹ Airoidi M, Pedani F, Succo G, et al. Phase II randomized trial comparing vinorelbine versus vinorelbine plus cisplatin in patients with recurrent salivary gland malignancies. *Cancer* 2001;91:541-547.
- ² Licitra L, Cavina R, Grandi C, et al. Cisplatin, doxorubicin and cyclophosphamide in advanced salivary gland carcinoma. A phase II trial of 22 patients. *Ann Oncol* 1996;7:640-642.
- ³ Gilbert J, Li Y, Pinto HA, et al. Phase II trial of taxol in salivary gland malignancies (E1394): a trial of the Eastern Cooperative Oncology Group. *Head Neck*. 2006;28:197-204.
- ⁴ Nakano K, Sato Y, Sasaki T, et al. Combination chemotherapy of carboplatin and paclitaxel for advanced/metastatic salivary gland carcinoma patients: differences in responses by different pathological diagnoses. *Acta Otolaryngol.* 2016;136:948-51.
- ⁵ Airoidi M, Fornari G, Pedani F, et al. Paclitaxel and carboplatin for recurrent salivary gland malignancies. *Anticancer Res.* 2000;20:3781-3.
- ⁶ Laurie SA, Siu LL, Winquist E, et al. A phase 2 study of platinum and gemcitabine in patients with advanced salivary gland cancer: a trial of the NCIC Clinical Trials Group. *Cancer.* 2010;116:362-8.
- ⁷ Fushimi C, Tada Y, Takahashi H, et al. A prospective phase II study of combined androgen blockade in patients with androgen receptor-positive metastatic or locally advanced unresectable salivary gland carcinoma. *Ann Oncol* 2018;29:979-984.
- ⁸ Boon E, van Boxtel W, Buter J, et al. Androgen deprivation therapy for androgen receptor-positive advanced salivary duct carcinoma: a nationwide case series of 35 patients in the Netherlands. *Head Neck* 2018;40:605-613.
- ⁹ Drilon A, Laetsch TW, Kummar S, et al. Efficacy of larotrectinib in TRK fusion-positive cancers in adults and children. *N Engl J Med* 2018;378:731-739.
- ¹⁰ Hong DS, Bauer TM, Lee JJ, et al. Larotrectinib in adult patients with solid tumours: a multi-centre, open-label, phase I dose-escalation study. *Ann Oncol* 2019;30:325-331.
- ¹¹ Doebele RC, Drilon A, Paz-Ares L, et al. Entrectinib in patients with advanced or metastatic NTRK fusion-positive solid tumours: integrated analysis of three phase 1-2 trials. *Lancet Oncol* 2020;21:271-282.
- ¹² Thorpe LM, Schrock AB, Erlich RL, et al. Significant and durable clinical benefit from trastuzumab in 2 patients with HER2-amplified salivary gland cancer and a review of the literature. *Head Neck* 2017;39:E40-E44.
- ¹³ Jhaveri KL, Wang XV, Makker V, et al. Ado-trastuzumab emtansine (T-DM1) in patients with HER2-amplified tumors excluding breast and gastric/gastroesophageal junction (GEJ) adenocarcinomas: results from the NCI-MATCH trial (EAY131) subprotocol Q. *Ann Oncol* 2019;30:1821-1830.
- ¹⁴ Kurzrock R, Bowles DW, Kang H, et al. Targeted therapy for advanced salivary gland carcinoma based on molecular profiling: results from MyPathway, a phase IIa multiple basket study. *Ann Oncol* 2020;31:412-421.
- ¹⁵ Takahashi H, Tada Y, Saotome T, et al. Phase II trial of trastuzumab and docetaxel in patients with human epidermal growth factor receptor 2-positive salivary duct carcinoma. *J Clin Oncol* 2019;37:125-134.
- ¹⁶ Bando H, Kinoshita I, Modi S, et al. Trastuzumab deruxtecan (T-DXd) in patients with human epidermal growth factor receptor 2 (HER2)-expressing salivary duct carcinoma: Subgroup analysis of two phase 1 studies. *J Clin Oncol* 39, 2021 (suppl 15; abstr 6079).
- ¹⁷ Tchekmedyan V, Sherman EJ, Dunn L, et al. Phase II study of lenvatinib in patients with progressive, recurrent or metastatic adenoid cystic carcinoma. *J Clin Oncol* 2019;37:1529-1537.
- ¹⁸ Locati LD, Cavalieri S, Bergamini C, et al. Phase II trial with axitinib in recurrent and/or metastatic salivary gland cancers of the upper aerodigestive tract. *Head Neck* 2019;41:3670-3676.
- ¹⁹ Thomson DJ, Silva P, Denton K, et al. Phase II trial of sorafenib in advanced salivary adenoid cystic carcinoma of the head and neck. *Head Neck* 2015;37:182-187.
- ²⁰ Marabelle A, Fakih M, Lopez J, et al. Association of tumour mutational burden with outcomes in patients with advanced solid tumours treated with pembrolizumab: prospective biomarker analysis of the multicohort, open-label, phase 2 KEYNOTE-158 study. *Lancet Oncol* 2020;21:1353-1365.

Note: This is the NCCN Guidelines: Poland Edition. For definitions, see page DEF-1.

Note: All recommendations are category 2A unless otherwise indicated.

Clinical Trials: NCCN believes that the best management of any patient with cancer is in a clinical trial. Participation in clinical trials is especially encouraged.





PRESENTATION

WORKUP

TREATMENT

Biopsy confirms diagnosis of mucosal malignant melanoma^a

- H&P^{b,c} including complete head and neck exam; mirror and fiberoptic examination as clinically indicated
- Verification of pathology using appropriate staining (HMB-45, S-100, Melan-A)
- CT with contrast and/or MRI with contrast to determine anatomic extent of disease, particularly for sinus disease^d
- As clinically indicated:
 - ▶ ~~Chest CT (with or without contrast)^d~~
 - ▶ Consider FDG PET/CT or chest/abdominal/pelvic CT with contrast, and brain MRI (with and without contrast) to rule out metastatic disease^d
 - ▶ Dental/prosthetic evaluation^e
 - ▶ Nutrition, speech and swallowing evaluation/therapy^f
 - ▶ ~~Smoking cessation counseling^a~~
 - ▶ Fertility/reproductive counseling^g

Multidisciplinary consultation* as clinically indicated

Sinus or nasal cavity mucosal melanoma

[See Primary Treatment \(MM-2\)](#)

Oral cavity, oropharynx, larynx, or hypopharynx mucosal melanoma

[See Primary Treatment \(MM-3\)](#)

* In Poland, multidisciplinary consultation is required for all oncological patients by the National Health Fund.

^a Image-guided (US or CT) needle biopsy of cystic neck nodes may offer better diagnostic yield than FNA by palpation alone for initial diagnosis in this setting.

^b H&P should include documentation and quantification (pack years smoked) of tobacco use history. All current smokers should be advised to quit smoking, and former smokers should be advised to remain abstinent from smoking. For additional cessation support, refer to the Patient/Provider Smoking Cessation Resources in the [NCCN Guidelines for Smoking Cessation](#).

^c Screen for depression (See [NCCN Guidelines for Distress Management](#)).

^d See [Principles of Imaging \(IMG-A\)](#).

^e See [Principles of Dental Evaluation and Management \(DENT-A\)](#).

^f See [Principles of Nutrition: Management and Supportive Care \(NUTR-A\)](#).

^g See fertility and reproductive endocrine considerations in the [NCCN Guidelines for Adolescent and Young Adult \(AYA\) Oncology](#).

Note: This is the NCCN Guidelines: Poland Edition. For definitions, see page DEF-1.

Note: All recommendations are category 2A unless otherwise indicated.

Clinical Trials: NCCN believes that the best management of any patient with cancer is in a clinical trial. Participation in clinical trials is especially encouraged.





NCCN Guidelines Version 2.2022: Poland Edition

Mucosal Melanoma



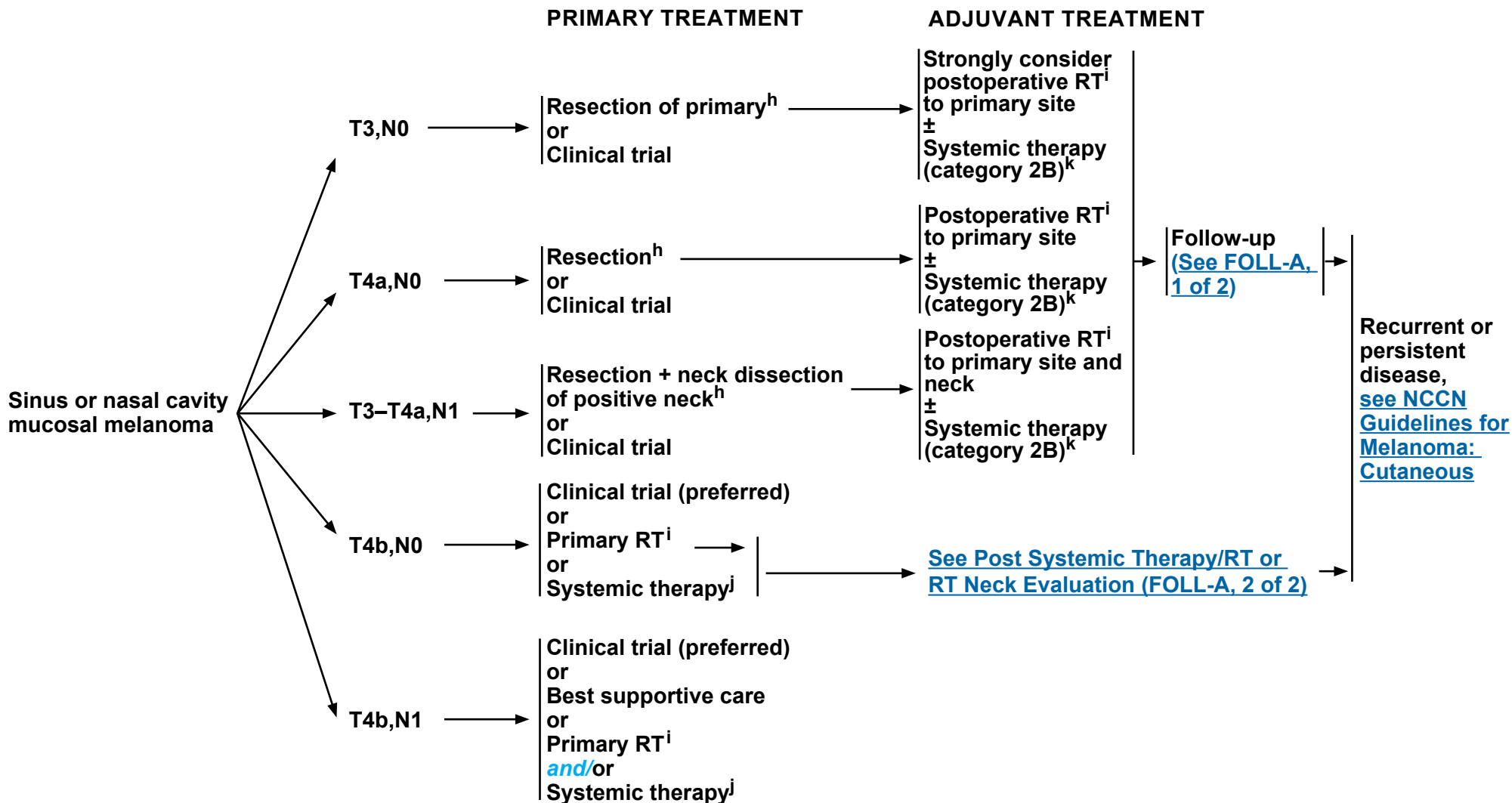

^h See Principles of Surgery (SURG-A).

ⁱ See Principles of Radiation Therapy (MM-A).

^j See Systemic Therapy for Metastatic or Unresectable Disease (page ME-1) from the [NCCN Guidelines for Melanoma: Cutaneous](#).

^k While adjuvant systemic therapy may be used for mucosal melanoma, the data to support its use are far thinner than for cutaneous melanoma. Options may include nivolumab (category 2B) or cisplatin/temozolomide (category 2B). See [Discussion](#).

Note: This is the NCCN Guidelines: Poland Edition. For definitions, see page DEF-1.

Note: All recommendations are category 2A unless otherwise indicated.

Clinical Trials: NCCN believes that the best management of any patient with cancer is in a clinical trial. Participation in clinical trials is especially encouraged.



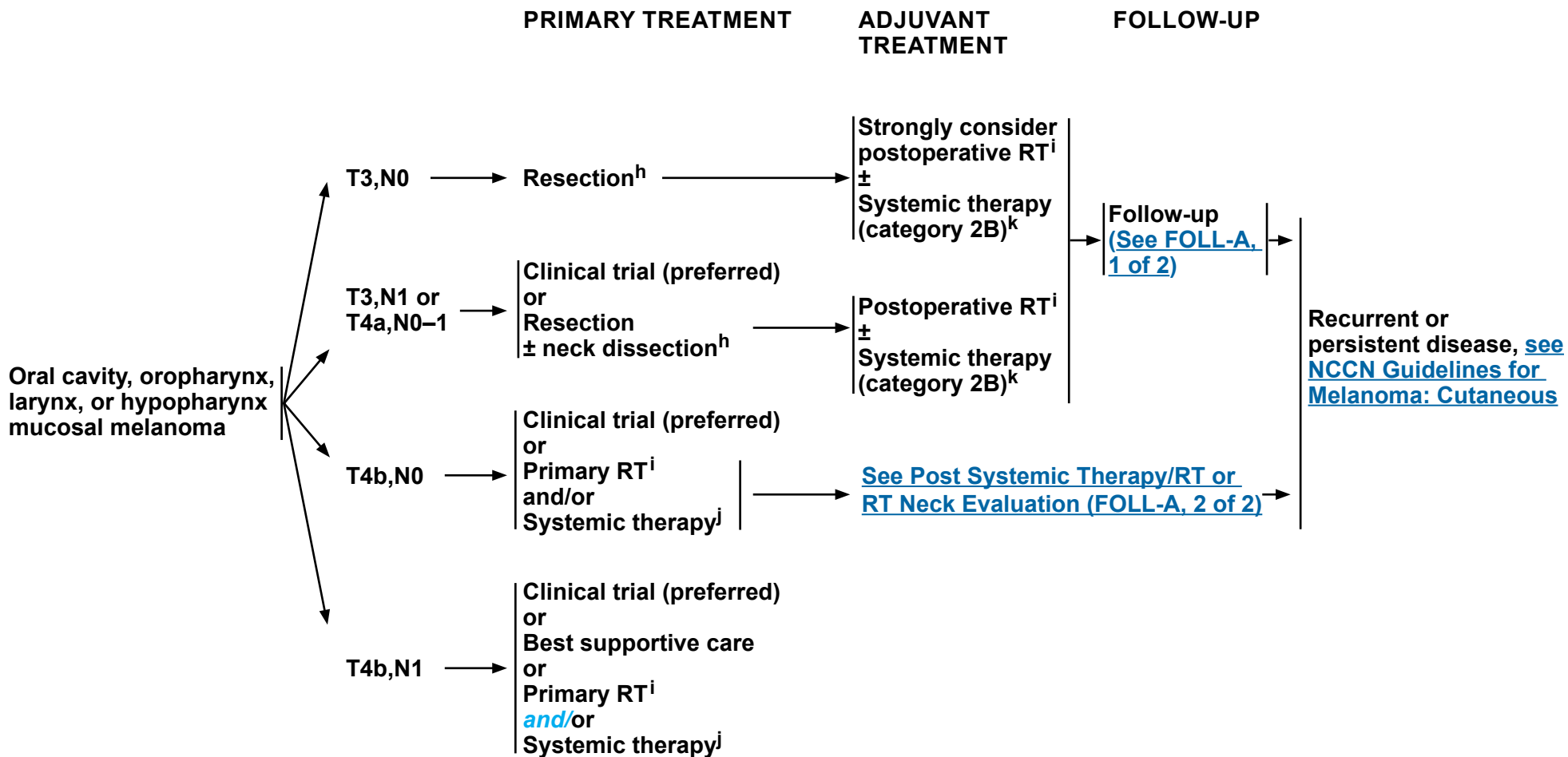

^h See Principles of Surgery (SURG-A).

ⁱ See Principles of Radiation Therapy (MM-A).

^j See Systemic Therapy for Metastatic or Unresectable Disease (page ME-1) from the NCCN Guidelines for Melanoma: Cutaneous.

^k While adjuvant systemic therapy may be used for mucosal melanoma, the data to support its use are far thinner than for cutaneous melanoma. Options may include nivolumab (category 2B) or cisplatin/temozolomide (category 2B). See Discussion.

Note: This is the NCCN Guidelines: Poland Edition. For definitions, see page DEF-1.

Note: All recommendations are category 2A unless otherwise indicated.

Clinical Trials: NCCN believes that the best management of any patient with cancer is in a clinical trial. Participation in clinical trials is especially encouraged.





PRIMARY THERAPY FOR OCCULT PRIMARY- MELANOMA ([Also see NCCN Guidelines for Occult Primary](#))



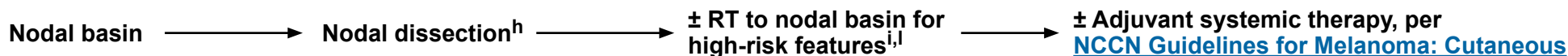

^h See [Principles of Surgery \(SURG-A\)](#).

ⁱ See [Principles of Radiation Therapy \(MM-A\)](#).

^l High-risk: adverse features: >2 nodes, single node >3 cm, extranodal extension, recurrence in nodal basin after previous surgery.

Note: This is the NCCN Guidelines: Poland Edition. For definitions, see page [DEF-1](#).

Note: All recommendations are category 2A unless otherwise indicated.

Clinical Trials: NCCN believes that the best management of any patient with cancer is in a clinical trial. Participation in clinical trials is especially encouraged.



**PRINCIPLES OF RADIATION THERAPY^{1,2}****DEFINITIVE:****RT Alone (unresectable locally advanced melanoma):**

- **PTV:**
 - ▶ **High risk: Primary tumor and involved lymph nodes [this includes possible local subclinical infiltration at the primary site and at the high-risk-level lymph node(s)]**
 - ◊ **66 Gy (2.2 Gy/fraction) to 70 Gy (2.0 Gy/fraction) daily Monday–Friday in 6–7 weeks**
 - ▶ **Low to intermediate risk: Sites suspected of subclinical spread**
 - ◊ **44–50 Gy (2.0 Gy/fraction) to 54–63 Gy (1.6–1.8 Gy/fraction)**
- **Palliative RT doses and schedules may be considered.**
- **Optional dosing schedules may be considered.³**

POSTOPERATIVE:**RT:**

- **Preferred interval between resection and postoperative RT is <6 weeks.**
- **PTV**
 - ▶ **High risk: Adverse features >2 nodes, single node >3 cm, extranodal extension, recurrence in nodal basin after previous surgery²**
 - ◊ **60–66 Gy (2.0 Gy/fraction; daily Monday–Friday) in 6–6.5 weeks**
 - ▶ **Low to intermediate risk: Sites of suspected subclinical spread**
 - ◊ **44–50 Gy (2.0 Gy/fraction) to 54–63 Gy (1.6–1.8 Gy/fraction)**
- **Optional dosing schedules may be considered.³**

Either IMRT or 3D-CRT is recommended. Proton therapy can be considered when normal tissue constraints cannot be met by photon-based therapy.

¹ [See Principles of Radiation Techniques \(RAD-A\)](#) and [Discussion](#).

² Recent studies suggest that increased toxicity may occur when RT is used in combination with BRAF inhibitors. [Anker CJ, Grossmann KF, Atkins MB, et al. Avoiding severe toxicity from combined BRAF inhibitor and radiation treatment: Consensus guidelines from the Eastern Cooperative Oncology Group (ECOG). *Int J Radiat Oncol Biol Phys* 2016;95:632-646.]

³ Optional dose schedules include 48–50 Gy (2.4–3.0 Gy/fraction) and 30–36 Gy (6 Gy/fraction) (Burmeister BH, Henderson MA, Ainslie J, et al. Adjuvant radiotherapy versus observation alone for patients at risk of lymph-node field relapse after therapeutic lymphadenectomy for melanoma: a randomised trial. *Lancet Oncol* 2012;13:589-597; Ballo MT, Bonnen MD, Garden AS, et al. Adjuvant irradiation for cervical node metastases from melanoma. *Cancer* 2003;97:1789-1796; and Moreno MA, Roberts DB, Kupferman ME, et al. Mucosal melanoma of the nose and paranasal sinuses, a contemporary experience from the M. D. Anderson Cancer Center. *Cancer* 2010;116:2215-2223).

Note: This is the NCCN Guidelines: Poland Edition. For definitions, see page DEF-1.

Note: All recommendations are category 2A unless otherwise indicated.

Clinical Trials: NCCN believes that the best management of any patient with cancer is in a clinical trial. Participation in clinical trials is especially encouraged.





FOLLOW-UP RECOMMENDATIONS^a

(based on risk of relapse, second primaries, treatment sequelae, and toxicities)

- H&P exam (including a complete head and neck exam; and mirror and fiberoptic examination):^b
 - ▶ Year 1, every 1–3 mo
 - ▶ Year 2, every 2–6 mo
 - ▶ Years 3–5, every 4–8 mo
 - ▶ >5 years, every 12 mo
- Imaging ([See Principles of Imaging, IMG-A](#))
- Thyroid-stimulating hormone (TSH) every 6–12 mo if neck irradiated.
- Dental evaluation^c for oral cavity and sites exposed to significant intraoral radiation treatment.
- Consider EBV DNA monitoring for nasopharyngeal cancer (category 2B).
- Supportive care and rehabilitation:
 - ▶ Speech/hearing and swallowing evaluation^d and rehabilitation as clinically indicated.
 - ▶ Nutritional evaluation and rehabilitation as clinically indicated until nutritional status is stabilized.^d
 - ▶ Ongoing surveillance for depression ([See NCCN Guidelines for Distress Management](#)).
 - ▶ Smoking cessation^e and alcohol counseling as clinically indicated.
 - ▶ Lymphedema evaluation and rehabilitation, as clinically indicated. (See LYMPH-A in the [NCCN Guidelines for Survivorship](#)).
- Integration of survivorship care and care plan within 1 year, complementary to ongoing involvement from a head and neck oncologist ([See NCCN Guidelines for Survivorship](#)).^f

^a Most recurrences are reported by the patient.

^b For mucosal melanoma and paranasal sinus cancers, a physical exam should include endoscopic inspection for paranasal sinus disease.

^c [See Principles of Dental Evaluation and Management \(DENT-A\)](#).

^d [See Principles of Nutrition: Management and Supportive Care \(NUTR-A\)](#).

^e All current smokers should be advised to quit smoking, and former smokers should be advised to remain abstinent from smoking. For additional cessation support, refer to the Patient/Provider Smoking Cessation Resources in the [NCCN Guidelines for Smoking Cessation](#).

^f Cohen EE, LaMonte SJ, Erb NL, et al. American Cancer Society Head and Neck Cancer Survivorship Care Guideline. *CA Cancer J Clin* 2016;66:203-239.

Note: This is the NCCN Guidelines: Poland Edition. For definitions, see page DEF-1.

Note: All recommendations are category 2A unless otherwise indicated.

Clinical Trials: NCCN believes that the best management of any patient with cancer is in a clinical trial. Participation in clinical trials is especially encouraged.

FOLLOW-UP RECOMMENDATIONS POST SYSTEMIC THERAPY/RT OR RT NECK EVALUATION⁹



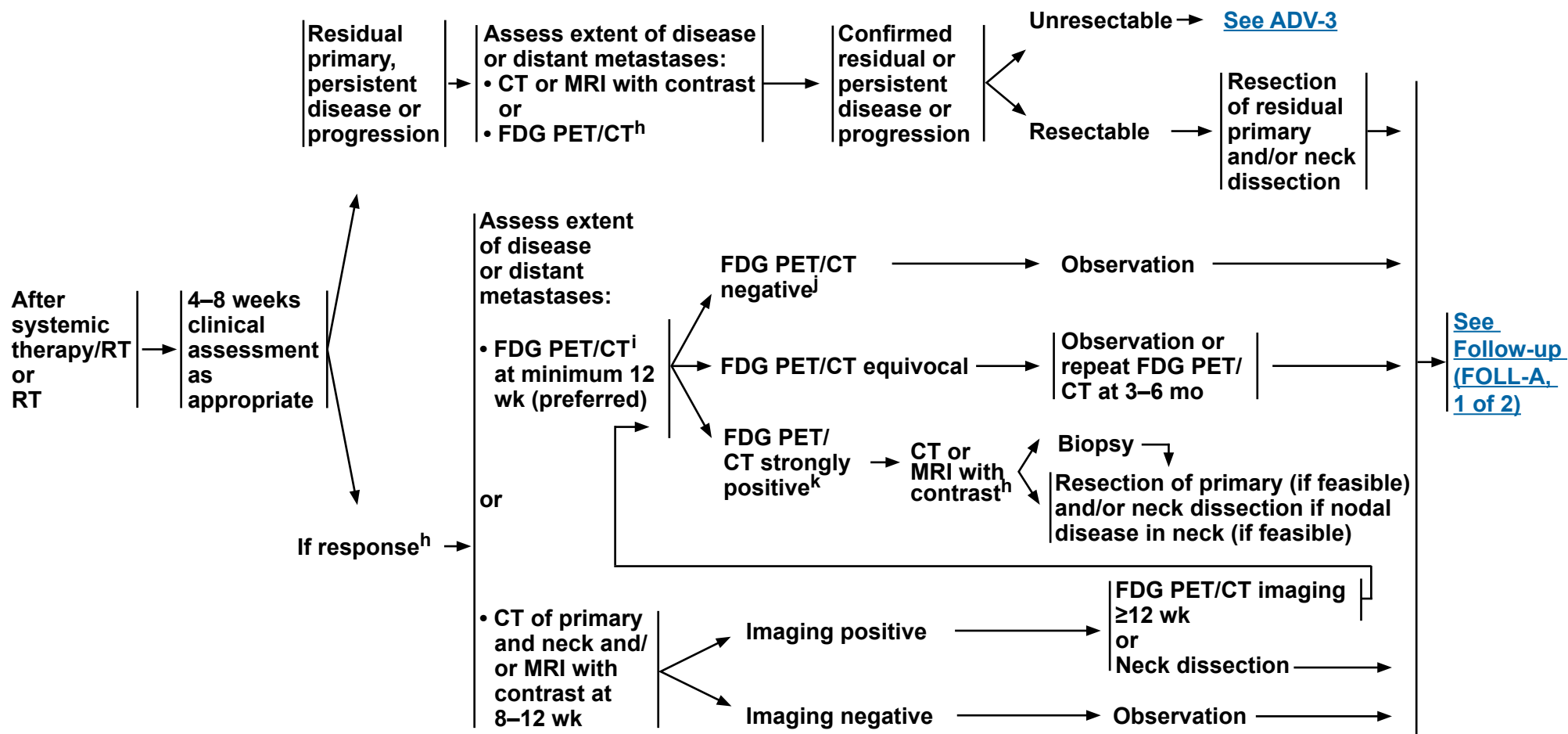

⁹ Adapted with permission from Kutler DI, Patel SG, Shah JP. The role of neck dissection following definitive chemoradiation. *Oncology* 2004;18:993-998.

^h See [Principles of Imaging \(IMG-A\)](#).

ⁱ If an FDG PET/CT is performed and negative for suspicion of persistent cancer, further cross-sectional imaging is optional.

^j PET negative = No or low-grade uptake, felt not suspicious for disease.

^k PET positive = PET suspicious for disease.

Note: This is the NCCN Guidelines: Poland Edition. For definitions, see page DEF-1.

Note: All recommendations are category 2A unless otherwise indicated.

Clinical Trials: NCCN believes that the best management of any patient with cancer is in a clinical trial. Participation in clinical trials is especially encouraged.





PRINCIPLES OF IMAGING

- Imaging plays an essential role in the clinical management of head and neck cancer patients. The proper selection and utilization of imaging studies is critical in managing head and neck cancer patients.
- Imaging is done with contrast, unless contraindicated.

Initial Workup

• Primary Site:

- ▶ Imaging assessment of primary site can be performed with CT of the soft tissues of the neck or MRI of the neck.
- ▶ MRI is preferred over CT for the following conditions:
 - ◊ Oral cavity cancer, if there is a need to evaluate the extent of bone marrow invasion or in patients with extensive dental amalgam that may obscure the anatomy on CT
 - ◊ Nasopharyngeal cancer, to assess skull base invasion and cranial nerve involvement
 - ◊ Sinonasal cancer, to evaluate skull base or intracranial or orbital invasion, and to differentiate tumor from obstructed sinuses
 - ◊ Any head and neck cancer with cranial nerve symptoms or if radiographic perineural tumor spread is a possibility
- ▶ CT is complementary to MRI for the following conditions:
 - ◊ Oral cavity cancer, to evaluate cortical bone erosion or periosteal invasion
 - ◊ Laryngeal cancer, to evaluate cartilage invasion
 - ◊ Sinonasal and skull base lesions, to evaluate bony erosion/destruction
- ▶ To achieve complete evaluation of the primary and any nodal disease, CT or MRI of the neck should image the anatomy from the skull base to the thoracic inlet. For certain conditions, such as involved lymph nodes in the low neck or cancers that frequently involve the upper mediastinum (such as thyroid cancer), the imaging should extend to the carina.
- ▶ If imaging fails to reveal an obvious primary, PET/CT should be ordered before EUA, biopsies, and tonsillectomy, to help identify potential primary sites before any intervention occurs. In addition, FNA biopsy of metastatic nodes may be pathologically informative. Image-guided (US or CT) needle biopsy of cystic neck nodes may offer better diagnostic yield than FNA by palpation alone for initial diagnosis in this setting.
- ▶ Panoramic dental x-ray is recommended for oral cavity cancers requiring mandibulotomy and/or mandibulectomy. When postoperative RT is anticipated (including such sites as the lip, other oral cavity subsites, or the oropharynx), panoramic x-ray is part of a comprehensive pre-radiation dental evaluation to assess the health of the affected dentition and determine if pre-radiation dental procedures or extractions are needed.

[Continued](#)

Note: This is the NCCN Guidelines: Poland Edition. For definitions, see page DEF-1.

Note: All recommendations are category 2A unless otherwise indicated.

Clinical Trials: NCCN believes that the best management of any patient with cancer is in a clinical trial. Participation in clinical trials is especially encouraged.

**PRINCIPLES OF IMAGING****Initial Workup (continued)****• Nodal Metastases**

- ▶ Evaluation of lymph node metastases should be conducted with CT or MRI of the neck, using whichever imaging study is suitable for primary site evaluation ([see IMG-A, 1 of 4](#)).
- ▶ For patients with multistation or lower neck nodal involvement or high-grade tumor histology, consider CT of the chest to assess for mediastinal lymph node metastases or FDG PET/CT, which is associated with higher sensitivity for both nodal and distant metastases.
- ▶ For patients who are under consideration for a surgical primary approach, the higher sensitivity of FDG PET/CT is warranted for tumors approaching the midline, to determine the surgical approach to the contralateral neck. Similarly, patients who are scheduled for a definitive RT approach may benefit from the higher sensitivity of FDG PET/CT for identifying involved lymph nodes.

• Distant Metastases

- ▶ For patients with locoregionally advanced cancer (eg, T3–T4 primary or \geq N1 nodal staging), FDG PET/CT¹ is preferred to evaluate for distant disease and thoracic metastases. However, FDG PET/CT cannot rule out brain metastasis, and for cancers where this is a concern, such as mucosal melanoma or high-grade neuroendocrine carcinomas or adenocarcinomas, contrast-enhanced brain MRI should be additionally obtained.
- ▶ If FDG PET/CT is not performed, CT of the chest should be performed to assess for presence of pulmonary metastases as well as mediastinal lymph node involvement.
- ▶ Non-contrast CT of the chest can be sufficient to screen for lung parenchymal metastases but is not adequate for assessment of mediastinal adenopathy. This is an appropriate lung cancer screening intervention for patients with a history of smoking. [See NCCN Guidelines for Lung Cancer Screening](#).
- ▶ Following primary definitive treatment (surgery, RT, or systemic therapy/RT) the role of annual CT screening for lung metastasis is controversial. While this approach does detect early metastasis, further study is needed to determine the extent of the positive effect and/or cost-effectiveness of this approach in specific subpopulations and timepoints post-treatment. For patients with a substantial smoking history or who are at high risk for lung metastases, annual chest CT can be considered. Historically, annual chest x-ray has been obtained but this is a much less sensitive test than CT.
- ▶ If clinical concern for metastatic disease is confined to a specific anatomical area, the assessment of distant disease can be performed with directed CT or MRI examination. For example, pulmonary metastasis can be followed and assessed by non-contrast chest CT, or spinal metastasis can be followed and assessed by contrast-enhanced spine MRI. The frequency of such imaging tests depends on the planned treatment regimen and type of cancer.
- ▶ FDG PET/CT may complement or replace other imaging modalities when staging recurrent disease before any therapy for relapsed/refractory disease in order to explore distant disease or second primaries that may significantly impact choice of therapy.²

¹ PET/CT is preferred over PET scan alone (ie, without superimposed CT scan). PET/CT provides more accurate anatomical localization of abnormalities.

² Pantvaidya GH, Agarwal JP, Deshpande MS, et al. PET-CT in recurrent head neck cancers: a study to evaluate impact on patient management. J Surg Oncol 2009;100:401-403.

Note: This is the NCCN Guidelines: Poland Edition. For definitions, see page DEF-1.

Note: All recommendations are category 2A unless otherwise indicated.

Clinical Trials: NCCN believes that the best management of any patient with cancer is in a clinical trial. Participation in clinical trials is especially encouraged.

[Continued](#)**IMG-A**
2 OF 4



**PRINCIPLES OF IMAGING****Locoregionally Advanced Disease: <6 Months Post-Treatment (Short-Term)**

- Following surgery in patients with locoregionally advanced cancer, short-term post-treatment imaging is recommended for those who show signs of early recurrence or who are at high risk of early recurrence prior to starting adjuvant postoperative therapy.
- Obtain CT and/or MRI within 3–4 months after surgical treatment for patients with locoregionally advanced disease or with altered anatomy causing challenging physical exam assessment, in order to establish a new baseline for future comparisons.
- In cases of concern for incomplete response, a CT or MRI scan may be obtained much earlier, such as 4–8 weeks post-treatment or even immediately based on the specific clinical situation. US of the neck for targeted sampling of any suspicious tissues may also be helpful, but results can be variably interpreted depending on the specific clinical situation.
- FDG PET/CT should be performed within 3–6 months of definitive radiation or systemic therapy/RT for assessment of treatment response and to identify any residual tumor.³⁻⁶
 - ▶ Early FDG PET/CT scans before 12 weeks are associated with significant false-positive rates and should be avoided in the absence of signs of recurrence or progression.
 - ▶ The optimal timing of PET scans after radiation treatment appears to be at the 3- to 6-month window.^{3,4} A negative PET at this time point predicts improved overall survival at 2 years.
 - ▶ In patients receiving definitive RT-based treatment of mucosal squamous cell carcinoma with AJCC 7th edition N2–N3 nodal disease, FDG PET/CT surveillance approach led to fewer neck dissections and considerable cost savings compared to a routine approach of planned post-treatment neck dissection. The majority of cases studied were p16-positive oropharyngeal cancers.⁵
- In the special case of patients who are treated initially with induction chemotherapy prior to the initiation of definitive therapy, either CT or MRI has typically been obtained after 2–3 cycles of induction. Chest CT and/or FDG PET/CT (with diagnostic-quality imaging of the regions of the body at risk) may be obtained if there is concern for locoregional or distant metastatic progression.

[Continued](#)

³ Cheung PK, Chin RY, Eslick GD. Detecting residual/recurrent head neck squamous cell carcinomas using PET or PET/CT: Systematic review and meta-analysis. *Otolaryngol Head Neck Surg* 2016;154:421-432.

⁴ Heineman TE, Kuan EC, St John MA. When should surveillance imaging be performed after treatment for head and neck cancer? *Laryngoscope* 2017;127:533-534.

⁵ Mehanna H, Wong WL, McConkey CC, et al. PET-CT surveillance versus neck dissection in advanced head and neck cancer. *N Engl J Med* 2016;374:1444-1454.

⁶ Ng SP, Pollard C, 3rd, Berends J, et al. Usefulness of surveillance imaging in patients with head and neck cancer who are treated with definitive radiotherapy. *Cancer* 2019;125:1823-1829.

Note: This is the NCCN Guidelines: Poland Edition. For definitions, see page DEF-1.

Note: All recommendations are category 2A unless otherwise indicated.

Clinical Trials: NCCN believes that the best management of any patient with cancer is in a clinical trial. Participation in clinical trials is especially encouraged.



**PRINCIPLES OF IMAGING****Locoregionally Advanced Disease: ≥6 Months to 5 Years Post-Treatment (Long-Term)**

- The majority of recurrences after treatment of head and neck cancer occur in the first two years. Surveillance can be challenging because of altered anatomy and/or fibrosis from surgery, radiation, and/or chemotherapy. There are no consensus guidelines on the frequency and modality of routine post-treatment imaging in the asymptomatic patient. Practice varies widely across institutions.
- US, CT, MRI, and PET/CT all have unique advantages and disadvantages when used as surveillance imaging. There is evidence that FDG PET/CT may be the most sensitive of these modalities. A 12-month PET has been shown to reveal recurrent or second primary cancers in approximately 10% of treated patients; a 24-month FDG PET/CT imaging revealed these findings in approximately 5% of treated cases.⁴ Most cases of asymptomatic FDG PET/CT lesion localization occur at distant sites.⁷ Whether earlier detection leads to improved disease-specific survival is not established.
- Standardized multi-institutional imaging-based trials are needed to clearly elucidate the value of routine imaging in the clinically asymptomatic patient. There may be little proven benefit in further imaging if the initial 3-month FDG PET/CT scan was negative. Ho et al. reported no significant difference in 3-year disease-free survival in patients undergoing imaging surveillance versus those only receiving clinical surveillance (41% vs. 46%, $P = .91$) in this setting.⁸
- If an FDG PET/CT at 3 months post-treatment is negative, there are no data to support substantial benefit for further routine imaging in an asymptomatic patient with negative exam. In the absence of multi-institutional prospective data, a tailored approach to surveillance with attention to tumor type, stage, prognostic factors, symptomatology, and physical exam changes or restrictions is appropriate.
- US of the neck is useful for nodal surveillance. US is generally widely available, safe, fast, inexpensive, and an accurate modality for examination of the neck for any suspicious nodal disease.⁹
- Additional post-treatment imaging is indicated for worrisome or equivocal signs/symptoms.
- Routine annual imaging (repeat use of pretreatment imaging modality) may be indicated to visualize areas inaccessible to routine clinical examination (deep-seated anatomic locations or areas obscured by extensive treatment change).

⁴ Heineman TE, Kuan EC, St John MA. When should surveillance imaging be performed after treatment for head and neck cancer? *Laryngoscope* 2017;127:533-534.

⁷ Dunsky KA, Wehrmann DJ, Osman MM, et al. PET-CT and the detection of the asymptomatic recurrence or second primary lesions in the treated head and neck cancer patient. *Laryngoscope* 2013;123:2161-2164.

⁸ Ho AS, Tsao GJ, Chen FW, et al. Impact of positron emission tomography/computed tomography surveillance at 12 and 24 months for detecting head and neck cancer recurrence. *Cancer* 2013;19:1349-1356.

⁹ Paleri V, Urbano TG, Mehanna H, et al. Management of neck metastases in head and neck cancer: United Kingdom National Multidisciplinary Guidelines. *J Laryngol Otol* 2016;130:S161-S169.

Note: This is the NCCN Guidelines: Poland Edition. For definitions, see page DEF-1.

Note: All recommendations are category 2A unless otherwise indicated.

Clinical Trials: NCCN believes that the best management of any patient with cancer is in a clinical trial. Participation in clinical trials is especially encouraged.

PRINCIPLES OF SURGERY

Evaluation

All patients should be evaluated by a head and neck surgical oncologist prior to treatment to ensure the following:

- Review the adequacy of biopsy material, review staging and imaging to determine the extent of disease, exclude the presence of a synchronous primary tumor, assess current functional status, and evaluate for potential surgical options, including those applicable if initial non-surgical treatment is unsuccessful.
- Pre-treatment evaluation should include consultations with a medical oncologist, radiation oncologist, dentist or oral maxillofacial surgeon, speech-language pathologist, dietitian, and reconstructive surgeon as appropriate.
- Tumor staging for untreated patients is essential based on review of the head and neck diagnostic imaging studies and chest imaging as appropriate.
- In addition to the office-based head and neck examination to include fiberoptic nasopharyngolaryngoscopy, examination under anesthesia to assess the tumor extent and to obtain a biopsy is indicated. In the setting of metastatic carcinoma to the neck an examination under anesthesia to search for the putative primary site is important for diagnosis and treatment planning.
- Participate in the multidisciplinary team discussions regarding patient treatment options with the goal of maximizing survival with preservation of form and function.
- Develop a prospective surveillance plan that includes adequate dental, nutritional, and health behavioral evaluation and intervention and any other ancillary evaluations that would provide for comprehensive rehabilitation.

Integration of Therapy

- It is critical that multidisciplinary evaluation and treatment be coordinated and integrated prospectively by all disciplines involved in patient care before the initiation of any treatment.
- For patients undergoing an operation, the surgical procedure, margins, and reconstructive plan should be developed and designed to resect all gross tumors with adequate tumor-free surgical margins. The surgical procedure should rarely be modified based on any response observed as a result of prior therapy except in instances of tumor progression that mandate a more extensive procedure in order to encompass the tumor at the time of definitive resection.
- Once the multidisciplinary team has established a proposed treatment regimen, the responsible physician and a member of the team should discuss the recommendations in detail with the patient to include the risks, benefits, and potential outcomes. The patient should be offered the opportunity to participate in the final decision (shared decision-making).

Note: This is the NCCN Guidelines: Poland Edition. For definitions, see page DEF-1.

Note: All recommendations are category 2A unless otherwise indicated.

Clinical Trials: NCCN believes that the best management of any patient with cancer is in a clinical trial. Participation in clinical trials is especially encouraged.

[Continued](#)

SURG-A
1 OF 8





PRINCIPLES OF SURGERY

Special Considerations: Suspected HPV-Associated Metastatic Squamous Cell Carcinoma to the Neck

- Often, the patient's first presenting sign of oropharyngeal squamous cell carcinoma (OPSCC) is a neck mass. Commonly, the primary is small and asymptomatic and may not be detectable on inspection, palpation, fiberoptic examination, or imaging of the oropharynx. It is incumbent upon the treating physician or surgeon to diligently search for and pathologically confirm the primary site, which is usually located in the base of tongue or tonsil.
- Information obtained from a thorough workup evaluation is vital to enable the multidisciplinary team to develop a comprehensive and focused treatment plan individualized to the patient. Identification of the primary site will either permit definitive transoral surgery to remove the primary disease or permit focused radiation, thus sparing adjacent sites in the oropharynx. As therapy becomes more personalized, biomarker assessment of the primary tumor may be instrumental in determining a patient's eligibility for a clinical trial or adjuvant therapy.
- Cross-sectional imaging should be performed to facilitate identification of the primary site, followed by direct examination and confirmatory biopsies.
- EUA and confirmatory biopsies for patients with suspected OPSCC should be performed before beginning therapy. EUA may entail unilateral or bilateral palatine tonsillectomy, biopsies or excision of the lingual tonsil(s), or biopsies of any suspicious areas in the base of tongue or glossopharyngeal sulcus as indicated. Lingual tonsillectomy may be considered if the palatine tonsils are negative for tumor and other biopsies are negative.
- FNA biopsy of the neck mass, often performed under US guidance, will usually establish the diagnosis of metastatic carcinoma. A definitive cytologic diagnosis of squamous cell carcinoma is highly accurate, and further assessment of immunostaining for p16 can support the diagnosis of HPV-associated OPSCC in the presence of an oropharyngeal primary tumor. [See Principles of p16 Testing for HPV-Mediated Oropharyngeal Cancer \(ORPH-B\)](#). If there is any uncertainty, a core biopsy under image guidance can be performed. Rarely is an open excisional biopsy of the suspected metastatic node necessary for definitive diagnosis. The surgeon should be prepared to perform a neck dissection at the time of open biopsy if frozen section confirms squamous cell carcinoma.

Assessment of Resectability

Tumor involvement of the following sites is associated with poor prognosis or function^a or with T4b cancer (ie, unresectable based on technical ability to obtain clear margins). None of these sites of involvement is an absolute contraindication to resection in selected patients in whom total cancer removal is possible:

- Involvement of the pterygoid muscles, particularly when associated with severe trismus or pterygopalatine fossa involvement with cranial neuropathy;^a
- Gross extension of the tumor to the skull base (eg, erosion of the pterygoid plates or sphenoid bone, widening of the foramen ovale);
- Direct extension to the superior nasopharynx or deep extension into the Eustachian tube and lateral nasopharyngeal walls;
- Invasion (encasement) of the common or internal carotid artery;
- Direct extension of neck disease to involve the external skin;^a
- Direct extension to mediastinal structures, prevertebral fascia, or cervical vertebrae; and^a
- Presence of subdermal metastases.

^a In selected cases, surgery might still be considered.

Note: This is the NCCN Guidelines: Poland Edition. For definitions, see page DEF-1.

Note: All recommendations are category 2A unless otherwise indicated.

Clinical Trials: NCCN believes that the best management of any patient with cancer is in a clinical trial. Participation in clinical trials is especially encouraged.

[Continued](#)

SURG-A
2 OF 8





PRINCIPLES OF SURGERY

Primary Tumor Resection

The resection of advanced tumors of the oral cavity, oropharynx, hypopharynx, larynx, or paranasal sinus will vary in extent depending on the structures involved. The primary tumor should be considered surgically curable by appropriate resection using accepted criteria for adequate excision, depending on the region involved.

- En bloc resection of the primary tumor should be attempted whenever feasible.
- In-contiguity neck dissection is necessary when there is direct extension of the primary tumor into the neck.
- Resection should be planned based on the extent of the primary tumor as ascertained by clinical examination and careful interpretation of appropriate radiographic images.
- For oral cavity cancers, as depth of invasion increases, the risk of regional metastases and the need for adjuvant elective neck dissection also increases.
- Perineural invasion should be suspected when tumors are adjacent to motor or sensory nerves. The goal is total cancer resection. When gross invasion is present and the nerve can be resected without significant morbidity, the nerve should be dissected both proximally and distally and should be resected to obtain clearance of disease ([See Surgical Management of Cranial Nerves on SURG-A, 5 of 8](#)). Frozen section determination of the proximal and distal nerve margins may prove helpful to facilitate tumor clearance.
- Partial or segmental resection of the mandible may be necessary to adequately encompass the cancer with adequate tumor-free margins. Adequate resection may require partial, horizontal, or sagittal resection of the mandible for tumors involving or adherent to mandibular periosteum. Segmental or marginal resection should be considered in tumors that grossly involve mandibular periosteum (as determined by tumor fixation to the mandible) or show evidence of direct tumor involvement of the bone at the time of operation or through preoperative imaging (CT or MRI). A Panorex may be useful for assessing mandibular height when a marginal or coronal mandibulectomy is a consideration. In the edentulous patient due to mandibular atrophy that occurs over time, a partial mandibulectomy may not be possible. The extent of mandibular resection will depend on the degree of involvement accessed clinically and in the operating room.
- Medullary space invasion is an indication for segmental resection. Frozen section examination of available marrow may be considered to guide resection.
- For tumors of the larynx, the decision to perform either total laryngectomy or conservation laryngeal surgery (eg, transoral resection, hemilaryngectomy, supracricoid partial laryngectomy, supraglottic laryngectomy) will be decided by the surgeon and the patient but should adhere to the principles of complete tumor extirpation with curative intent and function preservation. Partial laryngeal surgery should be avoided if adjuvant RT is likely following surgery.
- Transoral robotic surgery (TORS) or laser-assisted resections of primary cancers of the larynx and pharynx are increasingly used approaches for cancer resection in selected patients with accessible tumors. Oncologic principles are similar to open procedures. Successful application of these techniques requires specialized skills and experience. Postoperative hemorrhage can be a major and rarely life-threatening complication. It is incumbent upon the TORS surgeon to use appropriate surgical strategies to diminish the risk of postoperative hemorrhage.

Note: This is the NCCN Guidelines: Poland Edition. For definitions, see page DEF-1.

Note: All recommendations are category 2A unless otherwise indicated.

Clinical Trials: NCCN believes that the best management of any patient with cancer is in a clinical trial. Participation in clinical trials is especially encouraged.

[Continued](#)

SURG-A
3 OF 8



**PRINCIPLES OF SURGERY****Margins**

An overarching goal of oncologic surgery is complete tumor resection with histologic verification of tumor-free margins. Margin assessment may be done in real time by frozen section or by assessment of formalin-fixed tissues. Tumor-free margins are an essential surgical strategy for diminishing the risk for local tumor recurrence. Conversely, positive margins increase the risk for local relapse and are an indication for postoperative adjuvant therapy. Clinical pathologic studies have demonstrated the significance of close or positive margins and their relationship with local tumor recurrence.¹ When there is an initial cut-through with an invasive tumor at the surgical margin, obtaining additional adjacent margins from the patient may also be associated with a higher risk for local relapse and should be described in the operative report. Obtaining additional margins from the patient is subject to ambiguity regarding whether the tissue taken from the surgical bed corresponds to the actual site of margin positivity.² If positive surgical margins are reported, re-resection and/or adjuvant therapy should be considered in selected patients.

Frozen section margin assessment is always at the discretion of the surgeon and should be considered when it will facilitate complete tumor removal. The achievement of adequate wide margins may require resection of an adjacent structure in the oral cavity or laryngopharynx such as the base of the tongue and/or anterior tongue, mandible, larynx, or portions of the cervical esophagus.

- Adequate resection is defined as clear resection margins with at least enough clearance from the gross tumor to obtain clear frozen section and permanent margins (often 1.0–1.5 cm of visible and palpable normal mucosa). However, for glottic cancers, a 1- to 2-mm margin is considered adequate. In general, frozen section examination of the margins will usually be undertaken intraoperatively, and, importantly, when a line of resection has uncertain clearance because of indistinct tumor margins, or there is suspected residual disease (ie, soft tissue, cartilage, carotid artery, mucosal irregularity). In transoral endoscopic and robotic approaches for oropharynx cancers, margins of 1.5–2.0 mm may be acceptable, but the data are based on retrospective studies and caution is indicated.³ Such margins would be considered “close” and are inadequate for certain sites such as oral tongue.

- The details of resection margins should be included in the operative dictation. The margins may be assessed on the resected specimen or alternatively from the surgical bed with proper orientation. Adequacy of the margins may vary by site. For a glottic cancer 1- to 2-mm margins are sufficient but inadequate for an invasive carcinoma of the oral tongue.
- A clear margin is defined as the distance from the invasive tumor front that is 5 mm or more from the resected margin.
- A close margin is defined as the distance from the invasive tumor front to the resected margin that is less than 2–5 mm, depending on the anatomic site involved.
- A positive margin is defined as carcinoma in situ or as invasive carcinoma at the margin of resection. If carcinoma in situ is present and if additional margins can be obtained that is the favored approach. Carcinoma in situ should not be considered an indication for concurrent postoperative systemic therapy/RT.
- The primary tumor should be marked in a fashion adequate for orientation by the surgical pathologist. The primary tumor should be assessed histologically for depth of invasion and for distance from the invasive portion of the tumor to the margin of resection, including the peripheral and deep margins. The pathology report should be template-driven and describe how the margins were assessed. The report should provide information regarding the primary specimen to include the distance from the invasive portion of the tumor to the peripheral and deep margin. If the surgeon obtains additional margins from the patient, the new margins should refer back to the geometric orientation of the resected tumor specimen with a statement by the pathologist that this is the final margin of resection and its histologic status.
- The neck dissection should be oriented or sectioned in order to identify levels of lymph nodes encompassed in the dissection.
- Reconstruction of surgical defects should be performed using conventional techniques at the discretion of the surgeon. Primary closure is recommended when appropriate but should not be pursued at the expense of obtaining wide, tumor-free margins. Reconstructive closure with local/regional flaps, free-tissue transfer, or split-thickness skin or other grafts with or without mandibular reconstruction is performed at the discretion of the surgeon. To improve efficiency and address both oncologic and reconstructive goals, a two-team approach is advisable.

Note: This is the NCCN Guidelines: Poland Edition. For definitions, see page DEF-1.

Note: All recommendations are category 2A unless otherwise indicated.

Clinical Trials: NCCN believes that the best management of any patient with cancer is in a clinical trial. Participation in clinical trials is especially encouraged.

Continued**SURG-A**
4 OF 8





PRINCIPLES OF SURGERY

Surgical Management of Cranial Nerves VII, X (including the recurrent laryngeal nerve), XI, and XII

Operative management of the facial nerve and other major cranial nerves during primary or regional node resection is influenced by the preoperative clinical function of the nerve.

- When the nerve is functioning, thorough efforts should be made to preserve the structure and function of the nerve (main trunk and/or branches)—even if otherwise adequate tumor margins are not achieved—recognizing that the surgeon should leave no gross residual disease.
- Adjuvant postoperative radiation or systemic therapy/RT is generally prescribed when a microscopic residual or gross residual tumor is suspected.
- Direct nerve invasion by a tumor and/or preoperative paralysis of the nerve may warrant segmental resection (and sometimes nerve grafting) at the discretion of the surgeon if tumor-free margins are ensured throughout the remainder of the procedure.

Note: This is the NCCN Guidelines: Poland Edition. For definitions, see page DEF-1.

Note: All recommendations are category 2A unless otherwise indicated.

Clinical Trials: NCCN believes that the best management of any patient with cancer is in a clinical trial. Participation in clinical trials is especially encouraged.



**PRINCIPLES OF SURGERY****Neck Management**

The surgical management of regional lymphatics is dictated by the extent of the tumor at initial tumor staging. These guidelines apply to the performance of neck dissections as part of treatment of the primary tumor. In general, patients undergoing surgery for resection of the primary tumor will undergo dissection of the ipsilateral side of the neck that is at greatest risk for metastases.

- Tumor sites that frequently have bilateral lymphatic drainage (eg, base of tongue, palate, supraglottic larynx, hypopharynx, nasopharynx, deep pre-epiglottic space involvement) often should have both sides of the neck dissected with the extent of dissection determined as suggested below. For those patients with tumors at or approaching the midline, both sides of the neck are at risk for metastases, and bilateral neck dissections should be performed.

Patients with advanced lesions involving the anterior tongue, floor of the mouth, or alveolus that approximate or cross the midline should undergo contralateral selective/modified neck dissection as necessary to achieve adequate tumor resection.

- Elective neck dissection should be based on risk of occult metastasis in the appropriate nodal basin. For oral cavity squamous cell carcinoma, SLN biopsy or the primary tumor depth of invasion is currently the best predictor of occult metastatic disease and should be used to guide decision-making. For tumors with a depth greater than 3 mm, elective dissection should be strongly considered if RT is not already planned. Recent randomized trial evidence supports the effectiveness of elective neck dissection in patients with oral cavity cancers greater than 3 mm in depth of invasion.⁴ For a depth less than 2 mm, elective dissection is only indicated in highly selective situations. For a depth of 2–4 mm, clinical judgment (as to reliability of follow-up, clinical suspicion, and other factors) must be utilized to determine appropriateness of elective dissection. Elective dissections are generally selective, preserving all major structures, unless operative findings dictate otherwise.

- The type of neck dissection (comprehensive or selective) is defined according to preoperative clinical staging, is determined at the discretion of the surgeon, and is based on the initial preoperative staging as follows:

- N0** **Selective neck dissection**
- Oral cavity at least levels I–III
 - Oropharynx at least levels II–IV
 - Hypopharynx at least levels II–IV and level VI when appropriate
 - Larynx at least levels II–IV and level VI when appropriate

- N1–N2a–c** **Selective or comprehensive neck dissection**
(See Discussion)

- N3** **Comprehensive neck dissection**

- Level VI neck dissections are performed for certain primary sites (such as the larynx and hypopharynx) as required to resect the primary tumor and any clinically evident neck nodes. Elective dissection depends on primary tumor extent and site. For advanced glottic and hypopharyngeal cancers treated with primary surgery, a level VI dissection (including pretracheal lymph nodes, the Delphian lymph node, and unilateral or bilateral paratracheal lymph nodes) and hemithyroidectomy to total thyroidectomy is appropriate. For primary subglottic tumors or glottic cancers with significant subglottic extension, a level VI dissection with unilateral or total thyroidectomy is considered appropriate based on the extent of the primary tumor. For example, a T4a glottic tumor with extension through the cricothyroid membrane and subglottic extension should include thyroidectomy and pretracheal and bilateral paratracheal lymph node dissection. Parathyroid glands should be preserved in situ or auto transplanted as indicated.

Note: This is the NCCN Guidelines: Poland Edition. For definitions, see page DEF-1.

Note: All recommendations are category 2A unless otherwise indicated.

Clinical Trials: NCCN believes that the best management of any patient with cancer is in a clinical trial. Participation in clinical trials is especially encouraged.

[Continued](#)**SURG-A**
6 OF 8





PRINCIPLES OF SURGERY

Sentinel Lymph Node Biopsy

- SLN biopsy is an alternative to elective neck dissection for identifying occult cervical metastasis in patients with early (T1 or T2) oral cavity carcinoma in centers where expertise for this procedure is available. Technical expertise and judgment are required for successful execution of lymphatic mapping and SLN. Its advantages include reduced morbidity and an improved cosmetic outcome. Rates of detection of sentinel nodes in excess of 95% have been widely reported.⁵⁻⁷ Patients with metastatic disease in their sentinel nodes must undergo a completion neck dissection while those without may be observed. Accuracy of sentinel node biopsy for nodal staging of early oral carcinoma has been tested extensively in multiple single-center studies and two multi-institutional trials against the reference standard of immediately performed neck dissection or subsequent extended follow-up with a pooled estimate of sensitivity of 0.93 and negative predictive values ranging from 0.88 to 1.^{4,6-10} While direct comparisons with the policy of elective neck dissection are lacking, available evidence points towards comparable survival outcomes.⁴
- Sentinel node biopsy is a technically demanding procedure. Procedural success rates for sentinel node identification as well as accuracy of detecting occult lymphatic metastasis depend on technical expertise and experience. Hence, sufficient caution must be exercised when offering it as an alternative to elective neck dissection. This is particularly true in cases of floor-of-mouth cancer where accuracy of sentinel node biopsy has been found to be lower than for other locations such as the tongue.^{4,5} Also, cancers of certain locations such as upper gingiva and hard palate may not lend themselves well technically to this procedure. Likewise, occult cervical metastases are uncommon in early lip cancer, but SLN biopsy has been shown to be feasible and effective in patients with lip cancers deemed to be at high risk of metastases generally based on tumor size or depth.¹¹

Management of Recurrences

Resectable primary cancers should be re-resected with curative intent if feasible, and recurrences in a previously treated neck should undergo surgery as well. Neck disease in an untreated neck should be addressed by formal neck dissection or modification depending on the clinical situation. Non-surgical therapy may also be utilized as clinically appropriate.

Surveillance

All patients should have regular follow-up visits to assess for symptoms and possible tumor recurrence, health behaviors, nutrition, dental health, and speech and swallowing function.

- Tumor evaluations must be performed by specialists skilled in head and neck clinical examination.
- The frequency of evaluation is summarized elsewhere in the NCCN Guidelines for Head and Neck Cancers.
 - ▶ [See Follow-up Recommendations \(FOLL-A 1 of 2\)](#)
 - ▶ [See Principles of Imaging \(IMG-A\)](#)
- For post systemic therapy/RT or RT neck evaluations, see [Follow-up Recommendations: Post Systemic Therapy/RT or RT Neck Evaluation \(FOLL-A 2 of 2\)](#).

Note: This is the NCCN Guidelines: Poland Edition. For definitions, see page DEF-1.

Note: All recommendations are category 2A unless otherwise indicated.

Clinical Trials: NCCN believes that the best management of any patient with cancer is in a clinical trial. Participation in clinical trials is especially encouraged.

[Continued](#)

SURG-A
7 OF 8





PRINCIPLES OF SURGERY REFERENCES

- ¹ Looser KG, Shah JP, Strong EW. The significance of “positive” margins in surgically resected epidermoid carcinomas. *Head Neck Surg* 1978;1:107-111.
- ² Scholl P, Byers RM, Batsakis JG, et al. Microscopic cut-through of cancer in the surgical treatment of squamous carcinoma of the tongue. Prognostic and therapeutic implications. *Am J Surg* 1986;152:354-360.
- ³ Haughey BH, Sinha P. Prognostic factors and survival unique to surgically treated p16+ oropharyngeal cancer. *Laryngoscope* 2012;122 Suppl 2:S13-S33.
- ⁴ D’Cruz AK, Vaish R, Kapre N, et al; Head and Neck Disease Management Group. Elective versus therapeutic neck dissection in node-negative oral cancer. *N Engl J Med* 2015;373:521-529.
- ⁵ Civantos FJ, Zitsch RP, Schuller DE et al. Sentinel lymph node biopsy accurately stages the regional lymph nodes for T1-T2 oral squamous cell carcinomas: results of a prospective multi-institutional trial. *J Clin Oncol* 2010;28:1395-400.
- ⁶ Alkureishi LW, Ross GL, Shoab T et al. Sentinel node biopsy in head and neck squamous cell cancer: 5-year follow-up of a European multicenter trial. *Ann Surg Oncol* 2010;17:2459-2464.
- ⁷ Govers TM, Hannink G, Merx MA, Takes RP, Rovers MM. Sentinel node biopsy for squamous cell carcinoma of the oral cavity and oropharynx: a diagnostic meta-analysis. *Oral Oncol* 2013;49:726-732.
- ⁸ Pezier T, Nixon IJ, Gurney B et al. Sentinel lymph node biopsy for T1/T2 oral cavity squamous cell carcinoma—a prospective case series. *Ann Surg Oncol* 2012;19:3528-3533.
- ⁹ Broglie MA, Haerle SK, Huber GF, Haile SR, Stoeckli SJ. Occult metastases detected by sentinel node biopsy in patients with early oral and oropharyngeal squamous cell carcinomas: impact on survival. *Head Neck* 2013;35:660-666.
- ¹⁰ Samant S. Sentinel node biopsy as an alternative to elective neck dissection for staging of early oral carcinoma. *Head Neck* 2013 Jun 1 Epub ahead of print.
- ¹¹ Sollamo EM, Ilmonen SK, Virolainen MS, Suominen SH. Sentinel lymph node biopsy in cN0 squamous cell carcinoma of the lip: A retrospective study. *Head Neck* 2016;38 Suppl 1:E1375-E1380.

Note: This is the NCCN Guidelines: Poland Edition. For definitions, see page DEF-1.

Note: All recommendations are category 2A unless otherwise indicated.

Clinical Trials: NCCN believes that the best management of any patient with cancer is in a clinical trial. Participation in clinical trials is especially encouraged.



**PRINCIPLES OF RADIATION TECHNIQUES¹⁻⁸****Assessment of Radiotherapy**

- All patients should be evaluated by a radiation oncologist prior to treatment to ensure the following:
 - ▶ Review staging and imaging to determine the extent of disease, exclude the presence of a synchronous primary tumor, assess functional status, and evaluate for potential RT options.
 - ▶ Participate in the multidisciplinary team discussions regarding patient treatment options with the goal of maximizing survival with preservation of form and function.
 - ▶ Develop a prospective surveillance plan that includes adequate dental, swallowing, nutritional, and health behavior evaluation and intervention and any other ancillary evaluations that would provide for comprehensive rehabilitation.

General Principles

- Target delineation and optimal dose distribution require experience in head and neck imaging and a thorough understanding of patterns of disease spread. Standards for target definition, dose specification, fractionation (with and without concurrent chemotherapy), and normal tissue constraints are still evolving. Published contouring guidelines referenced are in patients who have not been operated upon.^{9,10}
 - ▶ IMRT or other conformal techniques (3D-CRT, helical tomotherapy, volumetric modulated arc therapy [VMAT], and proton beam therapy [PBT]) may be used as appropriate depending on the stage, tumor location, physician training/experience, and available physics support.^a
 - ▶ Close interplay exists between radiation technology, techniques, fractionation, cumulative radiation dose, surgery, and chemotherapy options resulting in a large number of combinations that may impact toxicity or tumor control.
 - ▶ FDG PET/CT or MRI with contrast can be used for fusion in treatment planning.
- Advanced RT technologies such as IMRT, tomotherapy, VMAT, image-guided RT (IGRT), and PBT may offer clinically relevant advantages in specific instances to spare important organs at risk (OARs), such as the brain, brain stem, cochlea, semicircular canals, optic chiasm and cranial nerves, retina, lacrimal glands, cornea, spinal cord, brachial plexus, mucosa, salivary glands, bone (skull base and mandible), pharyngeal constrictors, larynx, and esophagus, and decrease the risk for late, normal tissue damage while still achieving the primary goal of local tumor control.
 - ▶ The demonstration of clinically significant dose-sparing of these OARs reflects best clinical practice.
- Since the advantages of these techniques include tightly conformal doses and steep gradients next to normal tissues, target definition and delineation and treatment delivery verification require careful monitoring to avoid the risk of tumor geographic miss and subsequent decrease in local tumor control.
 - ▶ Initial diagnostic imaging with contrast-enhanced CT, MRI, FDG PET/CT, and other imaging modalities facilitate target definition.
- Image guidance is required to provide assurance of accurate daily delivery. Anatomical changes including rapidly shrinking tumors, changes in air cavities, or significant weight loss may necessitate repeat diagnostic imaging and replanning (adaptive treatment).
- Randomized studies to test these concepts are unlikely to be done since the above specific clinical scenarios represent complex combinations of multiple variables. In light of that, the modalities and techniques that are found best to reduce the doses to the clinically relevant OARs without compromising target coverage should be considered.

^a For additional resources regarding the technical details of radiation, see the American College of Radiology Guidelines: <http://www.acr.org/Quality-Safety/Standards-Guidelines/Practice-Guidelines-by-Modality/Radiation-Oncology>.

Note: This is the NCCN Guidelines: Poland Edition. For definitions, see page DEF-1.

Note: All recommendations are category 2A unless otherwise indicated.

Clinical Trials: NCCN believes that the best management of any patient with cancer is in a clinical trial. Participation in clinical trials is especially encouraged.

Continued**RAD-A**
1 OF 6



**PRINCIPLES OF RADIATION TECHNIQUES^a****Techniques/Dosing****• IMRT**

- ▶ IMRT has been shown to be useful in reducing long-term toxicity in oropharyngeal, nasal cavity, paranasal sinus, salivary gland, and nasopharyngeal cancers by reducing the dose to salivary glands, temporal lobes, auditory structures (including cochlea), and optic structures. IMRT is useful for thyroid cancers because of its ability to spare the larynx, brachial plexus, and esophagus.
- ▶ The application of IMRT to other sites (eg, oral cavity, larynx, hypopharynx) is evolving and may be used at the discretion of treating physicians.
- ▶ Helical tomotherapy and VMAT are advanced forms of IMRT.

• PBT¹¹⁻³¹

- ▶ Achieving highly conformal dose distributions is especially important for patients whose primary tumors are periocular in location and/or invade the orbit, skull base, and/or cavernous sinus; extend intracranially or exhibit extensive perineural invasion; and who are being treated with curative intent and/or who have long life expectancies following treatment. Nonrandomized single-institution clinical reports and systematic comparisons demonstrate safety and efficacy of PBT in the above-mentioned specific clinical scenarios.
- ▶ Proton therapy can be considered when normal tissue constraints cannot be met by photon-based therapy.

• IMRT, PBT, and Fractionation³²⁻³⁴

- ▶ A number of ways exist to integrate IMRT or PBT, target volume dosing, and fractionation.
 - ◊ The Simultaneous Integrated Boost (SIB) technique uses differential “dose painting” (66–72 Gy to gross disease; 45–63 Gy to subclinical disease) for each fraction of treatment throughout the entire course of radiation.⁴ SIB is commonly used in the conventional (5 fractions/wk) and the “6 fractions/wk accelerated” schedule.⁵
 - ◊ The Sequential (SEQ) technique typically delivers the initial (lower dose) phase (weeks 1–5) followed by the high-dose boost volume phase (weeks 6–7) using 2–3 separate dose plans, and is commonly applied in standard fractionation and hyperfractionation.
 - ◊ The Concomitant Boost Accelerated schedule may utilize a “Modified SEQ” dose plan by delivering the dose to the subclinical targets once a day for 6 weeks, and a separate boost dose plan as a second daily fraction for the last 12 treatment days.⁶
 - ◊ Another accelerated approach, aside from concomitant boost, is to simply treat 6 fractions per week.⁵
- ▶ Altered fractionation may be used for select patients with comorbidities who are not good candidates for 6–7 weeks of adjuvant RT or systemic therapy/RT.
- ▶ Altered fractionation has not proven to be beneficial in the context of concurrent chemotherapy. The best available evidence is that the benefit of accelerated fractionation is specific to hyperfractionation, hazard ratio (HR) = 0.83 for overall survival. The benefit of other methods of altered fractionation is not clearly advantageous on meta-analysis.³⁵

^a For additional resources regarding the technical details of radiation, see the American College of Radiology Guidelines: <http://www.acr.org/Quality-Safety/Standards-Guidelines/Practice-Guidelines-by-Modality/Radiation-Oncology>.

Note: This is the NCCN Guidelines: Poland Edition. For definitions, see page DEF-1.

Note: All recommendations are category 2A unless otherwise indicated.

Clinical Trials: NCCN believes that the best management of any patient with cancer is in a clinical trial. Participation in clinical trials is especially encouraged.

Continued**RAD-A**
2 OF 6



**PRINCIPLES OF RADIATION TECHNIQUES^a**

- Palliative **2D-CRT**, 3D-CRT, IMRT, and Stereotactic Body RT (SBRT)
 - ▶ Palliative radiation should be considered in the advanced cancer setting when curative-intent treatment is not appropriate.
 - ▶ No general consensus exists for appropriate palliative RT regimens in head and neck cancer. For those who are either medically unsuitable for standard RT or who have widely metastatic disease, palliative RT should be considered for relief or prevention of locoregional symptoms if the RT toxicities are acceptable. RT regimens should be tailored individually; severe RT toxicities should be avoided when treatment is for palliation.
 - ▶ Some recommended RT regimens include:
 - ◊ 50 Gy in 20 fractions;³⁶
 - ◊ ~~37.5 Gy in 15 fractions (if well tolerated, consider adding 5 additional fractions to 50 Gy);~~
 - ◊ 30 Gy in 10 fractions;
 - ◊ 30 Gy in 5 fractions:^b give 2 fractions/wk with ≥3 days between the 2 treatments; and³⁷
 - ◊ **4 Gy–20 Gy in 2 stages of 5 fractions**
 - ◊ ~~44.4 Gy in 12 fractions, in 3 cycles (for each cycle, give 2 fractions 6 hours apart for 2 days in a row; treatments must exclude the spinal cord after second cycle).^{38,39} Reassessment should be done at 1- to 3-week intervals.~~
 - ▶ The use of shorter more hypofractionated treatment courses may be indicated, but the dose tolerance of the spinal cord and neural structures must be evaluated carefully in light of fraction size.
 - ◊ **20 Gy in 5 fractions (short)***
 - ◊ **40 Gy in 10 fractions or 44 Gy in 11 fractions at 4–6 week interval with 2–4 week break after first cycle of 20 Gy/1 week (split course);***
 - ◊ **32 Gy in 8 fractions applied every other day***
 - ▶ Carefully evaluate the patient's performance status, treatment tolerance, tumor response, and/or any systemic progression. Other palliative/supportive care measures include analgesics, nutrition support, targeted therapy, immunotherapy, or chemotherapy, if indicated ([see the NCCN Guidelines for Supportive Care](#)).

* Grewal AS, Jones J, Lin A. Palliative radiation therapy for head and neck cancers. *Int J Radiat Oncol Biol Phys* 2019;105:254-266.

^a For additional resources regarding the technical details of radiation, see the American College of Radiology Guidelines: <http://www.acr.org/Quality-Safety/Standards-Guidelines/Practice-Guidelines-by-Modality/Radiation-Oncology>.

^b For end-stage disease, patients can be given more hypofractionated schedules because of the very limited prognosis.

Note: This is the NCCN Guidelines: Poland Edition. For definitions, see page DEF-1.

Note: All recommendations are category 2A unless otherwise indicated.

Clinical Trials: NCCN believes that the best management of any patient with cancer is in a clinical trial. Participation in clinical trials is especially encouraged.

[Continued](#)

RAD-A
3 OF 6



**PRINCIPLES OF RADIATION TECHNIQUES^a**

- **Reirradiation with 3D-CRT, SBRT, PBT, or IMRT⁴⁰⁻⁵¹**
 - ▶ **If the area in consideration overlaps with the previously radiated volume, the prior radiotherapy should have been more than 6 months from the appearance of new disease.**
 - ▶ **In certain rare circumstances, reirradiation with intraoperative RT (IORT) or brachytherapy may be considered in high-volume centers with expertise in these techniques.**
 - ▶ **Before reirradiation, the patient should have a reasonable ECOG performance status of 0–1. Patients who are more than 2 years from prior radiation, who have surgery to remove gross disease prior to reirradiation, and who are free of organ dysfunction (eg, laryngectomy, feeding tube) have better outcomes.⁵²**
 - ▶ **The incidence of myelopathy is thought to increase after a cumulative biologic effective dose (BED) of 120 Gy,⁵³ but this risk is increased if large fraction sizes (≥ 2.5 Gy/fraction) are used.**
 - ▶ **Radiation volumes should include known disease only to minimize the volume of tissue receiving very high doses in regions of overlap. Prophylactic treatment of subclinical disease (eg, elective nodal irradiation) is therefore not routinely indicated.**
 - ▶ ***Brachytherapy may be used for cancers of the lip and oral cavity.***
 - ▶ **When using SBRT techniques for reirradiation, careful selection of patients is advised. The best outcomes are seen in patients with smaller tumors and no skin involvement. Caution should be exercised in cases of circumferential carotid artery involvement.**
 - ▶ **Reirradiation dosing:**
 - ◇ **Conventional fractionation**
 - **Postoperative: 56–60 Gy at 1.8–2 Gy/fraction**
 - **Definitive: 66–70 Gy at 1.8–2 Gy/fraction**
 - ◇ **Accelerated fractionated: 60–70 Gy at 1.2–1.5 Gy/fraction twice daily**
 - ◇ **Current SBRT schedules being used or investigated are in the range of 35–44 Gy using 5 fractions.**
 - ◇ **Clinical trials should be strongly considered for patients receiving reirradiation.**

^a For additional resources regarding the technical details of radiation, see the American College of Radiology Guidelines: <http://www.acr.org/Quality-Safety/Standards-Guidelines/Practice-Guidelines-by-Modality/Radiation-Oncology>.

Note: This is the NCCN Guidelines: Poland Edition. For definitions, see page DEF-1.

Note: All recommendations are category 2A unless otherwise indicated.

Clinical Trials: NCCN believes that the best management of any patient with cancer is in a clinical trial. Participation in clinical trials is especially encouraged.

[Continued](#)**RAD-A**
4 OF 6



**PRINCIPLES OF RADIATION TECHNIQUES**
REFERENCES

- 1 Dogan N, King S, Emami B, et al. Assessment of different IMRT boost delivery methods on target coverage and normal-tissue sparing. *Int J Radiat Oncol Biol Phys* 2003;57:1480-1491.
- 2 Lee NY, de Arruda FF, Puri DR, et al. A comparison of intensity-modulated radiation therapy and concomitant boost radiotherapy in the setting of concurrent chemotherapy for locally advanced oropharyngeal carcinoma. *Int J Radiat Oncol Biol Phys* 2006;66:966-974.
- 3 Lee NY, O'Meara W, Chan K, et al. Concurrent chemotherapy and intensity-modulated radiotherapy for locoregionally advanced laryngeal and hypopharyngeal cancers. *Int J Radiat Oncol Biol Phys* 2007;69:459-468.
- 4 Wu Q, Mohan R, Morris M, et al. Simultaneous integrated boost intensity-modulated radiotherapy for locally advanced head-and-neck squamous cell carcinomas. I: dosimetric results. *Int J Radiat Oncol Biol Phys* 2003;56:573-585.
- 5 Overgaard J, Hansen HS, Specht L, et al. Five compared with six fractions per week of conventional radiotherapy of squamous-cell carcinoma of head and neck: DAHANCA 6 and 7 randomised controlled trial. *Lancet* 2003;362:933-940.
- 6 Schoenfeld GO, Amdur RJ, Morris CG, et al. Patterns of failure and toxicity after intensity-modulated radiotherapy for head and neck cancer. *Int J Radiat Oncol Biol Phys* 2008;71:377-385.
- 7 Wolden SL, Chen WC, Pfister DG, et al. Intensity-modulated radiation therapy (IMRT) for nasopharynx cancer: update of the Memorial Sloan-Kettering experience. *Int J Radiat Oncol Biol Phys* 2006;64:57-62.
- 8 Wu Q, Manning M, Schmidt-Ullrich R, Mohan R. The potential for sparing of parotids and escalation of biologically effective dose with intensity-modulated radiation treatments of head and neck cancers: a treatment design study. *Int J Radiat Oncol Biol Phys* 2000;46:195-205.
- 9 Gregoire V, Evans M, Le QT, et al. Delineation of the primary tumour Clinical Target Volumes (CTV-P) in laryngeal, hypopharyngeal, oropharyngeal and oral cavity squamous cell carcinoma: AIRO, CACA, DAHANCA, EORTC, GEORCC, GORTEC, HKNPCSG, HNCIG, IAG-KHT, LPRHHT, NCIC CTG, NCRI, NRG Oncology, PHNS, SBRT, SOMERA, SRO, SSHNO, TROG consensus guidelines. *Radiother Oncol* 2018;126:3-24.
- 10 Lee AW, Ng WT, Pan JJ, et al. International guideline for the delineation of the clinical target volumes (CTV) for nasopharyngeal carcinoma. *Radiother Oncol* 2018;126:25-36.
- 11 Holliday EB, Garden A, Rosenthal D, et al. Proton therapy reduces treatment-related toxicities for patients with nasopharyngeal cancer: A case-match control study of intensity-modulated proton therapy and intensity-modulated photon therapy. *Int J Part Ther* 2015;2:1-10.
- 12 Holliday EB and Frank SJ. Proton therapy for nasopharyngeal carcinoma. *Chin Clin Oncol* 2016;5:25.
- 13 McDonald MW, Liu Y, Moore MG, et al. Acute toxicity in comprehensive head and neck radiation for nasopharynx and paranasal sinus cancers: cohort comparison of 3D conformal proton therapy and intensity modulated radiation therapy. *Radiat Oncol* 2016;11:32.
- 14 Patel SH, Wang Z, Wong WW, et al. Charged particle therapy versus photon therapy for paranasal sinus and nasal cavity malignant disease: a systematic review and meta-analysis. *Lancet Oncol* 2014;15:1027-1038.
- 15 Russo AL, Adams JA, Weyman EA, et al. Long-term outcomes after proton beam therapy for sinonasal squamous cell carcinoma. *Int J Radiation Oncol Biol Phys* 95:368-376.
- 16 Dagan R, Bryant C, Li Z, et al. Outcomes of sinonasal cancer treated with proton therapy. *Int J Radiat Oncol Biol Phys* 2016;95:377-385.
- 17 Bhattasali O, Holliday E, Kies MS, et al. Definitive proton radiation therapy and concurrent cisplatin for unresectable head and neck adenoid cystic carcinoma: A series of 9 cases and a critical review of the literature. *Head Neck* 2016;38: E1472-1480.
- 18 Holliday EB, Bhattasali O, Kies MS, et al. Effective use of intensity-modulated proton therapy for robust delivery of post-operative radiation for head and neck adenoid cystic carcinoma. *Int J Part Ther* 2016;533-543.
- 19 El-Sawy T, Frank SJ, Hanna E, et al. Multidisciplinary management of lacrimal sac/nasolacrimal duct carcinomas. *Ophthal Plast Reconstr Surg* 2013;29:454-457.
- 20 Bui M, Frank SJ, Nasser QJ, et al. Multidisciplinary management of primary adenoid cystic carcinoma of the eyelid with perineural invasion. *Ophthal Plast Reconstr Surg* 2013;29:e143-146.
- 21 Holliday EB, Esmaeli B, Pinkckard J, et al. A multidisciplinary orbit-sparing treatment approach that includes proton therapy for epithelial tumors of the orbit and ocular adnexa. *Int J Radiation Oncol Biol Phys* 2016;95:344-352.
- 22 Romesser P, Cahlon O, Scher E, et al. Proton beam radiation therapy results in significantly reduced toxicity compared with intensity-modulated radiation therapy for head and neck tumors that require ipsilateral radiation. *Radiother Oncol* 2016;118:286-292.
- 23 Romesser PB, Cahlon O, Scher ED, et al. Proton beam reirradiation for recurrent head and neck cancer: multi-institutional report on feasibility and early outcomes. *Int J Radiat Oncol Biol Phys* 2016;95:386-395.
- 24 Phan J, Sio TT, Nguyen TP, et al. Reirradiation of head and neck cancers with proton therapy: outcomes and analyses. *Int J Radiat Oncol Biol Phys* 2016;96:30-41.
- 25 Simone CB II, Ly D, Dan TD, et al. Comparison of intensity-modulated radiotherapy, adaptive radiotherapy, proton radiotherapy, and adaptive proton radiotherapy for treatment of locally advanced head and neck cancer. *Radiother Oncol* 2011;101:376-382.

Note: This is the NCCN Guidelines: Poland Edition. For definitions, see page DEF-1.**Note:** All recommendations are category 2A unless otherwise indicated.**Clinical Trials:** NCCN believes that the best management of any patient with cancer is in a clinical trial. Participation in clinical trials is especially encouraged.[Continued](#)



**PRINCIPLES OF RADIATION TECHNIQUES**
REFERENCES

- ²⁶ van de Water TA, Bijl HP, Schilstra C, et al. The potential benefit of radiotherapy with protons in head and neck cancer with respect to normal tissue sparing: a systematic review of literature. *Oncologist* 2011;16:366-377.
- ²⁷ van der Laan HP, van de Water TA, van Herpt HE, et al. The potential of intensity-modulated proton radiotherapy to reduce swallowing dysfunction in the treatment of head and neck cancer: A planning comparative study. *Acta Oncol* 2013;52:561-569.
- ²⁸ Widesott L, Pierelli A, Fiorno C, et al. Intensity-modulated proton therapy versus helical tomotherapy in nasopharynx cancer: planning comparison and NTCP evaluation. *Int J Radiat Oncol Biol Phys* 2008;72:589-596.
- ²⁹ Kandula S, Zhu X, Garden AS, et al. Spot-scanning beam proton therapy vs intensity-modulated radiation therapy for ipsilateral head and neck malignancies: a treatment planning comparison. *Med Dosim* 2013;38:390-394.
- ³⁰ Jakobi A, Stutzer K, Bandurska-Lugue A, et al. NTCP reduction for advanced head and neck cancer patients using proton therapy for complete or sequential boost treatment versus photon therapy. *Acta Oncol* 2015;54:1658-1664.
- ³¹ van de Water TA, Lomax AJ, Bijl HP, et al. Potential benefits of scanned intensity-modulated proton therapy versus advanced photon therapy with regard to sparing of the salivary glands in oropharyngeal cancer. *Int J Radiat Oncol Biol Phys* 2011;79:1216-1224.
- ³² Hartford AC, Palisca MG, Eichler TJ, et al. American Society for Therapeutic Radiology and Oncology (ASTRO) and American College of Radiology (ACR) practice guidelines for intensity-modulated radiation therapy (IMRT). *Int J Radiat Oncol Biol Phys* 2009;73:9-14.
- ³³ IMRT Documentation Working Group, Holmes T, Das R, Low D, et al. American Society of Radiation Oncology recommendations for documenting intensity-modulated radiation therapy treatments. *Int J Radiat Oncol Biol Phys* 2009;74:1311-1318.
- ³⁴ International Commission on Radiation Units and Measurements. ICRU Report 83: Prescribing, Recording, and Reporting Intensity-Modulated Photon-Beam Therapy (IMRT). ICRU Report 83: 2010.
- ³⁵ Lacas B, Bourhis J, Overgaard J, et al. Role of radiotherapy fractionation in head and neck cancers (MARCH): an updated meta-analysis. *Lancet Oncol* 2017;18:1221-1237.
- ³⁶ Stevens CM, Huang SH, Fung S, et al. Retrospective study of palliative radiotherapy in newly diagnosed head and neck carcinoma. *Int J Radiat Oncol Biol Phys* 2011;81:958-963.
- ³⁷ Porceddu SV, Rosser B, Burmeister BH, et al. Hypofractionated radiotherapy for the palliation of advanced head and neck cancer in patients unsuitable for curative treatment-“Hypo Trial.” *Radiother Oncol* 2007;85:456-462.
- ³⁸ Paris KJ, Spanos WJ Jr, Lindberg RD, et al. Phase I-II study of multiple daily fractions for palliation of advanced head and neck malignancies. *Int J Radiat Oncol Biol Phys* 1993;25:657-660.
- ³⁹ Corry J, Peters LJ, Costa ID, et al. The ‘QUAD SHOT’--a phase II study of palliative radiotherapy for incurable head and neck cancer. *Radiother Oncol* 2005;77:137-142.
- ⁴⁰ Strojan P1, Corry J, Eisbruch A, et al. Recurrent and second primary squamous cell carcinoma of the head and neck: when and how to reirradiate. *Head Neck* 2015;37:134-150.
- ⁴¹ Mendenhall WM, Mendenhall CM, Malyapa RS, et al. Re-irradiation of head and neck carcinoma. *Am J Clin Oncol* 2008;31:393-398.
- ⁴² Riaz N, Hong JC, Sherman EJ, et al. A nomogram to predict loco-regional control after re-irradiation for head and neck cancer. *Radiother Oncol* 2014;111:382-387.
- ⁴³ Shikama N, Kumazaki Y, Tsukamoto N, et al. Validation of nomogram-based prediction of survival probability after salvage re-irradiation of head and neck cancer. *Jpn J Clin Oncol* 2013;43:154-160.
- ⁴⁴ Nieder C, Grosu AL, Andratschke NH, et al. Update of human spinal cord reirradiation tolerance based on additional data from 38 patients. *Int J Radiat Oncol Biol Phys* 2006;66:1446-1449.
- ⁴⁵ Chen CC, Lee CC, Mah D, et al. Dose sparing of brainstem and spinal cord for re-irradiating recurrent head and neck cancer with intensity-modulated radiotherapy. *Med Dosim* 2011;36:21-27.
- ⁴⁶ Stoiber EM, Schwarz M, Debus J, et al. Regional cumulative maximum dose to the spinal cord in head-and-neck cancer: considerations for re-irradiation. *Radiother Oncol* 2013;106:96-100.
- ⁴⁷ Tanvetyanon T, Padhya T, McCaffrey J, et al. Prognostic factors for survival after salvage reirradiation of head and neck cancer. *J Clin Oncol* 2009;27:1983-1991.
- ⁴⁸ Eekers DBP, Roelofs E, Jelen U, et al. Benefit of particle therapy in re-irradiation of head and neck patients. Results of a multicentric in silico ROCOCO trial. *Radiother Oncol* 2016;121:387-394.
- ⁴⁹ Lee JY, Suresh K, Nguyen R, et al. Predictors of severe long-term toxicity after re-irradiation for head and neck cancer. *Oral Oncol* 2016;60:32-40.
- ⁵⁰ Vargo JA, Kubicek GJ, Ferris RL, et al. Adjuvant stereotactic body radiotherapy+/-cetuximab following salvage surgery in previously irradiated head and neck cancer. *Laryngoscope* 2014;124:1579-1584.
- ⁵¹ Prawira A, Oosting S, Chen T, et al. Systemic therapies for recurrent/metastatic nasopharyngeal carcinoma (RM NPC). *J Clin Oncol* 2016;34(Suppl):Abstract 6031.
- ⁵² Ward MC, Riaz N, Caudell JJ, et al. Refining patient selection for reirradiation of head and neck squamous carcinoma in the IMRT era: A multi-institution cohort study by the MIRI Collaborative. *Int J Radiat Oncol* 2018;100:586-594.
- ⁵³ Nieder C, Grosu AL, Andratschke NH, Molls M. Update of human spinal cord reirradiation tolerance based on additional data from 38 patients. *Int J Radiat Oncol Biol Phys* 2006; 66:1446-1449.

Note: This is the NCCN Guidelines: Poland Edition. For definitions, see page DEF-1.**Note:** All recommendations are category 2A unless otherwise indicated.**Clinical Trials:** NCCN believes that the best management of any patient with cancer is in a clinical trial. Participation in clinical trials is especially encouraged.



PRINCIPLES OF SYSTEMIC THERAPY FOR NON-NASOPHARYNGEAL CANCERS

(Lip, Oral Cavity, Oropharynx, Hypopharynx, Glottic Larynx, Supraglottic Larynx, Ethmoid Sinus, Maxillary Sinus, Occult Primary)

- The choice of systemic therapy should be individualized based on patient characteristics (eg, PS, goals of therapy). Next-generation sequencing (NGS) genomic profiling may be considered to guide patient treatment options, including clinical trials.
- The preferred chemoradiotherapy approach for fit patients with locally advanced disease remains concurrent cisplatin and radiotherapy.
- Cisplatin-based induction chemotherapy can be used, followed by radiation-based locoregional treatment (ie, sequential chemoRT). However, an improvement in overall survival with the incorporation of induction chemotherapy compared to proceeding directly to state-of-the-art concurrent chemoRT (cisplatin preferred, category 1) has not been established in randomized studies.
- Cisplatin-based induction chemotherapy followed by high-dose, every-3-week cisplatin chemoradiotherapy is associated with toxicity concerns.^{1,2}
- After induction chemotherapy, multiple options can be used for the radiation-based portion of therapy, including radiotherapy alone, particularly for patients with complete response after induction chemotherapy.

Primary Systemic Therapy + Concurrent RT
<p>Preferred Regimens</p> <ul style="list-style-type: none"> • High-dose cisplatin (category 1)^{3,4} • Carboplatin/infusional 5-FU (category 1)^{5,6} <p>Other Recommended Regimens</p> <ul style="list-style-type: none"> • Weekly cisplatin (40 mg/m²)^{7,8} • Carboplatin/paclitaxel (category 2B)⁹ <p>Useful in Certain Circumstances</p> <ul style="list-style-type: none"> • 5-FU/hydroxyurea (category 2B)¹⁰ • Cetuximab (category 2B)¹¹ • Cisplatin/infusional 5-FU (category 2B)¹² • Cisplatin/paclitaxel (category 2B)¹⁰ <p>Select ethmoid/maxillary sinus cancers (small cell, SNEC, high-grade olfactory esthesioneuroblastoma, SNUC with neuroendocrine features):</p> <ul style="list-style-type: none"> • Carboplatin/etoposide ± concurrent RT¹³ • Cisplatin/etoposide ± concurrent RT^{13,14} • Cyclophosphamide/doxorubicin/vincristine¹⁵ (followed by RT-based treatment) (category 2B)

Induction ^a /Sequential Systemic Therapy
<p>Preferred Regimens</p> <ul style="list-style-type: none"> • Docetaxel/cisplatin/5-FU¹⁶⁻¹⁹ (category 1 if induction is chosen) <p>Other Recommended Regimens</p> <p>Paclitaxel/cisplatin/infusional 5-FU²⁰</p> <p>Useful in Certain Circumstances</p> <ul style="list-style-type: none"> • Cisplatin/5-FU <p>Select ethmoid/maxillary sinus cancers (small cell, SNEC, high-grade olfactory esthesioneuroblastoma, SNUC with neuroendocrine features):</p> <ul style="list-style-type: none"> • Carboplatin/etoposide ± concurrent RT¹³ • Cisplatin/etoposide ± concurrent RT^{13,14}

Systemic Therapy/RT Following Induction Therapy, or Combination Chemotherapy for Recurrent/Persistent Disease ^{2,21,22}
<p>Preferred Regimens</p> <ul style="list-style-type: none"> • Weekly carboplatin + concurrent RT • Weekly cisplatin (category 2B) + concurrent RT <p>Useful in Certain Circumstances Regimens</p> <ul style="list-style-type: none"> • Weekly cetuximab + concurrent RT

Postoperative Systemic Therapy/RT
<p>Preferred Regimens</p> <ul style="list-style-type: none"> • Cisplatin (category 1 for high-risk^b non-oro-pharyngeal cancers)²³⁻²⁸ <p>Other Recommended Regimens</p> <ul style="list-style-type: none"> • None <p>Useful in Certain Circumstances</p> <ul style="list-style-type: none"> • Docetaxel/cetuximab (category 2B)²⁹ (if cisplatin ineligible and positive margins and/or extranodal extension)

^a The categories of evidence and consensus for induction therapy vary depending on site. (See disease-specific site in the Head and Neck Table of Contents.) Docetaxel/cisplatin/5-FU in patients with bulky mass and N3 disease and good performance status (ECOG 0-1 without significant comorbidities); in other cases, cisplatin/5-FU in patients with good performance status.

Regimens for Recurrent, Unresectable, or Metastatic Disease

^b Adverse features: extranodal extension and/or positive margins or close margins.

Note: This is the NCCN Guidelines: Poland Edition. For definitions, see page DEF-1.

Note: All recommendations are category 2A unless otherwise indicated.

Clinical Trials: NCCN believes that the best management of any patient with cancer is in a clinical trial. Participation in clinical trials is especially encouraged.

References





PRINCIPLES OF SYSTEMIC THERAPY FOR NON-NASOPHARYNGEAL CANCERS

(Lip, Oral Cavity, Oropharynx, Hypopharynx, Glottic Larynx, Supraglottic Larynx, Ethmoid Sinus, Maxillary Sinus, Occult Primary)

- The choice of systemic therapy should be individualized based on patient characteristics (eg, PS, goals of therapy).

Recurrent, Unresectable, or Metastatic (with no surgery or RT option)		
<p>Preferred Regimens</p> <p>First-Line^c</p> <ul style="list-style-type: none"> • Cetuximab/platinum (cisplatin or carboplatin)/5-FU³⁵ (category 1) for tumors without PD-L1 expression (CPS<1) according to drug program • Pembrolizumab/platinum (cisplatin or carboplatin)/5-FU (category 1)^{c,30} • Pembrolizumab (for tumors that express PD-L1 with CPS ≥1) (category 1 if CPS ≥ 20)^{c,30} <p>Subsequent-Line (if not previously used)</p> <ul style="list-style-type: none"> • Nivolumab³¹ (if disease progression on or after platinum therapy) (category 1) • Pembrolizumab³²⁻³⁴ (if disease progression on or after platinum therapy) (category 1) 	<p>Other Recommended Regimens (First- and Subsequent-Line)</p> <p>Combination Regimens</p> <ul style="list-style-type: none"> • Cetuximab/platinum (cisplatin or carboplatin)/5-FU³⁵ (category 1) • Cisplatin/cetuximab³⁶ • Cisplatin or carboplatin/docetaxel³⁷ or paclitaxel³⁸ • Cisplatin/5-FU^{38,39} • Cisplatin or carboplatin/docetaxel/cetuximab⁴⁰ • Cisplatin or carboplatin/paclitaxel/cetuximab⁴¹ • Pembrolizumab/platinum (cisplatin or carboplatin)/docetaxel^{30,37} • Pembrolizumab/platinum (cisplatin or carboplatin)/paclitaxel (category 2B)^{30,38} <p>Single Agents</p> <ul style="list-style-type: none"> • Cisplatin^{36,42} • Carboplatin⁴³ • Paclitaxel⁴⁴ • Docetaxel^{45,46} • 5-FU⁴² • Methotrexate^{39,47} • Cetuximab⁴⁸ • Capecitabine⁴⁹ • Afatinib⁵⁰ (subsequent-line only, if disease progression on or after platinum therapy) (category 2B) 	<p>Useful in Certain Circumstances (First- and Subsequent-Line)</p> <ul style="list-style-type: none"> • Cetuximab/pembrolizumab (category 2B)⁵¹ • For select ethmoid/maxillary sinus cancers (small cell, SNEC, high-grade olfactory esthesioneuroblastoma, SNUC with neuroendocrine features): <ul style="list-style-type: none"> ▶ Cisplatin/etoposide or carboplatin/etoposide¹⁴ ▶ Cyclophosphamide/doxorubicin/vincristine (category 2B)¹⁵ • Pembrolizumab (for MSI-H tumors)⁵²

^c If not previously used, these regimens may be considered in subsequent-line therapy as other recommended regimens.

Note: This is the NCCN Guidelines: Poland Edition. For definitions, see page DEF-1.

Note: All recommendations are category 2A unless otherwise indicated.

Clinical Trials: NCCN believes that the best management of any patient with cancer is in a clinical trial. Participation in clinical trials is especially encouraged.

References



**PRINCIPLES OF SYSTEMIC THERAPY
REFERENCES**

- 1 Adelstein DJ, Moon J, Hanna E, et al. Docetaxel, cisplatin, and fluorouracil induction chemotherapy followed by accelerated fractionation/concomitant boost radiation and concurrent cisplatin in patients with advanced squamous cell head and neck cancer: a Southwest Oncology Group phase II trial (S0216). *Head Neck* 2010;32:221-228.
- 2 Lefebvre JL, Pointreau Y, Rolland F, et al. Induction chemotherapy followed by either chemoradiotherapy or bioradiotherapy for larynx preservation: the TREMPIN randomized phase II study. *J Clin Oncol* 2013;31:853-859.
- 3 Adelstein DJ, Li Y, Adams GL, et al. An intergroup phase III comparison of standard radiation therapy and two schedules of concurrent chemoradiotherapy in patients with unresectable squamous cell head and neck cancer. *J Clin Oncol* 2003;21:92-98.
- 4 Forastiere AA, Zhang Q, Weber RS, et al. Long-term results of RTOG 91-11: a comparison of three nonsurgical treatment strategies to preserve the larynx in patients with locally advanced larynx cancer. *J Clin Oncol* 2013;31:845-852.
- 5 Bourhis J, Sire C, Graff P, et al. Concomitant chemoradiotherapy versus acceleration of radiotherapy with or without concomitant chemotherapy in locally advanced head and neck carcinoma (GORTEC 99-02): an open-label phase 3 randomised trial. *Lancet Oncol* 2012;13:145-153.
- 6 Denis F, Garaud P, Bardet E, et al. Final results of the 94-01 French Head and Neck Oncology and Radiotherapy Group randomized trial comparing radiotherapy alone with concomitant radiochemotherapy in advanced-stage oropharynx carcinoma. *J Clin Oncol* 2004;22:69-76.
- 7 Beckmann GK, Hoppe F, Pfreundner L, Flentje MP. Hyperfractionated accelerated radiotherapy in combination with weekly cisplatin for locally advanced head and neck cancer. *Head Neck* 2005;27:36-43.
- 8 Medina JA, Rueda A, de Pasos AS, et al. A phase II study of concomitant boost radiation plus concurrent weekly cisplatin for locally advanced unresectable head and neck carcinomas. *Radiother Oncol* 2006;79:34-38.
- 9 Suntharalingam M, Haas ML, Conley BA, et al. The use of carboplatin and paclitaxel with daily radiotherapy in patients with locally advanced squamous cell carcinomas of the head and neck. *Int J Radiat Oncol Biol Phys* 2000;47:49-56.
- 10 Garden AS, Harris J, Vokes EE, et al. Preliminary results of Radiation Therapy Oncology Group 97-03: a randomized phase II trial of concurrent radiation and chemotherapy for advanced squamous cell carcinomas of the head and neck. *J Clin Oncol* 2004;22:2856-2864.
- 11 Bonner JA, Harari PM, Giralt J, et al. Radiotherapy plus cetuximab for locoregionally advanced head and neck cancer: 5-year survival data from a phase 3 randomised trial, and relation between cetuximab-induced rash and survival. *Lancet Oncol* 2010;11:21-28.
- 12 Taylor SG, Murthy AK, Vannetzel JM, et al. Randomized comparison of neoadjuvant cisplatin and fluorouracil infusion followed by radiation versus concomitant treatment in advanced head and neck cancer. *J Clin Oncol* 1994;12:385-395.
- 13 Patil VM, Joshi A, Noronha V, et al. Neoadjuvant chemotherapy in locally advanced and borderline resectable nonsquamous sinonasal tumors (esthesioneuroblastoma and sinonasal tumor with neuroendocrine differentiation). *Int J Surg Oncol* 2016;2016:6923730.
- 14 Resto VA, Eisele DW, Forastiere A, et al. Esthesioneuroblastoma: the Johns Hopkins experience. *Head Neck* 2000;22:550-558.
- 15 Rastogi M, Bhatt M, Chufal K, et al. Esthesioneuroblastoma treated with non-craniofacial resection surgery followed by combined chemotherapy and radiotherapy: An alternative approach in limited resources. *Jpn J Clin Oncol* 2006;36:613-619.
- 16 Janoray G, Pointreau Y, Garaud P, et al. Long-term results of a multicenter randomized phase III trial of induction chemotherapy with cisplatin, 5-fluorouracil, +/- docetaxel for larynx preservation. *J Natl Cancer Inst* 2016;108.
- 17 Pointreau Y, Garaud P, Chapet S, et al. Randomized trial of induction chemotherapy with cisplatin and 5-fluorouracil with or without docetaxel for larynx preservation. *J Natl Cancer Inst* 2009;101:498-506.
- 18 Posner MR, Hershock DM, Blajman CR, et al. Cisplatin and fluorouracil alone or with docetaxel in head and neck cancer. *N Engl J Med* 2007;357:1705-1715.
- 19 Vermorken JB, Remenar E, van Herpen C, et al. Cisplatin, fluorouracil, and docetaxel in unresectable head and neck cancer. *N Engl J Med* 2007;357:1695-1704.
- 20 Hitt R, Lopez-Pousa A, Martinez-Trufero J, et al. Phase III study comparing cisplatin plus fluorouracil to paclitaxel, cisplatin, and fluorouracil induction chemotherapy followed by chemoradiotherapy in locally advanced head and neck cancer. *J Clin Oncol* 2005;23:8636-8645.
- 21 Chitapanarux I, Lorvidhaya V, Kamnerdsupaphon P, et al. Systemic therapy/RT comparing cisplatin versus carboplatin in locally advanced nasopharyngeal cancer: randomised, non-inferiority, open trial. *Eur J Cancer* 2007;43:1399-1406.
- 22 Haddad R, O'Neill A, Rabinowits G, et al. Induction chemotherapy followed by concurrent chemoradiotherapy (sequential chemoradiotherapy) versus concurrent chemoradiotherapy alone in locally advanced head and neck cancer (PARADIGM): a randomised phase 3 trial. *Lancet Oncol* 2013;14:257-264.
- 23 Bachaud JM, Cohen-Jonathan E, Alzieu C, et al. Combined postoperative radiotherapy and weekly cisplatin infusion for locally advanced head and neck carcinoma: final report of a randomized trial. *Int J Radiat Oncol Biol Phys* 1996;36:999-1004.
- 24 Bernier J, Cooper JS, Pajak TF, et al. Defining risk levels in locally advanced head and neck cancers: a comparative analysis of concurrent postoperative radiation plus chemotherapy trials of the EORTC (#22931) and RTOG (# 9501). *Head Neck* 2005;27:843-850.
- 25 Bernier J, Dommenege C, Ozsahin M, et al. Postoperative irradiation with or without concomitant chemotherapy for locally advanced head and neck cancer. *N Engl J Med* 2004;350:1945-1952.
- 26 Cooper JS, Pajak TF, Forastiere AA, et al. Postoperative concurrent radiotherapy and chemotherapy for high-risk squamous-cell carcinoma of the head and neck. *N Engl J Med* 2004;350:1937-1944.

Note: This is the NCCN Guidelines: Poland Edition. For definitions, see page DEF-1.**Note:** All recommendations are category 2A unless otherwise indicated.**Clinical Trials:** NCCN believes that the best management of any patient with cancer is in a clinical trial. Participation in clinical trials is especially encouraged.[Continued](#)**SYST-A
3 OF 4**



**PRINCIPLES OF SYSTEMIC THERAPY
REFERENCES**

- ²⁷ Cooper JS, Zhang Q, Pajak TF, et al. Long-term follow-up of the RTOG 9501/intergroup phase III trial: postoperative concurrent radiation therapy and chemotherapy in high-risk squamous cell carcinoma of the head and neck. *Int J Radiat Oncol Biol Phys* 2012;84:1198-1205.
- ²⁸ Noronha V, Joshi A, Patil VM, et al. Once-a-week versus once-every-3-weeks cisplatin systemic therapy/RT for locally advanced head and neck cancer: a phase III randomized noninferiority trial. *J Clin Oncol* 2018;36:1064-1072.
- ²⁹ Harari PM, Harris J, Kies MS, et al. Postoperative chemoradiotherapy and cetuximab for high-risk squamous cell carcinoma of the head and neck: Radiation Therapy Oncology Group RTOG-0234. *J Clin Oncol* 2014;32:2486-2495.
- ³⁰ Burtneß B, Harrington KJ, Greil R, et al. Pembrolizumab alone or with chemotherapy versus cetuximab with chemotherapy for recurrent or metastatic squamous cell carcinoma of the head and neck (KEYNOTE-048): a randomised, open-label, phase 3 study. *Lancet* 2019;394:1915-1928.
- ³¹ Ferris RL, Blumenschein G, Jr., Fayette J, et al. Nivolumab for recurrent squamous-cell carcinoma of the head and neck. *N Engl J Med* 2016;375:1856-1867.
- ³² Chow LQ, Haddad R, Gupta S, et al. Antitumor activity of pembrolizumab in biomarker-unselected patients with recurrent and/or metastatic head and neck squamous cell carcinoma: results from the phase Ib KEYNOTE-012 expansion cohort. *J Clin Oncol* 2016;34:3838-3845.
- ³³ Cohen EEW, Soulieres D, Le Tourneau C, et al. Pembrolizumab versus methotrexate, docetaxel, or cetuximab for recurrent or metastatic head-and-neck squamous cell carcinoma (KEYNOTE-040): a randomised, open-label, phase 3 study. *Lancet* 2019;393:156-167.
- ³⁴ Seiwert TY, Burtneß B, Mehra R, et al. Safety and clinical activity of pembrolizumab for treatment of recurrent or metastatic squamous cell carcinoma of the head and neck (KEYNOTE-012): an open-label, multicentre, phase 1b trial. *Lancet Oncol* 2016;17:956-965.
- ³⁵ Vermorken JB, Mesia R, Rivera F, et al. Platinum-based chemotherapy plus cetuximab in head and neck cancer. *N Engl J Med* 2008;359:1116-1127.
- ³⁶ Burtneß B, Goldwasser MA, Flood W, et al. Phase III randomized trial of cisplatin plus placebo compared with cisplatin plus cetuximab in metastatic/recurrent head and neck cancer: an Eastern Cooperative Oncology Group study. *J Clin Oncol* 2005;23:8646-8654.
- ³⁷ Samlowski WE, Moon J, Kuebler JP, et al. Evaluation of the combination of docetaxel/carboplatin in patients with metastatic or recurrent squamous cell carcinoma of the head and neck (SCCHN): a Southwest Oncology Group Phase II study. *Cancer Invest* 2007;25:182-188.
- ³⁸ Gibson MK, Li Y, Murphy B, et al. Randomized phase III evaluation of cisplatin plus fluorouracil versus cisplatin plus paclitaxel in advanced head and neck cancer (E1395): an intergroup trial of the Eastern Cooperative Oncology Group. *J Clin Oncol* 2005;23:3562-3567.
- ³⁹ Forastiere AA, Metch B, Schuller DE, et al. Randomized comparison of cisplatin plus fluorouracil and carboplatin plus fluorouracil versus methotrexate in advanced squamous-cell carcinoma of the head and neck: a Southwest Oncology Group study. *J Clin Oncol* 1992;10:1245-1251.
- ⁴⁰ Guigay J, Fayette J, Dillies A-F, et al. Cetuximab, docetaxel, and cisplatin (TPEX) as first-line treatment in patients with recurrent or metastatic (R/M) squamous cell carcinoma of the head and neck (SCCHN): Final results of phase II trial GORTEC 2008-03 [abstract]. *J Clin Oncol* 2012;30(suppl 15):Abstract 5505.
- ⁴¹ Herbst RS, Arquette M, Shin DM, et al. Phase II multicenter study of the epidermal growth factor receptor antibody cetuximab and cisplatin for recurrent and refractory squamous cell carcinoma of the head and neck. *J Clin Oncol* 2005;23:5578-5587.
- ⁴² Jacobs C, Lyman G, Velez-Garcia E, et al. A phase III randomized study comparing cisplatin and fluorouracil as single agents and in combination for advanced squamous cell carcinoma of the head and neck. *J Clin Oncol* 1992;10:257-263.
- ⁴³ Al-Sarraf M, Metch B, Kish J, et al. Platinum analogs in recurrent and advanced head and neck cancer: a Southwest Oncology Group and Wayne State University Study. *Cancer Treat Rep* 1987;71:723-726.
- ⁴⁴ Grau JJ, Caballero M, Verger E, et al. Weekly paclitaxel for platin-resistant stage IV head and neck cancer patients. *Acta Otolaryngol* 2009;129:1294-1299.
- ⁴⁵ Catimel G, Verweij J, Mattijssen V, et al. Docetaxel (Taxotere): an active drug for the treatment of patients with advanced squamous cell carcinoma of the head and neck. EORTC Early Clinical Trials Group. *Ann Oncol* 1994;5:533-537.
- ⁴⁶ Guardiola E, Peyrade F, Chaigneau L, et al. Results of a randomised phase II study comparing docetaxel with methotrexate in patients with recurrent head and neck cancer. *Eur J Cancer* 2004;40:2071-2076.
- ⁴⁷ Stewart JS, Cohen EE, Licitra L, et al. Phase III study of gefitinib compared with intravenous methotrexate for recurrent squamous cell carcinoma of the head and neck [corrected]. *J Clin Oncol* 2009;27:1864-1871.
- ⁴⁸ Vermorken JB, Trigo J, Hitt R, et al. Open-label, uncontrolled, multicenter phase II study to evaluate the efficacy and toxicity of cetuximab as a single agent in patients with recurrent and/or metastatic squamous cell carcinoma of the head and neck who failed to respond to platinum-based therapy. *J Clin Oncol* 2007;25:2171-2177.
- ⁴⁹ Martinez-Trufero J, Isla D, Adansa JC, et al. Phase II study of capecitabine as palliative treatment for patients with recurrent and metastatic squamous head and neck cancer after previous platinum-based treatment. *Br J Cancer* 2010;102:1687-1691.
- ⁵⁰ Machiels JP, Haddad RI, Fayette J, et al. Afatinib versus methotrexate as second-line treatment in patients with recurrent or metastatic squamous-cell carcinoma of the head and neck progressing on or after platinum-based therapy (LUX-Head & Neck 1): an open-label, randomised phase 3 trial. *Lancet Oncol* 2015;16:583-594.
- ⁵¹ Sacco AG, Chen R, Worden FP, et al. Pembrolizumab plus cetuximab in patients with recurrent or metastatic head and neck squamous cell carcinoma: an open-label, multi-arm, non-randomised, multicentre, phase 2 trial. *Lancet Oncol*. 2021 Jun;22(6):883-892.
- ⁵² Marabelle A, Le DT, Ascierio PA, et al. Efficacy of pembrolizumab in patients with noncolorectal high microsatellite instability/mismatch repair-deficient cancer: results from the phase II KEYNOTE-158 study. *J Clin Oncol* 2020;38:1-10.

Note: This is the NCCN Guidelines: Poland Edition. For definitions, see page DEF-1.**Note:** All recommendations are category 2A unless otherwise indicated.**Clinical Trials:** NCCN believes that the best management of any patient with cancer is in a clinical trial. Participation in clinical trials is especially encouraged.



**PRINCIPLES OF NUTRITION: MANAGEMENT AND SUPPORTIVE CARE¹⁻³**

Most head and neck cancer patients lose weight and are nutritionally compromised as a result of their disease, health behaviors, and treatment-related toxicities. Nutritional management is very important in head and neck cancer patients to improve outcomes and to minimize significant temporary or permanent treatment-related complications (eg, severe weight loss). A registered dietitian and a speech language/swallowing therapist should be part of the multidisciplinary team for treating patients with head and neck cancer throughout the continuum of care.

Assessment and Management

- **Nutrition**
 - ▶ **Close monitoring of nutritional status is recommended in patients who have: 1) significant weight loss (5% weight loss over prior 1 month, or 10% weight loss over 6 months); and/or 2) difficulty swallowing because of pain or tumor involvement prior to treatment. All patients should be evaluated for nutritional risks and should receive nutrition counseling by a registered dietitian and/or indicated treatment with various nutrition interventions, such as feeding tubes (eg, nasogastric [NG] tubes, percutaneous endoscopic gastrostomy [PEG] tubes) or intravenous nutrition support (but only if enteral support is not feasible).**
 - ▶ **Pre- and post-treatment functional evaluation including nutritional status should be undertaken using subjective and objective assessment tools. All patients should receive dietary counseling with the initiation of treatment, especially with radiotherapy-based treatments. Regular follow-up with the registered dietitian should continue at least until the patient has achieved a nutritionally stable baseline following treatment. For some patients with chronic nutritional challenges, this follow-up should be ongoing.**
- **Speech and Swallowing**
 - ▶ **A formal speech and swallowing evaluation at baseline is recommended for either:**
 - 1) patients with speech and/or swallowing dysfunction; or
 - 2) patients whose treatment is likely to affect speech and/or swallowing.
 - ▶ **Patients with ongoing abnormal function should be seen regularly by speech-language pathologists. Dysphagia and swallowing function can be measured by clinical swallowing assessments or by videofluoroscopic swallowing studies. Patient evaluations should also include assessment for any changes in speech and communication; changes in taste; and assessment for xerostomia, pain, trismus, lymphedema, and fibrosis (see LYMPH-A in the [NCCN Guidelines for Survivorship](#)). Follow-up with the speech-language pathologist should continue at least until the patient has achieved a stable baseline following treatment. For some patients with chronic speech and swallowing challenges, this follow-up may need to be indefinite.**
- **Pain**
 - ▶ **Assess pain from oral mucositis and prescribe gabapentin,⁴ doxepin,^{5,6} or diphenhydramine/lidocaine/antacid mouthwash⁶ as clinically indicated.**

¹ Ehrsson YT, Langius-Eklöf A, Laurell G. Nutritional surveillance and weight loss in head and neck cancer patients. *Support Care Cancer* 2012;20:757-765.

² Locher JL, Bonner JA, Carroll WR, et al. Prophylactic percutaneous endoscopic gastrostomy tube placement in treatment of head and neck cancer: a comprehensive review and call for evidence-based medicine. *JPEN J Parenter Enteral Nutr* 2011;35:365-374.

³ Langius JA, van Dijk AM, Doornaert P, et al. More than 10% weight loss in head and neck cancer patients during radiotherapy is independently associated with deterioration in quality of life. *Nutr Cancer* 2013;65:76-83.

⁴ Bar Ad V, Weinstein G, Dutta PR, et al. Gabapentin for the treatment of pain syndrome related to radiation-induced mucositis in patients with head and neck cancer treated with concurrent chemoradiotherapy. *Cancer* 2010;116:4206-4213.

⁵ Leenstra JL, Miller RC, Qin R, et al. Doxepin rinse versus placebo in the treatment of acute oral mucositis pain in patients receiving head and neck radiotherapy with or without chemotherapy: a phase III, randomized, double-blind trial (NCCTG-N09C6 [Alliance]). *J Clin Oncol* 2014;32:1571-1577.

⁶ Sio TT, Le-Rademacher JG, Leenstra JL, et al. Effect of doxepin mouthwash or diphenhydramine-lidocaine-antacid mouthwash vs placebo on radiotherapy-related oral mucositis pain: the Alliance A221304 randomized clinical trial. *JAMA* 2019;321:1481-1490.

Note: This is the NCCN Guidelines: Poland Edition. For definitions, see page DEF-1.

Note: All recommendations are category 2A unless otherwise indicated.

Clinical Trials: NCCN believes that the best management of any patient with cancer is in a clinical trial. Participation in clinical trials is especially encouraged.

Continued

NUTR-A
1 OF 2

**PRINCIPLES OF NUTRITION: MANAGEMENT AND SUPPORTIVE CARE¹⁻³****Use of Alternative Routes for Nutrition (NG and PEG tubes)**

- **The panel does not recommend prophylactic PEG or NG tube placement in patients with very good PS and without significant pretreatment weight loss, significant airway obstruction, or severe dysphagia.**
- **Prophylactic feeding tube placement should be strongly considered for patients with:**
 - ▶ **Severe weight loss prior to treatment, 5% weight loss over prior 1 month, or 10% weight loss over 6 months;**
 - ▶ **Ongoing dehydration or dysphagia, anorexia, or pain interfering with the ability to eat/drink adequately;**
 - ▶ **Significant comorbidities that may be aggravated by poor tolerance of dehydration, lack of caloric intake, or difficulty swallowing necessary medications;**
 - ▶ **Severe aspiration; or mild aspiration in elderly patients or in patients who have compromised cardiopulmonary function; or**
 - ▶ **Patients for whom long-term swallowing disorders are likely, including those anticipated to receive large fields of high-dose radiation to the mucosa and adjacent connective tissues. However, consideration of other risk factors for swallowing dysfunction must be taken into account as well.**
- **For those who did not warrant prophylactic PEG or NG tube placement pre-treatment, caloric intake, treatment related side effects, and change in body weight should be monitored weekly during treatment.⁷ Consider reactive feeding tube placement if two or more of the following criteria apply:**
 - ▶ **Inadequate food intake (60% of estimated energy expenditure) anticipated for more than 10 days.⁸**
 - ▶ **Consider weight loss of 5% or more in 1 month**
 - ▶ **Severe mucositis, odynophagia, dysphagia (grade 3+), or aspiration**
 - ▶ **Consider age >60 years⁹**
- **To maintain swallowing function during and following treatment (eg, radiation), patients who may have feeding tube placement should be encouraged to intake orally if they can swallow without aspiration or any other compromises. Alterations in swallowing function can occur long after treatment (especially after radiation-based treatment) and should be monitored for the lifetime of the patient.**

¹ Ehrsson YT, Langius-Eklöf A, Laurell G. Nutritional surveillance and weight loss in head and neck cancer patients. *Support Care Cancer* 2012;20:757-765.

² Locher JL, Bonner JA, Carroll WR, et al. Prophylactic percutaneous endoscopic gastrostomy tube placement in treatment of head and neck cancer: a comprehensive review and call for evidence-based medicine. *JPEN J Parenter Enteral Nutr* 2011;35:365-374.

³ Langius JA, van Dijk AM, Doornaert P, et al. More than 10% weight loss in head and neck cancer patients during radiotherapy is independently associated with deterioration in quality of life. *Nutr Cancer* 2013;65:76-83.

⁷ Bossola M. Nutritional intervention in head and neck cancer patients undergoing chemoradiotherapy: A narrative review. *Nutrients* 2015;7:265-276.

⁸ Talwar B, Donnelly R, Skelly R, et al. Nutritional management in the head and neck cancer: United Kingdom National Multidisciplinary Guidelines. *J Laryngol Otol* 2016;130:s32-s40.

⁹ Sachdev S, Refaat T, Bacchus ID, et al. Age most significant predictor of requiring enteral feeding in head-and-neck cancer patients. *Radiat Oncol* 2015;10:93.

Note: This is the NCCN Guidelines: Poland Edition. For definitions, see page DEF-1.

Note: All recommendations are category 2A unless otherwise indicated.

Clinical Trials: NCCN believes that the best management of any patient with cancer is in a clinical trial. Participation in clinical trials is especially encouraged.



**PRINCIPLES OF ORAL/DENTAL EVALUATION AND MANAGEMENT^{1,2}**

RT to the head and neck causes xerostomia and salivary gland dysfunction, which dramatically increases the risk of dental caries and its sequelae, including dentoalveolar infection and osteoradionecrosis. RT also affects the dental hard tissues, which increases their susceptibility to demineralization³ within the presence of xerostomia, microbial changes following RT, and changes to a more cariogenic diet. IMRT and salivary gland-sparing techniques are associated with dose-dependent recovery of salivary function over time⁴ and with reduced risk for dental caries long term for some patients.⁵ Radiation-related caries and other dental hard tissue changes can appear within the first 3 months following RT.^{6,7}

Goals of Pre-RT Oral/Dental Evaluation:

1. Patient education, both oral and written, regarding oral and dental complications of RT and need for compliance with preventive protocols.

• **Effect on salivary glands**▶ **Dry mouth strategies**

- ◊ Increased hydration
- ◊ Minimize ingestion of caffeinated products and alcohol
- ◊ Salivary substitutes (eg, gels containing lysozyme, lactoferrin, peroxidase, and supersaturated calcium phosphate solutions)⁸
- ◊ Alcohol-free mouthwash (stabilized 0.1% chlorine dioxide oral rinse preferred)
- ◊ Salivary stimulation
 - Gustatory stimulants (eg, xylitol chewing gum, sorbitol/malic acid lozenges, xylitol lozenges)
 - Cholinergic agonists (eg, pilocarpine, cevimeline)^{9,10}

▶ **Dental caries prevention**

- ◊ Diet counseling
- ◊ Meticulous oral hygiene
 - Brushing teeth twice daily
 - Floss or interdental cleaner daily
 - Alcohol-free mouthwash twice daily

- ◊ High potency topical fluoride – continue long term after therapy
 - Daily 1.1% NaF gel or SNF₂ gel, brush on or in custom dental trays; or
 - Daily 1.1% NaF dentifrice; or
 - Fluoride varnish application, three times per year; or
 - Calcium phosphate artificial saliva rinse
- ◊ Regular frequent dental evaluations to detect dental disease
- ◊ Candidiasis prevention and control
 - Topical therapy (anti-fungal lozenges^a or suspensions)
 - Systemic antifungal therapy if refractory to topicals (consider infectious disease consult)

• **Effect on bone in irradiated field**

- ▶ **Need for pre-RT dental evaluation and determine need for dental extractions^{5,11,12}**
 - ◊ If yes, should be completed at least 2 weeks prior to start of RT
 - ◊ Long-term prognosis of teeth and patient motivation should be considered
 - ◊ Need to contact oncology team if any future extractions or surgery in irradiated field
- **Effect on masticatory muscles – potential for trismus^{6,7}**
 - ▶ **Maintain range of motion**
 - ◊ Tongue blades and gentle stretching
 - ◊ Custom mouth-opening devices for rehabilitation of trismus and jaw motion

^a For long-term use of anti-fungal lozenges, sugar-free lozenges are recommended for dental caries prevention.

Note: This is the NCCN Guidelines: Poland Edition. For definitions, see page DEF-1.

Note: All recommendations are category 2A unless otherwise indicated.

Clinical Trials: NCCN believes that the best management of any patient with cancer is in a clinical trial. Participation in clinical trials is especially encouraged.

[Continued](#)

DENT-A
1 OF 3





PRINCIPLES OF ORAL/DENTAL EVALUATION AND MANAGEMENT^{1,2}

Goals of Pre-RT Oral/Dental Evaluation—(continued):

2. Examination and assessment of patient with treatment plan⁴

- Complete oral and head and neck examination, including radiographs of all teeth
- Risk assessment for caries and periodontal disease
 - ▶ Existing periodontal and dental conditions
 - ▶ Radiographic evidence of periapical pathology
 - ▶ Oral hygiene
 - ▶ Past dental history
 - ▶ Patient motivation and compliance
- Treatment plan
 - ▶ Eliminate potential sources of infection
 - ▶ Perform extractions at least 2 weeks before start of RT
 - ▶ Treat active dental caries, periodontal disease
 - ▶ Use silicone guards to minimize radiation backscatter, if patients have metal restorations
 - ▶ Prescribe potent topical fluoride for daily use. Duration of use to be determined by periodic caries risk assessment over time
 - ▶ Schedule return visit for re-evaluation and reinforcement of preventive protocol for 6–12 weeks after completion of RT
 - ▶ Evaluate for oral candidiasis and treat appropriately with antifungal agents

Goals of Oral/Dental Management During Cancer Therapy:

1. Manage xerostomia
2. Prevent trismus of masticatory muscles
3. Evaluate for oral candidiasis and treat as clinically indicated

Goals of Oral/Dental Management Post-Treatment:¹³

1. Manage xerostomia
2. Prevent and minimize trismus
3. Prevent and treat dental caries
4. Prevent and manage post-radiation osteonecrosis
 - ▶ See Special Section on the MASCC/ISOO Clinical Practice Guidelines for the Management of Mucositis - 2019 Update¹⁴
 - ▶ Stabilized 0.1% chlorine dioxide oral rinse¹⁵
5. Prevent and manage oral candidiasis
6. Consultation with treating radiation oncologist is recommended before considering implants or extraction.

Dental recall visit interval based on risk, at least once every 6 months, or more frequently for those with xerostomia, or for those with new caries or lesions following radiotherapy.

Note: This is the NCCN Guidelines: Poland Edition. For definitions, see page DEF-1.

Note: All recommendations are category 2A unless otherwise indicated.

Clinical Trials: NCCN believes that the best management of any patient with cancer is in a clinical trial. Participation in clinical trials is especially encouraged.

[Continued](#)

DENT-A
2 OF 3



**PRINCIPLES OF ORAL/DENTAL EVALUATION AND MANAGEMENT**
REFERENCES

- ¹ Epstein JB, Barasch A. Oral and dental health in head and neck cancer patients. *Cancer Treat Res* 2018;174:43-57.
- ² Sroussi HY, Epstein JB, Bensadoun RJ, et al. Common oral complications of head and neck cancer radiation therapy: mucositis, infections, saliva change, fibrosis, sensory dysfunctions, dental caries, periodontal disease, and osteoradionecrosis. *Cancer Med* 2017;6:2918-2931.
- ³ Walker MP, Wichman B, Cheng AL, et al. Impact of radiotherapy dose on dentition breakdown in head and neck cancer patients. *Pract Radiat Oncol* 2011;1:142-148.
- ⁴ Little M, Schipper M, Feng FY, et al. Reducing xerostomia after chemo-IMRT for head-and-neck cancer: beyond sparing the parotid glands. *Int J Radiat Oncol Biol Phys* 2012; 83:1007-1014.
- ⁵ Studer G, Glanzmann C, Studer SP, et al. Risk-adapted dental care prior to intensity-modulated radiotherapy (IMRT). *Schweiz Monatsschr Zahnmed* 2011;121:216-229.
- ⁶ Murdoch-Kinch CA, Zwetchkenbaum S. Dental management of the head and neck cancer patient treated with radiation therapy. *J Mich Dent Assoc* 2011;93:28-37.
- ⁷ Epstein JB, Thariat J, Bensadoun RJ, et al. Oral complications of cancer and cancer therapy: from cancer treatment to survivorship. *CA Cancer J Clin* 2012;62:400-422.
- ⁸ Singh ML, Papas AS. Long-term clinical observation of dental caries in salivary hypofunction patients using a supersaturated calcium-phosphate remineralizing rinse. *J Clin Dent*. 2009;20:87-92.
- ⁹ Gorsky M, Epstein JB, Parry J, et al. The efficacy of pilocarpine and bethanechol upon saliva production in cancer patients with hyposalivation following radiation therapy. *Oral Surg Oral Med Oral Pathol Oral Radiol Endod* 2004;97:190-195.
- ¹⁰ Jensen SB, Pedersen AM, Vissink A, et al. A systematic review of salivary gland hypofunction and xerostomia induced by cancer therapies: management strategies and economic impact. *Support Care Cancer* 2010;18:1061-1079.
- ¹¹ Gomez DR, Estilo CL, Wolden SL, et al. Correlation of osteoradionecrosis and dental events with dosimetric parameters in intensity-modulated radiation therapy for head-and-neck cancer. *Int J Radiat Oncol Biol Phys* 2011;81:e207-e213.
- ¹² Lee IJ, Koom WS, Lee CG, et al. Risk factors and dose-effect relationship for mandibular osteoradionecrosis in oral and oropharyngeal cancer patients. *Int J Radiat Oncol Biol Phys* 2009;75:1084-1091.
- ¹³ Lalla RV, Treister N, Sollecito T, et al. Oral complications at 6 months after radiation therapy for head and neck cancer. *Oral Dis* 2017;23:1134-1143.
- ¹⁴ Elad S, Cheng KKF, Lalla RV, et al; for the Mucositis Guidelines Leadership Group of the Multinational Association of Supportive Care in Cancer and International Society of Oral Oncology (MASCC/ISOO). MASCC/ISOO clinical practice guidelines for the management of mucositis secondary to cancer therapy. *Cancer* 2020;126:4423-4431.
- ¹⁵ Myneni Venkatasatya SR, Wang HH, Alluri S, Ciancio SG. Phosphate buffer-stabilized 0.1% chlorine dioxide oral rinse for managing medication-related osteonecrosis of the jaw. *Am J Dent* 2017;30:350-352.

Note: This is the NCCN Guidelines: Poland Edition. For definitions, see page DEF-1.

Note: All recommendations are category 2A unless otherwise indicated.

Clinical Trials: NCCN believes that the best management of any patient with cancer is in a clinical trial. Participation in clinical trials is especially encouraged.



**Table 1****American Joint Committee on Cancer (AJCC)****TNM Staging Classification for the Oral Cavity (including mucosa of lip) (8th ed., 2017)**

(Nonepithelial tumors such as those of lymphoid tissue, soft tissue, bone, and cartilage, mucosal melanoma, and cutaneous squamous cell carcinoma of the vermilion lip are not included)

Primary Tumor (T)		Regional Lymph Nodes (N)	
TX	Primary tumor cannot be assessed	Clinical N (cN)	
Tis	Carcinoma <i>in situ</i>	NX	Regional lymph nodes cannot be assessed
T1	Tumor ≤2 cm with depth of invasion (DOI)* ≤5 mm	N0	No regional lymph node metastasis
T2	Tumor ≤2 cm, with DOI* >5 mm and ≤10 mm or tumor >2 cm and ≤4 cm, with DOI* ≤10 mm	N1	Metastasis in a single ipsilateral lymph node, 3 cm or smaller in greatest dimension ENE(-)
T3	Tumor >2 cm and ≤4 cm, with DOI* >10 mm or tumor >4 cm, with DOI* ≤10 mm	N2	Metastasis in a single ipsilateral node larger than 3 cm but not larger than 6 cm in greatest dimension and ENE(-); or metastases in multiple ipsilateral lymph nodes, none larger than 6 cm in greatest dimension and ENE(-); or in bilateral or contralateral lymph nodes, none larger than 6 cm in greatest dimension, and ENE(-)
T4	Moderately advanced or very advanced local disease	N2a	Metastasis in a single ipsilateral lymph node larger than 3 cm but not larger than 6 cm in greatest dimension, and ENE(-)
T4a	Moderately advanced local disease Tumor >4 cm, with DOI* >10 mm or tumor invades adjacent structures only (eg, through cortical bone of the mandible or maxilla, or involves the maxillary sinus or skin of the face) Note: Superficial erosion of bone/tooth socket (alone) by a gingival primary is not sufficient to classify a tumor as T4.	N2b	Metastases in multiple ipsilateral lymph nodes, none larger than 6 cm in greatest dimension, and ENE(-)
T4b	Very advanced local disease Tumor invades masticator space, pterygoid plates, or skull base and/or encases the internal carotid artery	N2c	Metastases in bilateral or contralateral lymph nodes, none larger than 6 cm in greatest dimension, and ENE(-)
		N3	Metastasis in a lymph node larger than 6 cm in greatest dimension and ENE(-); or metastasis in any node(s) and clinically overt ENE(+)
		N3a	Metastasis in a lymph node larger than 6 cm in greatest dimension and ENE(-)
		N3b	Metastasis in any node(s) and clinically overt ENE(+)

*DOI is depth of invasion and *not* tumor thickness.

Note: A designation of “U” or “L” may be used for any N category to indicate metastasis above the lower border of the cricoid (U) or below the lower border of the cricoid (L). Similarly, clinical and pathological ENE should be recorded as ENE(-) or ENE(+).

[Continued](#)

Used with permission of the American College of Surgeons, Chicago, Illinois. The original source for this information is the AJCC Cancer Staging Manual, Eighth Edition (2017) published by Springer International Publishing. (For complete information and data supporting the staging tables, visit www.springer.com.)





Table 1 — Continued

American Joint Committee on Cancer (AJCC)

TNM Staging Classification for the Oral Cavity (including mucosa of lip) (8th ed., 2017)

(Nonepithelial tumors such as those of lymphoid tissue, soft tissue, bone, and cartilage, mucosal melanoma, and cutaneous squamous cell carcinoma of the vermilion lip are not included)

Regional Lymph Nodes (N)

Pathological N (pN)

NX	Regional lymph nodes cannot be assessed
N0	No regional lymph node metastasis
N1	Metastasis in a single ipsilateral lymph node, 3 cm or smaller in greatest dimension and ENE(–)
N2	Metastasis in a single ipsilateral lymph node, 3 cm or smaller in greatest dimension and ENE(+); or larger than 3 cm but not larger than 6 cm in greatest dimension and ENE(–); or metastases in multiple ipsilateral lymph nodes, none larger than 6 cm in greatest dimension and ENE(–); or in bilateral or contralateral lymph node(s), none larger than 6 cm in greatest dimension, ENE(–)
N2a	Metastasis in single ipsilateral node 3 cm or smaller in greatest dimension, and ENE(+); or a single ipsilateral node larger than 3 cm but not larger than 6 cm in greatest dimension and ENE(–)
N2b	Metastases in multiple ipsilateral node(s), none larger than 6 cm in greatest dimension and ENE(–)
N2c	Metastases in bilateral or contralateral lymph node(s), none larger than 6 cm in greatest dimension, and ENE(–)
N3	Metastasis in a lymph node larger than 6 cm in greatest dimension and ENE(–); or metastasis in a single ipsilateral node larger than 3 cm in greatest dimension and ENE(+); or multiple ipsilateral, contralateral or bilateral nodes any with ENE(+); or a single contralateral node of any size and ENE (+)
N3a	Metastasis in a lymph node larger than 6 cm in greatest dimension and ENE(–)
N3b	Metastasis in a single ipsilateral node larger than 3 cm in greatest dimension and ENE(+); or multiple ipsilateral, contralateral or bilateral nodes any with ENE(+); or a single contralateral node of any size and ENE (+)

Note: A designation of “U” or “L” may be used for any N category to indicate metastasis above the lower border of the cricoid (U) or below the lower border of the cricoid (L).

Similarly, clinical and pathological ENE should be recorded as ENE(–) or ENE(+).

Distant Metastasis (M)

M0	No distant metastasis
M1	Distant metastasis

Histologic Grade (G)

GX	Cannot be assessed
G1	Well differentiated
G2	Moderately differentiated
G3	Poorly differentiated

Prognostic Stage Groups

Stage 0	Tis	N0	M0
Stage I	T1	N0	M0
Stage II	T2	N0	M0
Stage III	T1,T2	N1	M0
	T3	N0,N1	M0
Stage IVA	T1	N2	M0
	T2	N2	M0
	T3	N2	M0
	T4a	N0,N1,N2	M0
Stage IVB	Any T	N3	M0
	T4b	Any N	M0
Stage IVC	Any T	Any N	M1

[Continued](#)

Used with permission of the American College of Surgeons, Chicago, Illinois. The original source for this information is the AJCC Cancer Staging Manual, Eighth Edition (2017) published by Springer International Publishing. (For complete information and data supporting the staging tables, visit www.springer.com.)

Table 2
American Joint Committee on Cancer (AJCC)
TNM Staging System for the Nasopharynx (8th ed., 2017)

(The following types of cancer are not included: Mucosal melanoma, lymphoma, sarcoma of the soft tissue, bone and cartilage.)

Primary Tumor (T)

- TX** Primary tumor cannot be assessed
- T0** No tumor identified, but EBV-positive cervical node(s) involvement
- Tis** Carcinoma *in situ*
- T1** Tumor confined to nasopharynx, or extension to oropharynx and/or nasal cavity without parapharyngeal involvement
- T2** Tumor with extension to parapharyngeal space, and/or adjacent soft tissue involvement (medial pterygoid, lateral pterygoid, prevertebral muscles)
- T3** Tumor with infiltration of bony structures at skull base, cervical vertebra, pterygoid structures, and/or paranasal sinuses
- T4** Tumor with intracranial extension, involvement of cranial nerves, hypopharynx, orbit, parotid gland, and/ or extensive soft tissue infiltration beyond the lateral surface of the lateral pterygoid muscle

Regional Lymph Nodes (N)

- NX** Regional lymph nodes cannot be assessed
- N0** No regional lymph node metastasis
- N1** Unilateral metastasis in cervical lymph node(s) and/or unilateral or bilateral metastasis in retropharyngeal lymph node(s), 6 cm or smaller in greatest dimension, above the caudal border of cricoid cartilage
- N2** Bilateral metastasis in cervical lymph node(s), 6 cm or smaller in greatest dimension, above the caudal border of cricoid cartilage
- N3** Unilateral or bilateral metastasis in cervical lymph node(s), larger than 6 cm in greatest dimension, and/or extension below the caudal border of cricoid cartilage

Distant Metastasis (M)

- M0** No distant metastasis
- M1** Distant metastasis

Histologic Grade (G)

A grading system is not used for NPCs.

Anatomic Stage/Prognostic Groups

Stage 0	Tis	N0	M0
Stage I	T1	N0	M0
Stage II	T0,T1	N1	M0
	T2	N0,N1	M0
Stage III	T0,T1,T2	N2	M0
	T3	N0,N1,N2	M0
Stage IVA	T4	N0,N1,N2	M0
	Any T	N3	M0
Stage IVB	Any T	Any N	M1

[Continued](#)

Used with permission of the American College of Surgeons, Chicago, Illinois. The original source for this information is the AJCC Cancer Staging Manual, Eighth Edition (2017) published by Springer International Publishing. (For complete information and data supporting the staging tables, visit www.springer.com.)





Table 3
American Joint Committee on Cancer (AJCC)
TNM Staging System for the Oropharynx (p16-) and Hypopharynx (8th ed., 2017)
(Not included: P16-positive (p16+) oropharyngeal cancers and nasopharyngeal cancer)

Oropharynx (p16-)

TX	Primary tumor cannot be assessed
Tis	Carcinoma <i>in situ</i>
T1	Tumor 2 cm or smaller in greatest dimension
T2	Tumor larger than 2 cm but not larger than 4 cm in greatest dimension
T3	Tumor larger than 4 cm in greatest dimension or extension to lingual surface of epiglottis
T4	Moderately advanced or very advanced local disease
T4a	Moderately advanced local disease Tumor invades the larynx, extrinsic muscle of tongue, medial pterygoid, hard palate, or mandible*
T4b	Very advanced local disease Tumor invades lateral pterygoid muscle, pterygoid plates, lateral nasopharynx, or skull base or encases carotid artery

*Note: Mucosal extension to lingual surface of epiglottis from primary tumors of the base of the tongue and vallecula does not constitute invasion of the larynx.

Hypopharynx

TX	Primary tumor cannot be assessed
Tis	Carcinoma <i>in situ</i>
T1	Tumor limited to one subsite of hypopharynx and/or 2 cm or smaller in greatest dimension
T2	Tumor invades more than one subsite of hypopharynx or an adjacent site, or measures larger than 2 cm but not larger than 4 cm in greatest dimension without fixation of hemilarynx
T3	Tumor larger than 4 cm in greatest dimension or with fixation of hemilarynx or extension to esophageal mucosa
T4	Moderately advanced or very advanced local disease
T4a	Moderately advanced local disease Tumor invades thyroid/cricoid cartilage, hyoid bone, thyroid gland, esophageal muscle or central compartment soft tissue*
T4b	Very advanced local disease Tumor invades prevertebral fascia, encases carotid artery, or involves mediastinal structures

*Note: Central compartment soft tissue includes prelaryngeal strap muscles and subcutaneous fat.

[Continued](#)

Used with permission of the American College of Surgeons, Chicago, Illinois. The original source for this information is the AJCC Cancer Staging Manual, Eighth Edition (2017) published by Springer International Publishing. (For complete information and data supporting the staging tables, visit www.springer.com.)

**Table 3 — Continued****American Joint Committee on Cancer (AJCC)****TNM Staging System for the Oropharynx (p16-) and Hypopharynx (8th ed., 2017)**

(Not included: P16-positive (p16+) oropharyngeal cancers and nasopharyngeal cancer)

Regional Lymph Nodes (N)**Clinical N (cN) - Oropharynx (p16-) and Hypopharynx**

NX	Regional lymph nodes cannot be assessed
N0	No regional lymph node metastasis
N1	Metastasis in a single ipsilateral lymph node, 3 cm or smaller in greatest dimension and ENE(-)
N2	Metastasis in a single ipsilateral node larger than 3 cm but not larger than 6 cm in greatest dimension and ENE(-); <i>or</i> metastases in multiple ipsilateral lymph nodes, none larger than 6 cm in greatest dimension and ENE(-); <i>or</i> in bilateral or contralateral lymph nodes, none larger than 6 cm in greatest dimension and ENE(-)
N2a	Metastasis in a single ipsilateral node larger than 3 cm but not larger than 6 cm in greatest dimension and ENE(-)
N2b	Metastases in multiple ipsilateral nodes, none larger than 6 cm in greatest dimension and ENE(-)
N2c	Metastases in bilateral or contralateral lymph nodes, none larger than 6 cm in greatest dimension and ENE(-)
N3	Metastasis in a lymph node larger than 6 cm in greatest dimension and ENE(-); <i>or</i> metastasis in any node(s) and clinically overt ENE(+)
N3a	Metastasis in a lymph node larger than 6 cm in greatest dimension and ENE(-)
N3b	Metastasis in any node(s) and clinically overt ENE(+)

Note: A designation of “U” or “L” may be used for any N category to indicate metastasis above the lower border of the cricoid (U) or below the lower border of the cricoid (L).

Similarly, clinical and pathological ENE should be recorded as ENE(-) or ENE(+).

[Continued](#)

Used with permission of the American College of Surgeons, Chicago, Illinois. The original source for this information is the AJCC Cancer Staging Manual, Eighth Edition (2017) published by Springer International Publishing. (For complete information and data supporting the staging tables, visit www.springer.com.)



**Table 3 — Continued****American Joint Committee on Cancer (AJCC)****TNM Staging System for the Oropharynx (p16-) and Hypopharynx (8th ed., 2017)**

(Not included: P16-positive (p16+) oropharyngeal cancers and nasopharyngeal cancer)

Regional Lymph Nodes (N):**Pathological N (pN) - Oropharynx (p16-) and Hypopharynx**

NX	Regional lymph nodes cannot be assessed
N0	No regional lymph node metastasis
N1	Metastasis in a single ipsilateral lymph node, 3 cm or smaller in greatest dimension and ENE(-)
N2	Metastasis in a single ipsilateral lymph node, 3 cm or smaller in greatest dimension and ENE(+); or larger than 3 cm but not larger than 6 cm in greatest dimension and ENE(-); or metastases in multiple ipsilateral lymph nodes, none larger than 6 cm in greatest dimension and ENE(-); or in bilateral or contralateral lymph node(s), none larger than 6 cm in greatest dimension and ENE(-)
N2a	Metastasis in single ipsilateral node 3 cm or smaller in greatest dimension and ENE(+); or a single ipsilateral node larger than 3 cm but not larger than 6 cm in greatest dimension and ENE(-)
N2b	Metastases in multiple ipsilateral nodes, none larger than 6 cm in greatest dimension and ENE(-)
N2c	Metastases in bilateral or contralateral lymph node(s), none larger than 6 cm in greatest dimension and ENE(-)
N3	Metastasis in a lymph node larger than 6 cm in greatest dimension and ENE(-); or in a single ipsilateral node larger than 3 cm in greatest dimension and ENE(+); or multiple ipsilateral, contralateral or bilateral nodes, any with ENE(+); or a single contralateral node of any size and ENE(+)
N3a	Metastasis in a lymph node larger than 6 cm in greatest dimension and ENE(-)
N3b	Metastasis in a single ipsilateral node larger than 3 cm in greatest dimension and ENE(+); or multiple ipsilateral, contralateral or bilateral nodes, any with ENE(+); or a single contralateral node of any size and ENE(+)

Note: A designation of “U” or “L” may be used for any N category to indicate metastasis above the lower border of the cricoid (U) or below the lower border of the cricoid (L). Similarly, clinical and pathological ENE should be recorded as ENE(-) or ENE(+).

Distant Metastasis (M)

M0	No distant metastasis
M1	Distant metastasis

Histologic Grade (G)

GX	Grade cannot be assessed
G1	Well differentiated
G2	Moderately differentiated
G3	Poorly differentiated
G4	Undifferentiated

Prognostic Stage Groups

Stage 0	Tis	N0	M0
Stage I	T1	N0	M0
Stage II	T2	N0	M0
Stage III	T3	N0	M0
	T1	N1	M0
	T2	N1	M0
	T3	N1	M0
Stage IVA	T1	N2	M0
	T2	N2	M0
	T3	N2	M0
	T4a	N0,N1,N2	M0
Stage IVB	T4b	Any N	M0
	Any T	N3	M0
Stage IVC	Any T	Any N	M1

[Continued](#)

Used with permission of the American College of Surgeons, Chicago, Illinois. The original source for this information is the AJCC Cancer Staging Manual, Eighth Edition (2017) published by Springer International Publishing. (For complete information and data supporting the staging tables, visit www.springer.com.)





Table 4
American Joint Committee on Cancer (AJCC)
TNM Staging System for HPV-Mediated (p16+) Oropharyngeal Cancer (8th ed., 2017)
(Not including: P16-negative (p16-) cancers of the oropharynx)

Primary Tumor (T)

- T0** No primary identified
- T1** Tumor 2 cm or smaller in greatest dimension
- T2** Tumor larger than 2 cm but not larger than 4 cm in greatest dimension
- T3** Tumor larger than 4 cm in greatest dimension or extension to lingual surface of epiglottis
- T4** Moderately advanced local disease
Tumor invades the larynx, extrinsic muscle of tongue, medial pterygoid, hard palate, or mandible or beyond*

Mucosal extension to lingual surface of epiglottis from primary tumors of the base of the tongue and vallecula does not constitute invasion of the larynx.

Regional Lymph Nodes (N)**Clinical N (cN)**

- NX** Regional lymph nodes cannot be assessed
- N0** No regional lymph node metastasis
- N1** One or more ipsilateral lymph nodes, none larger than 6 cm
- N2** Contralateral or bilateral lymph nodes, none larger than 6 cm
- N3** Lymph node(s) larger than 6 cm

Pathological N (pN)

- NX** Regional lymph nodes cannot be assessed
- pN0** No regional lymph node metastasis
- pN1** Metastasis in 4 or fewer lymph nodes
- pN2** Metastasis in more than 4 lymph nodes

Distant Metastasis (M)

- M0** No distant metastasis
- M1** Distant metastasis

Histologic Grade (G)

No grading system exists for HPV-mediated oropharyngeal tumors

Prognostic Stage Groups**Clinical**

Stage I	T0,T1,T2	N0,N1	M0
Stage II	T0,T1,T2 T3	N2 N0,N1,N2	M0 M0
Stage III	T0,T1,T2,T3 T4	N3 N0,N1,N2,N3	M0 M0
Stage IV	Any T	Any N	M1

Pathological

Stage I	T0,T1,T2	N0,N1	M0
Stage II	T0,T1,T2 T3,T4	N2 N0,N1	M0 M0
Stage III	T3,T4	N2	M0
Stage IV	Any T	Any N	M1

[Continued](#)

Used with permission of the American College of Surgeons, Chicago, Illinois. The original source for this information is the AJCC Cancer Staging Manual, Eighth Edition (2017) published by Springer International Publishing. (For complete information and data supporting the staging tables, visit www.springer.com.)





Table 5
American Joint Committee on Cancer (AJCC) TNM Staging System for the Larynx (8th ed., 2017)
(Nonepithelial tumors such as those of lymphoid tissue, soft tissue, bone and cartilage, and mucosal melanoma of the lip and oral cavity are not included)

Primary Tumor (T)**TX** Primary tumor cannot be assessed**Tis** Carcinoma *in situ***Supraglottis**

- T1** Tumor limited to one subsite of supraglottis with normal vocal cord mobility
- T2** Tumor invades mucosa of more than one adjacent subsite of supraglottis or glottis or region outside the supraglottis (eg, mucosa of base of tongue, vallecula, medial wall of pyriform sinus) without fixation of the larynx
- T3** Tumor limited to larynx with vocal cord fixation and/or invades any of the following: postcricoid area, preepiglottic space, paraglottic space, and/or inner cortex of thyroid cartilage
- T4** Moderately advanced or very advanced
- T4a** Moderately advanced local disease
Tumor invades through the outer cortex of the thyroid cartilage and/or invades tissues beyond the larynx (eg, trachea, soft tissues of neck including deep extrinsic muscle of the tongue, strap muscles, thyroid, or esophagus)
- T4b** Very advanced local disease
Tumor invades prevertebral space, encases carotid artery, or invades mediastinal structures

Glottis

- T1** Tumor limited to the vocal cord(s) (may involve anterior or posterior commissure) with normal mobility
- T1a** Tumor limited to one vocal cord
- T1b** Tumor involves both vocal cords
- T2** Tumor extends to supraglottis and/or subglottis, and/or with impaired vocal cord mobility
- T3** Tumor limited to the larynx with vocal cord fixation and/or invasion of paraglottic space and/or inner cortex of the thyroid cartilage
- T4** Moderately advanced or very advanced
- T4a** Moderately advanced local disease
Tumor invades through the outer cortex of the thyroid cartilage and/or invades tissues beyond the larynx (eg, trachea, cricoid cartilage, soft tissues of neck including deep extrinsic muscle of the tongue, strap muscles, thyroid, or esophagus)
- T4b** Very advanced local disease
Tumor invades prevertebral space, encases carotid artery, or invades mediastinal structures

Subglottis

- T1** Tumor limited to the subglottis
- T2** Tumor extends to vocal cord(s) with normal or impaired mobility
- T3** Tumor limited to larynx with vocal cord fixation and/or inner cortex of the thyroid cartilage
- T4** Moderately advanced or very advanced
- T4a** Moderately advanced local disease
Tumor invades cricoid or thyroid cartilage and/or invades tissues beyond the larynx (eg, trachea, soft tissues of neck including deep extrinsic muscles of the tongue, strap muscles, thyroid, or esophagus)
- T4b** Very advanced local disease
Tumor invades prevertebral space, encases carotid artery, or invades mediastinal structures

[Continued](#)

Used with permission of the American College of Surgeons, Chicago, Illinois. The original source for this information is the AJCC Cancer Staging Manual, Eighth Edition (2017) published by Springer International Publishing. (For complete information and data supporting the staging tables, visit www.springer.com.)



**Table 5 — Continued****American Joint Committee on Cancer (AJCC)****TNM Staging System for the Larynx (8th ed., 2017)**

(Nonepithelial tumors such as those of lymphoid tissue, soft tissue, bone, and cartilage are not included)

Regional Lymph Nodes (N)**Clinical N (cN)**

- NX** Regional lymph nodes cannot be assessed
- N0** No regional lymph node metastasis
- N1** Metastasis in a single ipsilateral lymph node, 3 cm or smaller in greatest dimension ENE(–)
- N2** Metastasis in a single ipsilateral node, larger than 3 cm but not larger than 6 cm in greatest dimension and ENE(–);
or metastases in multiple ipsilateral lymph nodes, none larger than 6 cm in greatest dimension and ENE(–);
or metastasis in bilateral or contralateral lymph nodes, none larger than 6 cm in greatest dimension and ENE(–)
- N2a** Metastasis in a single ipsilateral lymph node, larger than 3 cm but not larger than 6 cm in greatest dimension and ENE(–)
- N2b** Metastases in multiple ipsilateral lymph nodes, none larger than 6 cm in greatest dimension and ENE(–)
- N2c** Metastases in bilateral or contralateral lymph nodes, none larger than 6 cm in greatest dimension and ENE(–)
- N3** Metastasis in a lymph node, larger than 6 cm in greatest dimension and ENE(–);
or metastasis in any lymph node(s) with clinically overt ENE(+)
- N3a** Metastasis in a lymph node, larger than 6 cm in greatest dimension and ENE(–)
- N3b** Metastasis in any lymph node(s) with clinically overt ENE(+)

Note: A designation of “U” or “L” may be used for any N category to indicate metastasis above the lower border of the cricoid (U) or below the lower border of the cricoid (L).

Similarly, clinical and pathological ENE should be recorded as ENE(–) or ENE(+).

[Continued](#)

Used with permission of the American College of Surgeons, Chicago, Illinois. The original source for this information is the AJCC Cancer Staging Manual, Eighth Edition (2017) published by Springer International Publishing. (For complete information and data supporting the staging tables, visit www.springer.com.)



**Table 5 — Continued****American Joint Committee on Cancer (AJCC)
TNM Staging System for the Larynx (8th ed., 2017)**

(Nonepithelial tumors such as those of lymphoid tissue, soft tissue, bone, and cartilage are not included)

Pathological N (pN)

- NX** Regional lymph nodes cannot be assessed
- N0** No regional lymph node metastasis
- N1** Metastasis in a single ipsilateral lymph node, 3 cm or smaller in greatest dimension ENE(-)
- N2** Metastasis in a single ipsilateral lymph node, 3 cm or smaller in greatest dimension and ENE(+); or larger than 3 cm but not larger than 6 cm in greatest dimension and ENE(-); or metastases in multiple ipsilateral lymph nodes, none larger than 6 cm in greatest dimension and ENE(-); or in bilateral or contralateral lymph node(s), none larger than 6 cm in greatest dimension and ENE(-)
- N2a Metastasis in a single ipsilateral node, 3 cm or smaller in greatest dimension and ENE(+); or metastasis in a single ipsilateral node, larger than 3 cm but not larger than 6 cm in greatest dimension and ENE(-)
- N2b Metastases in multiple ipsilateral nodes, none larger than 6 cm in greatest dimension and ENE(-)
- N2c Metastases in bilateral or contralateral lymph node(s), none larger than 6 cm in greatest dimension and ENE(-)
- N3** Metastasis in a lymph node, larger than 6 cm in greatest dimension and ENE(-); or metastasis in a single ipsilateral node, larger than 3 cm in greatest dimension and ENE(+); or multiple ipsilateral, contralateral, or bilateral lymph nodes and any with ENE(+); or a single contralateral node of any size and ENE(+)
- N3a Metastasis in a lymph node, larger than 6 cm in greatest dimension and ENE(-)
- N3b Metastasis in a single ipsilateral node, larger than 3 cm in greatest dimension and ENE(+); or multiple ipsilateral, contralateral, or bilateral lymph nodes any with ENE(+); or a single contralateral node of any size and ENE(+)

*Note: A designation of “U” or “L” may be used for any N category to indicate metastasis above the lower border of the cricoid (U) or below the lower border of the cricoid (L).
Similarly, clinical and pathological ENE should be recorded as ENE(-) or ENE(+).

Distant Metastasis (M)

- M0** No distant metastasis
- M1** Distant metastasis

Histologic Grade (G)

- GX** Grade cannot be assessed
- G1** Well differentiated
- G2** Moderately differentiated
- G3** Poorly differentiated

Prognostic Stage Groups

Stage 0	Tis	N0	M0
Stage I	T1	N0	M0
Stage II	T2	N0	M0
Stage III	T3	N0	M0
	T1	N1	M0
	T2	N1	M0
Stage IVA	T3	N1	M0
	T1	N2	M0
	T2	N2	M0
Stage IVB	T3	N2	M0
	T4a	N0,N1,N2	M0
	Any T	N3	M0
Stage IVC	T4b	Any N	M0
	Any T	Any N	M1

[Continued](#)

Used with permission of the American College of Surgeons, Chicago, Illinois. The original source for this information is the AJCC Cancer Staging Manual, Eighth Edition (2017) published by Springer International Publishing. (For complete information and data supporting the staging tables, visit www.springer.com.)





Table 6
American Joint Committee on Cancer (AJCC)
TNM Staging System for the Nasal Cavity and Paranasal Sinuses (8th ed., 2017)
(Mucosal melanoma of the nasal cavity and paranasal sinuses are not included)

Primary Tumor (T)

TX Primary tumor cannot be assessed

Tis Carcinoma *in situ*

Maxillary Sinus

T1 Tumor limited to maxillary sinus mucosa with no erosion or destruction of bone

T2 Tumor causing bone erosion or destruction including extension into the hard palate and/or middle nasal meatus, except extension to posterior wall of maxillary sinus and pterygoid plates

T3 Tumor invades any of the following: bone of the posterior wall of maxillary sinus, subcutaneous tissues, floor or medial wall of orbit, pterygoid fossa, ethmoid sinuses

T4 Moderately advanced or very advanced local disease

T4a Moderately advanced local disease
Tumor invades anterior orbital contents, skin of cheek, pterygoid plates, infratemporal fossa, cribriform plate, sphenoid or frontal sinuses

T4b Very advanced local disease
Tumor invades any of the following: orbital apex, dura, brain, middle cranial fossa, cranial nerves other than maxillary division of trigeminal nerve (V2), nasopharynx, or clivus

Nasal Cavity and Ethmoid Sinus

T1 Tumor restricted to any one subsite, with or without bony invasion

T2 Tumor invading two subsites in a single region or extending to involve an adjacent region within the nasoethmoidal complex, with or without bony invasion

T3 Tumor extends to invade the medial wall or floor of the orbit, maxillary sinus, palate, or cribriform plate

T4 Moderately advanced or very advanced local disease

T4a Moderately advanced local disease
Tumor invades any of the following: anterior orbital contents, skin of nose or cheek, minimal extension to anterior cranial fossa, pterygoid plates, sphenoid or frontal sinuses

T4b Very advanced local disease
Tumor invades any of the following: orbital apex, dura, brain, middle cranial fossa, cranial nerves other than (V2), nasopharynx, or clivus

[Continued](#)

Used with permission of the American College of Surgeons, Chicago, Illinois. The original source for this information is the AJCC Cancer Staging Manual, Eighth Edition (2017) published by Springer International Publishing. (For complete information and data supporting the staging tables, visit www.springer.com.)





Table 6 — Continued
American Joint Committee on Cancer (AJCC)
TNM Staging System for the Nasal Cavity and Paranasal Sinuses (8th ed., 2017)
(Mucosal melanoma of the nasal cavity and paranasal sinuses are not included)

Regional Lymph Nodes (N)**Clinical N (cN)**

- NX** Regional lymph nodes cannot be assessed
- N0** No regional lymph node metastasis
- N1** Metastasis in a single ipsilateral lymph node, 3 cm or smaller in greatest dimension and ENE(–)
- N2** Metastasis in a single ipsilateral lymph node larger than 3 cm but not larger than 6 cm in greatest dimension and ENE(–);
or metastases in multiple ipsilateral lymph nodes, none larger than 6 cm in greatest dimension and ENE(–);
or in bilateral or contralateral lymph nodes, none larger than 6 cm in greatest dimension and ENE(–)
- N2a** Metastasis in a single ipsilateral node larger than 3 cm but not larger than 6 cm in greatest dimension and ENE(–)
- N2b** Metastases in multiple ipsilateral nodes, none larger than 6 cm in greatest dimension and ENE(–)
- N2c** Metastases in bilateral or contralateral lymph nodes, none larger than 6 cm in greatest dimension and ENE(–)
- N3** Metastasis in a lymph node larger than 6 cm in greatest dimension and ENE(–);
or metastasis in any node(s) with clinically overt ENE(+)
- N3a** Metastasis in a lymph node larger than 6 cm in greatest dimension and ENE(–)
- N3b** Metastasis in any node(s) with clinically overt ENE (ENE_c)

Note: A designation of “U” or “L” may be used for any N category to indicate metastasis above the lower border of the cricoid (U) or below the lower border of the cricoid (L).

Similarly, clinical and pathological ENE should be recorded as ENE(–) or ENE(+).

[Continued](#)

Used with permission of the American College of Surgeons, Chicago, Illinois. The original source for this information is the AJCC Cancer Staging Manual, Eighth Edition (2017) published by Springer International Publishing. (For complete information and data supporting the staging tables, visit www.springer.com.)





Table 6 — Continued
American Joint Committee on Cancer (AJCC)
TNM Staging System for the Nasal Cavity and Paranasal Sinuses (8th ed., 2017)
(Mucosal melanoma of the nasal cavity and paranasal sinuses are not included)

Regional Lymph Nodes (N)**Pathological N (pN)**

NX	Regional lymph nodes cannot be assessed
N0	No regional lymph node metastasis
N1	Metastasis in a single ipsilateral lymph node, 3 cm or smaller in greatest dimension and ENE(–)
N2	Metastasis in a single ipsilateral lymph node, 3 cm or smaller in greatest dimension and ENE(+); or larger than 3 cm but not larger than 6 cm in greatest dimension and ENE(–); or metastases in multiple ipsilateral lymph nodes, none larger than 6 cm in greatest dimension and ENE(–); or in bilateral or contralateral lymph node(s), none larger than 6 cm in greatest dimension and ENE(–);
N2a	Metastasis in single ipsilateral node 3 cm or less in greatest dimension and ENE(+); or a single ipsilateral node larger than 3 cm but not larger than 6 cm in greatest dimension and ENE(–)
N2b	Metastases in multiple ipsilateral nodes, none larger than 6 cm in greatest dimension and ENE(–)
N2c	Metastases in bilateral or contralateral lymph node(s), none larger than 6 cm in greatest dimension and ENE(–)
N3	Metastasis in a lymph node larger than 6 cm in greatest dimension and ENE(–); or in a single ipsilateral node larger than 3 cm in greatest dimension and ENE(+); or multiple ipsilateral, contralateral or bilateral nodes, any with ENE(+); or a single contralateral node of any size and ENE(+)
N3a	Metastasis in a lymph node larger than 6 cm in greatest dimension and ENE(–)
N3b	Metastasis in a single ipsilateral node larger than 3 cm in greatest dimension and ENE(+); or multiple ipsilateral, contralateral or bilateral nodes, any with ENE(+); or a single contralateral node of any size and ENE(+)

Note: A designation of “U” or “L” may be used for any N category to indicate metastasis above the lower border of the cricoid (U) or below the lower border of the cricoid (L).

Similarly, clinical and pathological ENE should be recorded as ENE(–) or ENE(+).

[Continued](#)

Used with permission of the American College of Surgeons, Chicago, Illinois. The original source for this information is the AJCC Cancer Staging Manual, Eighth Edition (2017) published by Springer International Publishing. (For complete information and data supporting the staging tables, visit www.springer.com.)



**Table 6 — Continued****American Joint Committee on Cancer (AJCC)****TNM Staging System for the Nasal Cavity and Paranasal Sinuses (8th ed., 2017)**

(Mucosal melanoma of the nasal cavity and paranasal sinuses are not included)

Prognostic Stage Groups

Stage 0	Tis	N0	M0
Stage I	T1	N0	M0
Stage II	T2	N0	M0
Stage III	T1	N1	M0
	T2	N1	M0
	T3	N0, N1	M0
Stage IVA	T1	N2	M0
	T2	N2	M0
	T3	N2	M0
	T4a	N0, N1, N2	M0
Stage IVB	Any T	N3	M0
	T4b	Any N	M0
Stage IVC	Any T	Any N	M1

Distant Metastasis (M)

- M0** No distant metastasis (no pathologic M0; use clinical M to complete stage group)
- M1** Distant metastasis

Histologic Grade (G)

- GX** Grade cannot be assessed
- G1** Well differentiated
- G2** Moderately differentiated
- G3** Poorly differentiated

[Continued](#)

Used with permission of the American College of Surgeons, Chicago, Illinois. The original source for this information is the AJCC Cancer Staging Manual, Eighth Edition (2017) published by Springer International Publishing. (For complete information and data supporting the staging tables, visit www.springer.com.)





Table 7
American Joint Committee on Cancer (AJCC)
TNM Staging System for Cervical Lymph Nodes and Unknown Primary Tumors of the Head and Neck (8th ed., 2017)

(Squamous cell carcinoma and salivary gland carcinoma of all head and neck sites *except* HPV-related oropharynx cancer, nasopharynx cancer, melanoma, thyroid carcinoma, and sarcoma. Staging of the patient who presents with an occult primary tumor and EBV-unrelated and HPV-unrelated metastatic cervical lymphadenopathy is also included.)

Regional Lymph Nodes (N)

Clinical N (cN): For patients who are treated with primary nonsurgical treatment without a cervical lymph node dissection.

- NX** Regional lymph nodes cannot be assessed
- N0** No regional lymph node metastasis
- N1** Metastasis in a single ipsilateral lymph node, 3 cm or smaller in greatest dimension and ENE(-)
- N2** Metastasis in a single ipsilateral lymph node larger than 3 cm but not larger than 6 cm in greatest dimension and ENE(-); *or* metastases in multiple ipsilateral lymph nodes, none larger than 6 cm in greatest dimension and ENE(-); *or* in bilateral or contralateral lymph nodes, none larger than 6 cm in greatest dimension, ENE(-)
 - N2a Metastasis in a single ipsilateral node larger than 3 cm but not larger than 6 cm in greatest dimension and ENE(-)
 - N2b Metastases in multiple ipsilateral nodes, none larger than 6 cm in greatest dimension and ENE(-)
 - N2c Metastases in bilateral or contralateral lymph nodes, none larger than 6 cm in greatest dimension and ENE(-)
- N3** Metastasis in a lymph node larger than 6 cm in greatest dimension and ENE(-); *or* metastasis in any node(s) with clinically overt ENE(+) (ENE_c)²
 - N3a Metastasis in a lymph node larger than 6 cm in greatest dimension and ENE(-)
 - N3b Metastasis in any node(s) with clinically overt ENE(+) (ENE_c)²

¹Midline nodes are considered ipsilateral nodes.

²ENE_c is defined as invasion of skin, infiltration of musculature, dense tethering or fixation to adjacent structures, or cranial nerve, brachial plexus, sympathetic trunk, or phrenic nerve invasion with dysfunction.

Note: A designation of “U” or “L” may be used for any N category to indicate metastasis above the lower border of the cricoid (U) or below the lower border of the cricoid (L). Similarly, clinical and pathological ENE should be recorded as ENE(-) or ENE(+).

[Continued](#)

Used with permission of the American College of Surgeons, Chicago, Illinois. The original source for this information is the AJCC Cancer Staging Manual, Eighth Edition (2017) published by Springer International Publishing. (For complete information and data supporting the staging tables, visit www.springer.com.)



**Table 7 — Continued****American Joint Committee on Cancer (AJCC)****TNM Staging System for Cervical Lymph Nodes and Unknown Primary Tumors of the Head and Neck (8th ed., 2017)**

(Squamous cell carcinoma and salivary gland carcinoma of all head and neck sites *except* HPV-related oropharynx cancer, nasopharynx cancer, melanoma, thyroid carcinoma, and sarcoma. Staging of the patient who presents with an occult primary tumor and EBV-unrelated and HPV-unrelated metastatic cervical lymphadenopathy is also included.)

Regional Lymph Nodes (N)

Pathological N (pN): For patients who are treated surgically with a cervical lymph node dissection.

NX Regional lymph nodes cannot be assessed

N0 No regional lymph node metastasis

N1 Metastasis in a single ipsilateral lymph node, 3 cm or smaller in greatest dimension and ENE(-)

N2 Metastasis in a single ipsilateral lymph node, 3 cm or smaller in greatest dimension and ENE(+); *or* larger than 3 cm but not larger than 6 cm in greatest dimension and ENE(-); *or* metastases in multiple ipsilateral lymph node(s), none larger than 6 cm in greatest dimension and ENE(-); *or* in bilateral or contralateral lymph nodes, none larger than 6 cm in greatest dimension and ENE(-)

N2a Metastasis in a single ipsilateral node 3 cm or less in greatest dimension and ENE(+); *or* a single ipsilateral node larger than 3 cm but not larger than 6 cm in greatest dimension and ENE(-)

N2b Metastases in multiple ipsilateral nodes, none larger than 6 cm in greatest dimension and ENE(-)

N2c Metastases in bilateral or contralateral lymph nodes, none larger than 6 cm in greatest dimension and ENE(-)

N3 Metastasis in a lymph node larger than 6 cm in greatest dimension and ENE(-); *or* metastasis in a single ipsilateral node larger than 3 cm in greatest dimension and ENE(+); *or* multiple ipsilateral, contralateral, or bilateral nodes any size and ENE(+) in any node; *or* a single contralateral node of any size and ENE(+)

N3a Metastasis in a lymph node larger than 6 cm in greatest dimension and ENE(-)

N3b Metastasis in a single ipsilateral node larger than 3 cm in greatest dimension and ENE(+); *or* multiple ipsilateral, contralateral, or bilateral nodes any size and ENE(+) in any node; *or* a single contralateral node of any size and ENE(+)

Anatomic Stage/Prognostic Groups

Stage III T0 N1 M0

Stage IVA T0 N2 M0

Stage IVB T0 N3 M0

Stage IVC T0 Any N M1

¹Midline nodes are considered ipsilateral nodes.

²ENE detected on histopathologic examination is designated as ENE_{mi} (microscopic ENE ≤ 2 mm) or ENE_{ma} (major ENE > 2 mm). Both ENE_{mi} and ENE_{ma} qualify as ENE(+) for definition of pN.

Note: A designation of “U” or “L” may be used for any N category to indicate metastasis above the lower border of the cricoid (U) or below the lower border of the cricoid (L). Similarly, clinical and pathological ENE should be recorded as ENE(-) or ENE(+).

[Continued](#)

Used with permission of the American College of Surgeons, Chicago, Illinois. The original source for this information is the AJCC Cancer Staging Manual, Eighth Edition (2017) published by Springer International Publishing. (For complete information and data supporting the staging tables, visit www.springer.com.)



Table 8
American Joint Committee on Cancer (AJCC)
TNM Staging System for the Major Salivary Glands (8th ed., 2017)
(Parotid, submandibular, and sublingual)

Primary Tumor (T)

TX	Primary tumor cannot be assessed
T0	No evidence of primary tumor
Tis	Carcinoma <i>in situ</i>
T1	Tumor 2 cm or smaller in greatest dimension without extraparenchymal extension*
T2	Tumor larger than 2 cm but not larger than 4 cm in greatest dimension without extraparenchymal extension*
T3	Tumor larger than 4 cm and/or tumor having extraparenchymal extension*
T4	Moderately advanced or very advanced disease
T4a	Moderately advanced disease Tumor invades skin, mandible, ear canal, and/or facial nerve
T4b	Very advanced disease Tumor invades skull base and/or pterygoid plates and/or encases carotid artery

Note: Extraparenchymal extension is clinical or macroscopic evidence of invasion of soft tissues. Microscopic evidence alone does not constitute extraparenchymal extension for classification purposes.

Regional Lymph Nodes (N)**Clinical N (cN)**

NX	Regional lymph nodes cannot be assessed
N0	No regional lymph node metastasis
N1	Metastasis in a single ipsilateral lymph node, 3 cm or smaller in greatest dimension and ENE(-)
N2	Metastasis in a single ipsilateral lymph node, larger than 3 cm but not larger than 6 cm in greatest dimension and ENE(-); <i>or</i> metastases in multiple ipsilateral lymph node(s), none larger than 6 cm in greatest dimension and ENE(-); <i>or</i> in bilateral or contralateral lymph nodes, none larger than 6 cm in greatest dimension and ENE(-)
N2a	Metastasis in a single ipsilateral node larger than 3 cm but not larger than 6 cm in greatest dimension and ENE(-)
N2b	Metastases in multiple ipsilateral nodes, none larger than 6 cm in greatest dimension and ENE(-)
N2c	Metastases in bilateral or contralateral lymph nodes, none larger than 6 cm in greatest dimension and ENE(-)
N3	Metastasis in a lymph node larger than 6 cm in greatest dimension and ENE(-); <i>or</i> metastasis in any node(s) with clinically overt ENE(+)
N3a	Metastasis in a lymph node larger than 6 cm in greatest dimension and ENE(-)
N3b	Metastases in any node(s) with clinically overt ENE(+)

Note: A designation of “U” or “L” may be used for any N category to indicate metastasis above the lower border of the cricoid (U) or below the lower border of the cricoid (L). Similarly, clinical and pathological ENE should be recorded as ENE(-) or ENE(+).

[Continued](#)

Used with permission of the American College of Surgeons, Chicago, Illinois. The original source for this information is the AJCC Cancer Staging Manual, Eighth Edition (2017) published by Springer International Publishing. (For complete information and data supporting the staging tables, visit www.springer.com.)





Table 8 — Continued
American Joint Committee on Cancer (AJCC)
TNM Staging System for the Major Salivary Glands (8th ed., 2017)
(Parotid, submandibular, and sublingual)

Regional Lymph Nodes (N)**Pathological N (pN)**

NX	Regional lymph nodes cannot be assessed
N0	No regional lymph node metastasis
N1	Metastasis in a single ipsilateral lymph node, 3 cm or less smaller in greatest dimension and ENE(-)
N2	Metastasis in a single ipsilateral lymph node, 3 cm or smaller in greatest dimension and ENE(+); <i>or</i> larger than 3 cm but not larger than 6 cm in greatest dimension and ENE(-); <i>or</i> metastases in multiple ipsilateral lymph node(s), none larger than 6 cm in greatest dimension and ENE(-); <i>or</i> in bilateral or contralateral lymph nodes, none larger than 6 cm in greatest dimension and ENE(-)
N2a	Metastasis in a single ipsilateral lymph node 3 cm or smaller in greatest dimension and ENE(+) <i>or</i> a single ipsilateral node larger than 3 cm but not larger than 6 cm in greatest dimension and ENE(-)
N2b	Metastases in multiple ipsilateral lymph nodes, none larger than 6 cm in greatest dimension and ENE(-)
N2c	Metastases in bilateral or contralateral lymph node(s), none more than 6 cm in greatest dimension and ENE(-)
N3	Metastasis in a lymph node larger than 6 cm in greatest dimension and ENE(-); <i>or</i> in a single ipsilateral node larger than 3 cm in greatest dimension and ENE(+); <i>or</i> multiple ipsilateral, contralateral, or bilateral nodes any with ENE(+); <i>or</i> a single contralateral node of any size and ENE(+)
N3a	Metastasis in a lymph node larger than 6 cm in greatest dimension and ENE(-)
N3b	Metastasis in a single ipsilateral node larger than 3 cm in greatest dimension and ENE(+); <i>or</i> multiple ipsilateral, contralateral, or bilateral nodes any with ENE(+); <i>or</i> a single contralateral node of any size and ENE(+)

Distant Metastasis (M)

M0	No distant metastasis
M1	Distant metastasis

Anatomic Stage/Prognostic Groups

Stage 0	Tis	N0	M0
Stage I	T1	N0	M0
Stage II	T2	N0	M0
Stage III	T3	N0	M0
	T0,T1,T2,T3	N1	M0
Stage IVA	T0	N2	M0
	T1	N2	M0
	T2	N2	M0
	T3	N2	M0
	T4a	N0,N1,N2	M0
Stage IVB	Any T	N3	M0
	T4b	Any N	M0
Stage IVC	Any T	Any N	M1

Note: A designation of “U” or “L” may be used for any N category to indicate metastasis above the lower border of the cricoid (U) or below the lower border of the cricoid (L). Similarly, clinical and pathological ENE should be recorded as ENE(-) or ENE(+).

[Continued](#)

Used with permission of the American College of Surgeons, Chicago, Illinois. The original source for this information is the AJCC Cancer Staging Manual, Eighth Edition (2017) published by Springer International Publishing. (For complete information and data supporting the staging tables, visit www.springer.com.)





Table 9
American Joint Committee on Cancer (AJCC)
TNM Staging System for Mucosal Melanoma of the Head and Neck (8th ed., 2017)

Primary Tumor (T)

- T3** Tumors limited to the mucosa and immediately underlying soft tissue, regardless of thickness or greatest dimension; for example, polypoid nasal disease, pigmented or nonpigmented lesions of the oral cavity, pharynx, or larynx
- T4** Moderately advanced or very advanced
- T4a** Moderately advanced disease
Tumor involving deep soft tissue, cartilage, bone, or overlying skin
- T4b** Very advanced disease
Tumor involving brain, dura, skull base, lower cranial nerves (IX, X, XI, XII), masticator space, carotid artery, prevertebral space, or mediastinal structures

Regional Lymph Nodes (N)

- NX** Regional lymph nodes cannot be assessed
- N0** No regional lymph node metastases
- N1** Regional lymph node metastases present

Distant Metastasis (M)

- M0** No distant metastasis
- M1** Distant metastasis

Histologic Grade (G)

There is no recommended histologic grading system at this time.

Prognostic Stage Groups

Currently, there is no clear ability to determine prognosis based on histologic differences.

Used with permission of the American College of Surgeons, Chicago, Illinois. The original source for this information is the AJCC Cancer Staging Manual, Eighth Edition (2017) published by Springer International Publishing. (For complete information and data supporting the staging tables, visit www.springer.com.)



**NCCN Categories of Evidence and Consensus**

Category 1	Based upon high-level evidence, there is uniform NCCN consensus that the intervention is appropriate.
Category 2A	Based upon lower-level evidence, there is uniform NCCN consensus that the intervention is appropriate.
Category 2B	Based upon lower-level evidence, there is NCCN consensus that the intervention is appropriate.
Category 3	Based upon any level of evidence, there is major NCCN disagreement that the intervention is appropriate.

All recommendations are category 2A unless otherwise indicated.

NCCN Categories of Preference

Preferred intervention	Interventions that are based on superior efficacy, safety, and evidence; and, when appropriate, affordability.
Other recommended intervention	Other interventions that may be somewhat less efficacious, more toxic, or based on less mature data; or significantly less affordable for similar outcomes.
Useful in certain circumstances	Other interventions that may be used for selected patient populations (defined with recommendation).

All recommendations are considered appropriate.



NCCN Guidelines Version 2.2022 Head and Neck Cancers

Discussion

This discussion corresponds to the NCCN Guidelines for Head and Neck Cancers. Last updated: April 26, 2022.

Table of Contents

Overview.....	MS-2
Literature Search Criteria and Guidelines Update Methodology.....	MS-2
Human Papillomavirus Infection.....	MS-2
Management Approaches.....	MS-3
Comorbidity and Quality of Life.....	MS-5
Imaging of Head and Neck Cancers.....	MS-6
Treatment Principles.....	MS-8
Principles of Supportive Care.....	MS-22
Cancer of the Oral Cavity (Including Mucosal Lip).....	MS-24
Cancer of the Oropharynx.....	MS-27
Cancer of the Hypopharynx.....	MS-32
Cancer of the Nasopharynx.....	MS-33
Cancer of the Larynx.....	MS-39
Paranasal Tumors (Maxillary and Ethmoid Sinus Tumors).....	MS-41
Very Advanced Head and Neck Cancers.....	MS-43
Occult Primary Cancer.....	MS-48
Salivary Gland Tumors.....	MS-50
Mucosal Melanoma of the Head and Neck.....	MS-52

[Figure 1: Anatomic Sites and Subsites of the Head and Neck..MS-55](#)

[Figure 2: Level Designation for Cervical Lymphatics in the Right Neck.....MS-55](#)

[References.....MS-56](#)

Overview

The NCCN Clinical Practice Guidelines in Oncology (NCCN Guidelines®) for Head and Neck Cancers address tumors arising from the oral cavity (including mucosal lip), pharynx, larynx, and paranasal sinuses. Occult primary cancers, salivary gland cancers, and mucosal melanoma (MM) are also addressed. In 2022, it is estimated that about 66,470 new cases of oral cavity, pharyngeal, and laryngeal cancers will occur, which account for approximately 3.5% of new cancer cases in the United States.¹ An estimated 15,050 deaths from head and neck (H&N) cancers will occur during the same time period.¹ Squamous cell carcinomas account for more than 90% of these tumors. Tobacco and alcohol abuse are the most common etiologies for oral cavity, hypopharynx, larynx, and human papillomavirus (HPV)-unrelated oropharynx cancers. Patients with H&N cancers due to tobacco and alcohol are at risk for harboring synchronous primary tumors and developing second primary neoplasms of the H&N, lung, esophagus, bladder, and other potential sites that are exposed to these carcinogens.

Stage at diagnosis predicts survival rates and guides management in patients with H&N cancers. In general, stage I or II disease defines a relatively small primary tumor with no nodal involvement amongst HPV-unrelated cancers. Stage III or IV HPV-unrelated cancers and Stages I, II, and III HPV-related cancers may include larger primary tumors, which may invade underlying structures and/or spread to regional nodes. Distant metastases are less common at presentation as compared to lung and esophagus cancers. More advanced TNM stages are, in general, associated with worse survival.

Literature Search Criteria and Guidelines Update Methodology

Prior to the update of this version of the NCCN Guidelines® for Head and Neck Cancers, an electronic search of the PubMed database was

performed to obtain key literature in the field of H&N cancers using the following search terms: (head and neck cancer) OR (lip cancer) OR (oral cavity cancer) OR (oropharynx cancer) OR (hypopharynx cancer) OR (nasopharynx cancer) OR (larynx cancer) OR (paranasal tumor) OR (ethmoid sinus tumor) OR (maxillary sinus tumor) OR (salivary gland tumor) OR (mucosal melanoma head) OR (mucosal melanoma neck). The PubMed database was chosen because it remains the most widely used resource for medical literature and indexes peer-reviewed biomedical literature.²

Human Papillomavirus Infection

HPV infection is a cause predominantly of squamous cell carcinomas of the oropharynx (particularly cancers of the tonsils and tongue base).³⁻¹⁰ However, small subsets of squamous cell carcinomas of the oral cavity, larynx, nasopharynx, and paranasal sinuses are HPV-positive,¹¹ and 50% of patients with squamous cell carcinoma of unknown primary in the H&N are HPV-positive.¹² The overall incidence of HPV-positive oropharynx cancers is increasing in the United States, while the incidence of HPV-negative (primarily tobacco- and alcohol-related) cancer is decreasing.¹³ The attributable fraction for HPV in newly diagnosed oropharyngeal cancer is estimated as 60% to 70% in the United States and parts of the European Union.¹³⁻¹⁷ Patients with HPV-positive cancer have tended to be younger;^{10,18} however, HPV-positive oropharynx cancer rates are rising among older adults as the exposed cohorts age.^{19,20} Oral HPV16 infection increases the risk of oropharynx cancer,^{3,9,21,22} and a strong causal relationship has been established.^{3,21} HPV16 accounts for ~90% of cases, and HPV18, 33, and 35 are responsible for the vast majority of the small remaining fraction.¹⁰ The prevalence of HPV16 is higher in oropharyngeal cancer than in cervical cancer (~50%), in which HPV18 is also highly prevalent.^{14,23-25} Expression of the HPV E6 and E7 oncogenes inactivates the tumor suppressor proteins p53 and pRb, respectively, which are frequently mutated in tobacco-related mucosal



squamous cell carcinomas. Inactivation of p53 and pRb promotes genomic instability and the development of cancer and is responsible for the upregulation of p16 protein expression, a reliable surrogate marker of the presence of HPV DNA in these tumors. Genetic profiling of HPV-positive cancer has demonstrated it to be genetically distinct from HPV-negative squamous cell carcinoma of the head and neck (SCCHN).²⁶

Analyses from the National Health and Nutrition Examination Survey (2011–2014), including 2627 adults aged 18 to 33 years, showed that HPV vaccination was associated with reduced vaccine-type oral HPV infection (0.1% in vaccinated individuals vs. 1.6% in unvaccinated individuals; $P = .008$).²⁷ Moreover, HPV vaccination in the United States has led to herd protection against oral HPV16, 18, 6, and 11 infections in unvaccinated males.²⁸ Results of an ongoing randomized clinical trial to investigate the efficacy of HPV vaccines for the prevention of oral HPV infections have not yet been reported. While data are not yet available, the HPV types that cause the overwhelming majority of SCCHN are included in the HPV nonavalent vaccine (provides protection against nine high-risk HPV types). Since there is evidence that vaccination prevents HPV-related cervical and anal cancers,²⁹⁻³¹ the U.S. Food and Drug Administration (FDA) expanded the indication for HPV vaccination to include prevention of oral HPV infections and related oropharyngeal cancers in 2020.

Patients with locally advanced HPV-positive SCCHN have improved response to treatment and survival (overall survival [OS] and progression-free survival [PFS]) when compared with HPV-negative tumors.^{12,32-37} Treatment response is improved in patients receiving radiation therapy (RT) or chemoradiation.^{32,38,39} A meta-analysis including 18 studies with 4424 patients with SCCHN showed that patients with tumors that are both HPV-positive and p16-positive had better 5-year OS and 5-year disease-free survival (DFS), compared to patients with tumors that are HPV-negative/p16-negative, HPV-positive/p16-negative, and

HPV-negative/p16-positive.⁴⁰ However, patients with tumors that are HPV-negative/p16-positive had greater 5-year OS, compared to patients with tumors that are p16-negative (regardless of HPV status). Discrepancies between HPV status and p16 status are usually attributable to use of assays for HPV detection that do not cover all high-risk HPV types.⁴¹

The impact of smoking and cancer stage on survival of patients with HPV-positive SCCHN has been investigated in numerous studies.⁴²⁻⁴⁴ For example, analyses of patients with oropharyngeal cancer who were enrolled in RTOG 9003 or 0129 ($n = 165$) showed that smoking was associated with decreased OS and PFS, regardless of p16 status.⁴² An analysis of data compiled from four cooperative group trials estimated that never smokers had a 51% (HR, 0.40; 95% CI, 0.33–0.75) reduction in risk of cancer progression when compared to former and current smokers with HPV-positive SCCHN.⁴⁴ A retrospective analysis from a clinical trial (RTOG 0129) showed no difference in the rate of distant metastasis in patients with p16-positive versus p16-negative disease.³² Additional analyses have suggested that individuals with T4 or N3 disease or radiographically detectable matted lymph nodes may have a worse prognosis, and therefore should be excluded from deintensification trials.⁴⁵⁻⁴⁸ These studies on prognostic and predictive factors in HPV-positive oropharyngeal cancers form the basis for RT deintensification studies. Moreover, the striking difference in prognosis for HPV-positive versus HPV-negative SCCHN led to the creation of new AJCC staging criteria in 2018 (see *Cancer of the Oropharynx* in the NCCN Guidelines for Head and Neck Cancers; available at www.NCCN.org).

Management Approaches

The specific site of disease, histology, stage, and baseline comorbid conditions guide treatment decisions (eg, the appropriate surgical procedures, radiation targets [dose and fractionation], indications for systemic therapy, and patient specific considerations). Single-modality



treatment with surgery or RT is generally recommended for the approximately 30% to 40% of patients who present with early-stage disease (stage I or II) HPV-unrelated cancers. Surgery and RT result in similar survival for many H&N cancers, but surgery is usually preferred for oral cavity and paranasal sinus cancers, while RT with or without chemotherapy is nearly always preferred for all stages of nasopharyngeal carcinoma (NPC) and more advanced stages of HPV-associated oropharyngeal cancer. The choice of surgery or RT is often based on local institutional expertise and/or perceived relative morbidity of these treatment options. With evolving techniques of RT and less invasive surgery, as well as improving supportive care for patients receiving systemic therapy, morbidity is also a moving target. Combined modality therapy is generally recommended for the approximately 60% of patients with locally or regionally advanced disease at diagnosis.

Participation in clinical trials is a preferred or recommended treatment option in many situations. In formulating these NCCN Guidelines, panel members have tried to make them evidence-based while providing a statement of consensus as to the acceptable range of treatment options. In numerous population-based studies, patients treated at high-volume centers appear to have better outcomes relative to patients treated at low-volume centers.⁴⁹⁻⁵³

Multidisciplinary Team Involvement

The initial evaluation and treatment planning for patients with H&N cancers requires a multidisciplinary team of health care providers with expertise in caring for such patients.^{54,55} Similarly, managing and preventing sequelae following surgery, RT, and systemic therapy (eg, trismus, pain, lymphedema and muscle spasm of the neck, xerostomia, dysphagia, speech and swallowing problems, dental and jaw decay, depression, peripheral neuropathy, hearing loss, and renal failure) requires professionals familiar with these diseases.^{56,57} Follow-up for such

sequelae should include a comprehensive H&N examination, supportive care, and rehabilitation (see *Follow-Up Recommendations* in the NCCN Guidelines for Head and Neck Cancers).⁵⁴ Adequate nutritional support can help to prevent severe weight loss in patients receiving treatment for H&N cancers; therefore, patients should be encouraged to consult with a registered dietitian at diagnosis, during, and after treatment as needed (see *Principles of Nutrition: Management and Supportive Care* in the NCCN Guidelines for Head and Neck Cancers and *Principles of Nutrition and Supportive Care*, below).⁵⁸ Dental care to prevent and treat radiation-related effects should be provided (see *Principles of Dental Evaluation and Management* in the NCCN Guidelines for Head and Neck Cancers and below). Evaluation by a speech-language/swallowing therapist before and after treatment is also highly recommended. Evaluation and management of lymphedema and trismus should be conducted as clinically indicated with appropriate referrals to occupational and physical therapy. Patients are at risk for depression from H&N cancer and its sequelae, so screening for depression is advised (see the NCCN Guidelines for Distress Management, available at www.NCCN.org).⁵⁹⁻⁶² Fertility/reproductive counseling should be offered to younger patients [see the NCCN Guidelines for Adolescent and Young Adult (AYA) Oncology, available at www.NCCN.org]. Specific components of patient support and follow-up are listed in the algorithm (see *Team Approach* in the NCCN Guidelines for Head and Neck Cancers). Panel members also recommend referring to the NCCN Guidelines for Palliative Care and NCCN Guidelines for Adult Cancer Pain as needed (available at www.NCCN.org). Patients should be kept well-informed of the risks, benefits, and potential outcomes of treatment options and should be fully involved in their shared decision-making process.

Cigarette smoking is associated with at least 30% of cancer deaths,⁶³ and, therefore, patients' history of tobacco use must be assessed. Patients should be encouraged to stop smoking (and remain abstinent in particular



during treatment with RT) and to modify excessive alcohol consumption. These habits cannot only decrease the efficacy of treatment, but adversely affect other health outcomes.⁶⁴⁻⁶⁶ Information on smoking cessation resources and support can be found in the NCCN Guidelines for Smoking Cessation (available at www.NCCN.org).

Resectable Versus Unresectable Disease

The NCCN Member Institutions have teams experienced in the comprehensive treatment of H&N cancers and maintain the multidisciplinary infrastructure needed for reconstruction and rehabilitation. A patient's cancer is deemed unresectable if H&N surgeons at NCCN Member Institutions do not think they can remove the gross tumor on anatomic grounds or if local control is unlikely to be achieved with surgery (even with the addition of RT to the treatment approach). Typically, these unresectable tumors densely involve the prevertebral fascia, cervical vertebrae, skull base, brachial plexus, deep muscles of the neck, mediastinal structures, or critical H&N vasculature (see *Principles of Surgery* in the NCCN Guidelines for Head and Neck Cancers). Unresectable tumors are associated with overall poor prognosis.

Unresectable tumors should be distinguished from inoperable tumors in those patients whose constitutional state of health precludes an operation (even if the cancer could be readily resected with few sequelae). Additionally, a subgroup of patients will decline surgical management, but their tumors should not be deemed unresectable. In some patients, adequate reconstructive options may be lacking; therefore, the patient's disease is considered functionally unresectable. Examples include bilateral orbital exenteration or exenteration in the only seeing eye, extensive mandibular resection without reconstruction options, or total pharyngectomy when reconstitution of the alimentary tract is not feasible. Although these are rare occurrences, the impact on quality of life (QOL) and the need for continual supportive care are significant and open-ended.

Although local and regional disease may be surgically treatable, patients with distant metastases may not benefit from surgery, and therefore, deemed inoperable. In incurable situations, surgery may still be considered for symptom palliation in select cases. Thus, patient choice or a physician's expectations regarding cure and morbidity will influence or determine treatment. Patients with locally advanced but resectable tumors, who can also be adequately treated without surgery, represent a very important group that is distinct from patients with unresectable disease. Definitive treatment with RT alone or RT combined with systemic therapy may represent equivalent or preferable approaches to surgery in these individuals. Although such patients may not undergo surgery, their tumors should not be labeled as unresectable. Their disease is usually far less extensive than those with disease that truly cannot be removed.

Comorbidity and Quality of Life

Comorbidity

Comorbidity refers to the presence of concomitant disease(s) (in addition to H&N cancers) that may affect diagnosis, treatment, and prognosis. Documentation of comorbidity is important to facilitate optimal treatment selection. Comorbidity is known to be a strong independent predictor for mortality in patients with H&N cancers,^{67,68} and it also influences QOL and health care costs and utilization.⁶⁹⁻⁷¹ The Adult Comorbidity Evaluation-27 (ACE-27) is a validated instrument for assessing comorbidity in numerous cancer types including H&N cancers.⁷² An important consideration when interpreting published clinical trial data is the applicability of the results to patients with significant comorbidities, who may have been ineligible/excluded from such studies.

Quality of Life

Health-related QOL issues are important in patients with H&N cancer. These tumors affect the patient's basic physiologic functions (ie, the ability to chew, swallow, and breathe), the senses (ie, taste, smell, hearing), and



uniquely human characteristics (ie, appearance, voice). *Health status* describes an individual's physical, emotional, and social capabilities and limitations. *Function and performance* refer to how well an individual is able to perform important roles, tasks, or activities. *QOL* differs because the central focus is on the *value* (determined by the patient alone) that individuals place on their health status and function.

Patient-completed scales should be used to measure QOL.⁷³ Three validated and accepted measures for H&N cancer-specific issues are: 1) the University of Washington Quality of Life Questionnaire (UW-QOL);⁷⁴ 2) the European Organization for Research and Treatment of Cancer Quality of Life Questionnaire Head and Neck Module (EORTC-QLQ-H&N35);⁷⁵ and 3) the Functional Assessment of Cancer Therapy Head and Neck (FACT-H&N) scale.⁷⁶ The Performance Status Scale is a clinician-rated performance scale that is widely used for patients with H&N cancers.⁷⁷ The Oral Mucositis Weekly Questionnaire HN (OMWQ-HN) is a validated patient reported instrument that measures the symptoms of oral mucositis, including mouth and throat pain, and its impact on well-being and function.⁷⁸

Imaging of Head and Neck Cancers

Appropriate selection and utilization of imaging studies is crucial for proper management of patients with H&N cancers. Initial imaging of the primary site is performed with CT and/or MRI. MRI is generally preferred over CT in patients with symptoms that involve the cranial nerves or tumors that encroach on the skull base. CT, however, is complementary to MRI for evaluation of bony erosion or cartilage invasion that may occur with some H&N tumors (eg, laryngeal cancer). In patients with oral cavity cancers that involve the bone, MRI is needed to evaluate the extent of bone marrow invasion, while CT may be appropriate to evaluate cortical bone erosion or periosteal invasion. For cancers originating in the base of the tongue, MRI can often delineate the boundary between gross tumor and

normal muscle more effectively than CT. In patients with sinonasal tumors, MRI is useful for differentiating tumor extent from obstructed sinuses or secretions and to evaluate intracranial/dural involvement. Evaluation of lymph node metastases can be done with either CT or MRI, depending on the primary site, although both have lower accuracy as compared with FDG PET/CT.⁷⁹ Ultimately, choosing CT or MRI should be driven by the information desired as both are not routinely indicated.

There is evidence to support the superiority of FDG PET/CT for detecting locoregional nodal and distant metastases in patients with H&N cancers. A meta-analysis including 18 studies showed that the positive predictive value (PPV) and negative predictive value (NPV) of FDG PET/CT for detection of cervical lymph node involvement in patients with clinically node-negative SCCHN was 0.62 (95% CI, 0.55–0.69) and 0.83 (95% CI, 0.79–0.86), respectively.⁸⁰ Analyses from the prospective ACRIN 6685 study showed an NPV of 0.94 (95% CI, 0.93–0.95) for FDG PET/CT for cN0 SCCHN (predominantly cancers of the oral cavity).⁸¹ Findings from PET/CT changed the surgical plan in 22% of patients. A prospective single-center study from Germany (N = 150) showed an NPV of 93.3% (95% CI, 88.2%–98.5%) for detection of cervical lymph node metastases by FDG PET/CT.⁸² If there is concern about metastasis to a specific anatomic area, then directed CT or MRI may also be performed (eg, contrast-enhanced chest CT to evaluate pulmonary metastases and/or mediastinal lymph node involvement; contrast-enhanced brain MRI for evaluation of brain metastases or skull base invasion). H&N cancers rarely metastasize to the brain by a hematogenous route. Therefore, ordering a full brain study as part of the initial imaging workup is not routine.

For patients who are dentulous and expected to receive postoperative RT, a panoramic dental x-ray should be completed before treatment as part of the dental evaluation (see *Principles of Dental Evaluation and Management* in the NCCN Guidelines for Head and Neck Cancers and



below). Panorex is also helpful for evaluation of dentition and mandibular height if a marginal resection is being considered.

Short-Term Evaluation of Locoregionally Advanced Disease

Imaging is often part of response assessment following definitive therapy. Careful consideration should be given as to the type of imaging performed. It is unlikely all three modalities (CT, MRI, and FDG PET/CT) will be needed, and this may add cost and inconvenience without significant added value.

Patients treated with induction chemotherapy may receive imaging with CT or MRI after two to three cycles of chemotherapy. If there is high concern for distant metastasis, a chest CT or FDG PET/CT may be needed to evaluate whether to proceed to the planned definitive local therapy.

For patients with locoregionally advanced disease who have undergone surgery, postoperative imaging is recommended if there are signs of early recurrence or for patients considered high risk of early recurrence. This may be needed to evaluate whether to proceed to the planned adjuvant radiation-based therapy and/or to determine targets and dosing of radiation in case of unexpected recurrence. Patients with positive margins, advanced T or N stage, or oral cavity cancers are at particular risk for rapid recurrence after surgery.⁸³

After definitive-intent treatment completion, the panel generally recommends imaging 3 to 4 months after the end of treatment, or as early as 4 to 8 weeks after definitive treatment if there is concern about an incomplete treatment response. Of note, proximity to recent treatment can complicate interpretation of radiographic studies, and communication with the interpreting radiologist is important to distinguish recurrent disease from post-treatment effect. Positive PET results can be particularly difficult

to interpret earlier than 12 weeks following treatment, as shown in multiple prospective and retrospective studies.⁸⁴⁻⁸⁶

Careful and regular follow-up examinations are recommended so that any local or regional recurrence is detected early. After RT-based treatment, evaluation with imaging (ie, CT and/or MRI with contrast, or preferably, FDG PET/CT) guides the use of neck dissection (see *Follow-Up Recommendations: Post Systemic Therapy/RT or RT Neck Evaluation* in the NCCN Guidelines for Head and Neck Cancers).⁸⁷⁻⁹¹ A meta-analysis of 27 studies showed that the PPV and NPV for PET or PET/CT to detect local residual or recurrent disease were 52.7% and 96.3%, respectively, and 72.3% and 88.3%, respectively, for detection of nodal residual or recurrent disease.⁸⁶ If PET/CT is used for follow-up, the first scan should be performed at a minimum of 12 weeks after treatment to reduce the false-positive rate.⁸⁴⁻⁸⁶ PET/CT surveillance in patients with advanced nodal disease who received systemic therapy/RT yielded a comparable survival rate and QOL and may be more cost-effective, relative to planned neck dissection.^{92,93} Care should be taken regarding the timing and interpretation of PET studies, as false-positive results may occur due to recent infection or treatment-related inflammation.

Note that a *complete clinical response* (ie, clinically negative) may be defined as no visible or palpable evidence of residual disease and no concerning findings on CT or MRI;^{87,94} a complete pathologic response requires pathologic confirmation. If a complete clinical response to RT-based treatment has been achieved, then the panel recommends observing the patient.^{87,94,95} In patients who have a clinically negative neck, PET/CT is associated with NPVs ranging from 97% to 100%.⁹⁶⁻⁹⁸ Panel members also concur that any patient with residual disease after RT-based treatment should be considered for surgical resection for refractory disease, including a neck dissection if indicated.⁸⁷ If the residual, persistent, or progressing disease is unresectable, then these patients



should receive systemic therapy and/or RT as described for recurrent or persistent disease in the NCCN Guidelines for Head and Neck Cancers. For patients with equivocal PET/CT scan results in the neck, a prospective study suggests that a repeat PET/CT scan 4 to 6 weeks later may help identify those patients who can be safely observed without surgery to the neck.⁹⁹ These patients may also continue to be observed if the clinical examination is reassuring.

Long-Term Evaluation of Recurrent Disease

Recurrences in patients with H&N cancer tend to occur in the first 3 years following treatment, with more occurring earlier rather than later in this interval. There is little evidence to support imaging surveillance in the long-term (ie, >6 months following treatment) in patients who have negative imaging results,^{85,100} although delayed or late recurrences are more common in patients with HPV-related H&N cancer.¹⁰¹ Imaging should be prompted by new symptoms or physical examination findings. A meta-analysis including seven studies with 577 scans showed that FDG PET/CT showed high sensitivity (92%) and specificity (91%) values for detection of H&N cancer recurrence 12 months after treatment.¹⁰² However, a retrospective study including 1114 patients with H&N cancer showed that PET/CT scans conducted at 12 and 24 months after treatment completion become less equivocal with time.¹⁰⁰ Further, among patients with negative 3-month scans, there were no significant differences in subsequent survival outcomes in patients whose recurrences were detected through PET/CT versus those with clinically detected recurrences. Despite this, the danger of distant metastasis from occult or asymptomatic disease should be acknowledged. A single-institution retrospective study including 123 patients with treated H&N cancer showed that asymptomatic lesions were detected in 20% of patients, with half of these being thoracic lesions.¹⁰³

H&N cancer treatment can result in fibrosis and altered anatomy, which frequently leads to challenges in physical examination that may be

assisted by follow-up imaging. Ultimately, the plan for long-term surveillance should consider tumor site, stage, prognostic factors, presence of symptoms, and changes based on clinical examination. Neck ultrasound, which is widely available, inexpensive, safe, and accurate, may be used to evaluate suspected nodal disease. For areas difficult to visualize by clinical examination (ie, due to anatomy or areas obscured by treatment change), routine annual imaging using the pretreatment imaging modality (usually CT or MRI) may be indicated. The impact of annual screening for lung metastasis or synchronous lung cancer in patients with a heavy smoking history is an area in need of investigation. Annual low-resolution chest CT should be considered for these patients. Many clinicians obtain a chest x-ray for lung screening, but this is not supported by strong evidence due to limited sensitivity^{104,105} (see NCCN Guidelines for Lung Cancer Screening, available at www.NCCN.org). H&N RT treatment is associated with development of carotid artery stenosis,^{106,107} and RT dose to the carotid artery is associated with increased stroke risk.¹⁰⁸ There is currently insufficient evidence indicating that routine screening with carotid US impacts outcomes, but data are evolving in this area.

Treatment Principles

Head and Neck Surgery

All patients should be evaluated by an H&N surgical oncologist before treatment. In addition, it is critical that multidisciplinary evaluation and treatment be well coordinated. Minimally invasive surgery may be useful for decreasing morbidity.^{109,110} Use of robotic surgery is increasing in the United States. For H&N cancer surgery, transoral resection using robotic, endoscopic, or direct access surgery may offer advantages over conventional methods.¹¹¹⁻¹¹³ Postoperative hemorrhage is reported in 13% to 16% of patients who are treated with transoral robotic surgery (TORS).^{114,115} The risk of this complication can be reduced through use of appropriate surgical strategies (eg, transcervical arterial ligation). TORS is





associated with favorable QOL and swallowing outcomes, although outcome may vary depending on baseline function, T stage, and adjuvant treatment.^{116,117} Evaluation, integration of therapy, assessment of resectability, principles for primary tumor resection, margins, surgical management of the neck and the cranial nerves (VII, X–XII), management of recurrences, and principles for surveillance (including post-treatment neck evaluation) are discussed in the algorithm (see *Principles of Surgery* in the NCCN Guidelines for Head and Neck Cancers).^{118,119}

Neck Dissection

Historically, cervical lymph node (ie, neck) dissections have been classified as *radical* or *modified radical* procedures. The less radical procedures preserved the sternocleidomastoid muscle, jugular vein, spinal accessory nerve, or selective lymph node levels. The NCCN Panel prefers to classify cervical lymphadenectomy using contemporary nomenclature; thus, cervical lymph node dissections are classified as either *comprehensive* or *selective*.¹²⁰ A *comprehensive* neck dissection removes all lymph node groups that would be included in a classic radical neck dissection. Whether the sternocleidomastoid muscle, jugular vein, or spinal accessory nerve is preserved does not affect whether the dissection is classified as comprehensive. Depending on the site, comprehensive neck dissection is often recommended for N3 disease (see the algorithm for specific sites and *Neck Management* in *Principles of Surgery* in the NCCN Guidelines for Head and Neck Cancers).

Selective neck dissections have been developed based on the common pathways for spread of H&N cancers to regional nodes (see Figure 2).^{121,122} Depending on the site, selective neck dissection is often recommended for N0 disease (see the algorithm for specific sites and *Neck Management* in *Principles of Surgery* in the NCCN Guidelines for Head and Neck Cancers). To remove the nodes most commonly involved with metastases from the oral cavity, a selective neck dissection is

recommended that includes the nodes found above the omohyoid muscle (levels I–III and sometimes the superior parts of level IV).^{120,123} Similarly, to remove the nodes most commonly involved with metastases from the pharynx and larynx, a selective neck dissection is recommended that includes the nodes in levels II to IV and level V when appropriate.¹²⁰ SCCHN with no clinical nodal involvement rarely presents with nodal metastasis beyond the confines of an appropriate selective neck dissection (<10% of the time).^{124–126}

The chief role of selective neck dissections in these NCCN Guidelines is to determine which patients are candidates for possible adjuvant therapy (ie, systemic therapy/RT or RT), although selective neck dissections may be used as treatment when neck tumor burden is low.¹²⁷ In general, patients undergoing selective neck dissection should not have clinical nodal disease; however, selective neck dissection may prevent morbidity as opposed to comprehensive neck dissection in patients with low volume nodal disease, specifically in certain patients with N1–N2 disease.^{128–130} In patients with pathologically positive lymph nodes, radiation with or without chemotherapy should be considered and a decision should be made following multidisciplinary evaluation. In the NCCN Guidelines, patients with cervical node metastases who undergo operations with therapeutic intent are generally treated with cervical lymphadenectomy to remove all clinically positive nodes, other levels of the neck that may be at high risk for harboring metastasis, and non-lymphatic structures that are directly involved with cancer. Determining whether an ipsilateral or bilateral neck dissection is needed depends on location and the extent of the tumor, particularly for tumors that approach or involve the midline where bilateral lymphatic drainage is likely.¹¹⁸ When anatomic imaging and or ultrasound fine-needle aspiration (FNA) identify pathologic adenopathy bilaterally, both sides of the neck should be dissected.





Guidance on neck management following definitive RT or systemic therapy/RT treatment can be found in *Follow-Up Recommendations: Post Systemic Therapy/RT or RT Neck Evaluation* in the NCCN Guidelines for Head and Neck Cancers.

Postoperative Management of High-Risk Disease

Many factors influence survival and locoregional tumor control in patients with H&N cancers. The role of systemic therapy/RT in the postoperative management of the patient with adverse prognostic risk factors has been clarified by two separate multicenter randomized trials for patients with high-risk cancers of the oral cavity, oropharynx, larynx, or hypopharynx.^{131,132} A combined analysis of data from the two trials has been done.¹³³

The US Intergroup trial (RTOG 9501) randomly assigned patients with two or more involved nodes, positive margins, or extracapsular nodal spread of tumor to receive standard postoperative RT or the same RT plus cisplatin (100 mg/m² every 3 weeks for three doses).¹³² Note that long-term results from RTOG 9501 have been published.¹³⁴ The European trial (EORTC 22931) was designed using the same chemotherapy treatment and similar RT dosing but also included as high-risk factors the presence of perineural or perivascular disease and nodal involvement at levels IV and V from an oral cavity or oropharyngeal cancer.¹³¹ The RTOG trial showed statistically significant improvement in locoregional control and DFS but not OS, whereas the EORTC trial found significant improvement in survival and the other outcome parameters.

In a randomized phase III trial from a single institution in India, cisplatin 30 mg/m² weekly was compared to cisplatin 100 mg/m² every 3 weeks, when given concurrently with RT, in 300 patients with locally advanced SCCHN (93% in the adjuvant setting).¹³⁵ Two-year locoregional control was superior in patients randomized to receive cisplatin once every 3 weeks (73.1%), compared to patients randomized to receive weekly cisplatin

(58.5%) (hazard ratio [HR], 1.76; 95% CI, 1.11–2.79; $P = .014$). However, patients randomized to receive cisplatin once every 3 weeks developed more severe acute toxicities, compared to patients randomized to receive weekly cisplatin (84.6% vs. 71.6%, respectively; $P = .006$). The acute adverse events that were significantly more likely to have been reported in patients who received cisplatin once every 3 weeks were hyponatremia, leukopenia, neutropenia, and lymphocytopenia ($P < .001$ for all). A schedule using cisplatin at 50 mg intravenously weekly has also been shown to improve survival in the adjuvant setting in a randomized trial.¹³⁶

To better define risk, a combined analysis of prognostic factors and outcome from the RTOG 9501 and EORTC 22931 trials was performed. This analysis showed that patients in both trials with extranodal extension of tumor and/or positive resection margins benefited from the addition of cisplatin to postoperative RT. For those with multiple involved regional nodes without extranodal extension, there was no survival advantage.^{133,134} However, it is important to note that the combined analysis was considered exploratory by the authors.¹³³ These publications form the basis for the NCCN recommendations regarding adjuvant treatment.

In NCCN Member Institutions, most patients with extranodal extension with or without positive surgical margins receive adjuvant chemoradiotherapy after surgery.¹³⁶⁻¹⁴² The presence of other adverse risk factors—multiple positive nodes (without extranodal extension), perineural invasion, vascular invasion, lymphatic invasion, pT3 or pT4 primary, and oral cavity or oropharyngeal primary cancers with positive level IV or V nodes—are generally established indications for postoperative RT. Because patients with these other adverse features were also included in the EORTC 22931 trial that showed a survival advantage for patients receiving cisplatin concurrently with postoperative RT compared to RT alone, the NCCN Panel added a recommendation to consider

chemoradiation for these features.¹³¹ Performance status (PS) and physiologic reserve should be taken into consideration before recommending postoperative concurrent chemoradiotherapy in patients with high-risk pathology.

In the randomized phase II RTOG-0234 trial, two regimens in patients with stage III and IV SCCHN were compared: 1) adjuvant chemoradiotherapy with cetuximab and docetaxel; and 2) adjuvant chemoradiotherapy with cetuximab and weekly cisplatin ($N = 238$).¹⁴³ After a median follow-up of 4.4 years, patients randomized to receive docetaxel experienced a 31% reduction in DFS failure rate (HR, 0.69; 95% CI, 0.50–0.96; $P = .01$), and a 44% reduction in mortality (HR, 0.56; 95% CI, 0.39–0.82; $P = .001$). The randomized phase II/III RTOG 1216 trial is continuing to investigate docetaxel/cetuximab with postoperative RT, compared to cisplatin or docetaxel with postoperative RT (NCT01810913). For patients with high-risk adverse features following surgery (ie, extranodal extension and/or positive margins) who are ineligible for platinum therapy, docetaxel/cetuximab is a category 2B option for postoperative systemic therapy/RT.

Surgery for Relapsed/Refractory Disease

Patients with advanced carcinoma (any T, N2–3) who undergo nonsurgical treatment, such as concurrent chemotherapy and RT, need very close follow-up both to evaluate for local recurrence and to assess for ipsilateral or contralateral neck recurrence (see *Follow-up Recommendations* in the NCCN Guidelines for Head and Neck Cancers). For patients who do not have a complete clinical response to systemic therapy/RT, surgery plus neck dissection is recommended as indicated. However, all panel members emphasized that it may be difficult to detect local or regional recurrence due to radiation-related tissue changes, and this may result in a delayed diagnosis of persistent or recurrent disease.

Panel members also emphasized the increased risk of complications when surgery in patients with relapsed/refractory disease is attempted. Some of these patients may require microvascular free tissue transfer to reconstruct the surgical defect at the primary site. The patients undergoing neck dissection may develop complications related to delayed wound healing, skin necrosis, or carotid exposure. Laryngectomy may be indicated to obtain clear surgical margins or to prevent aspiration (eg, in patients with advanced oropharyngeal cancer). After laryngectomy for relapsed/refractory disease, patients may have a higher incidence of pharyngocutaneous fistula, pharyngeal and stomal stenosis, and other wound complications.¹⁴⁴ Flaps may be advantageous (either a free flap reconstruction of the laryngopharyngeal defect, or a myocutaneous flap to buttress the suture line if the pharynx can be closed primarily).

Head and Neck Radiation Therapy

RT for H&N cancers is increasingly complex. The availability and technical precision of techniques such as intensity-modulated RT (IMRT) or intensity-modulated proton therapy (IMPT) have each markedly increased. However, a thorough understanding of the natural history, anatomy, clinical circumstances, and imaging of specific disease conditions continues to guide the use of radiation as primary or adjuvant treatment.

Principles regarding radiation prescriptions and techniques as described in the NCCN Guidelines for Head and Neck Cancers are not all-inclusive. The planning and delivery of RT are rapidly improving, and these technological advances provide much opportunity for variations and individualization in targeting and dose delivery, obviating traditional notions of *standard* fields and targets. Guidelines from the American College of Radiology describe basic technical specifications (<http://www.acr.org/Quality-Safety>). Furthermore, major consensus contouring guidelines for treatment of H&N cancers are available for reference, especially for patients who are treated without surgery.^{145,146}



When radiation is given with definitive intent, the dosages prescribed for gross disease are fairly standard, usually in the range of 70 Gy (at approximately 2 Gy/fraction/day) for the following sites: lip, oral cavity, nasopharynx, oropharynx, hypopharynx, glottic larynx, supraglottic larynx, occult primary, salivary gland tumors, and MM. A second dose (often approximately 60 Gy, but varies) may be used to cover volumes considered at the highest risk for microscopic spread, while a lower dose (often approximately 50 Gy, but varies) is used for volumes treated electively with low risk for microscopic spread.

Although several palliative RT regimens are provided, no single regimen is preferred;^{147,148} specific regimens vary widely among NCCN Member Institutions. Any palliative RT regimen that might cause severe toxicities should be avoided. More hypofractionated regimens may be useful for patients with limited life expectancy. For example, a common version of the QUAD SHOT regimen consists of a dose of 44.4 Gy, delivered in 12 fractions over three cycles, with each cycle separated by 2 to 3 weeks.¹⁴⁹

Radiation Doses

Selection of an exact radiation dose prescription and schedule of delivery depends on the primary tumor and neck node size, whether altered fractionation is used, and clinical circumstances, including whether concurrent systemic therapy will be used (see *Principles of Radiation Techniques* in the NCCN Guidelines for Head and Neck Cancers and see the individual *Principles of Radiation Therapy* for each primary site). The dose may need to be decreased if it is prescribed very near an adjacent organ at risk (eg, brain, cochlea, optic chiasm and nerves, spinal cord). In these cases, precise target definition and delineation is crucial, and on-treatment imaging should be used to ensure accurate radiation delivery. Anatomical changes (eg, rapidly shrinking tumors, changes in air cavities, significant weight loss) may necessitate repeat imaging and treatment replanning.

When treating definitively using conventional fractionation, the primary tumor and involved lymph nodes (ie, high-risk sites) generally require a total of 66 Gy (2.0–2.2 Gy/fraction) to 70 Gy (2.0 Gy/fraction).¹⁵⁰⁻¹⁵³ For areas considered highly sensitive to radiation, such as neural structures, some clinicians feel that the fractionation should be slightly modified (eg, <2.0 Gy/fraction for at least some of the treatment) to minimize toxicity; in these cases, additional fractions can be added depending on clinical circumstances to increase the total physical dose. For instance, a hyperfractionated schedule allows gross disease to be prescribed a dose up to 81.6 Gy (at 1.2 Gy/fraction); hyperfractionation has been used for situations when tumor is abutting brain or optic structures.^{150,151} Care must be taken if prescribed doses exceed 72 Gy using conventional fractionation (2.0 Gy/fraction), as this may lead to unacceptable rates of normal tissue injury; however, these data were collected in the era prior to advanced techniques such as IMRT or IMPT.^{150,154} In contrast, when using conventional fractionation, elective irradiation to low-risk and intermediate-risk sites is usually prescribed at 44 Gy (2.0 Gy/fraction) to 63 Gy (1.6–1.8 Gy/fraction), depending on the estimated risk of tumor involvement, and on whether 3D conformal RT (3D-CRT) or IMRT is used. For 3D-CRT and sequential plans using IMRT, a range of 44–50 Gy (2.0 Gy/fraction) is often suggested.^{155,156} For simultaneous integrated boost (SIB) IMRT, a range of alternative doses from 54–63 Gy (1.6–1.8 Gy/fraction) can be used depending on the fractionation schedule and the risk of tumor involvement in the area where the dose is prescribed.¹⁵⁶⁻¹⁵⁸ In definitive RT, the delivery of six fractions per week is a widely accepted, mildly accelerated schedule, especially if chemotherapy is not prescribed concurrently.¹⁵² Hypofractionation has been reported in some single institutional experiences and clinical trials,^{148,149,159,160} but a lack of high-level randomized comparator data and concerns about the possibility of long-term late toxicity have limited its widespread adoption to date.



Postoperative irradiation is recommended based on stage, histology, and surgical-pathologic findings. In general, postoperative RT is recommended for selected risk factors, including advanced T-stage, depth or extent of invasion, multiple positive nodes, or perineural/lymphovascular invasion. High doses of postoperative RT alone (eg, 66 Gy) and/or systemic therapy/RT are recommended for the high-risk features of extranodal extension and/or positive margins.^{133,134,153} Particularly for these high-risk cases, the preferred maximum elapsed time interval between surgical resection and the start of postoperative RT is 6 weeks or less.

Postoperative radiation fractionation schedules tend to be similar (60–66 Gy at 2 Gy/fraction) whether or not systemic therapy is administered concurrently with postoperative RT. Hypofractionation may be considered for patients who are not good candidates for an extended course of several weeks of RT due to comorbidities, but this should be carefully considered as late effects are a particular concern in the postoperative population.

Fractionation in RT Alone

No single fractionation schedule has proven to be best for all tumors. Data strongly indicate that SCCHN can grow rapidly and may compensate for RT-induced cell loss through the mechanism of accelerated repopulation.^{161,162} Especially in the RT-alone setting, schedules delivering at least 1000 cGy per week to gross disease are recommended,¹⁶³⁻¹⁶⁵ with the exception of salivary gland tumors, which may have slower cell kinetics. Trials in early-stage glottic laryngeal cancer have shown higher recurrence rates with daily fraction sizes less than 200 cGy where the cumulative weekly dose is less than 1000 cGy.^{166,167}

Two large randomized trials from Europe have reported improved locoregional control using altered fractionation as compared to conventional fractionation, when concurrent chemotherapy is not given. The EORTC protocol 22791 compared hyperfractionation (1.15 Gy twice

daily, or 80.5 Gy over 7 weeks) with conventional fractionation (2 Gy once daily, or 70 Gy over 7 weeks) in the treatment of T2, T3, N0–1 oropharyngeal carcinoma excluding base of tongue primaries. At 5 years, a statistically significant increase in local control was observed in the hyperfractionation arm (38% vs. 56%; $P = .01$) and no increase in late complications was observed.¹⁶⁸ A long-term follow-up analysis has also shown a small survival advantage for hyperfractionation ($P = .05$).¹⁶⁹ Another EORTC protocol (22851) compared accelerated fractionation (1.6 Gy 3 times daily, or 72 Gy over 5 weeks) with conventional fractionation (1.8–2.0 Gy once daily, or 70 Gy over 7–8 weeks) in various intermediate to advanced H&N cancers (excluding cancers of the hypopharynx). Patients in the accelerated fractionation arm had significantly better locoregional control at 5 years ($P = .02$). Disease-specific survival (DSS) showed a trend in favor of the accelerated fractionation arm ($P = .06$). However, acute and late toxicity were increased with acceleration, raising questions about the net advantages of accelerated fractionation.¹⁷⁰

The RTOG reported the results of a four-armed, phase III, randomized clinical trial (RTOG 90-03) comparing hyperfractionation and two variants of accelerated fractionation versus standard fractionation.^{150,151,171} After 2 years of follow-up, both accelerated fractionation using a concomitant boost (AFX-C) and hyperfractionation were associated with improved locoregional control and DFS compared with standard fractionation. However, acute toxicity was increased with both of these regimens. However, no significant difference was shown in the frequency of grade 3 or worse late effects at 6 to 24 months after treatment start, among the various treatment groups. Long-term follow-up confirmed a statistically significant improvement in locoregional control and OS with hyperfractionation compared to standard fractionation.¹⁵¹

The MARCH meta-analysis, including individual patient data from 15 randomized trials, analyzed the effect of hyperfractionated or accelerated





RT on survival of patients with H&N cancers.¹⁷² Standard fractionation constituted the control arm in all of the trials in this meta-analysis.¹⁵² An absolute survival benefit for altered fractionation of 3.4% at 5 years (HR, 0.92; 95% CI, 0.86–0.97; $P = .003$) was reported. This benefit, however, was limited to patients younger than 60 years.¹⁷² Hyperfractionation was associated with a benefit of 8% after 5 years.¹⁷³ An update to the MARCH meta-analysis, including data from 33 trials, continued to show a survival benefit of hyperfractionation, compared to standard fractionation (HR, 0.83; 95% CI, 0.74–0.92; $P < .001$), in patients with locally advanced SCCHN.¹⁷⁴

Consensus on the optimal use of altered fractionation schedules using either concomitant boost or hyperfractionation for stage III or IV oral cavity, oropharynx, supraglottic larynx, and hypopharyngeal squamous cell cancers has not yet emerged among NCCN Member Institutions.^{172,175,176} Furthermore, using altered fractionation in conjunction with most concurrent systemic agents remains controversial.

Fractionation in Concurrent Chemoradiation

Panel members generally agree on conventionally fractionated radiation in combination with most concurrent systemic therapies in the definitive treatment setting. Most published studies have used conventional fractionation (at 2.0 Gy/fraction to a typical dose of 70 Gy in 7 weeks) with single-agent high-dose cisplatin (given every 3 weeks at 100 mg/m²).³² Other fraction sizes (eg, 1.8 Gy/fraction), other dosing schedules of cisplatin (eg, weekly), other single concurrent agents, concurrent multiagent systemic therapy, and altered fractionation schedules with concurrent systemic therapy have been evaluated alone or in combination. Numerous trials have shown that altered fractionation and concurrent chemotherapy are more efficacious than altered fractionation alone.¹⁷⁶⁻¹⁷⁸ However, conversely, the GORTEC 99-02 trial reported that altered fractionation did not improve outcomes when compared with conventional

fractionation given with concurrent chemotherapy.^{179,180} Similarly, RTOG 0129 assessed accelerated fractionation with two cycles of concurrent cisplatin versus standard fractionation with three cycles of concurrent cisplatin. There was no significant difference in OS between the two arms,^{32,181,182} indicating that accelerated fractionation is not clearly more efficacious than conventional fractionation in the setting of concurrent chemotherapy.

Concurrent chemoradiation increases acute toxicity compared to radiation alone, although an increase in late toxicity beyond that caused by RT alone is less clearly established.¹⁸³⁻¹⁸⁵ Altered fractionation and/or multiagent systemic therapy may further increase the toxicity burden.¹⁸⁶ For any chemotherapeutic approach, close attention should be paid to published reports for the specific chemotherapy agent, dose, and schedule of administration. Chemoradiation should be performed by an experienced team and should include state-of-the-art supportive care.

Radiation Techniques

IMRT

Using contemporary computer-based planning and radiation delivery, the intensity of the radiation beam can be modulated to decrease doses to normal structures with minimal compromise of the doses to the cancer targets.^{187,188} Over the last 15 years, IMRT has displaced older techniques in the treatment of most H&N malignancies.¹⁸⁹⁻¹⁹⁶ IMRT is a highly advanced form of CRT permitting more precise cancer targeting while reducing dose to normal tissues.^{156,197-200}

IMRT dose painting, also known as SIB, refers to the method of assigning different dose levels to different anatomic areas. These areas are all simultaneously irradiated within the same treatment fraction but receive different prescribed doses (eg, 2.0 Gy/fraction to gross tumor, 1.6 Gy/fraction to neck at risk for microscopic tumor, <1.0 Gy/fraction to





parotid gland) resulting in different total doses to the different targets (eg, 70 Gy, 56 Gy, <26 Gy).^{201,202} Although dose painting has been used to improve the specificity of radiation delivery to tumors and thereby reduce unwanted radiation of uninvolved areas, hot spots associated with higher toxicity can occur within large tumor targets due to the increasing heterogeneity of dose distribution that occurs when prescribing to large volumes.^{202,203} An alternative to the dose painting or SIB approach is to create two plans, one irradiating widely to a low dose and one boosting specific areas to a higher dose; the boost plan may be delivered after completion of the initial plan, or the two plans may be delivered on the same day as separate fractions in twice-daily schemas (see *Principles of Radiation Techniques* in the NCCN Guidelines for Head and Neck Cancers).^{152,199,204,205} A meta-analysis including seven studies (n = 1049) showed no significant difference in survival outcomes or grade 3 or higher adverse events between SIB-IMRT and sequential boost-IMRT.²⁰⁶

IMRT is now widely used in H&N cancers and is the predominant technique used at NCCN Member Institutions.^{207,208} OS may be similar between patients treated with IMRT and those receiving conventional 3D-RT,^{189,209-211} but both are superior to older 2D techniques. For example, a prospective Korean study showed that 3D and IMRT techniques were superior to 2D radiation for both PFS and OS in patients with NPC, and IMRT was associated with improved survival in multivariate analysis, particularly in T3–T4 tumors.²¹² However, IMRT has been clearly proven to reduce long-term toxicities. Xerostomia is a common long-term side effect of RT, which can be ameliorated with use of IMRT, drug therapy (eg, pilocarpine, cevimeline), salivary substitutes, and other novel approaches (eg, surgical relocation of submandibular gland).^{194,213-217} Importantly, xerostomia has decreased due to the transition from older 2D and 3D radiotherapy techniques to IMRT.^{189,191} Numerous phase II and III studies show that IMRT decreases late toxicity (xerostomia) without compromising

tumor control for nasopharyngeal, oropharyngeal, sinonasal, and other sites.

Multiple randomized phase III trials support the clinical benefits of IMRT in H&N cancers with regard to the reduction in xerostomia. Pow et al evaluated treatment of early-stage NPC with conventional RT techniques versus with IMRT.²¹⁴ The results showed a statistical improvement in salivary flow and in patient-reported QOL parameters.²¹⁴ In the study by Kam et al, patients with NPC were randomly assigned to either IMRT or conventional 2D-RT.¹⁹⁴ At 1 year after treatment, patients in the IMRT arm had significantly lower rates of clinician-rated severe xerostomia than patients in the 2D-RT arm (39.3% vs. 82.1%; $P = .001$). Salivary flow rates were also higher with IMRT. The mean parotid dose was 32 Gy in the IMRT group and 62 Gy in the conventional group. Although a trend for improvement in patient-reported dry mouth was observed after IMRT, recovery was incomplete and there was no significant difference in patient-reported outcomes between the two arms. The authors concluded that other salivary glands may also be important and merit protection. Finally, data from a phase III randomized trial in the United Kingdom (PARSPORT) indicate that IMRT decreases xerostomia when compared with conventional RT in patients with non-NPC cancers.¹⁸⁹ In this trial, patients with T1–T4, N0–N3, M0 disease were treated to a total dose of 60 or 65 Gy in 30 fractions either with conventional RT (ie, parallel opposed 3D technique) or with IMRT; 80 patients with oropharyngeal and 14 patients with hypopharyngeal tumors were included. Grade 2 or worse (LENT-SOMA scale) xerostomia 2 years after treatment was seen in 83% of patients receiving conventional RT versus 29% of patients in the IMRT group ($P < .0001$). No differences were seen in the rates of locoregional control or survival. A fourth trial, GORTEC 2004-01, showed that dose-escalated IMRT (75 Gy in 35 fractions followed by a sequential boost of 25 Gy in 10 fractions), delivered concurrently with cisplatin, reduced xerostomia in patients with locally advanced SCCHN, compared to 3D RT





(70 Gy in 35 fractions followed by a sequential boost of 20 Gy in 10 fractions) delivered concurrently with cisplatin (23% vs. 63%, respectively, after 1 year, and 11% vs. 45%, respectively, after 3 years).²¹⁸ Locoregional control (LRC) did not significantly differ between the two study arms.

IMRT likely reduces other long-term toxicities due to decreased radiation doses to structures such as pharyngeal constrictors, larynx, temporal lobes, mandible, auditory structures (including cochlea), and optic structures.^{157,194,214,219-224} IMRT is particularly useful in avoiding excess radiation of the optic pathway in patients with sinonasal malignancies.²¹⁹ Retrospective analyses including 2993 patients who received RT for treatment of H&N cancer showed that patients who received IMRT had a shorter duration of feeding tube placement, compared to those who received 3D-RT ($P = .03$).²²⁵ However, the randomized phase III COSTAR trial did not show that cochlear-sparing IMRT significantly reduced hearing loss in patients with parotid tumors, compared to 3D-CRT.²²⁴ One caveat is that additional care must be taken when using IMRT as it can create unanticipated toxicities to organs unexpectedly radiated in the beam path; a careful and informed examination of all organs potentially affected by these novel distributions of the radiation dose is mandatory.^{226,227}

Proton Beam Therapy

At present, proton therapy is the predominant particle therapy under active clinical investigation in the United States.²²⁸⁻²³¹ Proton therapy has been reported in the treatment of skull base tumors, oropharyngeal cancers, sinonasal malignancies, adenoid cystic carcinomas, and MMNs.²³²⁻²⁴⁰ Proton therapy has typically been used to treat patients with the most challenging disease configurations, for which other RT options were not felt to be safe or of any benefit.^{235,241,242}

Data supporting the use of proton beam therapy (PBT) come mainly from nonrandomized institutional reports and a small number of systematic reviews. A systematic review and meta-analysis of non-comparative

observation studies concluded that patients with malignant diseases of the nasal cavity and paranasal sinuses who received proton therapy appeared to have better outcomes than those receiving photon therapy.²⁴³ A review of proton therapy in patients with H&N cancers included 14 retrospective reviews and four prospective nonrandomized studies.²²⁹ The 2- to 5-year local control rates were as low as 17.5% for T4 or recurrent paranasal sinus cancers and as high as 95% for other types of tumors.

In institutional series, the reported outcomes for proton therapy have included good locoregional control, freedom from distant metastasis, and acceptable toxicity.^{229,237,240,244-247} PBT may be associated with even greater normal tissue sparing without sacrificing target coverage, which is hypothesized to be associated with reduced toxicity compared to IMRT.²⁴⁴

However, the planning and delivery of PBT continues to develop, and occasional fatal outcomes have been reported with proton therapy, including a small number of deaths secondary to brainstem injury in children.²⁴⁸⁻²⁵⁰ In general, clinicians have reported low rates of serious toxicities when using strict dose limits for proton therapy.^{241,251} In patients who have tumors that are periorbital in location and/or invade the orbit, skull base, and/or cavernous sinus, and/or tumors that extend intracranially or exhibit extensive perineural invasion, highly conformal dose distributions are crucial, and proton therapy may provide certain unique advantages. In patients with these types of tumors who are being treated with curative intent and/or have long life expectancies, PBT may offer the opportunity for lower late-onset toxicities.

As described above, nonrandomized institutional reports and a small number of systematic reviews have shown that PBT is safe to use in a controlled setting. However, without high-quality prospective comparative data, it is premature to conclude that proton therapy has been established as superior to other modern radiation techniques such as IMRT, particularly with regard to tumor control. An accurate comparison of





benefits to other RT options would ideally take place in the controlled setting of randomized clinical trials. Given the unique abilities of PBT to treat more difficult tumors, randomized trials may not be possible for some scenarios. In these cases, an alternative approach may be to develop prospectively maintained databases to raise the quality of institutional reports of clinical experiences.²⁵⁰ In cancers of the oropharynx, supraglottic larynx, paranasal sinus, and salivary glands, as well as MM, and unknown primary tumors of the H&N, the panel agrees that proton therapy can be considered when normal tissue constraints cannot be met by photon-based therapy. The panel supports ongoing efforts to develop models to predict which patients would benefit the most from proton therapy and the development of higher-level and/or randomized data demonstrating greater efficacy or meaningful QOL gains potentially achieved with PBT.

Brachytherapy

Brachytherapy is a uniquely conformal modality that is considered to be effective and safe when delivered by an experienced team of practitioners. Brachytherapy is now necessary less often because of improved local control and lower toxicities obtained with IMRT with or without systemic therapy. However, brachytherapy still has an important role in cancers of the lip and oral cavity (see *Cancer of the Oral Cavity [Including Mucosal Lip: Principles of Radiation Therapy]* in the NCCN Guidelines for Head and Neck Cancers).²⁵² Brachytherapy may have a role in other select clinical scenarios such as reirradiation, as a boost for highly refractory disease or a positive surgical margin, or when extremely conformal radiation delivery is needed to a very well-defined tumor location; these are unique situations arising from challenging clinical circumstances and limited availability of head and neck brachytherapy expertise.

Stereotactic Body Radiation Therapy

Stereotactic body RT (SBRT) is an advanced technique of external beam RT (EBRT) that delivers large ablative doses of radiation in a limited number of fractions. Advantages of SBRT include shorter treatment time, promising local control rates, and higher but acceptable toxicity depending on the specific location treated.²⁵³ There is currently insufficient evidence to recommend SBRT for treatment of H&N cancers, but the NCCN Panel acknowledges that it might be beneficial in the settings of re-irradiation, palliation, or for older adults.²⁵⁴⁻²⁵⁶ Careful anticipation of toxicity is especially important in planning the delivery of this modality to a patient. SBRT has been delivered in conjunction with systemic therapy but caution is advised due to the relatively limited experience with combining these modalities.

Follow-up After RT

For patients whose cancer has been treated with RT, the recommended follow-up (see *Follow-up Recommendations* in the NCCN Guidelines for Head and Neck Cancers) includes an assessment of thyroid function (ie, the thyroid-stimulating hormone [TSH] level should be determined every 6–12 months) and surveillance-oriented physical examination, symptom assessment and supportive care, and/or imaging as clinically warranted. Increased TSH levels have been detected in 20% to 25% of patients who have received neck irradiation.²⁵⁷⁻²⁵⁹ Changes in TSH may indicate thyroid gland dysfunction or hypopituitarism if the skull base was irradiated.

Systemic Therapy for Locally Advanced Squamous Cell Carcinoma of the Head and Neck

Treatment that includes systemic therapy of H&N cancers is recommended for locoregionally advanced and metastatic disease. This section describes systemic therapy for locally advanced SCCHN with concurrent or sequential RT-based treatment. Next-generation sequencing (NGS) genomic profiling for biomarker identification of actionable





alterations may be considered to guide treatment options. For detailed recommendations on combination and single-agent systemic therapy for metastatic (M1) disease (without surgery or RT treatment), see the section below under *Very Advanced Head and Neck Cancers*. Systemic therapy/RT for locoregionally advanced nasopharyngeal cancer is described below under *Cancer of the Nasopharynx*.

Primary Systemic Therapy with Concurrent RT

Randomized trials^{136,260-268} and meta-analyses²⁶⁹⁻²⁷³ showed significantly improved OS, DFS, and locoregional control when a systemic therapy and RT regimen (concomitant or, less commonly, sequential) was compared with RT alone for locally advanced disease. Limited data are available comparing the efficacy of different chemoradiotherapy regimens.

High-dose cisplatin plus RT is the most studied effective systemic therapy/RT regimen and typically uses conventional fractionation or RT at 2.0 Gy per fraction to 70 Gy administered over 7 weeks with concurrent cisplatin 100 mg/m² given every 3 weeks for up to three doses.^{153,260} Because of perceived lower toxicity, low-dose once-a-week cisplatin has been studied. A randomized phase III trial compared cisplatin 30 mg/m² given once weekly to high-dose cisplatin, both given with RT to patients with locally advanced SCCHN.¹³⁵ The primary endpoint was locoregional control. Most patients (93%) received study treatment in the adjuvant setting. The 2-year locoregional control rate was 58.5% in the weekly cisplatin arm and 73.1% in the high-dose cisplatin arm ($P = .014$). Acute toxicities of grade 3 or greater were less common in the weekly arm compared to the high-dose cisplatin arm (71.6% vs. 84.6%; $P = .006$). Based on these data, high-dose cisplatin with RT is the preferred systemic therapy/RT regimen for locally advanced SCCHN. However, if the clinician has a patient-specific concern about the toxicity of high-dose cisplatin, a weekly low-dose cisplatin regimen (at 40 mg/m²/week) may be substituted, or other better tolerated regimens, although the categories of evidence for

these regimens are lower than for high-dose cisplatin. In the absence of confirmatory and mature prospective comparison trials, it is unclear whether weekly cisplatin is either less toxic or equally efficacious as high-dose cisplatin.

Epidermal growth factor receptor (EGFR) overexpression is common in SCCHN and is associated with poor survival outcomes.^{274,275} Bonner et al randomly assigned 424 patients with locally advanced stage III–IV squamous cell carcinomas of the hypopharynx, oropharynx, and larynx to receive definitive RT with or without cetuximab.²⁷⁶ Locoregional control and median OS (49 vs. 29.3 months; $P = .03$) were significantly improved in patients treated with RT and cetuximab compared to RT alone. Five-year OS was 45.6% in patients treated with RT and cetuximab and 36.4% in patients who received RT alone (HR, 0.73; 95% CI, 0.56–0.95; $P = .018$).²⁷⁷

The randomized phase III RTOG 0522 trial showed that the addition of cetuximab to cisplatin and RT did not significantly improve OS, compared to cisplatin and RT, in patients with stage III or IV SCCHN and, importantly, was more toxic.²⁷⁸ In the phase III GORTEC 2007-01 trial, cetuximab combined with carboplatin/5-FU and RT was compared to cetuximab and RT.²⁷⁹ Three-year PFS (52.3% vs. 40.5%, respectively; HR, 0.73; 95% CI, 0.57–0.94; $P = .015$) and locoregional failure (21.6% vs. 38.8%, respectively; HR, 0.54; 95% CI, 0.38–0.76; $P < .001$) rates were better with the combination regimen, but OS and distant metastases rates were not significantly improved. Grade 3 or 4 mucositis (73% vs. 61%, respectively; $P = .014$) and hospitalization for toxicity (42% vs. 22%, respectively; $P < .001$) were more prevalent in patients who received cetuximab combined with carboplatin/5-FU and RT. Cetuximab combined with chemoradiation is not recommended as treatment for SCCHN.

In three randomized phase III trials, cetuximab and RT was compared to cisplatin and RT as a deintensification treatment strategy for HPV-positive





locally advanced oropharyngeal cancer, but cetuximab and RT proved to be inferior to cisplatin (in terms of OS) and was not better tolerated.^{280,281} In the RTOG 1016 non-inferiority trial, 849 patients with locally advanced HPV-positive oropharyngeal cancer were randomized to receive accelerated IMRT with either cetuximab or cisplatin.²⁸⁰ After a median follow-up of 4.5 years, the cetuximab arm did not meet the criterion for noninferiority (based on 5-year OS). Five-year OS was 77.9% for the cetuximab arm and 84.6% for the cisplatin arm. PFS and risk of locoregional failure were significantly worse in the cetuximab arm compared to the cisplatin arm (HR, 1.72; 95% CI, 1.29–2.29; $P < .001$ for PFS; HR, 2.05; 95% CI, 1.35–3.10; $P < .001$ for locoregional failure), with 5-year PFS and locoregional failure rates being 67.3% and 17.3% for the cetuximab arm, and 78.4% and 9.9% for the cisplatin arm, respectively. In the randomized phase III De-ESCALaTE HPV trial, cetuximab and RT was compared to cisplatin and RT in 334 patients with locally advanced p16-positive oropharyngeal squamous cell carcinoma.²⁸¹ Patients given cisplatin and RT had significantly better 2-year OS (97.5% vs. 89.4%, respectively; HR, 5.0; 95% CI, 1.7–14.7; $P = .001$) and a lower recurrence rate (6.0% vs. 16.1%, respectively; HR, 3.4; 95% CI, 1.6–7.2; $P < .001$) compared to patients given cetuximab and RT. In the multicenter TROG 12.01 trial, 189 patients with intermediate-risk HPV-positive oropharyngeal cancer were randomized to receive 70 Gy RT with either weekly cisplatin (40 mg/m²/week) or cetuximab.²⁸² The 3-year failure free survival was 93% in the RT/cisplatin arm and 80% in the RT/cetuximab arm ($P = .015$). These three phase III trials demonstrated that cetuximab and RT was inferior to cisplatin and RT in patients with HPV-positive oropharyngeal cancer.²⁸⁰⁻²⁸² When concurrent systemic therapy/RT is recommended for treatment of locoregionally advanced p16-positive cancer of the oropharynx, the panel asserts that high-dose cisplatin is the preferred systemic agent, although weekly cisplatin is also an option. An NRG trial is currently in progress for comparing high-dose cisplatin to weekly cisplatin in locally advanced SCCHN (NCT05050162).

Induction Chemotherapy

The role of induction chemotherapy in the management of locally advanced SCCHN has generated considerable discussion and debate within the NCCN Panel. The lack of consensus among NCCN Member Institutions despite the extensive discussion is illustrated by the category 3 recommendation (ie, major disagreement) for induction chemotherapy for the management of locoregionally advanced p16-negative and p16-positive oropharyngeal cancer. However in other sites of disease (glottic and supraglottic larynx and hypopharynx), category 2A and 2B recommendations for induction chemotherapy are based on the update from the RTOG 91-11 trial.²⁸³ For selected patients with hypopharyngeal and laryngeal cancers (with less than T4a in extent, for which total laryngectomy is indicated), induction chemotherapy—used as part of a larynx preservation strategy—is listed as a category 2A designation.

Panel members feel that induction chemotherapy should only be administered at sites with expertise in these regimens because of challenges associated with appropriate patient selection and management of treatment-related toxicities.²⁸⁴ Residual toxicity from induction chemotherapy may complicate the subsequent delivery of definitive RT or systemic therapy/RT.

A summary of the data helps provide perspective on the NCCN Panel's recommendations. Most randomized trials comparing induction chemotherapy followed by RT and/or surgery to locoregional treatment alone did not show an improvement in OS with the incorporation of induction chemotherapy.²⁷¹ However, in some studies, a lower rate of distant metastases was noted with induction chemotherapy.²⁸⁵ Also, a correlation was noted between response to induction chemotherapy and durable disease control with subsequent RT.^{285,286} Thus, the hypothesis was developed that induction chemotherapy could facilitate organ preservation, avoid morbid surgery, and improve QOL of patients although





OS was not improved. Because total laryngectomy is among the procedures most feared by patients,²⁸⁷ larynx preservation was the focus of initial studies of induction chemotherapy.

Two randomized studies—the Veterans Affairs (VA) Laryngeal Cancer Study Group trial in advanced larynx cancer and the EORTC trial in advanced hypopharynx cancer—established the role of induction cisplatin/5-FU followed by definitive RT in responding patients as an alternative treatment to total laryngectomy and postoperative RT, offering potential larynx preservation without compromise in OS (see *Cancer of the Larynx* and *Cancer of the Hypopharynx* in this Discussion).^{285,286} Yet even in this setting, the role of induction chemotherapy decreased with time. Randomized trials and related meta-analyses indicated that concurrent systemic therapy/RT (with cisplatin being the best-studied agent) offered superior locoregional tumor control and OS compared to RT alone,^{260,263-265,267,269,270,272,273} and shorter duration of therapy compared to induction therapy followed by radiation. Meta-analyses reported that concurrent systemic therapy/RT was more efficacious than an induction chemotherapy strategy.^{271,288} In the larynx preservation setting, the Intergroup 91-11 trial compared RT alone, concurrent cisplatin/RT, and induction cisplatin/5-FU followed by RT; all arms offered surgery for locally relapsed/refractory disease. The concurrent cisplatin/RT arm had the highest larynx preservation rate (see *Cancer of the Larynx* in this Discussion).²⁸⁹ Long-term follow-up of the 91-11 trial confirmed that concomitant systemic therapy/RT improved the larynx preservation rate and that induction chemotherapy was not superior to RT alone.²⁸³ However, OS did not differ among the three treatment arms.

Nonetheless, interest in the role of induction chemotherapy endures for several reasons. First, advances in surgery, RT, and concurrent systemic therapy/RT have yielded improvements in locoregional control; thus, the role of distant metastases as a source of treatment failure has increased

and induction chemotherapy allows greater drug delivery for this purpose.^{290,291} Second, clinicians have increasing concern regarding the long-term morbidity of concurrent systemic therapy/RT, and thus have an interest in exploring alternative approaches that might have a more favorable long-term side effect profile.²⁹² Finally, a more effective triplet induction chemotherapy regimen was identified compared to the standard cisplatin/5-FU used in the induction trials of the 1980s and 1990s, and analyzed in the related meta-analyses. Three phase III trials compared induction cisplatin plus 5-FU with or without the addition of a taxane (docetaxel or paclitaxel) followed by the same locoregional treatment in both groups. Results showed significantly improved outcomes (response rates, DFS, or OS, depending on the trial) for patients in the three-drug induction group compared to those receiving two drugs (cisplatin plus 5-FU).²⁹³⁻²⁹⁶ A randomized phase III trial in the larynx preservation setting similarly showed superior larynx preservation outcome when induction docetaxel/cisplatin/5-FU (TPF) and cisplatin/5-FU were compared.^{297,298} A meta-analysis including five randomized controlled trials (RCTs) ($N = 1772$) showed that the TPF induction chemotherapy regimen, compared to cisplatin plus 5-FU, was associated with reduced risk of death (HR, 0.72; 95% CI, 0.63–0.83; $P < .001$) and greater reductions in progression (HR, 0.78; 95% CI, 0.69–0.87; $P < .001$), locoregional failure (HR, 0.79; 95% CI, 0.66–0.94; $P = .007$), and distant failure (HR, 0.63; 95% CI, 0.45–0.89; $P = .009$).²⁹⁹

Whether adding induction chemotherapy to concurrent chemoradiation results in a clear advantage in OS continues to be unclear.³⁰⁰⁻³⁰² Both the DeCIDE and the PARADIGM trials did not convincingly show a survival advantage with the incorporation of induction chemotherapy.^{301,302} In patients with stage III or IV SCCHN, a randomized phase II study compared induction TPF followed by concurrent cisplatin/5-FU with RT versus concurrent cisplatin/5-FU with RT alone. A higher radiologic complete response rate was reported with the incorporation of induction





chemotherapy.³⁰³ Results from a larger follow-up study suggest a survival advantage.³⁰⁴

Other induction chemotherapy regimens have been evaluated in phase II trials. The ECOG-ACRIN trial (E2303) showed promising results in terms of primary site response and survival for cetuximab, paclitaxel, and carboplatin as induction chemotherapy, followed by systemic therapy/RT with the same drug regimen in patients with stage III or IV SCCHN ($N=74$),³⁰⁵ but the incremental benefit of induction chemotherapy requires validation using randomized design. Two phase II studies evaluated the feasibility of TPF with cetuximab followed by systemic therapy/RT or RT alone.^{306,307} The DeLOS-II trial showed that TPF followed by RT, with cetuximab administered throughout, was feasible but not superior to TPF and subsequent RT without cetuximab.³⁰⁶ An EORTC trial evaluating this induction regimen followed by systemic therapy/RT was stopped prematurely due to numerous serious adverse events.³⁰⁷

There is a lack of consensus regarding the most appropriate systemic therapy/RT regimen to be administered following induction chemotherapy.³⁰⁸ Panel members agree that weekly carboplatin is a reasonable agent to use with concurrent RT.³⁰¹ Intent-to-treat analyses from the randomized phase II TREMPIN study showed no significant difference in larynx preservation rate at 3 months in patients with locally advanced larynx or hypopharynx cancers who received either cisplatin (95%) or cetuximab (93%) with concurrent RT following induction TPF.³⁰⁹ Although surgery for persistent disease was feasible only in patients who received cetuximab with RT following TPF, rate of treatment failure was lower in patients who received cisplatin with RT. Long-term results of this trial showed no significant differences between the study arms for 5-year OS, 5-year LCR, and 5-year laryngo-esophageal dysfunction-free survival.³¹⁰ There were also no significant differences in toxicities, although late grade III–IV toxicities tended to be more common in the cetuximab

arm, compared to the cisplatin arm (96.1% vs. 86.2% respectively; $P=.10$). Results of the phase III GORTEC 2007-02 trial, in which 370 patients with bulky nodal disease (N2b, N2c, or N3) were randomized to receive carboplatin/5-FU with concurrent RT or TPF followed by cetuximab/RT, showed no significant differences between the study arms for survival outcomes and local control.³¹¹ There was a trend towards a lower rate of distant metastases in the TPF arm (HR, 0.54; 95% CI, 0.30–0.99; $P=.05$). The panel recommends cetuximab with concurrent RT following induction chemotherapy may also be used, but only in select circumstances such as in patients who are cisplatin-ineligible. Weekly cisplatin with RT following induction chemotherapy is a category 2B option, based on extrapolation.^{301,309} However, because of toxicity concerns, high-dose cisplatin (100 mg/m² every 21 days × 3 doses) is not recommended with RT after induction cisplatin-based chemotherapy.^{300,309}

The data summarized in this section highlights overarching concerns that any efficacy gains of induction chemotherapy may be offset by the use of better-tolerated—but potentially less effective—concurrent regimens or poorer patient compliance with the RT-based part of treatment. Because of these uncertainties, enrollment of patients in appropriate clinical trials is encouraged. Outside of a clinical trial, concurrent systemic therapy/RT—high-dose cisplatin preferred—is considered the gold standard by many NCCN Panel Members (see *Principles of Systemic Therapy* in the NCCN Guidelines for Head and Neck Cancers).^{131-134,260,312} When induction chemotherapy is used, data show that the addition of a taxane to cisplatin/5-FU (of which TPF is the most extensively studied) is more efficacious than cisplatin/5-FU.^{299,308} Therefore, when used as induction chemotherapy for SCCHN, docetaxel with cisplatin/5-FU is a category 1 preferred recommendation. Paclitaxel, cisplatin, and 5-FU is also an option for induction chemotherapy.²⁹⁴





Principles of Supportive Care

Nutrition

The *Principles of Nutrition* section in the NCCN Guidelines for Head and Neck Cancers outlines nutritional management and supportive care for patients with H&N cancers who are prone to weight loss, which can often be severe, as a result of treatment-related toxicity, disease, and health behaviors such as poor nutritional habits.^{313,314} Patients with H&N cancers are also at risk for dehydration. The multidisciplinary expertise of a registered dietitian and a speech-language/swallowing therapist should be utilized throughout the continuum of care.

Patients who have had significant weight loss (5% body weight loss over 1 month, or 10% body weight loss over 6 months) need nutritional evaluation and close monitoring of their weight to prevent further weight loss.^{315,316} In addition, all patients should receive nutritional evaluation before and after treatment to assess the need for interventions (eg, enteral support via feeding tubes).^{317,318} Lymphedema of the head and neck commonly occurs in patients and is associated with increased symptom burden (eg, negative cosmetic impact, trouble breathing, swallow dysfunction, and pain).³¹⁹⁻³²¹ Fibrosis can also occur.³²² As lymphedema and fibrosis negatively impact function and QOL, evaluation and management is warranted. Patient referrals to occupational therapy to learn massage techniques (eg, lymphatic decompression therapy) or to be fitted for custom-made compression devices may be warranted. Patients are also at risk for problems with speech and /or swallowing. Treatment and/or the progression of their disease may cause deterioration in their ability to speak and/or swallow.³²³⁻³²⁶ Evaluation by a speech-language/swallowing therapist is needed before and after treatment to help mitigate potential problems.³²⁷⁻³²⁹ Patients are also at risk for dental problems (see *Principles of Dental Evaluation and Management* in the NCCN Guidelines for Head and Neck Cancers and below). Long-term

swallowing and dental dysfunction are particular risks that are worsened by multimodality therapy and require long-term specialized attention.

Oral mucositis, or tissue damage, is common in patients treated with RT for H&N cancers,³³⁰⁻³³⁵ although use of advanced RT techniques (eg, IMRT) may decrease the incidence and duration of this damage.^{330,336,337} Oral mucositis causes pain in the mouth and when swallowing, which may affect the ability to eat and drink.^{330,332,334,335} Oral mucositis may be associated with breaks and/or delays in treatment, as well as hospitalization.^{331,333,335} Oral mucositis is more severe in patients receiving concurrent systemic therapy/RT.³³⁵ The Multinational Association of Supportive Care in Cancer and the International Society of Oral Oncology have published clinical practice guidelines for treatment of oral mucositis, although there are few high-quality studies in this area.^{338,339} In the randomized phase III Alliance A221304 trial, patients with H&N cancer who were treated with RT ($N = 275$) were randomized to receive a diphenhydramine-lidocaine-antacid mouthwash, doxepin mouthwash, or a placebo.³⁴⁰ The reduction in mucositis pain during the first 4 hours of treatment was significantly greater in the patients who received the diphenhydramine-lidocaine-antacid mouthwash ($P = .004$) or the doxepin mouthwash ($P = .02$), compared to the placebo. The practicality and effectiveness of the doxepin-based regimen through an entire course of RT is not established. Gabapentin is also under investigation for treatment of pain from oral mucositis. In a prospective randomized pilot study, patients with H&N cancer who were treated with chemoradiation ($N = 79$) were randomized to receive gabapentin or usual care.³⁴¹ Patients randomized to receive gabapentin reported a greater reduction in pain, compared to patients randomized to receive usual care ($P = .004$). A small retrospective study including patients with H&N cancer treated with RT or systemic therapy/RT showed that treatment with gabapentin for pain from oral mucositis is associated with a reduced need for narcotic pain medication and high doses of opioids.³³⁴ A single-institution study





demonstrated that very-high-dose prophylactic gabapentin (2700 mg daily) also reduced the number of patients requiring narcotics.³⁴² The toxicity of large dosages should not be underestimated and was not adequately explored in this single-institution study. Larger scale studies are awaited to fully assess the generalizability and toxicity of this dosing schedule. The panel recommends consideration of doxepin, diphenhydramine-lidocaine-antacid mouthwash, or gabapentin for pain related to oral mucositis, as clinically indicated and as tolerated.

NCCN Panel Members agree that reactive feeding tube placement, in which patients are first given oral nutrition supplements, followed by enteral feeding, when maintenance of nutritional requirements is no longer possible, is appropriate in selected patients with H&N cancers,³¹⁴ such as those in which tumors or mucositis interfere with swallowing function.³⁴³ Reactive feeding tube placement should be considered if at least two of the following criteria are met: inability to maintain adequate intake (ie, less than 60% of estimated energy expenditure) for >10 days; >5% weight loss in a single month; severe mucositis, odynophagia, dysphagia, or aspiration; or older age (ie, >60 years).³⁴⁴ A retrospective analysis including 100 patients treated with chemoradiation for advanced SCCHN showed that age older than 60 years was the most significant risk factor predicting need for enteral feeding ($P = .003$).³⁴⁵

There is no consensus about whether prophylactic tube placement is appropriate. Advantages of prophylactic tube placement include reductions in hospitalizations and treatment-related weight loss, as well as improved QOL.³⁴⁶ However, this practice is also associated with disadvantages, such as longer dependence on feeding tubes and worse long-term functional outcomes, compared to a reactive approach.³⁴⁶ The NCCN Guidelines provide recommendations for prophylactic tube placement, which should be strongly considered in high-risk patients (eg, those with severe pretreatment weight loss, ongoing dehydration or

dysphagia, significant comorbidities, severe aspiration risk, anticipated swallowing issues).^{314,316} In patients with adequate swallowing function, care must be given with the help of speech and language pathologists to ensure that patients continue to swallow to prevent severe fibrosis and permanent feeding tube dependence (see *Principles of Nutrition: Management and Supportive Care* in the NCCN Guidelines for Head and Neck Cancers). With swallowing therapy, adequate pain control, and access to intravenous (IV) fluids, feeding tubes can be avoided in most patients. The NCCN Guidelines do not recommend prophylactic tube placement in lower-risk patients (ie, those without significant pretreatment weight loss, significant aspiration, or severe dysphagia), although these patients' weights should be carefully monitored during and after treatment.

Oral/Dental Evaluation and Management

Patients with H&N cancers are at risk of oral and dental complications after surgery or RT because of treatment-induced xerostomia and salivary gland dysfunction, which are associated with increased dental caries.^{326,330,335,347-351} In addition, RT to the salivary and oral soft tissues is also associated with bone demineralization and trismus of the masticatory muscles. Using IMRT and limiting the RT dose to the salivary glands and oral cavity have been shown to decrease xerostomia and damage to the teeth.^{347,348,352-358} Dental/oral evaluation and management can help decrease dental caries and associated problems such as dentoalveolar infection and osteoradionecrosis.^{330,335,351,352,358-367}

The recommended dental/oral evaluations before, during, and after RT are described in detail in the algorithm and are summarized here. A dental/oral treatment plan needs to be implemented before RT and should include the following: 1) eliminating potential sources of infection; 2) if performing dental extractions, allowing adequate time for healing before RT; 3) treating active dental caries and periodontal disease; 4) treating oral candidiasis; and 5) educating patients about preventive strategies,





including the elimination of sugar-based candies or gum for dry mouth prevention.^{351,368} Some of the general strategies to decrease oral and dental complications include: 1) decrease dry mouth (eg, by using salivary substitutes and stimulation and minimizing ingestion of alcohol and caffeinated products);³⁶⁹⁻³⁷¹ 2) reduce risk of dental caries (eg, by using topical fluoride);^{335,359,372} 3) decrease dentoalveolar infection (eg, with frequent evaluations to detect and treat disease promptly); 4) prevent and address osteoradionecrosis; 5) decrease trismus of the masticatory muscles (eg, by using custom mouth-opening devices to maintain range of motion);^{373,374} and 6) have patient undergo evaluations during and after treatment to help minimize complications.^{351,369,370,375} Submandibular gland transfer is an approach that may be used in select circumstances to prevent xerostomia,³⁷⁶ but the panel does not endorse this approach due to lack of evidence and the availability of other options for xerostomia prevention and management. Major dental work such as extractions can be problematic for an irradiated mandible. Therefore, any planned procedures should be performed by dentists well-acquainted with this treatment setting and potential related morbidities, and in consultation with the treating radiation oncologist.

During and after treatment, the goals of dental/oral management include: 1) addressing xerostomia; 2) preventing trismus; and 3) detecting and treating oral candidiasis.^{335,351,368} Additional goals after treatment include: 1) preventing and treating dental caries; 2) surveying the mouth for early signs of post-radiation osteonecrosis; and 3) preventing oral candidiasis.^{335,351,368}

Cancer of the Oral Cavity (Including Mucosal Lip)

The oral cavity includes the following subsites: buccal mucosa, upper and lower alveolar ridge, retromolar trigone, floor of the mouth, hard palate, and anterior two thirds of the tongue. The area has a rich lymphatic supply, and initial regional node dissemination to nodal groups at levels I

to III. Regional node involvement at presentation is evident in approximately 30% of patients, but the risk varies according to subsite. The risk of lymph node metastases in these cancers is related to the location, size, and grade of the primary tumor. For example, primaries of the alveolar ridge and hard palate infrequently involve the neck, whereas occult neck metastasis is common (50%–60%) in patients with anterior tongue cancers. The incidence of lymph node metastases in cancer of the mucosal lip (especially in early-stage lower lip cancer) is historically low based on AJCC 7th edition staging,³⁷⁷ averaging less than 10% with higher rates of nodal disease more commonly found in T3/4 disease or those with oral commissure involvement. Now that depth of invasion is being utilized for T staging in the AJCC 8th edition,³⁷⁸ the indications for neck dissection in T2 mucosal lip lesions will likely need to be broadened.

Cancers of the lip mucosa are staged as cancers of the oral cavity (see Table 1). The AJCC TNM staging system reflects tumor size, extension, and nodal disease.³⁷⁸ For the 8th edition of the AJCC Cancer Staging Manual, cancers of the external vermilion lip are now staged as cutaneous carcinomas of the H&N, given the similarity of these cancers to non-melanoma skin cancer.³⁷⁸ For treatment of these cancers, see the NCCN Guidelines for Squamous Cell Skin Cancer (available at www.NCCN.org).

Workup

Imaging studies to evaluate mandibular involvement and regional lymph node disease and a careful dental evaluation are particularly important for staging (see Table 1) and planning therapy for oral cavity cancers in addition to a complete H&N examination, biopsy, and other appropriate studies (see *Cancer of the Oral Cavity: Workup* in the NCCN Guidelines for Head and Neck Cancers). Nutrition, speech, and swallowing evaluations are recommended for selected at-risk patients (see *Principles of Nutrition and Supportive Care* in this Discussion and in the NCCN Guidelines for Head and Neck Cancers).





Treatment

Treatment recommendations are based on clinical stage, medical status of the patient, anticipated functional and cosmetic results, and patient preference. Surgery is recommended for early-stage and locally advanced resectable lesions in the oral cavity. Adjuvant radiation is recommended based on stage of disease and pathologic findings following surgery. The specific treatment is dictated by the TN stage and, if N0 at diagnosis, by the risk of nodal involvement (see *Cancer of the Oral Cavity* in the NCCN Guidelines for Head and Neck Cancers). Multidisciplinary team involvement is particularly important for this site, because critical physiologic functions may be affected such as mastication, deglutition, and articulation of speech. Most panel members prefer surgical therapy for resectable oral cavity tumors, even for more advanced tumors. The functional outcome after primary surgical management is often good, given advances in reconstruction using microvascular techniques. Some very small or superficial cancers are managed more expeditiously with a surgical resection without resultant functional deformity or an undesired cosmetic result. Therefore, organ preservation using systemic therapy has received less attention and is generally less effective in obtaining locoregional control than upfront surgery for the initial management of patients with oral cavity cancers. Definitive RT may be offered to selected patients who are medically inoperable or refuse surgery,³⁷⁹ or for local control.

For patients with early-stage oral cavity cancers, the recommended initial options are resection (preferred) of the primary tumor. In general, many patients undergo either ipsilateral or bilateral neck dissection, which is guided by depth of invasion and other factors (see *Head and Neck Surgery: Neck Dissection*, above in this Discussion). It is debatable whether or not patients with early-stage node-negative oral cavity cancers should receive elective neck dissection. A meta-analysis including four studies with 283 patients with N0 oral cancer showed that elective neck

dissection reduces the risk of disease-specific mortality (RR, 0.57; 95% CI, 0.36–0.89; $P = .014$ for fixed-effects model; RR, 0.59; 95% CI, 0.37–0.96; $P = .034$ for random-effects model), compared to patients undergoing observation only.³⁸⁰ A more recent meta-analysis including five trials of patients with N0 cancer of the oral cavity showed that elective neck dissection was not associated with a statistically significant OS and DFS benefit, compared to delayed/therapeutic neck dissection.³⁸¹ However, this analysis was limited by variation in the type of surgery and follow-up duration. Another more recent meta-analysis including five RCTs and 28 retrospective studies ($n = 4366$) showed that, among patients with cN0 disease, elective neck dissection may be considered in those with T2 tumors, given their risk of occult nodal metastasis.³⁸² This analysis also showed that disease recurrence rates were greater in patients with cT1–2, N0 disease who were observed, compared to those who underwent elective neck dissection (OR, 4.18; 95% CI, 2.78–6.28), although the studies included in this analysis were significantly heterogeneous. The role of elective neck dissection for early stage mucosal lip cancer is the subject of considerable debate. Historically, elective neck dissection was limited to those with T3 or T4 disease, although this preference predates the inclusion of mucosal lip specifically into the oral cavity. Depth of invasion is a risk factor for nodal metastasis in lip cancer, but mucosal lip was not specifically examined.³⁸³ Depth of invasion should be used to determine treatment of the neck in early stage mucosal lip cancer, similar to how other early stage oral cancers are treated. This could include supraomohyoid neck dissection or sentinel mapping.

SLNB may be used to identify occult cervical metastases (see *Sentinel Lymph Node Biopsy* in the *Principles of Surgery* in the NCCN Guidelines for Head and Neck Cancers).³⁸⁴⁻³⁹⁰ Occult cervical metastases are not common in patients with early-stage lip cancer, but sentinel lymph node biopsy (SLNB) has been shown to be feasible and effective in patients who may be at high risk of metastases based on tumor size and depth.³⁹¹⁻





³⁹³ SLNB is less accurate for floor of the mouth tumors and should be done in centers with expertise in this technique.^{384,385} A systematic review including 98 observational or retrospective studies showed sensitivity and specificity values of 82.7% (95% CI, 80.4%–84.8%) and 98.1% (95% CI, 97.5%–98.6%), respectively, for detection of cervical metastases in patients with cT1–2 N0 oral cavity cancer.³⁹⁴ SLNB and neck dissection were compared in one randomized phase III multicenter equivalence trial, which included 307 patients with cT1–2 N0 oral cavity cancer.³⁹⁵ There were no statistically significant differences between the study arms for recurrence-free survival, disease-specific survival, and OS. However, median hospital stay length was longer (8 vs. 7 days, respectively; $P < .01$) and functional outcomes worse in patients who received neck dissection, compared to those who received SLNB. Results from an ongoing NRG trial (NCT04333537) may also provide more clear direction in this area. Some diagnostic agents for use in SLNB in patients with squamous cell carcinoma of the oral cavity have been evaluated (eg, technetium Tc99m tilmanocept),^{396,397} but the data are currently too limited for the panel to recommend a specific agent.

Postsurgical adjuvant treatment options depend on whether adverse features are present. For patients with resected oral cavity cancers who have the adverse pathologic features of extranodal extension with or without a positive mucosal margin, postoperative systemic therapy/RT (category 1) is the recommended treatment. For patients with positive or close margins, re-resection is preferred if feasible. If not, RT is an option for these patients, and systemic therapy/RT may be considered. For patients with other risk features, options include RT or to consider systemic therapy/RT.

Surgery is preferred for locally advanced M0 disease; patients with T4a disease who decline surgery may be treated with concurrent systemic therapy/RT. For patients with advanced-stage, resected oral cavity

cancers who have the adverse pathologic features of extranodal extension with or without a positive mucosal margin, the recommended postoperative adjuvant treatment is systemic therapy/RT (category 1).^{131-134,136} Adjuvant treatment options for positive or close margins are the same, but re-resection is an option if technically feasible, with consideration of subsequent RT. For other risk features—such as pT3 or pT4 primary, pN2 or pN3 nodal disease, nodal disease in levels IV or V, perineural invasion, vascular invasion, or lymphatic invasion, RT alone is recommended, or systemic therapy/RT may be considered (see *Cancer of the Oral Cavity* in the NCCN Guidelines for Head and Neck Cancers).

Radiation Therapy

If definitive RT is chosen for treatment of T1–2, N0 disease, the fraction size to the intermediate- and low-risk sites ranges from 44 Gy (2.0 Gy/fraction) to 63 Gy (1.6 Gy/fraction) (see *Cancer of the Oral Cavity: Principles of Radiation Therapy* in the NCCN Guidelines for Head and Neck Cancers). For these sites of suspected subclinical spread, suggested doses are 44–50 Gy if 3D-CRT is used or 54–63 Gy if IMRT is used, depending on the dose/fraction (1.6–2.0 Gy/fraction). Doses of 66–70 Gy are adequate to control high-risk disease (see *Cancer of the Oral Cavity: Principles of Radiation Therapy* in the NCCN Guidelines for Head and Neck Cancers).

RT, when used as definitive treatment, may consist of EBRT with (or without) brachytherapy, depending on the size of the tumor. Brachytherapy should only be performed at centers with expertise. The NCCN algorithm provides recommendations for low dose-rate and high dose-rate brachytherapy (see *Cancer of the Oral Cavity: Principles of Radiation Therapy* in the NCCN Guidelines for Head and Neck Cancers).^{398,399}





Follow-up/Surveillance

Recommendations for surveillance are provided in the algorithm (see *Follow-up Recommendations* in the NCCN Guidelines for Head and Neck Cancers).

Cancer of the Oropharynx

The oropharynx includes the base of the tongue, tonsils, soft palate, and pharyngeal wall. The oropharynx is extremely rich in lymphatics.

Depending on the subsite involved, 15% to 75% of patients present with lymph node involvement. Oropharyngeal cancer that is p16-positive (ie, HPV-mediated) is a different disease than p16-negative cancer. To take into account these differences, separate staging criteria were published for p16-negative and p16-positive oropharyngeal cancer in the 8th edition of the AJCC Cancer Staging Manual.³⁷⁸ In 2018, the panel created separate algorithms for p16-positive (HPV-mediated) oropharyngeal cancer. See the section below on *Staging*.

Workup and Staging

A multidisciplinary consultation is encouraged including a registered dietitian and a speech-language/swallowing therapist as clinically indicated (see *Principles of Nutrition* in this Discussion and in the NCCN Guidelines for Head and Neck Cancers). Accurate staging (see Table 3 for p16-negative oropharyngeal cancer and Table 4 for p16-positive oropharyngeal cancer) depends on a complete H&N examination and appropriate imaging studies (see *Cancer of the Oropharynx: Workup* in NCCN Guidelines for Head and Neck Cancers).^{378,400}

The panel recommends examination under anesthesia (EUA) with biopsy confirmation for patients presenting with a p16-positive cervical lymph node prior to treatment decision-making. There may be situations in which the EUA is undesirable or could be bypassed. These include patients at high risk for general anesthesia and those who undergo a thorough

examination including tongue base palpation, or those who require systemic therapy/RT and will not have their treatment plan affected, regardless of surgical evaluation. These situations remain the minority of cases.

Tumor HPV testing by use of surrogate p16 immunohistochemistry (IHC) is now required for cancers of the oropharynx because of the new AJCC 8th edition staging system³⁷⁸ (see the following section on *HPV Testing*).

HPV Testing

The NCCN Guidelines for Head and Neck Cancers recommend tumor HPV testing by p16 IHC in all patients diagnosed with an oropharyngeal cancer. There are currently no diagnostic tests with regulatory approval. A few HPV testing options are available for use in the clinical setting. Expression of p16 as detected by IHC is a widely available surrogate biomarker that has very good agreement with HPV status as determined by HPV E6/E7 mRNA expression.^{41,401-404} Other tests include HPV detection by polymerase chain reaction (PCR) and in situ hybridization (ISH).^{41,402} Sensitivity of IHC staining for p16 and PCR-based assay is high, although specificity is highest for ISH.⁴⁰² Analyses of HPV testing methods have shown that sensitivity and specificity of p16 IHC range from 94% to 97% and 83% to 84%, respectively, with sensitivity and specificity of HPV16 ISH ranging from 85% to 88% and 88% to 95%.^{41,403} The reduced specificity for p16 IHC may be due to the presence of p16-positive tumors that do not have evidence of HPV DNA, while the reduced sensitivity for HPV16 ISH may be due to the presence of other high-risk HPV types in the tumor. Due to variations in sensitivity and specificity values of testing options, multiple methods may be used in combination for HPV detection.^{10,402,403,405,406} Sufficient pathologic material for HPV testing can be obtained by FNA.^{10,407} Guidelines for HPV testing have been published by the College of American Pathologists.⁴⁰⁸ HPV testing may





prompt questions about prognosis and sexual history that the clinician should be prepared to address.

Staging

The algorithms for *Oropharyngeal Cancer* in the NCCN Guidelines for Head and Neck Cancers reflect the staging criteria published in the 8th edition of the AJCC Cancer Staging Manual for p16-negative oropharyngeal cancer and p16-positive oropharyngeal cancer.³⁷⁸ In the updated staging criteria for p16-negative oropharyngeal cancer, separate pathologic criteria are now presented for involvement of regional lymph nodes, since extranodal extension is difficult to accurately capture through the imaging workup that is routinely done for clinical staging.⁴⁰⁹ The treatment algorithm for p16-negative disease is divided into three staging categories: 1) T1–2, N0–1; 2) T3–4a, N0–1; and 3) any T, N2–3. Of note, the following categories are treated as advanced cancer: T4b, any N; unresectable nodal disease; unfit for surgery; or M1 disease at initial presentation (see *Very Advanced Head and Neck Cancers* in the NCCN Guidelines for Head and Neck Cancers).

A clinical staging system for p16-positive oropharyngeal cancer was developed using data from 1907 patients with non-metastatic HPV-positive oropharyngeal cancer from seven (NCCN) centers in Europe and the United States.⁴¹⁰ OS did not significantly differ between T4a and T4b disease ($P = .41$). Therefore, these were collapsed into one T4 category. Five-year OS rates did not significantly differ in patients with N1, N2a, or N2b disease, based on the AJCC 7th edition N classification,³⁷⁷ so the study investigators reasoned that these patients could be grouped into one category (ie, at least one ipsilateral metastatic node ≤ 6 cm).

An analysis of 704 patients with resected p16-positive oropharyngeal squamous cell carcinoma from five cancer centers showed that the N-classification system for oropharyngeal cancer that was described in the 7th edition of the AJCC Cancer Staging Manual³⁷⁷ was not significantly

associated with OS.⁴¹¹ However, patients with four or fewer pathologically confirmed metastatic nodes had a higher 5-year OS rate, compared to patients with five or more pathologically confirmed metastatic nodes (89% vs. 71%, respectively).

The modifications for p16 (HPV)-positive oropharyngeal cancer in the NCCN Guidelines for Head and Neck Cancers accommodate the new staging system for p16-positive oropharyngeal cancer. However, the changes are relatively modest, since the staging system changes are based on prognostic models and are not based on prospective data from clinical trials that guide clinical decision-making. Based on differences in features associated with prognosis,^{410,411} the staging criteria for p16-positive oropharyngeal cancer differs from staging for p16-negative oropharyngeal cancer in the following ways:³⁷⁸

- T4b disease has been removed from the staging criteria for defining the primary tumor.
- Criteria for defining nodal involvement (both clinical and pathologic) have been simplified for p16-positive disease. Clinical N staging for p16-positive oropharyngeal cancer is based on lymph node size and laterality, while pathologic N staging is based on number of lymph nodes. Further, pN3 disease has been removed for pathologic N.

The treatment algorithms for p16-positive disease have been divided by the panel into four staging categories:

- 1) cT1–2, cN0
- 2) cT0–2, cN1 (single node ≤ 3 cm)
- 3) cT0–2, cN1 (single node > 3 cm, or 2 or more ipsilateral nodes ≤ 6 cm); or cT1–2, cN2; or cT3, cN0–2
- 4) cT4 or cN3





The algorithms for p16 (HPV)-positive oropharyngeal cancer in the NCCN Guidelines for Head and Neck Cancers incorporate the staging criteria presented in the revised 8th Edition of the AJCC Cancer Staging Manual³⁷⁸ based on clinical staging criteria. This is to acknowledge that decision-making is currently frequently based on data from trials that included oropharyngeal as well as other anatomic sites that were staged utilizing AJCC 7th edition nodal staging criteria.³⁷⁷

Treatment

Expert consensus is that HPV status should be used as a stratification factor or should be addressed in separate trials (HPV-related vs. unrelated disease) for which patients with oropharyngeal cancer are eligible.⁴¹²⁻⁴¹⁴ With some exceptions, which are noted in this section below, the treatment algorithms for p16-negative and p16-positive oropharyngeal cancer are identical. There is currently no evidence that the new staging criteria published in the 8th edition of the AJCC Cancer Staging Manual³⁷⁸ should drive clinical decision-making, as it is currently unknown how to therapeutically address the vast biological differences between the two distinct cancers. Panel members urge that patients with HPV-positive cancers be enrolled in clinical trials evaluating biological and treatment-related questions.⁴¹⁵⁻⁴¹⁷

Some clinicians have suggested that less-intense treatment may be adequate for HPV-positive oropharyngeal cancers (ie, deintensification).⁴⁶ While not considered deintensification, other RT-based strategies that may be used to potentially minimize harm in patients with p16-positive oropharyngeal cancer include use of image-guided RT and consideration of unilateral neck irradiation in disease that is well-lateralized.⁴¹⁸ Available data supporting these assertions are limited by retrospective analyses, single-institution phase 3 trials, variability in HPV testing method used, and short follow-up periods.^{46,416,419,420} Deintensification treatment protocols for HPV-positive locally advanced oropharyngeal cancer are being

investigated in ongoing clinical trials. Strategies under active investigation include reducing or using response-stratified RT dose, using RT alone versus chemoradiation, using less invasive surgical procedures such as transoral laser microsurgery or TORS, using sequential systemic therapy/RT, and using immunotherapy.^{416,418,421}

Early-stage (T1–2, N0–1 for p16-negative disease; T1–2, N0 or single node ≤3 cm for p16-positive disease) oropharyngeal cancers may be treated with definitive RT or resection of the primary with neck dissection.^{109,112,422,423} Tumors at or approaching the midline (ie, tumors in the base of the tongue, posterior pharyngeal wall, soft palate, and tonsil invading the tongue base) are at risk of contralateral metastasis and warrant bilateral treatment.

The randomized phase II ORATOR trial aimed to compare swallow-related QOL outcomes in patients with early-stage T1–T2, N0–2 oropharyngeal cancer treated with primary RT or systemic therapy/RT, versus those treated with TORS with neck dissection with or without adjuvant RT or systemic therapy/RT.⁴²⁴ The study enrolled 68 patients from six hospitals in Canada and Australia (88% p16-positive), and compared MDADI scores between the two groups at 1 year. Swallow-related QOL outcomes reached statistical significance favoring the primary RT cohort; however, this difference did not meet criteria for a clinically meaningful change and with long-term follow-up, the difference in scores became less pronounced with the passage of time.^{424,425} Study results showed that there were excellent and similar PFS and OS rates in both arms. The authors concluded that “RT- and TORS-based approaches were associated with clinically similar QOL outcomes, but differing spectra of toxicities, and differences in QOL between arms decreased over time. Clinicians and patients should be involved in shared decision-making, in a multidisciplinary context, to individualize treatment of OPSCC.”⁴²⁵ Additional randomized trials of minimally invasive transoral surgery or RT





for oropharyngeal cancer are ongoing or have been presented in abstract form (NCT02984410, NCT05144100, NCT03210103⁴²⁶).

Results from multiple phase II trials show that RT deintensification is associated with promising PFS rates in patients with p16-positive oropharyngeal cancer.⁴²⁷⁻⁴³¹ A phase II randomized trial of low-risk HPV-associated oropharyngeal cancer (≤ 10 pack years, T1–2 N1 or T3 N0–1) demonstrated that de-escalated RT to 60 Gy with concurrent cisplatin was associated with a 2-year PFS rate of 90.5%, and accelerated RT alone to 60 Gy was associated with a 2-year PFS rate of 87.6%.⁴³² The former, but not the latter, regimen met criteria for further study and is the subject of an ongoing cooperative group phase II/III randomized trial on dose de-escalation. Similarly, a nonrandomized phase II study of definitive RT to 60 Gy with or without concurrent cisplatin in 114 patients with T0–3 N0–2 M0 p16-positive oropharyngeal cancer demonstrated a 2-year PFS of 86% and 2-year OS of 95%.⁴³⁰ Analyses of QOL outcomes from one of these trials⁴²⁸ showed that RT deintensification was associated with a quicker and more robust return to baseline-level functioning.⁴³³ A prospective phase II trial of initial TORS followed by risk-adapted adjuvant treatment demonstrated a 2-year PFS rate of 96.9% for low-risk disease with TORS alone, 94.9% for intermediate-risk disease with 50 Gy adjuvant RT, 96% for intermediate-risk disease with 60 Gy adjuvant RT, and 90.7% for high-risk disease with 66 Gy adjuvant RT with concurrent weekly cisplatin.⁴³⁴

Research on the impact of adverse features such as extranodal extension and number of involved nodes on outcomes in patients with p16-positive disease who have undergone resection is rapidly evolving. Analyses from the RTOG 9501¹³² and EORTC 22931 trials,¹³¹ prior to the era of p16/HPV testing, showed that extranodal extension is associated with poor prognosis and demonstrated benefit to adjuvant systemic therapy/RT in patients with locally advanced SCCHN who have undergone surgical resection.¹³³ Data suggesting equivalent outcomes of adjuvant RT and

systemic therapy/RT for p16-positive oropharyngeal cancer with extranodal extension are restricted to retrospective trials,^{43,412,435-440} although clinical trials are being conducted to validate the revised AJCC staging³⁷⁸ for clinical decision-making. Secondary to lack of high-quality, prospective clinical evidence in the modern era, systemic therapy/RT is a category 2A option for both patients with p16-positive disease and p16-negative disease and extranodal extension. Adjuvant systemic therapy/RT remains a category 1 recommendation for patients with non-oropharyngeal SCCHN who have extranodal extension. Since patients with p16-positive oropharyngeal cancer have a generally favorable prognosis and may live longer, toxicity and QOL are concerns for these patients.^{416,417} On the other hand, they are also younger, with fewer comorbidities, so they can probably tolerate combined adjuvant therapy better. Omitting systemic therapy and administering radiotherapy alone is a category 2B option for patients with p16-positive cT0–2, cN0–1 disease (single node ≤ 3 cm) who have extranodal extension following surgery. For patients with positive or close margins, re-resection (if feasible), RT, and systemic therapy/RT are treatment options.¹⁵³ For patients with other risk features such as pT3 or pT4 primary, one positive node greater than 3 cm or multiple positive nodes, nodal disease in levels IV or V, perineural invasion, vascular invasion, or lymphatic invasion, adjuvant treatment options include RT or systemic therapy/RT. If p16-positive disease, systemic therapy/RT in this setting is a category 2B option.

Based on results from the phase III randomized GORTEC trial¹⁸³ and retrospective analyses from the National Cancer Database (NCDB),^{441,442} systemic therapy/RT is a treatment option for patients with p16-negative N1 disease. However, this is a category 2B option, since the number of patients with T1–T2, N1 disease enrolled in the GORTEC trial is small, and more data from prospective trials are needed. For patients with p16-positive disease, systemic therapy/RT is also a category 2B option for T0–T2 disease and the involvement of a single node 3 cm or less.





For locally advanced resectable disease (T3–4a, N0–1, or N2–3 for p16-negative disease; T0–2, cN1 [single node >3 cm, or 2 or more ipsilateral nodes ≤6 cm] or N2, or T3, N0–3, or T4 for p16-positive disease), treatment recommendations include concurrent systemic therapy/RT^{153,183} and resection of the primary and neck dissection (with appropriate adjuvant therapy [systemic therapy/RT or RT]), in addition to enrollment in clinical trials. As with early-stage disease, tumors at or approaching the midline should be strongly considered for bilateral treatment of the neck. The panel asserts that concurrent systemic therapy/RT is preferred in patients with locoregionally advanced HPV-positive disease who have clinical evidence of fixed or matted nodes or obvious extranodal extension in patients, as surgery is not recommended for these patients.

Induction chemotherapy (followed by RT or systemic therapy/RT) is listed as a treatment option for patients with locally advanced resectable oropharyngeal cancer regardless of p16 status,^{109,112,443} but is a category 3 option due to lack of consensus among NCCN Member Institutions. Panel concerns are based on absence of consistent benefit of induction chemotherapy in randomized clinical trials and concerns that use of better-tolerated—but potentially less effective—concurrent regimens or poorer patient compliance with RT may compromise outcomes (see *Induction Chemotherapy* in this Discussion, and *Cancer of the Oropharynx* in the NCCN Guidelines for Head and Neck Cancers). Patients with p16-positive cN2–3 disease who are treated with initial surgery have a high likelihood of extranodal extension, which warrants adjuvant systemic therapy/RT treatment. Triple modality management is associated with increased toxicity. Beginning treatment with concurrent systemic therapy/RT may help decrease the need for triple modality therapy and additional treatment-induced morbidity. Therefore, definitive concurrent systemic therapy/RT is preferred over upfront surgery for p16-positive cT4 or cN3 oropharyngeal cancer. Panel recommendations regarding adjuvant

therapy for locally advanced disease do not differ between p16-positive and p16-negative oropharyngeal cancer.

Concurrent systemic therapy/RT—with high-dose cisplatin as the preferred systemic agent—is recommended for treatment of locoregionally advanced p16-positive and p16-negative cancer of the oropharynx (see *Principles of Systemic Therapy* in the NCCN Guidelines for Head and Neck Cancers). Evidence from multiple prospective trials in HPV-positive oropharyngeal cancer demonstrates that cetuximab and RT is inferior to cisplatin (in terms of OS) and is not better tolerated.^{280,281}

Radiation Therapy Fractionation

IMRT is preferred for radiation treatment of oropharynx cancer, as it is associated with decreased toxicity.^{444,445} There is an ongoing randomized trial comparing IMRT with intensity-modulated proton therapy in oropharyngeal cancer (NCT01893307). A fractionation schedule of 66–70 Gy at 2 Gy/fraction daily (Monday–Friday) for 6 to 7 weeks is recommended for patients with gross disease. Hypofractionation, hyperfractionation, or accelerated fractionation is acceptable in patients with early-stage oropharyngeal cancer and may be associated with improved locoregional control.^{153,159} For elective nodal treatment, a biologically equivalent dose of approximately 40–50 Gy in 2 Gy/fraction is recommended.^{153,446} The complete list of recommended schedules for radiation treatment of p16-positive oropharynx cancer are shown in the algorithm (see *Cancer of the Oropharynx: Principles of Radiation Therapy* in the NCCN Guidelines for Head and Neck Cancers). Despite the evidence that RT dose deintensification may improve long-term function while preserving PFS in patients with p16-positive disease,^{427-429,433} more studies are needed in this area. The majority of clinical trials in this space have been single-arm phase 2 and need to be compared to the standard of care in randomized trials. Currently, enrollment of patients with low-risk HPV-positive oropharyngeal cancer is in progress for the randomized





phase II/III NRG HN-005 trial, which will compare deescalated 60 Gy with cisplatin, 60 Gy with nivolumab, and 70 Gy with cisplatin (NCT03952585).

Follow-up/Surveillance

Recommendations for surveillance are provided in the algorithm (see *Follow-up Recommendations* in the NCCN Guidelines for Head and Neck Cancers).

Cancer of the Hypopharynx

The hypopharynx extends from the superior border of the hyoid bone to the lower border of the cricoid cartilage and is essentially a muscular, lined tube extending from the oropharynx to the cervical esophagus. For staging purposes, the hypopharynx is divided into three areas: 1) the pyriform sinus (the most common site of cancer in the hypopharynx); 2) the posterior pharyngeal walls; and 3) the postcricoid area.

Workup and Staging

A multidisciplinary consultation is encouraged. Accurate staging (see Table 3) depends on a complete H&N examination coupled with appropriate studies (see *Cancer of the Hypopharynx: Workup* in the NCCN Guidelines for Head and Neck Cancers).³⁷⁸ For patients with cancer of the hypopharynx, the prognosis can be poor despite aggressive combined modality treatment.

Treatment

Patients with resectable disease are divided into two groups based on the indicated surgical options: 1) those with early-stage cancer who are amenable to larynx-preserving (conservation) surgery (most T1, N0; selected T2, N0); and 2) those with advanced resectable cancer who require pharyngectomy with total or partial laryngectomy (T1–4a, any N). The surgery and RT options for the former group (see *Cancer of the*

Hypopharynx in the NCCN Guidelines for Head and Neck Cancers) represent a consensus among the panel members.

Patients with T1–3, any N disease, for whom the indicated surgical option is partial or total laryngopharyngectomy, may be managed with three approaches (see *Cancer of the Hypopharynx* in the NCCN Guidelines for Head and Neck Cancers) in addition to enrollment in clinical trials: 1) induction chemotherapy followed by additional treatment, depending on the response; 2) surgery with neck dissection(s), and postoperative RT or chemoradiation as dictated by pathologic risk features; or 3) concurrent systemic therapy/RT. When using concurrent systemic therapy/RT, the preferred systemic agent is high-dose cisplatin (category 1) (see *Principles of Systemic Therapy* in the NCCN Guidelines for Head and Neck Cancers). Given the overall poor prognosis for advanced hypopharyngeal cancer, participation in clinical trials is encouraged.

The option of the induction chemotherapy/definitive RT option is based on an EORTC randomized trial.²⁸⁵ This trial enrolled 194 eligible patients with stage II–IV resectable squamous cell carcinoma of the pyriform sinus (152 patients) and aryepiglottic fold (42 patients), excluding patients with T1 or N2c disease. Patients were randomly assigned either to laryngopharyngectomy and postoperative RT, or to systemic therapy with cisplatin and 5-FU for a maximum of three cycles, followed by definitive RT. In contrast to a similar approach used for laryngeal cancer, a complete response to induction chemotherapy was required before proceeding with definitive RT. The published results showed equivalent survival, with median survival duration and a 3-year survival rate of 25 months and 43% (95% CI, 27%–59%), respectively, for the surgery group versus 44 months and 57% (95% CI, 42%–72%), respectively, for the induction chemotherapy group.²⁸⁵ A functioning larynx was preserved in 42% of patients who did not undergo surgery. Local or regional failure rates did not differ between the surgery-treated patients and





chemotherapy-treated patients, although the chemotherapy recipients showed a significant reduction in distant metastases as a site of first failure ($P = .041$).

For induction chemotherapy as part of a larynx preservation strategy, inclusion of only patients with the specified TNM stages is recommended. Success on larynx preservation with an induction chemotherapy strategy is best established for patients who had a complete response to induction therapy at the primary site and stable or improved disease in the neck. A randomized trial showed that an alternating regimen of cisplatin/5-FU with RT yielded larynx preservation, progression-free interval, and OS rates equivalent to those obtained with induction platinum/5-FU followed by RT.^{447,448} However, a long-term update from this trial showed that larynx preservation rate was higher in patients who were randomized to receive the alternating regimen (32%), compared to patients who received the sequential regimen (25%).⁴⁴⁸ Given available randomized data demonstrating the superiority of TPF compared with PF for induction chemoradiation, the triplet is now recommended as induction for this approach.^{297,298}

As noted in the algorithm, surgery is recommended if a partial response or less occurs after induction chemotherapy (see *Cancer of the Hypopharynx* in the NCCN Guidelines for Head and Neck Cancers). The nature of the operation will depend on the stage and extent of the tumor at presentation. Partial laryngeal surgery may still be considered, although most patients will require total laryngectomy, and at least a partial pharyngectomy. In this situation, or when primary surgery is the selected management path, postoperative systemic therapy/RT is recommended (category 1) for the adverse pathologic features of extranodal extension and/or positive or close mucosal margin. For other risk features, clinical judgment should be used when deciding to use RT alone or when considering adding systemic therapy to RT (see *Cancer of the Hypopharynx* in the NCCN Guidelines

for Head and Neck Cancers). Severe late toxicity appears to be associated with the amount of RT²⁹² and treatment with radiosensitizing systemic therapy.

Options for patients with T4a, any N disease include: 1) total laryngopharyngectomy plus neck dissection(s) followed by adjuvant systemic therapy/RT or RT; 2) enrollment in clinical trials; 3) induction chemotherapy (category 3); or 4) systemic therapy/RT (category 3) (see *Cancer of the Hypopharynx* in the NCCN Guidelines for Head and Neck Cancers, and *Primary Systemic Therapy with Concurrent RT* under *Systemic Therapy* in the Discussion).

Radiation Therapy Fractionation

Fractionation for RT is discussed in the algorithm (see *Cancer of the Hypopharynx: Principles of Radiation Therapy* in the NCCN Guidelines for Head and Neck Cancers).

Follow-up/Surveillance

Recommendations for surveillance are provided in the algorithm (see *Follow-up Recommendations* in the NCCN Guidelines for Head and Neck Cancers).

Cancer of the Nasopharynx

NPC is an uncommon cancer, accounting for 0.7% of all cancers diagnosed worldwide in 2018.⁴⁴⁹ However, there are areas of the world with endemic disease; global incidence rates are highest in Southeast Asia (especially southern China), Micronesia/Polynesia, Eastern Asia, and North Africa.⁴⁵⁰ Rates are two to three times higher in men than in women.⁴⁵¹ Among H&N cancers, NPC has one of the highest propensities to metastasize to distant sites, affecting up to one-third of patients in the highest-risk subgroups.⁴⁵² However, with modern radiotherapy techniques, locoregional recurrences are uncommon, occurring in fewer than 10%





among all but the most locally advanced patients.⁴⁵³ The NCCN Guidelines for Head and Neck Cancers provide recommendations for the evaluation and management of NPC that are aimed to address the risks for local, regional, and distant disease.

Workup and Staging

The workup of nasopharyngeal cancer includes a complete H&N examination and other studies (see *Cancer of the Nasopharynx* in the NCCN Guidelines for Head and Neck Cancers). These studies are important to determine the full extent of tumor to assign stage appropriately and to design radiation treatment volumes that will encompass all the disease with appropriate doses. Multidisciplinary consultation is encouraged. The 2017 AJCC staging classification (8th edition) is used as the basis for treatment recommendations (see Table 2).³⁷⁸

Epstein-Barr virus (EBV) DNA testing may also be considered (see *Epstein-Barr Virus*, below). HPV infection has been associated with World Health Organization type I NPC in case reports and very small case series, but the limited data regarding the impact on chemoradiation outcomes are conflicting.⁴⁵⁴⁻⁴⁵⁶ Therefore, routine testing for HPV in NPC is not recommended by the NCCN Panel.

Epstein-Barr Virus

Infection with EBV is an etiologic factor in the development of NPC.^{457,458} Workup for NPC may include EBV testing of both the tumor itself and the blood, particularly in the presence of nonkeratinizing and undifferentiated histology.⁴⁵⁹⁻⁴⁶¹ Testing methods for detection of EBV in tumor include ISH for EBV-encoded RNA (EBER)⁴⁶² and IHC staining for LMP1.⁴⁶³ ISH for EBER tends to be a more sensitive testing method for carcinomas, relative to LMP1 IHC staining.⁴⁶⁴ Real-time PCR may be used to evaluate EBV DNA load in serum or plasma. Sensitivity and specificity values range from

53% to 96%, and 88% to 100%, respectively.⁴⁶⁵ Testing for plasma EBV DNA has been used in select centers as a means of residual disease monitoring. It should be noted as an important caveat that no standardized testing procedure for EBV DNA has been established worldwide, and there is little consensus on sample preparation or assay specifications.⁴⁶⁶ For patients with locoregionally confined NPC, studies have shown that high initial levels of plasma EBV DNA, or persistently elevated levels near or at the end of RT, are associated with a significantly poorer outcome following RT or chemoradiation.⁴⁶⁷⁻⁴⁷² A meta-analysis including 13 studies showed that plasma EBV DNA levels assessed pre-treatment were independent prognostic factors for mortality (HR, 2.81; 95% CI, 2.44–3.24; $P < .001$) and distant metastasis (HR, 3.89; 95% CI, 3.39–4.47; $P < .001$), although these studies were significantly heterogeneous ($P = .03$).⁴⁷³ Plasma EBV DNA has also been studied as an indicator of disease response to chemotherapy or chemoradiation prior to additional treatment⁴⁷⁴⁻⁴⁷⁶ and in the setting of distant metastases.⁴⁷⁷ Most of these studies have been based on real-time PCR assays amplifying the *BamHI-W* fragment.

Treatment

Most recent clinical trial data regarding treatment of nasopharynx cancer are restricted to EBV-associated disease. Studies including patients with EBV-negative disease are largely absent or are represented only as non-prospectively defined subsets, mostly in studies conducted in the United States prior to the routine use of EBV for eligibility and monitoring in NPC clinical trials.⁴⁷⁸

Early Stage and Locoregionally Advanced Disease

The Intergroup trial 0099, which randomly assigned patients to EBRT with concurrent cisplatin plus adjuvant chemotherapy with cisplatin and 5-fluorouracil (PF) for three cycles versus EBRT alone, closed early when an interim analysis disclosed a highly significant survival advantage favoring





the combined chemotherapy and radiation group.³¹² The addition of chemotherapy also decreased local, regional, and distant recurrence rates. Subsequent phase III randomized trials in Asia confirmed that concurrent chemoradiation without adjuvant PF increased survival when compared with RT alone.⁴⁷⁹⁻⁴⁸² In one of these trials, 5-year OS was 70% for the chemoradiation group versus 59% for the RT group.⁴⁷⁹ A randomized study conducted in Singapore, which was modeled after the Intergroup 0099 treatment regimen, confirmed the benefit of adding concurrent platinum to RT with adjuvant PF, using a multiday infusion of platinum instead of a single bolus high-dose approach.⁴⁸¹ However, one of the largest phase III randomized trials ever conducted in NPC comparing concurrent cisplatin/RT with (or without) adjuvant PF showed that adjuvant chemotherapy did not significantly improve survival following chemoradiation (HR, 0.74; 95% CI, 0.49–1.10; $P = .13$).⁴⁸³

Advanced radiation techniques are needed for the appropriate treatment of NPC and to minimize the long-term side effects that are common in survivors. IMRT is now preferred due to its ability to encompass all areas of cancer spread, which can be located in close proximity to the brainstem, cochleae, and optic nerves. Randomized trials evaluating optimal use of concurrent systemic therapy/RT for locoregionally advanced NPC were largely completed prior to the routine practice of IMRT. Meta-analyses published in 2017 and 2018 showed that the addition of chemotherapy to IMRT did not improve survival outcomes in stage II disease (ie, T0–2, N1 and T2, N0), compared to IMRT alone.⁴⁸⁴⁻⁴⁸⁶ A multicenter randomized phase II trial from China also showed that the addition of concurrent chemotherapy to IMRT did not significantly improve survival outcomes or disease control in patients with stage II NPC ($N = 84$).⁴⁸⁷ The combined treatment was also associated with increased incidence of leukopenia ($P = .022$).

An individual patient data meta-analysis by Blanchard et al,⁴⁸⁸ which included 19 trials and 4806 patients with non-metastatic NPC, showed that both adjuvant chemotherapy following chemoradiation and chemoradiation without adjuvant chemotherapy were associated with better OS (HR, 0.65; 95% CI, 0.56–0.76 and HR, 0.80; 95% CI, 0.70–0.93, respectively) and PFS (HR, 0.62; 95% CI, 0.53–0.72 and HR, 0.81; 95% CI, 0.71–0.92, respectively). However, differences between the included studies assessing chemoradiation with and without adjuvant chemotherapy (eg, different length of follow-up, fewer patients with stage II disease in trials assessing adjuvant chemotherapy) limited the ability to make a firm conclusion regarding the efficacy of one treatment modality over the other. A network meta-analysis based on this individual patient data meta-analysis⁴⁸⁸ (including 20 trials and 5144 patients) showed that the addition of adjuvant chemotherapy to chemoradiation was associated with better PFS (HR, 0.81; 95% CI, 0.66–0.98), compared to chemoradiation only.⁴⁸⁹ The authors argued that more chemotherapy, in addition to concurrent chemoradiation, could reduce recurrence rates. The NRG-HN001 trial (NCT02135042) is currently in progress to further investigate the role of adjuvant chemotherapy following chemoradiation in patients with locoregionally advanced NPC. This phase II/III study aims to investigate whether delivery of adjuvant chemotherapy should be eliminated or intensified based on the status of EBV DNA plasma levels after chemoradiation.

There is evidence supporting the use of induction chemotherapy followed by concurrent systemic therapy/RT for treatment of locoregionally advanced nasopharyngeal cancer. Two recently published randomized phase III trials from China show a survival benefit for induction chemotherapy followed by concurrent systemic therapy/RT, compared to concurrent systemic therapy/RT alone.^{490,491} Results from multiple systematic reviews suggest that induction chemotherapy prior to systemic therapy/RT in patients with locally advanced NPC may potentially impact





tumor control, compared to systemic therapy/RT without additional chemotherapy.^{489,492-494} However, these reviews had inconsistent results when evaluating the impact on survival. Induction chemotherapy prior to systemic therapy/RT may be associated with superior OS and PFS rates, compared to systemic therapy/RT alone,⁴⁹²⁻⁴⁹⁵ although one systematic review showed that induction chemotherapy prior to systemic therapy/RT did not have better survival outcomes than systemic therapy/RT alone or systemic therapy/RT followed by adjuvant chemotherapy.⁴⁸⁹ A meta-analysis including 27 trials with 7940 patients showed that induction chemotherapy prior to systemic therapy/IMRT ranked best for OS, PFS, and distant failure-free survival, although head-to-head comparisons with other treatment sequences (10 evaluated, including systemic therapy/RT, induction chemotherapy prior to systemic therapy/RT, and systemic therapy/RT followed by adjuvant chemotherapy, all with IMRT or 2D/3D RT) were not performed.⁴⁹⁶ A randomized phase III trial from the Hong Kong Nasopharyngeal Cancer Study Group showed a survival benefit when comparing induction chemotherapy prior to systemic therapy/RT to systemic therapy/RT followed by adjuvant chemotherapy (cisplatin/5-FU), regardless of the induction regimen used (either PF or cisplatin/capecitabine).⁴⁹⁷ The induction chemotherapy sequence was also associated with better distant control, compared to the adjuvant chemotherapy arm. However, this study was underpowered, due to the small number of patients in each study arm.

A recent American Society of Clinical Oncology/Chinese Society of Clinical Oncology (ASCO/CSCO) consensus statement recommended that patients with locoregionally advanced disease (stage III–IVA except for T3, N0) receive treatment with induction chemotherapy followed by systemic therapy/RT; those who do not receive induction chemotherapy should be considered for adjuvant therapy.⁴⁹⁸ Currently available evidence generally favors the addition of chemotherapy to concurrent systemic therapy/RT in patients with locoregionally advanced NPC;^{489,492-494} although it remains

unclear whether to administer chemotherapy to these patients before or after systemic therapy/RT. Based on comparisons with systemic therapy/RT alone, induction chemotherapy tends to perform better than adjuvant chemotherapy for some outcomes, such as in reduction of distant metastases.⁴⁹⁸ In 2022, two trials reported on the adjuvant use of capecitabine following standard chemoradiation of locoregionally advanced NPC, but to date, only one of these has been published.⁴⁹⁹ This latter trial demonstrated PFS and OS improvement from the use of 1 year of low-dose capecitabine following definitive treatment. The vast majority of patients treated on this study had received both induction chemotherapy and concurrent chemoradiation, supporting this adjuvant approach even in patients heavily pretreated with sequential chemoradiation.

NCCN Recommendations

Patients with an unknown primary site after appropriate workup but harboring cervical lymph nodal squamous cell carcinoma that is EBV-positive may be treated in the same manner as locoregionally advanced NPC. Patients with T1, N0, M0 nasopharyngeal tumors should be treated with definitive RT alone, including elective RT to the neck. Since T2, N0 disease is less likely to progress to distant metastasis compared to T2, N1 disease, definitive RT alone could be used; concurrent systemic therapy may be indicated in the presence of high-risk features such as bulky tumor volume or high serum EBV DNA copy number.^{500,501} Induction chemotherapy followed by systemic therapy/RT is preferred for advanced locoregional disease (ie, T3–4, N1 or any T, N2–3 disease). For patients who did not receive induction chemotherapy, adjuvant chemotherapy following treatment with concurrent systemic therapy/RT is recommended. The use of capecitabine as adjuvant treatment following induction and concurrent chemoradiation is supported by one large randomized clinical trial and is discussed further below. Concurrent systemic therapy/RT alone is generally not sufficient for treatment of these patients, but it is recommended for patients with T1–2, N1 disease, as well as for patients





with T3, N0 disease, who were excluded from randomized trials evaluating the benefits of adjuvant and induction chemotherapy.^{483,490,491,502} Induction or adjuvant chemotherapy may be considered for these patients in the presence of high-risk features.

When induction chemotherapy is used, gemcitabine/cisplatin⁴⁹¹ and modified TPF⁵⁰² are the preferred options for patients with EBV-related NPC. Other induction/sequential chemotherapy regimens are included in the NCCN Guidelines for Head and Neck Cancers (available at www.NCCN.org) based on lower-level evidence. The use of induction for patients with non-EBV-related NPC is undefined, as all trials studying induction in NPC were in EBV-related NPC patient populations. When using induction chemotherapy for non-EBV-related NPC, it may be reasonable to use regimens established in other non-EBV-related SCCHN sites, such as TPF, rather than gemcitabine and cisplatin, which have not been studied in this context. See *Systemic Therapy for Locally Advanced Squamous Cell Carcinoma of the Head and Neck*, above in this Discussion regarding the role of induction for non-NPC SCCHN.

The panel recommends concurrent systemic therapy/RT (cisplatin) with either induction or adjuvant chemotherapy for locoregionally advanced NPC, favoring induction over adjuvant in the clinical scenarios discussed above. Concurrent cisplatin with RT is recommended for all patients who do not have a contraindication to the drug, because the vast majority of randomized trials support the use of cisplatin in this setting.^{312,479} If using adjuvant chemotherapy, the preferred option remains cisplatin/5-FU. Use of metronomic capecitabine as an adjuvant chemotherapy option for treatment of stage III–IVa disease (excluding T3–4, N0 and T3, N1) is supported by a randomized phase III trial (N = 406) that showed greater 3-year failure-free survival in patients who received metronomic capecitabine, compared to patients who were observed (85.3% vs. 75.5% respectively; HR, 0.50; 95% CI, 0.32–0.79; $P = .002$); it should be noted

that most of these patients had received induction chemotherapy prior to chemoradiation.⁴⁹⁹ The substitution of carboplatin for cisplatin in induction, concurrent, and adjuvant regimens, while studied to some extent,^{503–505} should be limited to cisplatin-ineligible patients.

Metastatic Disease

Population-based data appear to support the role of earlier RT in the management of metastatic nasopharyngeal cancer,⁵⁰⁶ but treatment ultimately depends on whether the disease is localized or widespread and if it is symptomatic or posing a clinical risk to the patient.^{312,479,503} For patients with oligometastatic disease, potentially curative therapy (ie, RT alone or surgery) is indicated if the patient is fit (ECOG 0–1) and is often used following robust anti-tumor effects observed with systemic chemotherapy.^{507,508} In a multicenter randomized phase III trial, patients (N = 126) with de novo metastatic nasopharyngeal cancer who achieved a CR or PR after initial treatment with cisplatin/5-FU and with good PS were randomized to receive or not receive immediately consolidative locoregional IMRT directed at the primary and nodal gross disease to total doses of 70 Gy.⁵⁰⁹ The IMRT arm was associated with improved OS (HR, 0.42; 95% CI, 0.23–0.77; $P = .004$) and PFS (HR, 0.36; 95% CI, 0.23–0.57; $P < .001$), compared to chemotherapy alone.

Gemcitabine plus cisplatin (GC) is the preferred combination systemic therapy regimen for first-line therapy for patients with metastatic NPC based on category 1 level evidence demonstrating a survival advantage over PF.^{510,511} These data have recently been amended to include addition of anti-programmed cell death protein 1 (PD-1) antibodies (see Discussion below). Because the data for GC demonstrating superiority to PF comes from an era when GC was not typically used for induction, the superiority of GC over PF in patients with prior exposure to GC is unknown. Other combination regimens for these patients include cisplatin or carboplatin, plus a taxane;^{512,513} cisplatin/5-FU;^{513,514} gemcitabine/carboplatin;⁵¹⁵ or





carboplatin/cetuximab.⁵¹⁵ Results from a comparison of five different cisplatin-based regimens for NPC showed that all had substantial anti-cancer activity.⁵¹⁶ Active and more commonly used single agents are listed in the algorithm (see *Systemic Therapy for Nasopharyngeal Cancers* in the NCCN Guidelines for Head and Neck Cancers).^{514,517-528}

The anti-PD-1 antibodies camrelizumab and toripalimab administered in combination with GC were evaluated in two separate randomized phase III trials from China. Interim analyses of these two trials showed longer PFS for the experimental arms for both camrelizumab (11.7 vs. 8.0 months, respectively; HR, 0.52; 95% CI, 0.36–0.74; $P = .0003$) and toripalimab (9.7 vs. 6.9 months, respectively; HR, 0.54; 95% CI, 0.39–0.76; $P = .0002$), compared to the arms containing GC and placebo.^{529,530} The two agents tested in these studies are currently not available in the United States, but GC may be reasonably used with an available anti-PD-1 antibody (eg, pembrolizumab, nivolumab) based on extrapolation.

The anti-PD-1 antibodies pembrolizumab and nivolumab have been independently evaluated for previously treated, recurrent or metastatic NPC in nonrandomized trials. Pembrolizumab in patients with programmed death-ligand 1 (PD-L1)–positive recurrent or metastatic NPC was assessed in the nonrandomized multi-institutional phase IB KEYNOTE-028 trial ($N = 27$).⁵³¹ All but two of the patients had previously received systemic therapy for their recurrent or metastatic disease. The objective response rate (partial response only, since no patients had a complete response) was 26%, with a median duration of response of 17.1 months. The OS rate at 6 and 12 months was 85% and 63%, respectively, with PFS rates of 39% and 34%, respectively. Approximately 30% of patients experienced a grade 3–5 drug-related adverse event. The panel recommends pembrolizumab for patients with previously treated PD-L1–positive recurrent or metastatic NPC, but this is a category 2B option based on panel consensus. Pembrolizumab is

also an option for patients with previously treated tumor mutational burden-high (TMB-H; ≥ 10 mut/Mb) disease, based on results from the phase II KEYNOTE-158 trial, although there were no patients with nasopharyngeal cancer in this study.⁵³²

Nivolumab as treatment for recurrent or metastatic NPC has been evaluated in two phase I/II trials. In the CheckMate 358 trial, nivolumab had an overall response rate (ORR) of 20.8% and a disease control rate of 45.8% in 24 patients with recurrent or metastatic NPC.⁵³³ These data are currently only reported as an abstract. In the second trial, 44 patients with previously treated recurrent or metastatic NPC (>80% non-keratinizing disease) were treated with nivolumab.⁵³⁴ The ORR was 20.5%, 1-year OS was 59%, and 1-year PFS was 19.3%. Based on the results of these trials, nivolumab is a category 2B treatment option for patients with previously treated, recurrent or metastatic non-keratinizing NPC.

Radiation Therapy Fractionation

Radiation dose-fractionation schedules may vary slightly depending on institutional preference (see *Cancer of the Nasopharynx: Principles of Radiation Therapy* in the NCCN Guidelines for Head and Neck Cancers). Radiation doses of approximately 70 Gy given in standard fractions of approximately 2.0 Gy/fraction are recommended for control of the gross primary tumor and involved lymph nodes; one specific alternative schedule consists of 2.12 Gy/fraction daily (Monday–Friday) for 33 fractions to all areas of gross disease, also to a total dose of approximately 70 Gy.⁵³⁵ Low- to intermediate-risk subclinical disease, such as in the low neck, can be treated separately to a dose of 44–50 Gy at 2.0 Gy/fraction or can be treated simultaneously within the same plan as for gross disease, but to doses of 54–63 Gy at 1.6–1.8 Gy/fraction. For areas considered to be at intermediate risk, slightly higher doses such as 59.4–63 Gy in 1.8–2.0 Gy/fraction can be given to different regions of the skull base and neck.





The total doses and fractionation should be prescribed in relationship to each other and the overall schedule as part of an integrated plan to address the varying areas at risk.

These same schedules are used for patients with de novo metastatic disease who achieve response to initial induction therapy and then become eligible for consolidative irradiation of the gross primary and nodal disease. However, for other metastatic scenarios, a variety of palliative schedules may be used (see the algorithms for these schedules).

Reirradiation of locoregionally recurrent NPC should be conducted with careful attention to the previously delivered radiation plan and performed when complete surgical extirpation is not possible. Because of the anatomic location of NPC in proximity to the optic structures, brain, brainstem, and spinal cord, there can be high risk with reirradiation of injury to critical neural structures. Recommendations regarding NPC reirradiation have been published,⁵³⁶ and reports describe a variety of technical approaches including IMRT, SBRT, and brachytherapy.⁵³⁷⁻⁵³⁹ In general, a fractionated course of IMRT in combination with concurrent chemotherapy is the most frequently used approach when the intent is curative.

Follow-up/Surveillance

Recommendations for surveillance are provided in the algorithm (see *Follow-up Recommendations* in the NCCN Guidelines for Head and Neck Cancers). Since the deep areas of the skull base are inaccessible to clinical examination, periodic cross-sectional imaging may be necessary. The clinical benefit of blood EBV DNA monitoring is currently uncertain (see *Epstein-Barr Virus*, above), but it may be considered in centers with experience (category 2B).

Cancer of the Larynx

The larynx is divided into three regions: supraglottis, glottis, and subglottis. The distribution of cancers is as follows: 30% to 35% in the supraglottic region, 60% to 65% in the glottic region, and 5% in the subglottic region. The incidence and pattern of metastatic spread to regional nodes vary with the primary region. The lymphatic drainage of the glottis is sparse and early-stage primaries rarely spread to regional nodes. Because hoarseness is an early symptom, most glottic cancers are early stage at diagnosis. Thus, glottic cancer has an excellent cure rate of 80% to 90%. Nodal involvement adversely affects survival rates and is rare in T1–2 disease. In contrast, more than 50% of patients with supraglottic primaries present with spread to regional nodes because of an abundant lymphatic network that crosses the midline. Bilateral cervical metastases are not uncommon with early-stage supraglottic primaries. Thus, supraglottic cancer is often locally advanced at diagnosis. Subglottic cancer is not discussed, because it is uncommon.

Workup and Staging

The evaluation of the patient to determine tumor stage is similar for glottic and supraglottic primaries (see *Cancer of the Glottic Larynx* and *Cancer of the Supraglottic Larynx* in the NCCN Guidelines for Head and Neck Cancers). Multidisciplinary consultation is frequently indicated for both sites because of the potential impact on voice quality, speech, and swallowing functions (see *Principles of Nutrition: Management and Supportive Care* in the NCCN Guidelines for Head and Neck Cancers). The 2017 AJCC staging classification (8th edition) for laryngeal primary tumors is determined by the number of subsites involved, vocal cord mobility, extranodal extension, the presence of metastases, and invasion of thyroid/cricoid cartilage (see Table 5).³⁷⁸



**Treatment**

In the NCCN Guidelines, the treatment of patients with laryngeal cancer is divided into two categories: 1) tumors of the glottic larynx; or 2) tumors of the supraglottic larynx.

For patients with carcinoma in situ of the larynx, recommended treatment options include: 1) endoscopic resection, which is preferred; or 2) RT.^{540,541} For early-stage glottic or supraglottic cancer, a systematic review published in 2009 showed that surgery or RT have similar effectiveness⁵⁴² (see *Cancer of the Glottic Larynx* and *Cancer of the Supraglottic Larynx* in the NCCN Guidelines for Head and Neck Cancers), although the quality of studies comparing the effectiveness of RT and surgery in early laryngeal cancer is low.⁵⁴³ A systematic review including 48 studies of patients with T2 glottic cancer specifically showed no difference in 5-year local control between transoral surgery (1156 patients; 77.3%) and EBRT (3191 patients; 75.8%).⁵⁴⁴ However, a meta-analysis including 11 studies showed that OS ($P = .04$) and laryngeal preservation ($P < .001$) were both better in patients who were treated with transoral laser microsurgery, compared to patients treated with RT.⁵⁴⁵ The choice of treatment modality depends on anticipated functional outcome, the patient's wishes, reliability of follow-up, and general medical condition.⁵⁴⁶ In patients with significant pulmonary comorbidity, total laryngectomy may be preferable over endoscopic or open partial laryngectomy. Partial laryngeal surgery should be carefully considered if adjuvant RT is likely. Consideration should be given to any suspicious lymphadenopathy and risk of metastatic nodal disease. Neck dissection should be performed as indicated when the primary site is treated surgically. In patients with T1–2 node-negative cancer of the supraglottic larynx, lymph node dissection is associated with greater OS.⁵⁴⁷ T1–2 supraglottic cancers have a significant risk of occult nodal disease at presentation.

Postoperative adjuvant treatment depends on the presence or absence of adverse features, such as margin status, nodal staging, and any extranodal extension. In the event of close or positive margins in organ preservation surgery, re-resection to negative margins may be considered. This may or may not require a total laryngectomy to achieve.

Resectable, advanced-stage glottic and supraglottic primaries are usually managed with a combined modality approach (see *Cancer of the Glottic Larynx* and *Cancer of the Supraglottic Larynx* in the NCCN Guidelines for Head and Neck Cancers). If laryngeal preservation is desired, concurrent systemic therapy/RT is recommended, based on results from Intergroup trial RTOG 91-11.^{283,289} R91-11 was a successor trial to the VA trial and compared three non-surgical regimens: 1) induction cisplatin/5-FU followed by RT (control arm and identical to that in the VA trial); 2) concurrent RT and high-dose cisplatin 100 mg/m² days 1, 22, and 43; and 3) RT alone. RT was uniform in all three arms (70 Gy/7 weeks, 2 Gy/fraction), as was the option of surgery (including total laryngectomy) for relapsed/refractory disease in all arms. Patients with stage III and IV (M0) disease were eligible, excluding T1 primaries and high-volume T4 primaries (tumor extending more than 1 cm into the base of the tongue or tumor penetrating through cartilage). The key findings of the R91-11 trial were: 1) a statistically significant higher 2-year laryngeal preservation (local control) rate of 88% for concurrent RT with cisplatin, compared to 74% for induction chemotherapy and 69% for RT alone; 2) no significant difference in laryngeal preservation between induction and RT alone treatments; and 3) similar survival for all treatment groups. Based on these results, concurrent RT and systemic therapy (cisplatin preferred [category 1]) is a treatment option for achieving laryngeal preservation for T3, any N glottic and supraglottic cancers.²⁸⁹ Long-term follow-up (10 years) of R91-11 indicates that laryngeal preservation continues to be better (ie, statistically different) with concurrent cisplatin/RT when compared with either induction chemotherapy or RT alone.²⁸³ OS was not statistically





different for all treatment groups; there was more non–cancer-related mortality among patients treated with concurrent cisplatin/RT.

Definitive RT (without systemic therapy) is an option for patients with T3, N0–1 disease who are medically unfit or refuse systemic therapy (see *Cancer of the Glottic Larynx* and *Cancer of the Supraglottic Larynx* in the NCCN Guidelines for Head and Neck Cancers). Surgery is also an option for this patient population. For those patients whose disease persists after systemic therapy/RT or RT, surgical therapy is indicated (see *Post-Chemoradiation or RT Neck Evaluation in Follow-up Recommendations* in the NCCN Guidelines for Head and Neck Cancers).

Induction chemotherapy with management based on response is an option for all but T1–2, N0 glottic and supraglottic cancer. Based on the long-term update of RTOG 91-11, induction chemotherapy is an option for patients who require (are amenable to) total laryngectomy.²⁸³ After a complete or partial response with induction chemotherapy for patients with laryngeal cancer, RT alone is recommended (category 1);²⁸³ systemic therapy/RT is a category 2B recommendation after a partial response^{297,298,548} (see *Cancer of the Glottic Larynx* and for *Cancer of the Supraglottic Larynx* in the NCCN Guidelines for Head and Neck Cancers).

For patients with glottic and supraglottic T4a tumors, the recommended treatment approach is total laryngectomy with possible hemi- or total thyroidectomy and appropriate neck dissection(s) followed by adjuvant treatment (RT or systemic therapy/RT)⁵⁴⁹ (see *Cancer of the Glottic Larynx*, *Cancer of the Supraglottic Larynx*, and *Principles of Surgery* in the NCCN Guidelines for Head and Neck Cancers). For selected patients with T4a tumors who decline surgery, the NCCN Panel recommends: 1) considering concurrent systemic therapy/RT; 2) clinical trials; or 3) induction chemotherapy with additional management based on response.^{283,289}

Radiation Therapy Fractionation

Fractionation for RT is discussed in the algorithm (see *Cancer of the Glottic Larynx: Principles of Radiation Therapy* and *Cancer of the Supraglottic Larynx: Principles of Radiation Therapy* in the NCCN Guidelines for Head and Neck Cancers). For patients with T1, N0 disease of the glottic larynx, an accelerated dosing schedule of 63 Gy (2.25 Gy/fraction) is preferred over conventional fractionation (66 Gy, 2.0 Gy/fraction), based on results of a prospective randomized trial showing that this accelerated dosing schedule was associated with better 5-year local control, compared to a conventional dosing schedule (92% vs. 77%, respectively; $P = .004$), in 180 patients with stage I cancer of the glottic larynx.¹⁶⁶ A dosing schedule of 50–52 Gy (3.12–3.28 Gy/fraction) may also be considered for patients with comorbidities or travel logistics or who are older adults.⁵⁵⁰

Follow-up/Surveillance

Recommendations for surveillance are provided in the algorithm (see *Follow-up Recommendations* in the NCCN Guidelines for Head and Neck Cancers). Serial endoscopy is recommended during follow-up examinations and may be supplemented with high-resolution, advanced radiologic imaging because of the scarring, edema, and fibrosis that occur in the laryngeal tissues and neck after high-dose RT.

Paranasal Tumors (Maxillary and Ethmoid Sinus Tumors)

Tumors of the paranasal sinuses are rare, and patients are often asymptomatic until late in the course of their disease. Tumors of the maxillary sinus are more common than those of the ethmoid sinus or nasal cavity.³⁷⁷ Workup is similar for ethmoid and maxillary sinus tumors (see *Ethmoid Sinus Tumors* and *Maxillary Sinus Tumors* in the NCCN Guidelines for Head and Neck Cancers).





Although the most common histology for these tumors is squamous cell carcinoma, a variety of histologies have been reported including intestinal type adenocarcinoma, esthesioneuroblastoma (also known as olfactory neuroblastoma), minor salivary gland tumors, and undifferentiated carcinoma (eg, sinonasal undifferentiated carcinoma [SNUC], small cell, and sinonasal neuroendocrine carcinoma [SNEC]).⁵⁵¹⁻⁵⁵⁴ The defining features of esthesioneuroblastoma, SNUC, and SNEC continue to be debated,⁵⁵⁵ and patients diagnosed with these diseases should be referred to a center of expertise and encouraged to enroll in clinical trials.

Locoregional control and incidence of distant metastasis are dependent on T stage, N stage, and tumor histology.⁵⁵⁶ However, T stage remains the most reliable predictor of survival and locoregional control (see Table 6).³⁷⁸ MM also occurs in the paranasal sinus region, nasal cavity, and oral cavity (see *Mucosal Melanoma* in the NCCN Guidelines for Head and Neck Cancers). Sarcoma and lymphoma should also be considered in the differential diagnosis when evaluating a patient with a paranasal sinus tumor (see the NCCN Guidelines for Soft Tissue Sarcoma and the NCCN Guidelines for Non-Hodgkin Lymphomas, available at www.NCCN.org).^{557,558}

Ethmoid Sinus Tumors

Patients with early-stage ethmoid sinus cancer are typically asymptomatic or have minor symptoms of nasal stuffiness or epistaxis. These neoplasms are often found after a routine nasal polypectomy or during the course of a nasal endoscopic examination. For a patient with gross residual disease left behind after an initial endoscopic procedure, an oncologically complete resection of the residual tumor is required. This may be done endoscopically or with an open approach. In some instances, this procedure may entail an anterior craniofacial resection to remove the cribriform plate and intracranial component of the tumor to ensure clear surgical margins. Nodal involvement is rare in ethmoid sinus tumors, and lymph node metastasis is associated with poor prognosis.⁵⁵⁹ Patients with

ethmoid sinus cancer who have N+ neck disease should undergo neck dissection with appropriate risk-based adjuvant therapy. Patients with high-grade tumors have worse survival outcomes compared to those with low-grade tumors.⁵⁶⁰

Most patients with ethmoid sinus cancer present after having had an incomplete endoscopic resection. The patient who is diagnosed after incomplete resection (eg, polypectomy)—and has no documented residual disease on physical examination, imaging, and/or endoscopy—should be treated with surgical resection if feasible (see *Ethmoid Sinus Tumors* in the NCCN Guidelines for Head and Neck Cancers). If no adverse pathologic features are found, complete surgical resection may obviate the need for postoperative RT in T1 patients only (category 2B). In patients with high-risk pathologic features, such as positive or close margins, high-grade lesions or other unfavorable histology, and/or intracranial and/or intraorbital extension, postoperative systemic therapy/RT should be considered (category 2B).

RT or concurrent systemic therapy/RT may be considered as definitive treatment in patients for whom a surgical resection is not possible.

Radiation therapy fractionation for patients with ethmoid sinus tumors is described in *Ethmoid Sinus Tumors: Principles of Radiation Therapy* in the NCCN Guidelines for Head and Neck Cancers. IMRT is preferred due to the proximity of this anatomic area to the optic structures; proton therapy is preferred if the normal tissue constraints cannot be met by IMRT.

Systemic therapy/RT may be considered to preserve the orbital contents and avoid surgery in patients with T4 disease, based on limited case series.^{561,562} In these patients, induction and concurrent chemotherapy may be given in combination with RT. A retrospective study including 123 patients with stage III or IV sinonasal squamous cell carcinoma treated from 1988 to 2017 at an NCCN Member Institution showed an ORR of 62.6% (71 partial responses, 6 complete responses) following treatment

with induction chemotherapy.⁵⁶³ Two-year OS, 2-year DFS, and rate of orbital preservation were 61.4%, 67.9%, and 81.5%, respectively. Distant metastasis occurred in only 6.5%.

In a single center retrospective study including 95 patients with SNUC, concurrent systemic therapy/RT following complete or partial response to induction chemotherapy (ie, etoposide with platinum-based therapy) was associated with a 5-year DSS rate of 81% (95% CI, 69%–88%), compared to 59% (95% CI, 53%–66%) for the entire sample.⁵⁶⁴ The DSS rate for patients who received surgery with adjuvant therapy following a less than partial response to induction chemotherapy was 39% (95% CI, 30%–46%). Definitive trials of induction chemotherapy prior to surgery are currently under way within the U.S. cooperative groups. Systemic therapy should routinely be part of the overall treatment for patients with SNUC with neuroendocrine features; small cell, high-grade olfactory esthesioneuroblastoma; or SNEC histologies.⁵⁶⁵⁻⁵⁷⁴ After curative-intent treatment, long-term follow-up is necessary for esthesioneuroblastoma, because recurrence can occur even after 15 years.^{573,575,576}

For patients with metastatic disease, options include a platinum combined with etoposide (with or without concurrent RT)^{565,577,578} and cyclophosphamide/doxorubicin/vincristine (category 2B). Because of a paucity of data concerning the use of systemic therapies, appropriate use of other systemic options, including immunotherapy, remains undefined.

Maxillary Sinus Tumors

Surgical resection followed by postoperative therapy remains a cornerstone of treatment for most maxillary sinus tumors, except limited extent T1–2 tumors resected with negative margins (see *Maxillary Sinus Tumors* in the NCCN Guidelines for Head and Neck Cancers).⁵⁷⁹⁻⁵⁸² The principles are generally similar to those described above for ethmoid sinus tumors. For patients with SNUC with neuroendocrine features; small cell,

high-grade olfactory esthesioneuroblastoma; or SNEC histologies, systemic therapy should be routinely included as part of the treatment plan (see *Ethmoid Sinus Tumors* in this Discussion). Participation in clinical trials is recommended for patients with malignant tumors of the paranasal sinuses.

RT fractionation for patients with maxillary sinus tumors is described in *Maxillary Sinus Tumors: Principles of Radiation Therapy* in the NCCN Guidelines for Head and Neck Cancers. Studies using IMRT have shown that it reduces the incidence of complications, such as radiation-induced ophthalmologic toxicity, although the 5-year OS rate was not improved.^{222,581,583-586} Similar to the recommendation for ethmoid sinus tumors, IMRT is preferred in this anatomic area due to proximity to the visual structures and proton therapy is preferred if the normal tissue constraints cannot be met by IMRT.

Follow-up

Recommendations for surveillance are provided in the algorithm (see *Follow-up Recommendations* in the NCCN Guidelines for Head and Neck Cancers).

Very Advanced Head and Neck Cancers

The algorithms for very advanced H&N cancers include: 1) newly diagnosed locally advanced T4b (M0); 2) newly diagnosed unresectable regional nodal disease, typically N3; 3) metastatic disease at initial presentation (M1); or 4) recurrent or persistent disease. The treatment goal is usually cure for patients with newly diagnosed locoregional but unresectable disease. For recurrent disease, the goal is cure if surgery or radiation remains feasible, or palliation if the patient has received previous RT and the disease is unresectable. For patients with widely metastatic disease, the goal is palliation or prolongation of life.



**Treatment**

The treatment of patients with unresectable locoregional, persistent, recurrent, or metastatic H&N cancers is dictated by the patient's PS and intent of treatment (ie, palliative vs. curative). Patients with good PS may tolerate a wide range of treatment options, whereas patients with reduced PS cannot.

Newly Diagnosed Locoregionally Advanced Disease

In patients with a PS of 0 or 1, the recommended treatment of newly diagnosed, very advanced disease is concurrent systemic therapy/RT, with a large amount of phase III data supporting high-dose cisplatin as a category 1 preferred recommendation (see *Primary Systemic Therapy with Concurrent RT* under *Systemic Therapy* in this Discussion).^{260,283} There are also considerable phase III data from Europe that support the use of carboplatin/5-FU with concurrent RT.¹⁷⁹ This treatment is also considered a category 1 preferred option. Cisplatin-based induction systemic therapy has been studied, followed by RT alone or chemoradiation with a weekly platinum or cetuximab.³⁰⁹ However, an improvement in OS with the incorporation of induction chemotherapy, compared to proceeding directly to state-of-the-art concurrent systemic therapy/RT, has not been established in randomized studies.^{301,302} Cetuximab with concurrent RT is a category 2B option based on phase II and phase III data but is distinctly inferior to cisplatin with concurrent RT, particularly in patients with HPV-positive disease, as discussed above (see *Primary Systemic Therapy with Concurrent RT* under *Systemic Therapy* in this Discussion).^{277,280,281,587} Other chemoradiation options that are also category 2B based on less panel consensus include carboplatin/paclitaxel and weekly cisplatin 40 mg/m².⁵⁸⁸⁻⁵⁹⁰ Category 2B chemoradiation options that the panel has deemed useful only in select circumstances are 5-FU/hydroxyurea, cisplatin with infusional 5-FU, and cisplatin/paclitaxel.^{591,592} Other options for patients with a PS of 2–3 are described in the algorithm (see *Treatment of Newly Diagnosed (M0) T4b, N0–3 or Unresectable Nodal Disease or*

Unfit for Surgery in the NCCN Guidelines for Head and Neck Cancers). Primary systemic therapy/RT regimens are listed in the *Principles of Systemic Therapy* in the NCCN Guidelines for Head and Neck Cancers. Radiation therapy fractionation for patients with newly diagnosed, very advanced disease is described in the *Very Advanced Head and Neck Cancers: Principles of Radiation Therapy* in the NCCN Guidelines for Head and Neck Cancers.

Metastatic Disease

For patients with metastatic (M1) disease at initial presentation, palliative adjunctive measures include RT, surgery, analgesics, and other therapies to control manifestations of disease spread (eg, pain, hypercalcemia, malnutrition). Locoregional treatment (eg, surgery, RT, or ablative therapies) may be used for oligometastatic disease.⁵⁹³⁻⁵⁹⁵

Historically, single-agent and combination systemic therapy have both been used.⁵²³ Response rates to single-agent therapies range from 15% to 35%.^{524,596,597} Randomized trials assessing a cisplatin-based combination regimen (cisplatin/5-FU) versus single-agent therapy with cisplatin, 5-FU, or methotrexate showed significantly higher response rates, but no difference in OS and greater toxicity for the combination regimen.^{513,514,517,598,599} Complete response is associated with longer survival and, although infrequent, has been reported more often with combination regimens.⁵¹⁴ A phase III randomized trial (EXTREME) of 442 patients found that cetuximab plus cisplatin/5-FU or carboplatin/5-FU improved response rate (36% vs. 20%; $P < .001$) and median survival compared to the standard chemotherapy doublet of platinum/5-FU in a patient population predominantly linked to tobacco and alcohol use (10.1 vs. 7.4 months; $P = .04$).⁶⁰⁰ A randomized phase III trial found no significant difference in survival when comparing cisplatin/5-FU and cisplatin/paclitaxel.⁵¹³





Trials evaluating immune checkpoint inhibitors demonstrated efficacy in patients with recurrent or metastatic SCCHN.⁶⁰¹⁻⁶⁰³ Pembrolizumab, an anti-PD-1 antibody, was evaluated as a first-line option for recurrent or metastatic SCCHN in the KEYNOTE-048 trial ($N = 882$).⁶⁰¹ Patients were randomized to receive pembrolizumab, pembrolizumab with a platinum and 5-FU, or the EXTREME regimen. In the total population, an OS benefit was observed in the pembrolizumab/platinum/5-FU arm, compared to the EXTREME arm (median OS 13 vs. 10.7 months, respectively; HR, 0.77; 95% CI, 0.63–0.93; $P = .003$). PFS, however, did not significantly differ between these two study arms. In patients with a PD-L1 combined positive score (CPS) of ≥ 20 or ≥ 1 , median OS was better in patients who received pembrolizumab monotherapy, compared to those who received the EXTREME regimen (median 14.9 vs. 10.7 months, respectively; HR, 0.61; 95% CI, 0.45–0.83; $P < .001$, for CPS ≥ 20 ; median 12.3 vs. 10.3 months, respectively; HR, 0.78; 95% CI, 0.64–0.96; $P = .009$, for CPS ≥ 1). Median duration of response was greater in patients treated with pembrolizumab monotherapy or pembrolizumab with chemotherapy, compared to patients treated with the EXTREME regimen. It should be noted that Grade 3–5 toxicity was observed in 85% of patients receiving pembrolizumab/platinum/5-FU, and in 55% of patients on pembrolizumab monotherapy.

The panel considers immunotherapy as the preferred first-line systemic therapy option for all patients with recurrent, unresectable, or metastatic disease who have no surgical or radiotherapeutic option. Specifically, pembrolizumab/platinum/5-FU is a category 1 option based on the results of KEYNOTE-048, and this combination regimen may be particularly suitable in patients with a PS of 0 or 1 and either a large burden of disease or nearing a clinical crisis.⁶⁰¹ The panel also considers pembrolizumab monotherapy to be a preferred first-line option for patients with CPS ≥ 1 (category 1 if CPS ≥ 20). Other combination regimens recommended by the panel for treatment of metastatic SCCHN

include: 1) cisplatin or carboplatin, plus 5-FU with cetuximab (category 1)[;]⁶⁰⁰ 2) cisplatin or carboplatin, plus a taxane;^{512,513} 3) cisplatin with cetuximab;^{518,604} 4) cisplatin with 5-FU;^{513,514} or 5) cetuximab with a platinum and a taxane.⁶⁰⁴⁻⁶⁰⁸ Extrapolating from Guigay et al,⁶⁰⁸ a taxane can be considered, when used in combination with pembrolizumab and a platinum,⁶⁰¹ but pembrolizumab/platinum/paclitaxel is a category 2B option based on less panel consensus and less evidence than for use of docetaxel in this combination. Pembrolizumab combined with cetuximab is also a category 2B option for recurrent or metastatic disease based on results from a small non-randomized phase II trial ($N = 33$), which showed an ORR of 45% and a median OS of 18 months.⁶⁰⁹ Treatment-related adverse events leading to treatment discontinuation occurred in 15% of the patients. Single agents recommended by the panel include cisplatin, carboplatin, paclitaxel, docetaxel, 5-FU, methotrexate, capecitabine, and cetuximab.^{514,517-525,527,528,610,611}

Locoregionally Recurrent or Persistent Disease

A multidisciplinary evaluation is critical in defining appropriate therapy for patients with local and/or regional disease recurrence or persistence without distant metastasis. A subset of these patients can be approached with curative intent local therapy, and the therapeutic options depend on several factors including: type of prior therapy (surgery vs. radiation), interval between prior therapy and recurrence, desire for functional preservation, and patient PS.

In general, surgery is recommended for resectable recurrent or persistent locoregional disease, in the absence of distant metastatic disease; adjuvant therapy depends on pathologic risk factors. Patients with resectable recurrent or persistent locoregional disease who have not previously been treated with RT may also be treated with concurrent systemic therapy/RT [high-dose cisplatin is the preferred (category 1) systemic agent²⁶⁰]. Combination systemic therapy followed by RT or





systemic therapy/RT (category 2B) may be considered for cytoreduction or symptom control, followed by local therapy such as surgery as clinically indicated.

Among patients with unresectable recurrence or persistence in a previously non-irradiated field, RT with concurrent systemic therapy is recommended, with the duration of RT and choice of systemic agent dependent on the PS. No randomized data exist that define a preferred systemic therapy/RT combination in this setting, although early phase studies have explored carboplatin, PD-1 inhibitors, and cetuximab. In situations where patient or tumor factors render patients as poor candidates for curative-intent radiation or surgery, the treatment approach is the same as that for patients with metastatic disease; however, in the absence of distant metastatic disease and/or in the presence of symptoms, re-irradiation with systemic therapy is increasingly feasible (see below). Locoregional treatment such as palliative radiation may be considered in the presence of distant metastasis with locoregional failure to alleviate tumor burden-related symptoms. RT fractionation for patients with recurrent or persistent disease is described in *Very Advanced Head and Neck Cancers: Principles of Radiation Therapy* in the NCCN Guidelines for Head and Neck Cancers).

Reirradiation

Reirradiation may be offered to patients with locally and/or regionally recurrent or persistent H&N cancer, using IMRT, PBT, or SBRT. A randomized phase III multicenter trial in France ($N = 130$) showed that reirradiation combined with systemic therapy in patients following a resected recurrence improves DFS, compared to patients receiving only surgery (HR, 1.68; 95% CI, 1.13–2.50; $P = .01$).⁶¹² However, the toxicity of this regimen was considerable, with grade 3 of 4 acute toxicity (mucositis/pharyngitis) in 28% of patients; however, results achieved using the older techniques in this study may not apply to the current day.

SBRT with or without cetuximab following surgery for relapsed or refractory disease has been investigated in an institutional report ($N = 28$).⁶¹³

Advanced RT techniques should be used for reirradiation. A retrospective review of 227 patients who were treated at an NCCN Member Institution showed that IMRT-based reirradiation of the H&N may be associated with local control and improved survival rates, but toxicity rates were considerable, with adverse events grade 3 or higher occurring in 16% of patients at 2 years.^{537,614} Use of concurrent systemic therapy may be associated with greater risk of toxicity. Rates for 1-year local control, distant control, DFS, and OS were 51%, 90%, 49%, and 64%, respectively, and adverse events grade 3 or higher were rare. The best outcomes for SBRT for reirradiation are in patients with smaller tumors (<25 cc) and no skin involvement. Intraoperative RT (IORT) and brachytherapy may also be used for select patients at high-volume centers.⁶¹⁵⁻⁶¹⁷

The decision to treat with reirradiation should take into account comorbidity, the toxicity of previous treatment methods, organ dysfunction, and the amount of time that has passed since previous treatment.⁶¹⁸⁻⁶²¹ Treatment planning should at a minimum take spinal cord and laryngeal lifetime dose limits into account so that the safest maximum dose is delivered.^{618,622,623} PBT may be used for reirradiation when normal tissue constraints cannot be met by photon-based therapy.^{537,624-626} Retrospective studies show that PBT used for reirradiation may be associated with good outcomes (eg, 65%–84% OS, improved locoregional control, freedom from distant metastasis) and acceptable toxicity.^{624,625} However, in one retrospective study, three patients died (out of 60), possibly due to reirradiation-related effects.⁶²⁴

Dosing schedules that may be used for reirradiation are described in *Radiation Techniques* in the NCCN Guidelines for Head and Neck





Cancers. Radiation volumes should usually include only volumes of known disease, to minimize the amount of tissue receiving high doses in previously irradiated regions. Therefore, prophylactic treatment (eg, elective nodal irradiation) is not routinely indicated.⁶²⁷ There are currently knowledge gaps regarding the appropriate use of irradiation, and patients should be encouraged to enroll in clinical trials.^{537,618}

Disease That Has Progressed on or After Platinum Therapy

For failure of platinum-based therapy, options are listed in the Guidelines (see *Principles of Systemic Therapy for Non-Nasopharyngeal Cancer: Recurrent, Unresectable, or Metastatic* in the NCCN Guidelines for Head and Neck Cancers).

Nivolumab was assessed in a phase III RCT including 361 patients with recurrent SCCHN whose disease had progressed within 6 months following platinum-based chemotherapy.⁶⁰³ With a median follow-up of 5.1 (range, 0–16.8) months, the OS was significantly greater in patients given nivolumab, compared to patients given standard second-line single-agent systemic therapy (methotrexate, docetaxel, or cetuximab), (HR, 0.70; 97.73% CI, 0.51–0.96; $P = .01$). One-year survival was also greater for patients who received nivolumab, relative to patients who received standard therapy (36.0% vs. 16.6%, respectively), and response rate was higher (13.3% vs. 5.8%, respectively), but median PFS was not significantly different between the two groups (2.0 vs. 2.3 months, respectively; $P = .32$). In prespecified exploratory analyses, the OS benefit in patients treated with nivolumab appeared to be confined to those patients with a tumor PD-L1 expression level of 1% or more ($n = 149$) (8.7 vs. 4.6 months; HR, 0.55; 95% CI, 0.36–0.83). In patients with tumor PD-L1 expression level less than 1% ($n = 111$), no OS advantage was demonstrated for the nivolumab-treated patients (5.7 vs. 5.8 months; HR, 0.89; 95% CI, 0.54–1.45). Grade 3 or 4 treatment-related adverse events occurred in 13.1% of patients who received nivolumab,

compared to 35.1% of patients who received standard therapy. These results indicate that nivolumab prolongs survival in patients with recurrent or metastatic squamous cell H&N cancer that has progressed after platinum-based chemotherapy, relative to patients who receive standard single-agent systemic therapy. There are two FDA-approved dosing regimens for nivolumab for treatment of SCCHN: 240 mg every 2 weeks or 480 mg every 4 weeks.⁶²⁸

Pembrolizumab was initially studied at a dose of 10 mg/kg given every 2 weeks in the SCCHN cohort of the KEYNOTE-012 trial, and clinical activity was identified.⁶²⁹ A lower, fixed-dose schedule using pembrolizumab 200 mg every 3 weeks was subsequently assessed in a phase 1b expansion cohort of 132 patients with recurrent or metastatic SCCHN.⁶³⁰ At 6 months, the OS rate was 59%, and the PFS was 23%, with an ORR of 18%. Observed responses appeared durable, although the follow-up was limited (median, 9 months). Pembrolizumab was also generally well-tolerated.⁶²⁹ Pooled analyses after long-term follow-up of the initial and expansion cohorts ($N = 192$) showed a 1-year OS rate of 38%.⁶³¹ Among the 34 responders, 85% of the responses lasted 6 months or longer, and 71% lasted 12 months or longer. The FDA has approved an alternate dosing regimen of pembrolizumab 400 mg every 6 weeks across all currently approved adult indications.⁶³²

Based on results of the phase 1b KEYNOTE-012 trial, pembrolizumab was evaluated in the phase III KEYNOTE-040 trial.⁶⁰² Patients with recurrent or metastatic SCCHN ($N = 495$) were randomized to receive pembrolizumab or another systemic therapy (methotrexate, docetaxel, or cetuximab). Median OS was greater for the pembrolizumab arm compared to the standard-of-care arm (8.4 vs. 6.9 months; HR, 0.80; 95% CI, 0.65–0.98; $P = .016$). When analyses were stratified by PD-L1 status, the results for OS were significantly better with pembrolizumab only for patients with tumors that have PD-L1 expression. Exploratory





health-related QOL analyses showed that patients treated with pembrolizumab had stable functioning and symptoms through 15 weeks, compared to the patients treated with standard-of-care, for whom a decline was observed.⁶³³ Pembrolizumab monotherapy was also evaluated for previously treated tumors with high microsatellite instability (MSI-H) in the phase II KEYNOTE-158 basket trial, which included one patient with SCCHN.⁶³⁴ The ORR for the entire sample (N = 233) was 34.3% (95% CI, 28.3%–40.8%), median PFS was 4.1 months (95% CI, 2.4–4.9), and median OS was 23.5 months (95% CI, 13.5 months–not reached).

The nonrandomized phase II KEYNOTE-055 trial studied pembrolizumab in 171 patients with SCCHN that progressed following treatment with both a platinum and cetuximab.⁶³⁵ The ORR was 16% (95% CI, 11%–23%), and the mean duration of response was 8 months.

Afatinib was compared to methotrexate in patients with recurrent or metastatic H&N cancer who had progressed on or after platinum-based therapy (N = 483) in the phase III LUX-Head & Neck 1 RCT.⁶³⁶ Patients randomized to receive afatinib had greater PFS compared to patients randomized to receive methotrexate (2.6 vs. 1.7 months; *P* = .03), but there were no significant differences for OS.⁶³⁶ A randomized phase II trial comparing afatinib to cetuximab in patients with recurrent or metastatic H&N cancer who had progressed on or after platinum-based therapy (N = 121) showed comparable response rates between the two drugs.⁶³⁷

The panel recommends immunotherapy (nivolumab and pembrolizumab) as category 1 preferred options for patients with recurrent or metastatic SCCHN who have progressed on or following platinum-based chemotherapy based on high-quality evidence.^{602,603} Pembrolizumab is also an option for treatment of MSI-H disease.⁶³⁴ Despite the ambiguities of PD-L1 testing and definitions, PD-L1 expression may be associated

with better outcomes from treatment with immunotherapy for recurrent or metastatic SCCHN (ie, greater likelihood of response to pembrolizumab and greater survival benefit in response to nivolumab). For all other systemic therapy options recommended by the panel, there are no clear advantages of one agent over another in the subsequent-line setting, although response rates seem to be highest with taxanes. Afatinib has a PFS benefit, but not an OS benefit, over methotrexate⁶³⁶ and is a category 2B systemic therapy option for non-nasopharyngeal persistent H&N cancer or cancer that has progressed on or after platinum-containing chemotherapy.

Occult Primary Cancer

Occult or unknown primary H&N cancer is defined as metastatic carcinoma in a cervical lymph node without an identifiable primary site after appropriate investigation. This is an uncommon disease entity, accounting for approximately 5% of patients presenting to referral centers. The most frequent histology is squamous cell carcinoma. Although patients with very small tonsil and tongue base cancers frequently present with enlarged neck nodes and are initially classified as having an unknown primary, most will eventually be diagnosed by directed biopsy and tonsillectomy. The emergence of the primary site after therapy and during follow up is rare. H&N cancer of unknown primary site is a highly curable disease. After appropriate evaluation and treatment, most patients experience low morbidity and long-term disease control.

Workup

The majority of patients older than 40 years who present with a neck mass prove to have malignant lymph node involvement. In situations where metastatic carcinoma is found in cervical lymph nodes, the primary site is almost always discovered in the course of a complete H&N examination and imaging evaluation. FNA is the preferred diagnostic procedure when a malignant cervical lymph node is suspected. FNA obtained from cystic and





necrotic lymph nodes may be non-diagnostic, and, in these situations, a core biopsy may be obtained. Open biopsy should not be performed unless the patient is prepared for definitive surgical management of the malignancy, which may entail a neck dissection, and patients should be counseled accordingly in the preoperative period.

Patients with a biopsy-proven carcinoma of a cervical lymph node require a thorough history with emphasis on tobacco exposure, prior cancer history, including previous resected early stage cutaneous malignancies, and ethnic descent from endemic NPC regions. A physical examination documenting cervical lymph node levels may inform potential primary sites. These patients require dedicated imaging of the H&N. This can be accomplished through contrast-enhanced CT imaging. An FDG PET/CT may reveal a primary site not visible on contrast-enhanced CT imaging.^{638,639}

When a needle biopsy shows squamous cell carcinoma, adenocarcinoma, or anaplastic/undifferentiated epithelial cancer without a primary site, additional studies are needed (see *Occult Primary* in the NCCN Guidelines for Head and Neck Cancers). High-risk HPV and EBV testing are recommended for squamous cell or undifferentiated histology.^{526,640-644} High-risk HPV and EBV testing can be useful in workup and management of cancers of the neck of unknown primary, and patients with EBV- or HPV-related cervical adenopathy are staged according to the classification for nasopharyngeal and HPV-positive oropharyngeal cancer, respectively.^{645,646}

A thorough operative examination of at-risk mucosal sites is an important component in the workup of a patient with an occult primary, especially in scenarios where CT or PET imaging do not reveal the primary site. During this procedure, directed biopsies of areas of mucosal abnormalities suspicious for the primary site are undertaken. Randomly directed biopsies of normal-appearing mucosa in potential primary sites have a low

yield and seldom disclose a primary cancer. Many primary cancers are identified after tonsillectomy. However, the therapeutic benefit of this surgery is uncertain because, when patients have been treated without tonsillectomy, only a few develop a clinically significant primary tumor.

Treatment

Neck dissection is recommended for all patients with thyroglobulin-negative and calcitonin-negative adenocarcinoma (see *Occult Primary* in the NCCN Guidelines for Head and Neck Cancers). If the metastatic adenocarcinoma presents high in the neck, parotidectomy may be included with the neck dissection. After neck dissection, management depends on the findings (ie, N1 without extranodal extension, N2 or N3 without extranodal extension, or extranodal extension) (see *Occult Primary* in the NCCN Guidelines for Head and Neck Cancers).

Due to the infrequency of this disease, high-level prospective evidence to guide clinical management is lacking. Among NCCN Member Institutions, significant variation exists regarding the management of squamous cell carcinoma, poorly differentiated or nonkeratinizing squamous cell carcinoma, anaplastic cancer (not thyroid) of unknown primary site, or other uncommon histologies. The panel members believe such patients should be managed with a neck dissection. RT is also an option for patients with N1 disease, as a retrospective single-institution study showed that IMRT in patients with cervical lymph node metastasis from an unknown primary was associated with good local control and survival outcomes.⁶⁴⁷ Among N2–3 squamous cell carcinomas with occult primary that are not managed surgically, recommendations are based on less panel consensus: concurrent systemic therapy/RT (category 2B) or induction chemotherapy followed by chemoradiation or RT (category 3). A neck dissection may be recommended after treatment with RT and/or systemic therapy, depending on the clinical response. Since HPV-positive

occult primary is likely located in the tonsil or base of tongue regions, radiation targets may be limited to these mucosal regions (see *Cancer of the Oropharynx [p16-positive]* in the NCCN Guidelines for Head and Neck Cancers).⁴⁰⁷

Postoperative therapy among patients with occult primary squamous cell carcinoma is based on the amount of nodal disease and the presence or absence of extranodal extension. For N1 disease without extranodal extension, NCCN Panel members recommend either: 1) RT that encompasses the target volume; or 2) careful observation with regular H&N examinations. Postoperative RT or consideration of concurrent chemoradiation (category 2B for chemoradiation) is recommended for N2 or N3 disease without extranodal extension (see *Occult Primary* in the NCCN Guidelines for Head and Neck Cancers). For extranodal extension, concurrent chemoradiation is a category 1 recommendation; RT alone is an option (see *Occult Primary* in the NCCN Guidelines for Head and Neck Cancers).^{131,132}

Definitive and postoperative treatment of EBV-positive disease should be treated as nasopharyngeal cancer (see *Cancer of the Nasopharynx* in the NCCN Guidelines for Head and Neck Cancers).⁶⁴⁸

Salivary Gland Tumors

Salivary gland tumors can arise in the major salivary glands (ie, parotid, submandibular, sublingual) or in one of the minor salivary glands, which are widely spread throughout the aerodigestive tract.⁶⁴⁹ Many minor salivary gland tumors are located on the hard palate. Approximately 20% of the parotid gland tumors are malignant; the incidence of malignancy in submandibular and minor salivary gland tumors is approximately 50% and 80%, respectively. These malignant tumors constitute a broad spectrum of histologic types, including mucoepidermoid, acinic, adenocarcinoma, adenoid cystic carcinoma, malignant myoepithelial tumors, and squamous

cell carcinoma. The primary diagnosis of squamous cell carcinoma of the parotid gland is rare; however, the parotid gland is a frequent site of metastasis from skin cancer.⁶⁵⁰ Prognosis and tendency to metastasize vary among these histologic types. Major prognostic factors are histologic grade, tumor size, and local invasion. Staging is done using the AJCC Cancer Staging Manual (8th edition).³⁷⁸

Treatment

The major therapeutic approach for salivary gland tumors is adequate and appropriate surgical resection.⁶⁵¹⁻⁶⁵⁴ Surgical intervention requires careful planning and execution, particularly in parotid tumor surgery because the facial nerve is in the gland. The gland should be preserved if the nerve is not directly involved by the tumor. Most parotid gland tumors are located in the superficial lobe. If the facial nerve is functioning preoperatively, the nerve can be preserved in most patients.⁶⁵⁵ The facial nerve should be sacrificed if there is preoperative facial nerve involvement with facial palsy or if there is direct invasion of the tumor into the nerve where the tumor cannot be separated from the nerve. Malignant deep lobe parotid tumors are rare; however, they are generally a challenge for the surgeon because the patient may require superficial parotidectomy and identification and retraction of the facial nerve to remove the deep lobe parotid tumor.

The panel recommends highly conformal RT techniques such as IMRT, proton, or other heavy ions for definitive radiation treatment. Results from a retrospective cohort study including 545 patients with salivary gland tumors treated between 1997 and 2010 showed better local control and survival outcomes with neutron therapy, relative to photon therapy.⁶⁵⁶ However, risk of late effects with neutron therapy is high and tends to increase over time, with estimates as high as 20% at 9 years.^{657,658} The panel no longer recommends neutron therapy as a general solution for salivary gland cancers due to the diminishing demand, concerns regarding the methodologic robustness of available randomized trial data, and



closure of all but one center in the United States. The panel recognizes the potential clinical value of neutron therapy for select patients.

Most malignant deep lobe parotid tumors will require postoperative RT because of adverse features such as the limitations of surgical margins in the resection of these tumors.^{651,653,659} RT is also used in an adjuvant setting for tumors with other adverse features (eg, intermediate, high grade, T3–4 tumors, or positive lymph nodes),^{652,660,661} systemic therapy/RT (category 2B) can also be considered.⁶⁶² Efficacy data for systemic therapy/RT for patients with advanced salivary gland tumors that have been resected are limited. Extensive safety data are available and may be extrapolated from the management of SCCHN, with some NCCN Member Institutions using platinum-based regimens for these patients. With regard to unresectable salivary gland tumors, the NCCN Panel had less consensus about chemoradiation (which is reflected in the category 2B recommendations), because there are few published trials. Clinical trials are ongoing in this area (eg, NCT01220583, NCT02776163).

Systemic Therapy

Targeted systemic therapy is increasingly becoming an option for patients with distantly metastatic salivary gland tumors. NGS and other biomarker tests should be used to evaluate AR, *NTRK*, *HRAS*, *PIK3CA*, TMB, and HER2 status.^{532,663-672} Since HER2-testing guidelines are currently not available for patients with salivary gland cancers, the panel refers to the ASCO/CAP guidelines for HER2-testing of breast cancers (<https://www.cap.org/protocols-and-guidelines/cap-guidelines/current-cap-guidelines/recommendations-for-human-epidermal-growth-factor-2-testing-in-breast-cancer>).

A significant number of advanced salivary gland tumors with distant metastases are androgen receptor-positive (AR+).⁶⁶⁵⁻⁶⁶⁹ Therefore, the panel recommends that patients with tumors that are AR+ receive androgen receptor therapy (eg, leuprolide, bicalutamide).^{669,673-675}

Two phase III studies including patients with advanced *NTRK* gene fusion-positive cancer (with 22%–38% being salivary gland tumors) showed promising objective response rates of 75% to 100% with the TRK inhibitor larotrectinib.^{670,671} A pooled analysis from a phase II trial and two phase I trials including 54 patients with *NTRK* gene fusion-positive cancer (13% being mammary analogue secretory carcinoma of the salivary gland) showed an objective response rate of 57.4% for entrectinib, another TRK inhibitor.⁶⁷² The FDA approved larotrectinib and entrectinib for treatment of patients with *NTRK* gene fusion-positive tumors, and the panel also recommends *NTRK* therapy options such as larotrectinib and entrectinib for patients with recurrent *NTRK* gene fusion-positive salivary gland tumors and distant metastases.

HER2 positivity has also been found in some advanced salivary gland tumors.^{667,669,676} It is recommended that these patients receive a HER2-targeted treatment option such as trastuzumab.^{669,677} Small series demonstrate that ado-trastuzumab emtansine may be active in patients with previously treated metastatic HER2-positive salivary gland cancers.^{678,679} Nonrandomized phase II trials have also examined trastuzumab combined with other agents for patients with advanced HER2-positive salivary gland cancers. For example, results from an open-label single-center phase II Japanese study including 57 patients with recurrent or metastatic HER2-positive salivary gland cancer showed that trastuzumab combined with docetaxel was associated with a 70.2% ORR (95% CI, 56.6%–81.6%).⁶⁸⁰ Complete response was reached in 14% of patients, partial response was reached in 56.1%, and stable disease was observed in 24.6%. The median PFS was 8.9 months (95% CI, 7.8–9.9), and OS was 39.7 months (95% CI, not reached). A significant number of grade 3 or 4 adverse events were reported in this study (89%, with grade 4 adverse events being reported in 61%). The most common serious adverse events were hematologic: decreased white blood cell, neutrophil, and lymphocyte counts. Results from the ongoing open-label phase II





MyPathway basket study, including 16 patients with advanced HER2-positive, -overexpressed, or -amplified salivary gland cancers, showed that pertuzumab combined with trastuzumab was associated with a 60% ORR.⁶⁸¹ Median duration of response for these patients was 9.2 months, and the regimen was well-tolerated (ie, only one grade 3 treatment-related adverse event). In a pooled analysis of two studies including 17 patients with HER2-positive salivary duct carcinoma, fam-trastuzumab deruxtecan-nxki was associated with an ORR of 47% (all partial responses).⁶⁸² Results are currently only available in abstract form, and this is a category 2B option for these patients.

Pembrolizumab is an option for patients with previously treated TMB-H recurrent, unresectable, or metastatic salivary gland cancer, based on results from the phase II KEYNOTE-158 trial, which included three patients with salivary gland cancer and TMB-H (≥ 10 mut/Mb) disease.⁵³² A confirmed objective response was observed in one patient.

Other systemic therapy options may be used for palliation in advanced disease. Various combinations of chemotherapy agents (ie, cisplatin/cyclophosphamide/doxorubicin, cisplatin/vinorelbine, carboplatin/paclitaxel, carboplatin/gemcitabine) have been shown in small series to be active for some salivary gland malignant histologies, with ORRs ranging from 24% to 60%.⁶⁸³⁻⁶⁸⁶ A small phase II trial also supports use of paclitaxel monotherapy based on a relative risk (RR) of 26% for patients with mucoepidermoid or adenocarcinoma histology; no responses were observed for adenoid cystic carcinoma.⁶⁸⁷ Use of certain tyrosine kinase inhibitors such as axitinib and sorafenib have been evaluated in nonrandomized phase II trials^{688,689} and are recommended by the panel as category 2B options for patients with unresectable, metastatic, or recurrent salivary gland tumors (useful in certain circumstances). Sunitinib⁶⁹⁰ and dovitinib⁶⁹¹ have also been evaluated in phase II trials, but larger trials are needed to determine the efficacy of these options. Lenvatinib as a

treatment option for recurrent or metastatic adenoid cystic carcinoma has been evaluated in two phase II trials, which showed disease control rates of 88% (partial response of 11.5%–15.6%, stable disease in 75%–76.9%).^{692,693} Based on these results and lack of other evidence-based options for recurrent or metastatic adenoid cystic carcinoma, lenvatinib is a category 2B option.

Mucosal Melanoma of the Head and Neck

MM is a rare but highly aggressive neoplasm with a poor prognosis.^{694,695} It mainly occurs throughout the upper aerodigestive tract.⁶⁹⁶ Most MM (70%–80%) occurs in the nasal cavity or paranasal sinus region, and most of the remainder develops in the oral cavity.⁶⁹⁷ The incidence of nasal cavity MM appears to be increasing.⁶⁹⁴ Sinonasal MM is typically confined to the primary site at presentation.⁶⁹⁸ Oral cavity MM more frequently presents with clinically apparent lymph node metastasis.⁶⁹⁹ No etiologic risk factors are yet apparent.

Workup and Staging

The AJCC Cancer Staging Manual (8th edition) includes a staging system for MM (see Table 9).³⁷⁸ The AJCC staging recognizes two key factors specific to MM: 1) the poor prognosis of MM even with a limited primary burden of disease; and 2) there is still some gradation of survival based on the burden of disease as reflected in local, regional, and distant extent. Thus, the AJCC staging system for MM begins with T3, N0 disease as the most limited form of disease (T staging similar to anaplastic thyroid carcinoma), and the staging reflects the local burden of disease, as well as regional and distant extent. In addition, the AJCC staging system reflects the fact that MM occurs at all mucosal sites in the H&N. Therefore, rules for classifying, staging, and surgical principles should be based on the appropriate anatomic site of origin. Workup for these tumors is described in the NCCN Guidelines for Head and Neck Cancers.

Treatment

Although limited data exist on treatment options, primary treatment should be surgical for T3, N0–1 and T4a, N0–1 disease. For T4b disease, although surgery is not generally considered, a multidisciplinary team discussion is suggested to ensure appropriate care.⁷⁰⁰ Neck dissection with postoperative radiation is recommended for clinical nodal disease.^{701,702} Postoperative radiation to the primary site is typically indicated in most cases, as there is evidence that it improves local control, although this may depend on the extent of nodal involvement.⁷⁰³⁻⁷⁰⁵ NCCN strongly encourages clinical trials for all patients with MM to better define treatment choices at all stages of the disease.

Radiation Therapy

The role of RT in MM has not been evaluated in prospective trials. However, results of a randomized trial in cutaneous melanoma are considered relevant to MM in the postoperative setting after surgery at the primary site or neck dissection (see third paragraph in this section).⁷⁰⁶ Retrospective studies in MM have shown local recurrence to be common after surgery alone.⁷⁰⁷ After using postoperative radiation, lower rates of local and neck recurrence have been seen in historical comparison series.^{705,708-711} In unresectable or medically inoperable cases, reasonable local control outcomes using RT followed by systemic therapy have been reported in small cohort series of MMs.⁷¹²⁻⁷¹⁴

Primary size or thickness is not used as a risk factor when considering RT to the primary site; all invasive primaries are considered at high risk for local recurrence. For sinonasal primary sites, target volumes may include the primary site without elective treatment of the neck (see *Mucosal Melanoma* in the NCCN Guidelines for Head and Neck Cancers). Because oral cavity primary sites are felt to be at a higher risk for failure in the neck, elective management with neck dissection and RT may be applied,

although this is not routinely done (see *Mucosal Melanoma* in the NCCN Guidelines for Head and Neck Cancers).

RT is often recommended in the postoperative management of MMs. Indications for postoperative radiation to the neck are generally extrapolated from cutaneous melanoma. An Australian-New Zealand consortium reported on a randomized trial (250 patients) of postoperative RT versus observation in patients with palpable adenopathy from cutaneous primaries. Postoperative RT was associated with a significant reduction in relapse in the nodal basin (19% vs. 31%) and a significant improvement in lymph node field control.⁷⁰⁶ Only 20 patients relapsed who received RT, whereas 34 patients relapsed who received observation only ($P = .04$). However, no significant differences in OS were reported.

Considering this trial and retrospective studies in MM, the NCCN Panel recommends postoperative RT for the following high-risk features: extranodal extension, involvement of two or more neck or intraparotid nodes, any node 3 cm or greater, neck dissection (alone) with no further basin dissection, or recurrence in the neck or soft tissue after initial surgical resection.^{715,716} Conventional fractionation is recommended (at 2 Gy per fraction to a total postoperative dose of 60–66 Gy). The Australian-New Zealand randomized trial used 48 Gy in 20 fractions (240 cGy/fraction) to the neck, axilla, or groin.⁷⁰⁶ However, the NCCN Panel prefers conventional fractionation to somewhat higher total doses (60–66 Gy) in the neck because of concerns about late effects from larger dose per fraction, which may not be fully expressed for many years after treatment. The following schedules may also be used: 1) 48–50 Gy (2.4–3 Gy/fraction); or 2) 30–36 Gy (6 Gy/fraction).^{706,708,716}

IMRT may be very useful in helping to achieve homogenous dose distributions and to spare critical organs, especially in paranasal sinus sites.^{222,584,717} 3D-CRT may also be used. Reports suggest that the use of hypofractionation in cutaneous melanomas (which is convenient) is





associated with good outcomes but no clear advantage in cancer control. Little experience is available using large dose per fraction in mucosal sites. Because of the close proximity of neural structures and risk of late effects, hypofractionation (if used) must be carefully planned and delivered.⁷¹⁷ RT should not be used concurrently with BRAF/MEK inhibitor therapy, as concurrent use has been found to be associated with grade ≥ 3 dermatologic reactions, and potentially lethal hemorrhaging in the liver, lung, and brain have all been reported.⁷¹⁸

Systemic Therapy

Systemic therapy used for cutaneous melanoma (eg, immunotherapy) is recommended for MM (see *Systemic Therapy for Metastatic or Unresectable Disease* in the NCCN Guidelines for Melanoma: Cutaneous, available at www.NCCN.org).^{698,719} In the advanced unresectable or metastatic setting, immune checkpoint inhibitors are the preferred first line therapies to treat MM, either combination CTLA-4 and PD-1 or single agent PD-1 antagonists.⁷¹⁹⁻⁷²⁵ Data suggest that *c-KIT* inhibitors (eg, imatinib) may be useful if progressed on or intolerant of immunotherapy in selected patients with metastatic MM and specific mutations.⁷²⁶⁻⁷²⁹ Therefore, *c-KIT* inhibitors are reasonable to use in patients with MM who have *c-KIT* mutations (ie, exon 11 or 13 mutations).^{719,730,731} While combination BRAF/MEK inhibitors are a treatment option for patients with melanoma who have the V600 mutation of the *BRAF* gene, immunotherapy is favored in the first line setting and patients with MM rarely have mutations in this codon.^{719,731-734}

Adjuvant systemic immunotherapy is an option for MM with nodal involvement. While the majority of patients in melanoma adjuvant trials had cutaneous primaries, some patients with MM were included. Current data supports a relapse free survival benefit for PD-1 inhibitors (eg, nivolumab) administered for 1 year in the adjuvant setting compared with high dose ipilimumab or placebo.^{735,736} An overall survival benefit was

demonstrated for high dose ipilimumab, but the high rate of toxicities is prohibitive.⁷³⁷ In another study of patients with surgically resected MM, cisplatin/temozolomide improved OS over observation alone.⁷³⁸ Neoadjuvant therapy is being investigated in clinical trials.

Follow-up

Recommendations for surveillance are provided in the algorithm (see *Follow-up Recommendations* in the NCCN Guidelines for Head and Neck Cancers). Note that physical examination for MM should include endoscopic inspection for paranasal sinus disease.

Figure 1: Anatomic Sites and Subsites of the Head and Neck



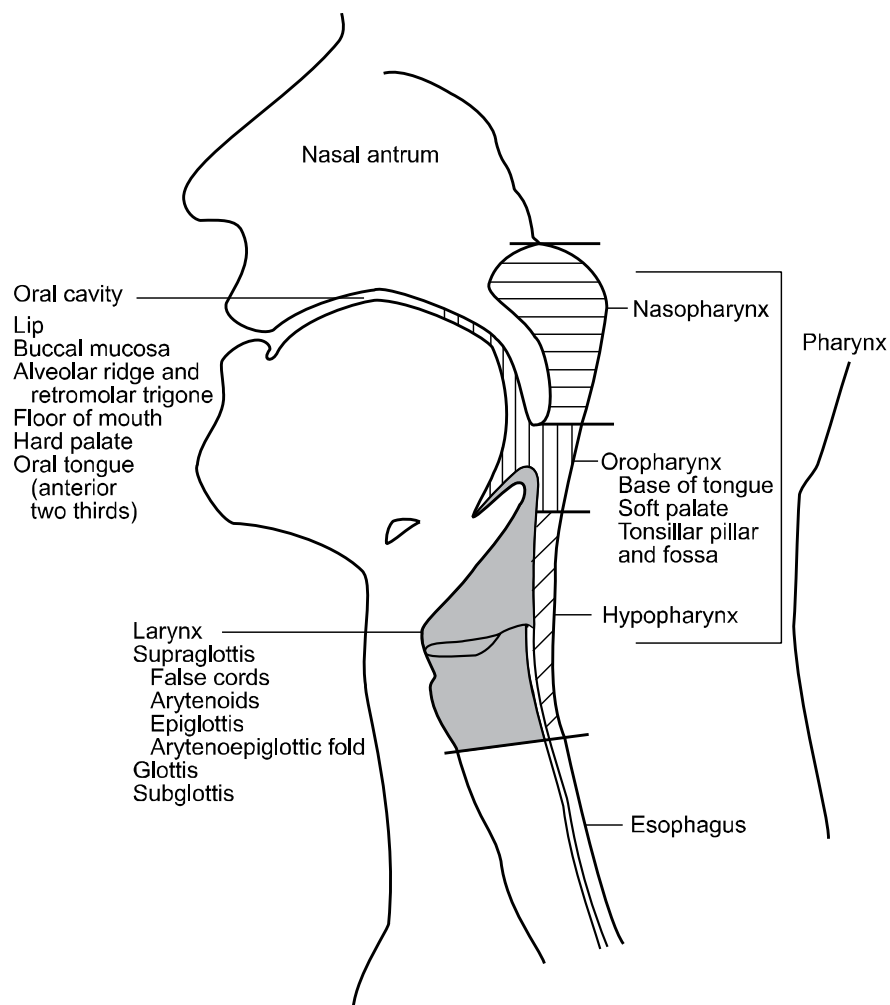

Reprinted with permission from CMP Healthcare Media. Source: Cancer Management: A Multidisciplinary Approach, 9th ed. Pazdur R, Coia L, Hoskins W, et al (eds), Chapter 4. Copyright 2005, All rights reserved.

Figure 2: Level Designation for Cervical Lymphatics in the Right Neck



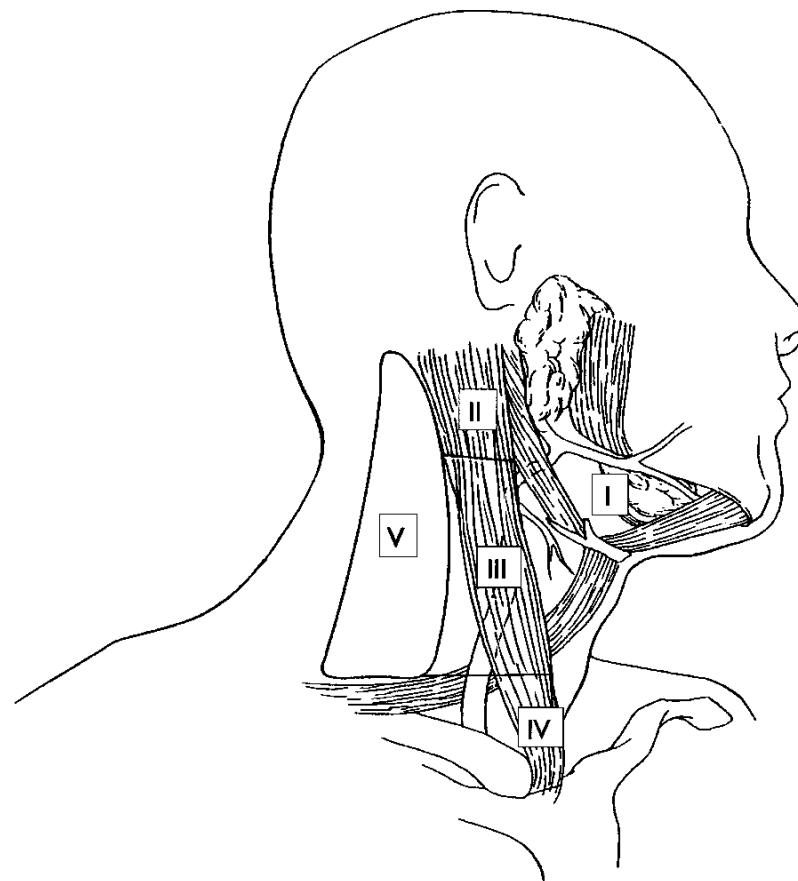

Reprinted with permission from CMP Healthcare Media. Source: Cancer Management: A Multidisciplinary Approach, 9th ed. Pazdur R, Coia L, Hoskins W, et al (eds), Chapter 4. Copyright 2005, All rights reserved.



**References**

1. Siegel RL, Miller KD, Fuchs HE, Jemal A. Cancer statistics, 2022. *CA Cancer J Clin* 2022;72:7-33. Available at: <https://www.ncbi.nlm.nih.gov/pubmed/35020204>.
2. U.S. National Library of Medicine-Key MEDLINE® Indicators. Available at: http://www.nlm.nih.gov/bsd/bsd_key.html. Accessed July 24, 2014.
3. Gillison ML, Koch WM, Capone RB, et al. Evidence for a causal association between human papillomavirus and a subset of head and neck cancers. *J Natl Cancer Inst* 2000;92:709-720. Available at: <http://www.ncbi.nlm.nih.gov/pubmed/10793107>.
4. Applebaum KM, Furniss CS, Zeka A, et al. Lack of association of alcohol and tobacco with HPV16-associated head and neck cancer. *J Natl Cancer Inst* 2007;99:1801-1810. Available at: <http://www.ncbi.nlm.nih.gov/pubmed/18042931>.
5. D'Souza G, Kreimer AR, Viscidi R, et al. Case-control study of human papillomavirus and oropharyngeal cancer. *N Engl J Med* 2007;356:1944-1956. Available at: <http://www.ncbi.nlm.nih.gov/pubmed/17494927>.
6. Schlecht NF, Burk RD, Adrien L, et al. Gene expression profiles in HPV-infected head and neck cancer. *J Pathol* 2007;213:283-293. Available at: <http://www.ncbi.nlm.nih.gov/pubmed/17893858>.
7. Sturgis EM, Cinciripini PM. Trends in head and neck cancer incidence in relation to smoking prevalence: an emerging epidemic of human papillomavirus-associated cancers? *Cancer* 2007;110:1429-1435. Available at: <http://www.ncbi.nlm.nih.gov/pubmed/17724670>.
8. Adelstein DJ, Ridge JA, Gillison ML, et al. Head and neck squamous cell cancer and the human papillomavirus: summary of a National Cancer Institute State of the Science Meeting, November 9-10, 2008, Washington, D.C. *Head Neck* 2009;31:1393-1422. Available at: <http://www.ncbi.nlm.nih.gov/pubmed/19787782>.
9. Agalliu I, Gapstur S, Chen Z, et al. Associations of oral alpha-, beta-, and gamma-human papillomavirus types with risk of incident head and neck cancer. *JAMA Oncol* 2016;2:599-606. Available at: <https://www.ncbi.nlm.nih.gov/pubmed/26794505>.
10. Snow AN, Laudadio J. Human papillomavirus detection in head and neck squamous cell carcinomas. *Adv Anat Pathol* 2010;17:394-403. Available at: <https://www.ncbi.nlm.nih.gov/pubmed/20966645>.
11. Chen X, Gao L, Sturgis EM, et al. HPV16 DNA and integration in normal and malignant epithelium: implications for the etiology of laryngeal squamous cell carcinoma. *Ann Oncol* 2017;28:1105-1110. Available at: <https://www.ncbi.nlm.nih.gov/pubmed/28327951>.
12. Ren J, Yang W, Su J, et al. Human papillomavirus and p16 immunostaining, prevalence and prognosis of squamous carcinoma of unknown primary in the head and neck region. *Int J Cancer* 2019;145:1465-1474. Available at: <https://www.ncbi.nlm.nih.gov/pubmed/30698281>.
13. Chaturvedi AK, Engels EA, Anderson WF, Gillison ML. Incidence trends for human papillomavirus-related and -unrelated oral squamous cell carcinomas in the United States. *J Clin Oncol* 2008;26:612-619. Available at: <http://www.ncbi.nlm.nih.gov/pubmed/18235120>.
14. Chaturvedi AK, Engels EA, Pfeiffer RM, et al. Human papillomavirus and rising oropharyngeal cancer incidence in the United States. *J Clin Oncol* 2011;29:4294-4301. Available at: <http://www.ncbi.nlm.nih.gov/pubmed/21969503>.
15. Gillison ML, Broutian T, Pickard RK, et al. Prevalence of oral HPV infection in the United States, 2009-2010. *JAMA* 2012;307:693-703. Available at: <http://www.ncbi.nlm.nih.gov/pubmed/22282321>.
16. Nasman A, Attner P, Hammarstedt L, et al. Incidence of human papillomavirus (HPV) positive tonsillar carcinoma in Stockholm, Sweden: an epidemic of viral-induced carcinoma? *Int J Cancer* 2009;125:362-366. Available at: <http://www.ncbi.nlm.nih.gov/pubmed/19330833>.
17. Mehanna H, Beech T, Nicholson T, et al. Prevalence of human papillomavirus in oropharyngeal and nonoropharyngeal head and neck



cancer--systematic review and meta-analysis of trends by time and region. *Head Neck* 2013;35:747-755. Available at:

<https://www.ncbi.nlm.nih.gov/pubmed/22267298>.

18. D'Souza G, Zhang HH, D'Souza WD, et al. Moderate predictive value of demographic and behavioral characteristics for a diagnosis of HPV16-positive and HPV16-negative head and neck cancer. *Oral Oncol* 2010;46:100-104. Available at:

<https://www.ncbi.nlm.nih.gov/pubmed/20036610>.

19. Lu DJ, Luu M, Mita A, et al. Human papillomavirus-associated oropharyngeal cancer among patients aged 70 and older: Dramatically increased prevalence and clinical implications. *Eur J Cancer* 2018;103:195-204. Available at:

<https://www.ncbi.nlm.nih.gov/pubmed/30268920>.

20. Tota JE, Best AF, Zumsteg ZS, et al. Evolution of the oropharynx cancer epidemic in the United States: moderation of increasing incidence in younger individuals and shift in the burden to older individuals. *J Clin Oncol* 2019;37:1538-1546. Available at:

<https://www.ncbi.nlm.nih.gov/pubmed/31026209>.

21. Gillison ML, Alemany L, Snijders PJ, et al. Human papillomavirus and diseases of the upper airway: head and neck cancer and respiratory papillomatosis. *Vaccine* 2012;30 Suppl 5:F34-54. Available at:

<http://www.ncbi.nlm.nih.gov/pubmed/23199965>.

22. Ndiaye C, Mena M, Alemany L, et al. HPV DNA, E6/E7 mRNA, and p16INK4a detection in head and neck cancers: a systematic review and meta-analysis. *Lancet Oncol* 2014;15:1319-1331. Available at:

<https://www.ncbi.nlm.nih.gov/pubmed/25439690>.

23. LeConte BA, Szaniszló P, Fennewald SM, et al. Differences in the viral genome between HPV-positive cervical and oropharyngeal cancer. *PLoS One* 2018;13:e0203403. Available at:

<https://www.ncbi.nlm.nih.gov/pubmed/30161236>.

24. Steinau M, Saraiya M, Goodman MT, et al. Human papillomavirus prevalence in oropharyngeal cancer before vaccine introduction, United

States. *Emerg Infect Dis* 2014;20:822-828. Available at:

<https://www.ncbi.nlm.nih.gov/pubmed/24751181>.

25. da Silva RL, da Silva Batista Z, Bastos GR, et al. Role of HPV 16 variants among cervical carcinoma samples from Northeastern Brazil. *BMC Womens Health* 2020;20:162. Available at:

<https://www.ncbi.nlm.nih.gov/pubmed/32738888>.

26. Gillison ML, Akagi K, Xiao W, et al. Human papillomavirus and the landscape of secondary genetic alterations in oral cancers. *Genome Res* 2019;29:1-17. Available at:

<https://www.ncbi.nlm.nih.gov/pubmed/30563911>.

27. Chaturvedi AK, Graubard BI, Broutian T, et al. Effect of prophylactic human papillomavirus (HPV) vaccination on oral HPV infections among young adults in the United States. *J Clin Oncol* 2018;36:262-267. Available at:

<https://www.ncbi.nlm.nih.gov/pubmed/29182497>.

28. Chaturvedi AK, Graubard BI, Broutian T, et al. Prevalence of oral HPV infection in unvaccinated men and women in the United States, 2009-2016. *JAMA* 2019;322:977-979. Available at:

<https://www.ncbi.nlm.nih.gov/pubmed/31503300>.

29. Future II Study Group. Quadrivalent vaccine against human papillomavirus to prevent high-grade cervical lesions. *N Engl J Med* 2007;356:1915-1927. Available at:

<https://www.ncbi.nlm.nih.gov/pubmed/17494925>.

30. Beachler DC, Kreimer AR, Schiffman M, et al. Multisite HPV16/18 vaccine efficacy against cervical, anal, and oral HPV infection. *J Natl Cancer Inst* 2016;108:djv302. Available at:

<https://www.ncbi.nlm.nih.gov/pubmed/26467666>.

31. Lei J, Ploner A, Elfstrom KM, et al. HPV vaccination and the risk of invasive cervical cancer. *N Engl J Med* 2020;383:1340-1348. Available at:

<https://www.ncbi.nlm.nih.gov/pubmed/32997908>.





32. Ang KK, Harris J, Wheeler R, et al. Human papillomavirus and survival of patients with oropharyngeal cancer. *N Engl J Med* 2010;363:24-35. Available at: <http://www.ncbi.nlm.nih.gov/pubmed/20530316>.
33. Rischin D, Young RJ, Fisher R, et al. Prognostic significance of p16INK4A and human papillomavirus in patients with oropharyngeal cancer treated on TROG 02.02 phase III trial. *J Clin Oncol* 2010;28:4142-4148. Available at: <http://www.ncbi.nlm.nih.gov/pubmed/20697079>.
34. Fakhry C, Zhang Q, Nguyen-Tan PF, et al. Human papillomavirus and overall survival after progression of oropharyngeal squamous cell carcinoma. *J Clin Oncol* 2014;32:3365-3373. Available at: <http://www.ncbi.nlm.nih.gov/pubmed/24958820>.
35. Posner MR, Lorch JH, Goloubeva O, et al. Survival and human papillomavirus in oropharynx cancer in TAX324: a subset analysis from an international phase III trial. *Ann Oncol* 2011;22:1071-1077. Available at: <https://www.ncbi.nlm.nih.gov/pubmed/21317223>.
36. Fakhry C, Zhang Q, Nguyen-Tan PF, et al. Development and validation of nomograms predictive of overall and progression-free survival in patients with oropharyngeal cancer. *J Clin Oncol* 2017;35:4057-4065. Available at: <https://www.ncbi.nlm.nih.gov/pubmed/28777690>.
37. Fullerton ZH, Butler SS, Mahal BA, et al. Short-term mortality risks among patients with oropharynx cancer by human papillomavirus status. *Cancer* 2020;126:1424-1433. Available at: <https://www.ncbi.nlm.nih.gov/pubmed/31930488>.
38. Fakhry C, Westra WH, Li S, et al. Improved survival of patients with human papillomavirus-positive head and neck squamous cell carcinoma in a prospective clinical trial. *J Natl Cancer Inst* 2008;100:261-269. Available at: <http://www.ncbi.nlm.nih.gov/pubmed/18270337>.
39. Lassen P, Eriksen JG, Hamilton-Dutoit S, et al. Effect of HPV-associated p16INK4A expression on response to radiotherapy and survival in squamous cell carcinoma of the head and neck. *J Clin Oncol* 2009;27:1992-1998. Available at: <http://www.ncbi.nlm.nih.gov/pubmed/19289615>.
40. Coordes A, Lenz K, Qian X, et al. Meta-analysis of survival in patients with HNSCC discriminates risk depending on combined HPV and p16 status. *Eur Arch Otorhinolaryngol* 2016;273:2157-2169. Available at: <https://www.ncbi.nlm.nih.gov/pubmed/26227616>.
41. Jordan RC, Lingen MW, Perez-Ordonez B, et al. Validation of methods for oropharyngeal cancer HPV status determination in US cooperative group trials. *Am J Surg Pathol* 2012;36:945-954. Available at: <http://www.ncbi.nlm.nih.gov/pubmed/22743284>.
42. Gillison ML, Zhang Q, Jordan R, et al. Tobacco smoking and increased risk of death and progression for patients with p16-positive and p16-negative oropharyngeal cancer. *J Clin Oncol* 2012;30:2102-2111. Available at: <http://www.ncbi.nlm.nih.gov/pubmed/22565003>.
43. Sinha P, Lewis JS, Jr., Piccirillo JF, et al. Extracapsular spread and adjuvant therapy in human papillomavirus-related, p16-positive oropharyngeal carcinoma. *Cancer* 2012;118:3519-3530. Available at: <http://www.ncbi.nlm.nih.gov/pubmed/22086669>.
44. Lassen P, Lacas B, Pignon JP, et al. Prognostic impact of HPV-associated p16-expression and smoking status on outcomes following radiotherapy for oropharyngeal cancer: The MARCH-HPV project. *Radiother Oncol* 2018;126:107-115. Available at: <https://www.ncbi.nlm.nih.gov/pubmed/29100700>.
45. Spector ME, Gallagher KK, Light E, et al. Matted nodes: poor prognostic marker in oropharyngeal squamous cell carcinoma independent of HPV and EGFR status. *Head Neck* 2012;34:1727-1733. Available at: <https://www.ncbi.nlm.nih.gov/pubmed/22247002>.
46. O'Sullivan B, Huang SH, Siu LL, et al. Deintensification candidate subgroups in human papillomavirus-related oropharyngeal cancer according to minimal risk of distant metastasis. *J Clin Oncol* 2013;31:543-550. Available at: <http://www.ncbi.nlm.nih.gov/pubmed/23295795>.
47. Vainshtein JM, Spector ME, Ibrahim M, et al. Matted nodes: High distant-metastasis risk and a potential indication for intensification of systemic therapy in human papillomavirus-related oropharyngeal cancer.





Head Neck 2016;38 Suppl 1:E805-814. Available at:

<https://www.ncbi.nlm.nih.gov/pubmed/25914344>.

48. Huang SH, O'Sullivan B, Su J, et al. Prognostic importance of radiologic extranodal extension in HPV-positive oropharyngeal carcinoma and its potential role in refining TNM-8 cN-classification. *Radiother Oncol* 2020;144:13-22. Available at:

<https://www.ncbi.nlm.nih.gov/pubmed/31710939>.

49. Wuthrick EJ, Zhang Q, Machtay M, et al. Institutional clinical trial accrual volume and survival of patients with head and neck cancer. *J Clin Oncol* 2015;33:156-164. Available at:

<https://www.ncbi.nlm.nih.gov/pubmed/25488965>.

50. David JM, Ho AS, Luu M, et al. Treatment at high-volume facilities and academic centers is independently associated with improved survival in patients with locally advanced head and neck cancer. *Cancer* 2017;123:3933-3942. Available at:

<https://www.ncbi.nlm.nih.gov/pubmed/28640546>.

51. Gourin CG, Stewart CM, Frick KD, et al. Association of hospital volume with laryngectomy outcomes in patients with larynx cancer. *JAMA Otolaryngol Head Neck Surg* 2019;145:62-70. Available at:

<https://www.ncbi.nlm.nih.gov/pubmed/30476965>.

52. Nocon CC, Ajmani GS, Bhayani MK. Association of facility volume with positive margin rate in the surgical treatment of head and neck cancer. *JAMA Otolaryngol Head Neck Surg* 2018;144:1090-1097. Available at:

<https://www.ncbi.nlm.nih.gov/pubmed/30347018>.

53. Lee NCJ, Kelly JR, An Y, et al. Radiation therapy treatment facility and overall survival in the adjuvant setting for locally advanced head and neck squamous cell carcinoma. *Cancer* 2019;125:2018-2026. Available at:

<https://www.ncbi.nlm.nih.gov/pubmed/30748002>.

54. Cohen EE, LaMonte SJ, Erb NL, et al. American Cancer Society Head and Neck Cancer Survivorship Care Guideline. *CA Cancer J Clin* 2016;66:203-239. Available at:

<https://www.ncbi.nlm.nih.gov/pubmed/27002678>.

55. Jabbour J, Milross C, Sundaresan P, et al. Education and support needs in patients with head and neck cancer: A multi-institutional survey. *Cancer* 2017;123:1949-1957. Available at:

<https://www.ncbi.nlm.nih.gov/pubmed/28081302>.

56. So WK, Chan RJ, Chan DN, et al. Quality-of-life among head and neck cancer survivors at one year after treatment--a systematic review. *Eur J Cancer* 2012;48:2391-2408. Available at:

<http://www.ncbi.nlm.nih.gov/pubmed/22579456>.

57. Smith BG, Hutcheson KA, Little LG, et al. Lymphedema outcomes in patients with head and neck cancer. *Otolaryngol Head Neck Surg* 2015;152:284-291. Available at:

<https://www.ncbi.nlm.nih.gov/pubmed/25389318>.

58. Colasanto JM, Prasad P, Nash MA, et al. Nutritional support of patients undergoing radiation therapy for head and neck cancer. *Oncology (Williston Park)* 2005;19:371-379. Available at:

<http://www.ncbi.nlm.nih.gov/pubmed/15828552>.

59. Lin BM, Starmer HM, Gourin CG. The relationship between depressive symptoms, quality of life, and swallowing function in head and neck cancer patients 1 year after definitive therapy. *Laryngoscope* 2012;122:1518-1525. Available at: <http://www.ncbi.nlm.nih.gov/pubmed/22467530>.

60. Krebber AM, Leemans CR, de Bree R, et al. Stepped care targeting psychological distress in head and neck and lung cancer patients: a randomized clinical trial. *BMC Cancer* 2012;12:173. Available at:

<http://www.ncbi.nlm.nih.gov/pubmed/22574757>.

61. Verdonck-de Leeuw IM, de Bree R, Keizer AL, et al. Computerized prospective screening for high levels of emotional distress in head and neck cancer patients and referral rate to psychosocial care. *Oral Oncol* 2009;45:e129-133. Available at:

<http://www.ncbi.nlm.nih.gov/pubmed/19362038>.

62. Andersen BL, DeRubeis RJ, Berman BS, et al. Screening, assessment, and care of anxiety and depressive symptoms in adults with cancer: an American Society of Clinical Oncology guideline adaptation. *J*





Clin Oncol 2014;32:1605-1619. Available at:
<http://www.ncbi.nlm.nih.gov/pubmed/24733793>.

63. Cancer and tobacco use. CDC Vital Signs. Atlanta: Centers for Disease Control and Prevention; 2016. Available at:
<https://www.cdc.gov/vitalsigns/pdf/2016-11-vitalsigns.pdf>.

64. The Health Consequences of Smoking—50 Years of Progress: A Report of the Surgeon General. Atlanta, GA: U.S. Department of Health and Human Services 2014. Available at:
<http://www.surgeongeneral.gov/library/reports/50-years-of-progress/>.

65. Marin VP, Pytynia KB, Langstein HN, et al. Serum cotinine concentration and wound complications in head and neck reconstruction. *Plast Reconstr Surg* 2008;121:451-457. Available at:
<http://www.ncbi.nlm.nih.gov/pubmed/18300961>.

66. Egestad H, Emaus N. Changes in health related quality of life in women and men undergoing radiation treatment for head and neck cancer and the impact of smoking status in the radiation treatment period. *Eur J Oncol Nurs* 2014;18:339-346. Available at:
<http://www.ncbi.nlm.nih.gov/pubmed/24877857>.

67. Piccirillo JF, Lacy PD, Basu A, Spitznagel EL. Development of a new head and neck cancer-specific comorbidity index. *Arch Otolaryngol Head Neck Surg* 2002;128:1172-1179. Available at:
<http://www.ncbi.nlm.nih.gov/pubmed/12365889>.

68. Chen AY, Matson LK, Roberts D, Goepfert H. The significance of comorbidity in advanced laryngeal cancer. *Head Neck* 2001;23:566-572. Available at: <http://www.ncbi.nlm.nih.gov/pubmed/11400245>.

69. de Graeff A, de Leeuw JR, Ros WJ, et al. Pretreatment factors predicting quality of life after treatment for head and neck cancer. *Head Neck* 2000;22:398-407. Available at:
<http://www.ncbi.nlm.nih.gov/pubmed/10862025>.

70. Funk GF, Karnell LH, Whitehead S, et al. Free tissue transfer versus pedicled flap cost in head and neck cancer. *Otolaryngol Head Neck Surg*

2002;127:205-212. Available at:
<http://www.ncbi.nlm.nih.gov/pubmed/12297811>.

71. Farwell DG, Reilly DF, Weymuller EA, et al. Predictors of perioperative complications in head and neck patients. *Arch Otolaryngol Head Neck Surg* 2002;128:505-511. Available at:
<http://www.ncbi.nlm.nih.gov/pubmed/12003580>.

72. Piccirillo JF, Tierney RM, Costas I, et al. Prognostic importance of comorbidity in a hospital-based cancer registry. *JAMA* 2004;291:2441-2447. Available at: <https://www.ncbi.nlm.nih.gov/pubmed/15161894>.

73. Yueh B. Measuring and Reporting Quality of Life in Head and Neck Cancer. McLean, Virginia; 2002.

74. Rogers SN, Gwanne S, Lowe D, et al. The addition of mood and anxiety domains to the University of Washington quality of life scale. *Head Neck* 2002;24:521-529. Available at:
<http://www.ncbi.nlm.nih.gov/pubmed/12112548>.

75. Bjordal K, Hammerlid E, Ahlner-Elmqvist M, et al. Quality of life in head and neck cancer patients: validation of the European Organization for Research and Treatment of Cancer Quality of Life Questionnaire-H&N35. *J Clin Oncol* 1999;17:1008-1019. Available at:
<http://www.ncbi.nlm.nih.gov/pubmed/10071296>.

76. Cella D. Manual for the Functional Assessment of Cancer Therapy (FACT) Measurement System (version 4). Chicago: Rush Medical Center; 1997.

77. List MA, D'Antonio LL, Cella DF, et al. The Performance Status Scale for Head and Neck Cancer Patients and the Functional Assessment of Cancer Therapy-Head and Neck Scale. A study of utility and validity. *Cancer* 1996;77:2294-2301. Available at:
<http://www.ncbi.nlm.nih.gov/pubmed/8635098>.

78. Epstein JB, Beaumont JL, Gwede CK, et al. Longitudinal evaluation of the oral mucositis weekly questionnaire-head and neck cancer, a patient-





reported outcomes questionnaire. *Cancer* 2007;109:1914-1922. Available at: <https://www.ncbi.nlm.nih.gov/pubmed/17377917>.

79. Paleri V, Urbano TG, Mehanna H, et al. Management of neck metastases in head and neck cancer: United Kingdom National Multidisciplinary Guidelines. *J Laryngol Otol* 2016;130:S161-S169. Available at: <https://www.ncbi.nlm.nih.gov/pubmed/27841133>.

80. Kim SJ, Pak K, Kim K. Diagnostic accuracy of F-18 FDG PET or PET/CT for detection of lymph node metastasis in clinically node negative head and neck cancer patients; A systematic review and meta-analysis. *Am J Otolaryngol* 2019;40:297-305. Available at: <https://www.ncbi.nlm.nih.gov/pubmed/30473166>.

81. Lowe VJ, Duan F, Subramaniam RM, et al. Multicenter trial of [(18)F]fluorodeoxyglucose positron emission tomography/computed tomography staging of head and neck cancer and negative predictive value and surgical impact in the N0 neck: results from ACRIN 6685. *J Clin Oncol* 2019;37:1704-1712. Available at: <https://www.ncbi.nlm.nih.gov/pubmed/30768363>.

82. Linz C, Brands RC, Herterich T, et al. Accuracy of 18-F fluorodeoxyglucose positron emission tomographic/computed tomographic imaging in primary staging of squamous cell carcinoma of the oral cavity. *JAMA Netw Open* 2021;4:e217083. Available at: <https://www.ncbi.nlm.nih.gov/pubmed/33881529>.

83. Hosni A, Huang SH, Chiu K, et al. Predictors of early recurrence prior to planned postoperative radiation therapy for oral cavity squamous cell carcinoma and outcomes following salvage intensified radiation therapy. *Int J Radiat Oncol Biol Phys* 2019;103:363-373. Available at: <https://www.ncbi.nlm.nih.gov/pubmed/30244160>.

84. Isles MG, McConkey C, Mehanna HM. A systematic review and meta-analysis of the role of positron emission tomography in the follow up of head and neck squamous cell carcinoma following radiotherapy or chemoradiotherapy. *Clin Otolaryngol* 2008;33:210-222. Available at: <http://www.ncbi.nlm.nih.gov/pubmed/18559026>.

85. Heineman TE, Kuan EC, St John MA. When should surveillance imaging be performed after treatment for head and neck cancer? *Laryngoscope* 2017;127:533-534. Available at: <https://www.ncbi.nlm.nih.gov/pubmed/28185273>.

86. Cheung PK, Chin RY, Eslick GD. Detecting residual/recurrent head neck squamous cell carcinomas using PET or PET/CT: systematic review and meta-analysis. *Otolaryngol Head Neck Surg* 2016;154:421-432. Available at: <https://www.ncbi.nlm.nih.gov/pubmed/26715675>.

87. Liauw SL, Mancuso AA, Amdur RJ, et al. Postradiotherapy neck dissection for lymph node-positive head and neck cancer: the use of computed tomography to manage the neck. *J Clin Oncol* 2006;24:1421-1427. Available at: <http://www.ncbi.nlm.nih.gov/pubmed/16549836>.

88. Porceddu SV, Jarmolowski E, Hicks RJ, et al. Utility of positron emission tomography for the detection of disease in residual neck nodes after (chemo)radiotherapy in head and neck cancer. *Head Neck* 2005;27:175-181. Available at: <http://www.ncbi.nlm.nih.gov/pubmed/15627258>.

89. Yao M, Smith RB, Hoffman HT, et al. Clinical significance of postradiotherapy [18F]-fluorodeoxyglucose positron emission tomography imaging in management of head-and-neck cancer-a long-term outcome report. *Int J Radiat Oncol Biol Phys* 2009;74:9-14. Available at: <http://www.ncbi.nlm.nih.gov/pubmed/18930358>.

90. Lango MN, Myers JN, Garden AS. Controversies in surgical management of the node-positive neck after chemoradiation. *Semin Radiat Oncol* 2009;19:24-28. Available at: <http://www.ncbi.nlm.nih.gov/pubmed/19028342>.

91. Kutler DI, Patel SG, Shah JP. The role of neck dissection following definitive chemoradiation. *Oncology (Williston Park)* 2004;18:993-998; discussion 999, 1003-1004, 1007. Available at: <http://www.ncbi.nlm.nih.gov/pubmed/15328894>.

92. Mehanna H, Wong WL, McConkey CC, et al. PET-CT surveillance versus neck dissection in advanced head and neck cancer. *N Engl J Med*





2016;374:1444-1454. Available at:

<https://www.ncbi.nlm.nih.gov/pubmed/27007578>.

93. Mehanna H, McConkey CC, Rahman JK, et al. PET-NECK: a multicentre randomised phase III non-inferiority trial comparing a positron emission tomography-computerised tomography-guided watch-and-wait policy with planned neck dissection in the management of locally advanced (N2/N3) nodal metastases in patients with squamous cell head and neck cancer. *Health Technol Assess* 2017;21:1-122. Available at:

<https://www.ncbi.nlm.nih.gov/pubmed/28409743/>.

94. Corry J, Peters L, Fisher R, et al. N2-N3 neck nodal control without planned neck dissection for clinical/radiologic complete responders-results of Trans Tasman Radiation Oncology Group Study 98.02. *Head Neck* 2008;30:737-742. Available at:

<http://www.ncbi.nlm.nih.gov/pubmed/18286488>.

95. Lau H, Phan T, Mackinnon J, Matthews TW. Absence of planned neck dissection for the N2-N3 neck after chemoradiation for locally advanced squamous cell carcinoma of the head and neck. *Arch Otolaryngol Head Neck Surg* 2008;134:257-261. Available at:

<http://www.ncbi.nlm.nih.gov/pubmed/18347249>.

96. Ong SC, Schoder H, Lee NY, et al. Clinical utility of 18F-FDG PET/CT in assessing the neck after concurrent chemoradiotherapy for Locoregional advanced head and neck cancer. *J Nucl Med* 2008;49:532-540. Available at: <http://www.ncbi.nlm.nih.gov/pubmed/18344440>.

97. Nayak JV, Walvekar RR, Andrade RS, et al. Deferring planned neck dissection following chemoradiation for stage IV head and neck cancer: the utility of PET-CT. *Laryngoscope* 2007;117:2129-2134. Available at:

<http://www.ncbi.nlm.nih.gov/pubmed/17921898>.

98. Abgral R, Querellou S, Potard G, et al. Does 18F-FDG PET/CT improve the detection of posttreatment recurrence of head and neck squamous cell carcinoma in patients negative for disease on clinical follow-up? *J Nucl Med* 2009;50:24-29. Available at:

<http://www.ncbi.nlm.nih.gov/pubmed/19091901>.

99. Porceddu SV, Pryor DI, Burmeister E, et al. Results of a prospective study of positron emission tomography-directed management of residual nodal abnormalities in node-positive head and neck cancer after definitive radiotherapy with or without systemic therapy. *Head Neck* 2011;33:1675-1682. Available at: <http://www.ncbi.nlm.nih.gov/pubmed/22076976>.

100. Ho AS, Tsao GJ, Chen FW, et al. Impact of positron emission tomography/computed tomography surveillance at 12 and 24 months for detecting head and neck cancer recurrence. *Cancer* 2013;119:1349-1356. Available at: <https://www.ncbi.nlm.nih.gov/pubmed/23225544>.

101. Trosman SJ, Koyfman SA, Ward MC, et al. Effect of human papillomavirus on patterns of distant metastatic failure in oropharyngeal squamous cell carcinoma treated with chemoradiotherapy. *JAMA Otolaryngol Head Neck Surg* 2015;141:457-462. Available at: <https://www.ncbi.nlm.nih.gov/pubmed/25742025>.

102. Sheikhabahaei S, Taghipour M, Ahmad R, et al. Diagnostic accuracy of follow-up FDG PET or PET/CT in patients with head and neck cancer after definitive treatment: a systematic review and meta-analysis. *AJR Am J Roentgenol* 2015;205:629-639. Available at: <https://www.ncbi.nlm.nih.gov/pubmed/26295652>.

103. Dunsy KA, Wehrmann DJ, Osman MM, et al. PET-CT and the detection of the asymptomatic recurrence or second primary lesions in the treated head and neck cancer patient. *Laryngoscope* 2013;123:2161-2164. Available at: <https://www.ncbi.nlm.nih.gov/pubmed/23817791>.

104. National Lung Screening Trial Research T, Aberle DR, Adams AM, et al. Reduced lung-cancer mortality with low-dose computed tomographic screening. *N Engl J Med* 2011;365:395-409. Available at: <https://www.ncbi.nlm.nih.gov/pubmed/21714641>.

105. Humphrey LL, Deffebach M, Pappas M, et al. Screening for lung cancer with low-dose computed tomography: a systematic review to update the US Preventive Services Task Force recommendation. *Ann Intern Med* 2013;159:411-420. Available at: <https://www.ncbi.nlm.nih.gov/pubmed/23897166>.





106. Texakalidis P, Giannopoulos S, Tsouknidas I, et al. Prevalence of carotid stenosis following radiotherapy for head and neck cancer: a systematic review and meta-analysis. *Head Neck* 2020;42:1077-1088. Available at: <https://www.ncbi.nlm.nih.gov/pubmed/32048781>.

107. Carpenter DJ, Mowery YM, Broadwater G, et al. The risk of carotid stenosis in head and neck cancer patients after radiation therapy. *Oral Oncol* 2018;80:9-15. Available at: <https://www.ncbi.nlm.nih.gov/pubmed/29706194>.

108. van Aken ESM, van der Laan HP, Bijl HP, et al. Risk of ischaemic cerebrovascular events in head and neck cancer patients is associated with carotid artery radiation dose. *Radiother Oncol* 2021;157:182-187. Available at: <https://www.ncbi.nlm.nih.gov/pubmed/33545259>.

109. Adelstein DJ, Ridge JA, Brizel DM, et al. Transoral resection of pharyngeal cancer: summary of a National Cancer Institute Head and Neck Cancer Steering Committee Clinical Trials Planning Meeting, November 6-7, 2011, Arlington, Virginia. *Head Neck* 2012;34:1681-1703. Available at: <http://www.ncbi.nlm.nih.gov/pubmed/23015475>.

110. Arens C. Transoral treatment strategies for head and neck tumors. *GMS Curr Top Otorhinolaryngol Head Neck Surg* 2012;11:Doc05. Available at: <http://www.ncbi.nlm.nih.gov/pubmed/23320057>.

111. Weinstein GS, O'Malley BW, Jr., Magnuson JS, et al. Transoral robotic surgery: a multicenter study to assess feasibility, safety, and surgical margins. *Laryngoscope* 2012;122:1701-1707. Available at: <http://www.ncbi.nlm.nih.gov/pubmed/22752997>.

112. Li RJ, Richmon JD. Transoral endoscopic surgery: new surgical techniques for oropharyngeal cancer. *Otolaryngol Clin North Am* 2012;45:823-844. Available at: <http://www.ncbi.nlm.nih.gov/pubmed/22793855>.

113. Liu H, Wang Y, Wu C, et al. Robotic compared with open operations for cancers of the head and neck: a systematic review and meta-analysis. *Br J Oral Maxillofac Surg* 2019;57:967-976. Available at: <https://www.ncbi.nlm.nih.gov/pubmed/31522917>.

114. Kubik M, Mandal R, Albergotti W, et al. Effect of transcervical arterial ligation on the severity of postoperative hemorrhage after transoral robotic surgery. *Head Neck* 2017;39:1510-1515. Available at: <https://www.ncbi.nlm.nih.gov/pubmed/28570011>.

115. Hay A, Migliacci J, Karassawa Zanon D, et al. Haemorrhage following transoral robotic surgery. *Clin Otolaryngol* 2018;43:638-644. Available at: <https://www.ncbi.nlm.nih.gov/pubmed/29194991>.

116. Castellano A, Sharma A. Systematic review of validated quality of life and swallow outcomes after transoral robotic surgery. *Otolaryngol Head Neck Surg* 2019;161:561-567. Available at: <https://www.ncbi.nlm.nih.gov/pubmed/31013186>.

117. De Virgilio A, Costantino A, Mercante G, et al. Transoral robotic surgery and intensity-modulated radiotherapy in the treatment of the oropharyngeal carcinoma: a systematic review and meta-analysis. *Eur Arch Otorhinolaryngol* 2021;278:1321-1335. Available at: <https://www.ncbi.nlm.nih.gov/pubmed/32696250>.

118. Harrison L, Sessions R, Hong W. *Head and Neck Cancer: A Multidisciplinary Approach*, 3rd edition. Philadelphia, PA: Lippincott Williams & Wilkins; 2009.

119. DeVita Jr. V, Lawrence T, Rosenberg S, eds. *Cancer: Principles & Practice of Oncology*, 8th edition. Philadelphia: Lippincott Williams & Wilkins; 2008.

120. Robbins KT, Shaha AR, Medina JE, et al. Consensus statement on the classification and terminology of neck dissection. *Arch Otolaryngol Head Neck Surg* 2008;134:536-538. Available at: <http://www.ncbi.nlm.nih.gov/pubmed/18490577>.

121. Byers RM. Neck dissection: concepts, controversies, and technique. *Semin Surg Oncol* 1991;7:9-13. Available at: <http://www.ncbi.nlm.nih.gov/pubmed/2003186>.

122. Stringer SP. Current concepts in surgical management of neck metastases from head and neck cancer. *Oncology (Williston Park)*





1995;9:547-554. Available at:

<http://www.ncbi.nlm.nih.gov/pubmed/8719100>.

123. Robbins KT, Clayman G, Levine PA, et al. Neck dissection classification update: revisions proposed by the American Head and Neck Society and the American Academy of Otolaryngology-Head and Neck Surgery. *Arch Otolaryngol Head Neck Surg* 2002;128:751-758. Available at: <http://www.ncbi.nlm.nih.gov/pubmed/12117328>.

124. Candela FC, Kothari K, Shah JP. Patterns of cervical node metastases from squamous carcinoma of the oropharynx and hypopharynx. *Head Neck* 1990;12:197-203. Available at: <http://www.ncbi.nlm.nih.gov/pubmed/2358329>.

125. Candela FC, Shah J, Jaques DP, Shah JP. Patterns of cervical node metastases from squamous carcinoma of the larynx. *Arch Otolaryngol Head Neck Surg* 1990;116:432-435. Available at: <http://www.ncbi.nlm.nih.gov/pubmed/2317325>.

126. Shah JP, Candela FC, Poddar AK. The patterns of cervical lymph node metastases from squamous carcinoma of the oral cavity. *Cancer* 1990;66:109-113. Available at: <http://www.ncbi.nlm.nih.gov/pubmed/2354399>.

127. Ferlito A, Rinaldo A, Silver CE, et al. Elective and therapeutic selective neck dissection. *Oral Oncol* 2006;42:14-25. Available at: <http://www.ncbi.nlm.nih.gov/pubmed/15979381>.

128. Schmitz S, Machiels JP, Weynand B, et al. Results of selective neck dissection in the primary management of head and neck squamous cell carcinoma. *Eur Arch Otorhinolaryngol* 2009;266:437-443. Available at: <http://www.ncbi.nlm.nih.gov/pubmed/18648835>.

129. Patel RS, Clark J, Wyten R, et al. Squamous cell carcinoma from an unknown head and neck primary site: a "selective treatment" approach. *Arch Otolaryngol Head Neck Surg* 2007;133:1282-1287. Available at: <http://www.ncbi.nlm.nih.gov/pubmed/18086973>.

130. Sivanandan R, Kaplan MJ, Lee KJ, et al. Long-term results of 100 consecutive comprehensive neck dissections: implications for selective neck dissections. *Arch Otolaryngol Head Neck Surg* 2004;130:1369-1373. Available at: <http://www.ncbi.nlm.nih.gov/pubmed/15611394>.

131. Bernier J, Dometge C, Ozsahin M, et al. Postoperative irradiation with or without concomitant chemotherapy for locally advanced head and neck cancer. *N Engl J Med* 2004;350:1945-1952. Available at: <http://www.ncbi.nlm.nih.gov/pubmed/15128894>.

132. Cooper JS, Pajak TF, Forastiere AA, et al. Postoperative concurrent radiotherapy and chemotherapy for high-risk squamous-cell carcinoma of the head and neck. *N Engl J Med* 2004;350:1937-1944. Available at: <http://www.ncbi.nlm.nih.gov/pubmed/15128893>.

133. Bernier J, Cooper JS, Pajak TF, et al. Defining risk levels in locally advanced head and neck cancers: a comparative analysis of concurrent postoperative radiation plus chemotherapy trials of the EORTC (#22931) and RTOG (# 9501). *Head Neck* 2005;27:843-850. Available at: <http://www.ncbi.nlm.nih.gov/pubmed/16161069>.

134. Cooper JS, Zhang Q, Pajak TF, et al. Long-term follow-up of the RTOG 9501/intergroup phase III trial: postoperative concurrent radiation therapy and chemotherapy in high-risk squamous cell carcinoma of the head and neck. *Int J Radiat Oncol Biol Phys* 2012;84:1198-1205. Available at: <http://www.ncbi.nlm.nih.gov/pubmed/22749632>.

135. Noronha V, Joshi A, Patil VM, et al. Once-a-week versus once-every-3-weeks cisplatin chemoradiation for locally advanced head and neck cancer: a phase III randomized noninferiority trial. *J Clin Oncol* 2018;36:1064-1072. Available at: <https://www.ncbi.nlm.nih.gov/pubmed/29220295>.

136. Bachaud JM, Cohen-Jonathan E, Alzieu C, et al. Combined postoperative radiotherapy and weekly cisplatin infusion for locally advanced head and neck carcinoma: final report of a randomized trial. *Int J Radiat Oncol Biol Phys* 1996;36:999-1004. Available at: <http://www.ncbi.nlm.nih.gov/pubmed/8985019>.





137. Shah JP, Cendon RA, Farr HW, Strong EW. Carcinoma of the oral cavity. factors affecting treatment failure at the primary site and neck. *Am J Surg* 1976;132:504-507. Available at: <http://www.ncbi.nlm.nih.gov/pubmed/1015542>.

138. Looser KG, Shah JP, Strong EW. The significance of "positive" margins in surgically resected epidermoid carcinomas. *Head Neck Surg* 1978;1:107-111. Available at: <http://www.ncbi.nlm.nih.gov/pubmed/755803>.

139. Johnson JT, Barnes EL, Myers EN, et al. The extracapsular spread of tumors in cervical node metastasis. *Arch Otolaryngol* 1981;107:725-729. Available at: <http://www.ncbi.nlm.nih.gov/pubmed/7316852>.

140. Feldman M, Fletcher GH. Analysis of the parameters relating to failures above the clavicles in patients treated by postoperative irradiation for squamous cell carcinomas of the oral cavity or oropharynx. *Int J Radiat Oncol Biol Phys* 1982;8:27-30. Available at: <http://www.ncbi.nlm.nih.gov/pubmed/7061253>.

141. Mirimanoff RO, Wang CC, Doppke KP. Combined surgery and postoperative radiation therapy for advanced laryngeal and hypopharyngeal carcinomas. *Int J Radiat Oncol Biol Phys* 1985;11:499-504. Available at: <http://www.ncbi.nlm.nih.gov/pubmed/3972662>.

142. Peters LJ, Goepfert H, Ang KK, et al. Evaluation of the dose for postoperative radiation therapy of head and neck cancer: first report of a prospective randomized trial. *Int J Radiat Oncol Biol Phys* 1993;26:3-11. Available at: <http://www.ncbi.nlm.nih.gov/pubmed/8482629>.

143. Harari PM, Harris J, Kies MS, et al. Postoperative chemoradiotherapy and cetuximab for high-risk squamous cell carcinoma of the head and neck: Radiation Therapy Oncology Group RTOG-0234. *J Clin Oncol* 2014;32:2486-2495. Available at: <https://www.ncbi.nlm.nih.gov/pubmed/25002723>.

144. Hasan Z, Dwivedi RC, Gunaratne DA, et al. Systematic review and meta-analysis of the complications of salvage total laryngectomy. *Eur J*

Surg Oncol 2017;43:42-51. Available at: <https://www.ncbi.nlm.nih.gov/pubmed/27265037>.

145. Gregoire V, Evans M, Le QT, et al. Delineation of the primary tumour clinical target volumes (CTV-P) in laryngeal, hypopharyngeal, oropharyngeal and oral cavity squamous cell carcinoma: AIRO, CACA, DAHANCA, EORTC, GEORCC, GORTEC, HKNPCSG, HNCIG, IAG-KHT, LPRHHT, NCIC CTG, NCRI, NRG Oncology, PHNS, SBRT, SOMERA, SRO, SSHNO, TROG consensus guidelines. *Radiother Oncol* 2018;126:3-24. Available at: <https://www.ncbi.nlm.nih.gov/pubmed/29180076>.

146. Lee AW, Ng WT, Pan JJ, et al. International guideline for the delineation of the clinical target volumes (CTV) for nasopharyngeal carcinoma. *Radiother Oncol* 2018;126:25-36. Available at: <https://www.ncbi.nlm.nih.gov/pubmed/29153464>.

147. Stevens CM, Huang SH, Fung S, et al. Retrospective study of palliative radiotherapy in newly diagnosed head and neck carcinoma. *Int J Radiat Oncol Biol Phys* 2011;81:958-963. Available at: <http://www.ncbi.nlm.nih.gov/pubmed/20950952>.

148. Porceddu SV, Rosser B, Burmeister BH, et al. Hypofractionated radiotherapy for the palliation of advanced head and neck cancer in patients unsuitable for curative treatment--"Hypo Trial". *Radiother Oncol* 2007;85:456-462. Available at: <http://www.ncbi.nlm.nih.gov/pubmed/18036689>.

149. Corry J, Peters LJ, Costa ID, et al. The 'QUAD SHOT'--a phase II study of palliative radiotherapy for incurable head and neck cancer. *Radiother Oncol* 2005;77:137-142. Available at: <http://www.ncbi.nlm.nih.gov/pubmed/16260054>.

150. Fu KK, Pajak TF, Trotti A, et al. A Radiation Therapy Oncology Group (RTOG) phase III randomized study to compare hyperfractionation and two variants of accelerated fractionation to standard fractionation radiotherapy for head and neck squamous cell carcinomas: first report of RTOG 9003. *Int J Radiat Oncol Biol Phys* 2000;48:7-16. Available at: <http://www.ncbi.nlm.nih.gov/pubmed/10924966>.





151. Beitler JJ, Zhang Q, Fu KK, et al. Final results of local-regional control and late toxicity of RTOG 9003: a randomized trial of altered fractionation radiation for locally advanced head and neck cancer. *Int J Radiat Oncol Biol Phys* 2014;89:13-20. Available at: <http://www.ncbi.nlm.nih.gov/pubmed/24613816>.

152. Overgaard J, Hansen HS, Specht L, et al. Five compared with six fractions per week of conventional radiotherapy of squamous-cell carcinoma of head and neck: DAHANCA 6 and 7 randomised controlled trial. *Lancet* 2003;362:933-940. Available at: <http://www.ncbi.nlm.nih.gov/pubmed/14511925>.

153. Sher DJ, Adelstein DJ, Bajaj GK, et al. Radiation therapy for oropharyngeal squamous cell carcinoma: Executive summary of an ASTRO Evidence-Based Clinical Practice Guideline. *Pract Radiat Oncol* 2017;7:246-253. Available at: <https://www.ncbi.nlm.nih.gov/pubmed/28428019>.

154. Barkley HT, Fletcher GH. The significance of residual disease after external irradiation of squamous-cell carcinoma of the oropharynx. *Radiology* 1977;124:493-495. Available at: <http://www.ncbi.nlm.nih.gov/pubmed/877290>.

155. ICRU Report 62. Prescribing, Recording and Reporting Photon Beam Therapy (Supplement to ICRU Report 50). *Journal of the ICRU*. Bethesda, MD: International Commission on Radiation Units and Measurements; 1999. Available at: <https://academic.oup.com/jicru/article-abstract/os32/1/NP/2924047>.

156. ICRU Report 83: Prescribing, Recording, and Reporting Intensity Modulated Photon Beam Therapy (IMRT). *Journal of the ICRU* 2010;10. Available at: <https://pubmed.ncbi.nlm.nih.gov/22234506/>.

157. Garden AS, Dong L, Morrison WH, et al. Patterns of disease recurrence following treatment of oropharyngeal cancer with intensity modulated radiation therapy. *Int J Radiat Oncol Biol Phys* 2013;85:941-947. Available at: <http://www.ncbi.nlm.nih.gov/pubmed/22975604>.

158. Daly ME, Le QT, Maxim PG, et al. Intensity-modulated radiotherapy in the treatment of oropharyngeal cancer: clinical outcomes and patterns of failure. *Int J Radiat Oncol Biol Phys* 2010;76:1339-1346. Available at: <http://www.ncbi.nlm.nih.gov/pubmed/19540068>.

159. Eisbruch A, Harris J, Garden AS, et al. Multi-institutional trial of accelerated hypofractionated intensity-modulated radiation therapy for early-stage oropharyngeal cancer (RTOG 00-22). *Int J Radiat Oncol Biol Phys* 2010;76:1333-1338. Available at: <https://www.ncbi.nlm.nih.gov/pubmed/19540060>.

160. Laursen M, Specht L, Kristensen CA, et al. An extended hypofractionated palliative radiotherapy regimen for head and neck carcinomas. *Front Oncol* 2018;8:206. Available at: <https://www.ncbi.nlm.nih.gov/pubmed/29942791>.

161. Thames HD, Jr., Withers HR, Peters LJ, Fletcher GH. Changes in early and late radiation responses with altered dose fractionation: implications for dose-survival relationships. *Int J Radiat Oncol Biol Phys* 1982;8:219-226. Available at: <http://www.ncbi.nlm.nih.gov/pubmed/7085377>.

162. Withers HR, Taylor JM, Maciejewski B. The hazard of accelerated tumor clonogen repopulation during radiotherapy. *Acta Oncol* 1988;27:131-146. Available at: <http://www.ncbi.nlm.nih.gov/pubmed/3390344>.

163. Schwaibold F, Scariato A, Nunno M, et al. The effect of fraction size on control of early glottic cancer. *Int J Radiat Oncol Biol Phys* 1988;14:451-454. Available at: <http://www.ncbi.nlm.nih.gov/pubmed/3343152>.

164. Kim RY, Marks ME, Salter MM. Early-stage glottic cancer: importance of dose fractionation in radiation therapy. *Radiology* 1992;182:273-275. Available at: <http://www.ncbi.nlm.nih.gov/pubmed/1727295>.

165. Parson J. Time-dose-volume relationships in radiation therapy. In: Million R, Cassisi N, eds. *Management of Head and Neck Cancer: A*





Multidisciplinary Approach, 2nd ed. Philadelphia: Lippincott Williams & Wilkins; 1994:203-243.

166. Yamazaki H, Nishiyama K, Tanaka E, et al. Radiotherapy for early glottic carcinoma (T1N0M0): results of prospective randomized study of radiation fraction size and overall treatment time. *Int J Radiat Oncol Biol Phys* 2006;64:77-82. Available at: <http://www.ncbi.nlm.nih.gov/pubmed/16169681>.

167. Yu E, Shenouda G, Beaudet MP, Black MJ. Impact of radiation therapy fraction size on local control of early glottic carcinoma. *Int J Radiat Oncol Biol Phys* 1997;37:587-591. Available at: <http://www.ncbi.nlm.nih.gov/pubmed/9112457>.

168. Horiot JC, Le Fur R, N'Guyen T, et al. Hyperfractionation versus conventional fractionation in oropharyngeal carcinoma: final analysis of a randomized trial of the EORTC cooperative group of radiotherapy. *Radiother Oncol* 1992;25:231-241. Available at: <http://www.ncbi.nlm.nih.gov/pubmed/1480768>.

169. Horiot JC. [Controlled clinical trials of hyperfractionated and accelerated radiotherapy in otorhinolaryngologic cancers]. *Bull Acad Natl Med* 1998;182:1247-1260; discussion 1261. Available at: <http://www.ncbi.nlm.nih.gov/pubmed/9812410>.

170. Horiot JC, Bontemps P, van den Bogaert W, et al. Accelerated fractionation (AF) compared to conventional fractionation (CF) improves loco-regional control in the radiotherapy of advanced head and neck cancers: results of the EORTC 22851 randomized trial. *Radiother Oncol* 1997;44:111-121. Available at: <http://www.ncbi.nlm.nih.gov/pubmed/9288839>.

171. Konski AA, Winter K, Cole BF, et al. Quality-adjusted survival analysis of Radiation Therapy Oncology Group (RTOG) 90-03: phase III randomized study comparing altered fractionation to standard fractionation radiotherapy for locally advanced head and neck squamous cell carcinoma. *Head Neck* 2009;31:207-212. Available at: <http://www.ncbi.nlm.nih.gov/pubmed/19107946>.

172. Bourhis J, Overgaard J, Audry H, et al. Hyperfractionated or accelerated radiotherapy in head and neck cancer: a meta-analysis. *Lancet* 2006;368:843-854. Available at: <http://www.ncbi.nlm.nih.gov/pubmed/16950362>.

173. Baujat B, Bourhis J, Blanchard P, et al. Hyperfractionated or accelerated radiotherapy for head and neck cancer. *Cochrane Database Syst Rev* 2010;12:CD002026. Available at: <http://www.ncbi.nlm.nih.gov/pubmed/21154350>.

174. Lacas B, Bourhis J, Overgaard J, et al. Role of radiotherapy fractionation in head and neck cancers (MARCH): an updated meta-analysis. *Lancet Oncol* 2017;18:1221-1237. Available at: <https://www.ncbi.nlm.nih.gov/pubmed/28757375>.

175. Budach V, Stuschke M, Budach W, et al. Hyperfractionated accelerated chemoradiation with concurrent fluorouracil-mitomycin is more effective than dose-escalated hyperfractionated accelerated radiation therapy alone in locally advanced head and neck cancer: final results of the radiotherapy cooperative clinical trials group of the German Cancer Society 95-06 Prospective Randomized Trial. *J Clin Oncol* 2005;23:1125-1135. Available at: <http://www.ncbi.nlm.nih.gov/pubmed/15718308>.

176. Budach W, Hehr T, Budach V, et al. A meta-analysis of hyperfractionated and accelerated radiotherapy and combined chemotherapy and radiotherapy regimens in unresected locally advanced squamous cell carcinoma of the head and neck. *BMC Cancer* 2006;6:28. Available at: <http://www.ncbi.nlm.nih.gov/pubmed/16448551>.

177. Bensadoun R-J, Benezery K, Dassonville O, et al. French multicenter phase III randomized study testing concurrent twice-a-day radiotherapy and cisplatin/5-fluorouracil chemotherapy (BiRCF) in unresectable pharyngeal carcinoma: Results at 2 years (FNCLCC-GORTEC). *Int J Radiat Oncol Biol Phys* 2006;64:983-994. Available at: <http://www.ncbi.nlm.nih.gov/pubmed/16376489>.

178. Budach V, Stromberger C, Poettgen C, et al. Hyperfractionated accelerated radiation therapy (HART) of 70.6 Gy with concurrent 5-FU/Mitomycin C is superior to HART of 77.6 Gy alone in locally advanced





head and neck cancer: long-term results of the ARO 95-06 randomized phase III trial. *Int J Radiat Oncol Biol Phys* 2015;91:916-924. Available at: <https://www.ncbi.nlm.nih.gov/pubmed/25670541>.

179. Bourhis J, Sire C, Graff P, et al. Concomitant chemoradiotherapy versus acceleration of radiotherapy with or without concomitant chemotherapy in locally advanced head and neck carcinoma (GORTEC 99-02): an open-label phase 3 randomised trial. *Lancet Oncol* 2012;13:145-153. Available at: <http://www.ncbi.nlm.nih.gov/pubmed/22261362>.

180. Haigentz M, Jr., Corry J, Strojan P, Ferlito A. Easing acceleration of head and neck chemoradiotherapy. *Lancet Oncol* 2012;13:113-115. Available at: <http://www.ncbi.nlm.nih.gov/pubmed/22261361>.

181. Ang K, Zhang Q, Wheeler RH, et al. A phase III trial (RTOG 0129) of two radiation-cisplatin regimens for head and neck carcinomas (HNC): Impact of radiation and cisplatin intensity on outcome [abstract]. *J Clin Oncol* 2010;28(Suppl 15):Abstract 5507. Available at: http://meeting.ascopubs.org/cgi/content/abstract/28/15_suppl/5507.

182. Nguyen-Tan PF, Zhang Q, Ang KK, et al. Randomized phase III trial to test accelerated versus standard fractionation in combination with concurrent cisplatin for head and neck carcinomas in the Radiation Therapy Oncology Group 0129 trial: long-term report of efficacy and toxicity. *J Clin Oncol* 2014;32:3858-3866. Available at: <https://www.ncbi.nlm.nih.gov/pubmed/25366680>.

183. Denis F, Garaud P, Bardet E, et al. Final results of the 94-01 French Head and Neck Oncology and Radiotherapy Group randomized trial comparing radiotherapy alone with concomitant radiochemotherapy in advanced-stage oropharynx carcinoma. *J Clin Oncol* 2004;22:69-76. Available at: <http://www.ncbi.nlm.nih.gov/pubmed/14657228>.

184. Denis F, Garaud P, Bardet E, et al. Late toxicity results of the GORTEC 94-01 randomized trial comparing radiotherapy with concomitant radiochemotherapy for advanced-stage oropharynx carcinoma: comparison of LENT/SOMA, RTOG/EORTC, and NCI-CTC scoring

systems. *Int J Radiat Oncol Biol Phys* 2003;55:93-98. Available at: <http://www.ncbi.nlm.nih.gov/pubmed/12504040>.

185. Bourhis J, Calais G, Lapeyre M, et al. Concomitant radiochemotherapy or accelerated radiotherapy: analysis of two randomized trials of the French Head and Neck Cancer Group (GORTEC). *Semin Oncol* 2004;31:822-826. Available at: <http://www.ncbi.nlm.nih.gov/pubmed/15599861>.

186. Machtay M, Moughan J, Trotti A, et al. Factors associated with severe late toxicity after concurrent chemoradiation for locally advanced head and neck cancer: an RTOG analysis. *J Clin Oncol* 2008;26:3582-3589. Available at: <http://www.ncbi.nlm.nih.gov/pubmed/18559875>.

187. Hartford AC, Palisca MG, Eichler TJ, et al. American Society for Therapeutic Radiology and Oncology (ASTRO) and American College of Radiology (ACR) Practice Guidelines for Intensity-Modulated Radiation Therapy (IMRT). *Int J Radiat Oncol Biol Phys* 2009;73:9-14. Available at: <http://www.ncbi.nlm.nih.gov/pubmed/19100920>.

188. Holmes T, Das R, Low D, et al. American Society of Radiation Oncology recommendations for documenting intensity-modulated radiation therapy treatments. *Int J Radiat Oncol Biol Phys* 2009;74:1311-1318. Available at: <http://www.ncbi.nlm.nih.gov/pubmed/19616738>.

189. Nutting CM, Morden JP, Harrington KJ, et al. Parotid-sparing intensity modulated versus conventional radiotherapy in head and neck cancer (PARSPORT): a phase 3 multicentre randomised controlled trial. *Lancet Oncol* 2011;12:127-136. Available at: <http://www.ncbi.nlm.nih.gov/pubmed/21236730>.

190. Tribius S, Bergelt C. Intensity-modulated radiotherapy versus conventional and 3D conformal radiotherapy in patients with head and neck cancer: is there a worthwhile quality of life gain? *Cancer Treat Rev* 2011;37:511-519. Available at: <http://www.ncbi.nlm.nih.gov/pubmed/21324605>.

191. Ratko TA, Douglas GW, de Souza JA, et al. Radiotherapy Treatments for Head and Neck Cancer Update. Rockville (MD); 2014.





192. Hunter KU, Schipper M, Feng FY, et al. Toxicities affecting quality of life after chemo-IMRT of oropharyngeal cancer: prospective study of patient-reported, observer-rated, and objective outcomes. *Int J Radiat Oncol Biol Phys* 2013;85:935-940. Available at: <http://www.ncbi.nlm.nih.gov/pubmed/23040224>.

193. Lohia S, Rajapurkar M, Nguyen SA, et al. A comparison of outcomes using intensity-modulated radiation therapy and 3-dimensional conformal radiation therapy in treatment of oropharyngeal cancer. *JAMA Otolaryngol Head Neck Surg* 2014;140:331-337. Available at: <http://www.ncbi.nlm.nih.gov/pubmed/24557509>.

194. Kam MKM, Leung S-F, Zee B, et al. Prospective randomized study of intensity-modulated radiotherapy on salivary gland function in early-stage nasopharyngeal carcinoma patients. *J Clin Oncol* 2007;25:4873-4879. Available at: <http://www.ncbi.nlm.nih.gov/pubmed/17971582>.

195. Baxi SS, Sher DJ, Pfister DG. Value considerations in the treatment of head and neck cancer: radiation, chemotherapy, and supportive care. *Am Soc Clin Oncol Educ Book* 2014:e296-303. Available at: <http://www.ncbi.nlm.nih.gov/pubmed/24857116>.

196. Schoenfeld JD, Sher DJ, Norris CM, Jr., et al. Salivary gland tumors treated with adjuvant intensity-modulated radiotherapy with or without concurrent chemotherapy. *Int J Radiat Oncol Biol Phys* 2012;82:308-314. Available at: <http://www.ncbi.nlm.nih.gov/pubmed/21075557>.

197. Gregoire V, Mackie TR. State of the art on dose prescription, reporting and recording in Intensity-Modulated Radiation Therapy (ICRU report No. 83). *Cancer Radiother* 2011;15:555-559. Available at: <http://www.ncbi.nlm.nih.gov/pubmed/21802333>.

198. Chao KS, Majhail N, Huang CJ, et al. Intensity-modulated radiation therapy reduces late salivary toxicity without compromising tumor control in patients with oropharyngeal carcinoma: a comparison with conventional techniques. *Radiother Oncol* 2001;61:275-280. Available at: <http://www.ncbi.nlm.nih.gov/pubmed/11730997>.

199. Dogan N, King S, Emami B, et al. Assessment of different IMRT boost delivery methods on target coverage and normal-tissue sparing. *Int J Radiat Oncol Biol Phys* 2003;57:1480-1491. Available at: <http://www.ncbi.nlm.nih.gov/pubmed/14630288>.

200. Li Y, Taylor JMG, Ten Haken RK, Eisbruch A. The impact of dose on parotid salivary recovery in head and neck cancer patients treated with radiation therapy. *Int J Radiat Oncol Biol Phys* 2007;67:660-669. Available at: <http://www.ncbi.nlm.nih.gov/pubmed/17141973>.

201. Gregoire V, Jeraj R, Lee JA, O'Sullivan B. Radiotherapy for head and neck tumours in 2012 and beyond: conformal, tailored, and adaptive? *Lancet Oncol* 2012;13:e292-300. Available at: <http://www.ncbi.nlm.nih.gov/pubmed/22748268>.

202. Galvin JM, De Neve W. Intensity modulating and other radiation therapy devices for dose painting. *J Clin Oncol* 2007;25:924-930. Available at: <http://www.ncbi.nlm.nih.gov/pubmed/17350940>.

203. Lauve A, Morris M, Schmidt-Ullrich R, et al. Simultaneous integrated boost intensity-modulated radiotherapy for locally advanced head-and-neck squamous cell carcinomas: II--clinical results. *Int J Radiat Oncol Biol Phys* 2004;60:374-387. Available at: <http://www.ncbi.nlm.nih.gov/pubmed/15380569>.

204. Schoenfeld GO, Amdur RJ, Morris CG, et al. Patterns of failure and toxicity after intensity-modulated radiotherapy for head and neck cancer. *Int J Radiat Oncol Biol Phys* 2008;71:377-385. Available at: <http://www.ncbi.nlm.nih.gov/pubmed/18164838>.

205. Wu Q, Mohan R, Morris M, et al. Simultaneous integrated boost intensity-modulated radiotherapy for locally advanced head-and-neck squamous cell carcinomas. I: dosimetric results. *Int J Radiat Oncol Biol Phys* 2003;56:573-585. Available at: <http://www.ncbi.nlm.nih.gov/pubmed/12738335>.

206. Jiang L, Zhang Y, Yang Z, et al. A comparison of clinical outcomes between simultaneous integrated boost (SIB) versus sequential boost (SEQ) intensity modulated radiation therapy (IMRT) for head and neck





cancer: a meta-analysis. *Medicine (Baltimore)* 2019;98:e16942. Available at: <https://www.ncbi.nlm.nih.gov/pubmed/31441887>.

207. Ang KK, Chen A, Curran WJ, Jr., et al. Head and neck carcinoma in the United States: first comprehensive report of the Longitudinal Oncology Registry of Head and Neck Carcinoma (LORHAN). *Cancer* 2012;118:5783-5792. Available at: <http://www.ncbi.nlm.nih.gov/pubmed/22569917>.

208. Guadagnolo BA, Liu CC, Cormier JN, Du XL. Evaluation of trends in the use of intensity-modulated radiotherapy for head and neck cancer from 2000 through 2005: socioeconomic disparity and geographic variation in a large population-based cohort. *Cancer* 2010;116:3505-3512. Available at: <http://www.ncbi.nlm.nih.gov/pubmed/20564123>.

209. Lee NY, de Arruda FF, Puri DR, et al. A comparison of intensity-modulated radiation therapy and concomitant boost radiotherapy in the setting of concurrent chemotherapy for locally advanced oropharyngeal carcinoma. *Int J Radiat Oncol Biol Phys* 2006;66:966-974. Available at: <https://www.ncbi.nlm.nih.gov/pubmed/17145527>.

210. Hodge CW, Bentzen SM, Wong G, et al. Are we influencing outcome in oropharynx cancer with intensity-modulated radiotherapy? An inter-era comparison. *Int J Radiat Oncol Biol Phys* 2007;69:1032-1041. Available at: <http://www.ncbi.nlm.nih.gov/pubmed/17967300>.

211. Veldeman L, Madani I, Hulstaert F, et al. Evidence behind use of intensity-modulated radiotherapy: a systematic review of comparative clinical studies. *Lancet Oncol* 2008;9:367-375. Available at: <http://www.ncbi.nlm.nih.gov/pubmed/18374290>.

212. Moon SH, Cho KH, Lee CG, et al. IMRT vs. 2D-radiotherapy or 3D-conformal radiotherapy of nasopharyngeal carcinoma: Survival outcome in a Korean multi-institutional retrospective study (KROG 11-06). *Strahlenther Onkol* 2016;192:377-385. Available at: <https://www.ncbi.nlm.nih.gov/pubmed/26972085>.

213. Vergeer MR, Doornaert PA, Rietveld DH, et al. Intensity-modulated radiotherapy reduces radiation-induced morbidity and improves health-

related quality of life: results of a nonrandomized prospective study using a standardized follow-up program. *Int J Radiat Oncol Biol Phys* 2009;74:1-8. Available at: <http://www.ncbi.nlm.nih.gov/pubmed/19111400>.

214. Pow EHN, Kwong DLW, McMillan AS, et al. Xerostomia and quality of life after intensity-modulated radiotherapy vs. conventional radiotherapy for early-stage nasopharyngeal carcinoma: initial report on a randomized controlled clinical trial. *Int J Radiat Oncol Biol Phys* 2006;66:981-991. Available at: <http://www.ncbi.nlm.nih.gov/pubmed/17145528>.

215. Pfister D, Cassileth B, Deng G, et al. Acupuncture for pain and dysfunction after neck dissection: Results of a randomized controlled trial. *J Clin Oncol* 2010;28:2565-2570. Available at: <http://www.ncbi.nlm.nih.gov/pubmed/20406930>.

216. Scarantino C, LeVeque F, Swann RS, et al. Effect of pilocarpine during radiation therapy: results of RTOG 97-09, a phase III randomized study in head and neck cancer patients. *J Support Oncol* 2006;4:252-258. Available at: <http://www.ncbi.nlm.nih.gov/pubmed/16724649>.

217. Petrone D, Condemi JJ, Fife R, et al. A double-blind, randomized, placebo-controlled study of cevimeline in Sjogren's syndrome patients with xerostomia and keratoconjunctivitis sicca. *Arthritis Rheum* 2002;46:748-754. Available at: <http://www.ncbi.nlm.nih.gov/pubmed/11920411>.

218. Tao Y, Auperin A, Blanchard P, et al. Concurrent cisplatin and dose escalation with intensity-modulated radiotherapy (IMRT) versus conventional radiotherapy for locally advanced head and neck squamous cell carcinomas (HNSCC): GORTEC 2004-01 randomized phase III trial. *Radiother Oncol* 2020;150:18-25. Available at: <https://www.ncbi.nlm.nih.gov/pubmed/32417348>.

219. Chi A, Nguyen NP, Tse W, et al. Intensity modulated radiotherapy for sinonasal malignancies with a focus on optic pathway preservation. *J Hematol Oncol* 2013;6:4. Available at: <http://www.ncbi.nlm.nih.gov/pubmed/23294673>.

220. Garden AS, Morrison WH, Wong P-F, et al. Disease-control rates following intensity-modulated radiation therapy for small primary





oropharyngeal carcinoma. *Int J Radiat Oncol Biol Phys* 2007;67:438-444. Available at: <http://www.ncbi.nlm.nih.gov/pubmed/17141972>.

221. Eisbruch A, Levendag PC, Feng FY, et al. Can IMRT or brachytherapy reduce dysphagia associated with chemoradiotherapy of head and neck cancer? The Michigan and Rotterdam experiences. *Int J Radiat Oncol Biol Phys* 2007;69:S40-42. Available at: <http://www.ncbi.nlm.nih.gov/pubmed/17848291>.

222. Madani I, Bonte K, Vakaet L, et al. Intensity-modulated radiotherapy for sinonasal tumors: Ghent University Hospital update. *Int J Radiat Oncol Biol Phys* 2009;73:424-432. Available at: <http://www.ncbi.nlm.nih.gov/pubmed/18755554>.

223. Eisbruch A. Reducing xerostomia by IMRT: what may, and may not, be achieved. *J Clin Oncol* 2007;25:4863-4864. Available at: <http://www.ncbi.nlm.nih.gov/pubmed/17971579>.

224. Nutting CM, Morden JP, Beasley M, et al. Results of a multicentre randomised controlled trial of cochlear-sparing intensity-modulated radiotherapy versus conventional radiotherapy in patients with parotid cancer (COSTAR; CRUK/08/004). *Eur J Cancer* 2018;103:249-258. Available at: <https://www.ncbi.nlm.nih.gov/pubmed/30286418>.

225. Beadle BM, Liao KP, Giordano SH, et al. Reduced feeding tube duration with intensity-modulated radiation therapy for head and neck cancer: a Surveillance, Epidemiology, and End Results-Medicare analysis. *Cancer* 2017;123:283-293. Available at: <https://www.ncbi.nlm.nih.gov/pubmed/27662641>.

226. Rosenthal DI, Chambers MS, Fuller CD, et al. Beam path toxicities to non-target structures during intensity-modulated radiation therapy for head and neck cancer. *Int J Radiat Oncol Biol Phys* 2008;72:747-755. Available at: <http://www.ncbi.nlm.nih.gov/pubmed/18455324>.

227. Kocak-Uzel E, Gunn GB, Colen RR, et al. Beam path toxicity in candidate organs-at-risk: assessment of radiation emetogenesis for patients receiving head and neck intensity modulated radiotherapy.

Radiother Oncol 2014;111:281-288. Available at: <http://www.ncbi.nlm.nih.gov/pubmed/24746582>.

228. Hutcheson K, Lewin J, Garden A, et al. Early experience with IMPT for the treatment of oropharyngeal tumors: Acute toxicities and swallowing-related outcomes. *Int J Radiat Oncol Biol Phys* 2013;87:S604. Available at: [http://www.redjournal.org/article/S0360-3016\(13\)02267-0/abstract](http://www.redjournal.org/article/S0360-3016(13)02267-0/abstract).

229. Holliday EB, Frank SJ. Proton radiation therapy for head and neck cancer: a review of the clinical experience to date. *Int J Radiat Oncol Biol Phys* 2014;89:292-302. Available at: <http://www.ncbi.nlm.nih.gov/pubmed/24837890>.

230. Frank SJ. Intensity-modulated proton beam therapy (IMPT) versus intensity-modulated photon therapy (IMRT). 2015. Available at: <http://clinicaltrials.gov/show/NCT01893307>.

231. Miller RC, Lodge M, Murad MH, Jones B. Controversies in clinical trials in proton radiotherapy: the present and the future. *Semin Radiat Oncol* 2013;23:127-133. Available at: <http://www.ncbi.nlm.nih.gov/pubmed/23473690>.

232. Zenda S, Kawashima M, Nishio T, et al. Proton beam therapy as a nonsurgical approach to mucosal melanoma of the head and neck: a pilot study. *Int J Radiat Oncol Biol Phys* 2011;81:135-139. Available at: <http://www.ncbi.nlm.nih.gov/pubmed/20950948>.

233. Demizu Y, Fujii O, Terashima K, et al. Particle therapy for mucosal melanoma of the head and neck. A single-institution retrospective comparison of proton and carbon ion therapy. *Strahlenther Onkol* 2014;190:186-191. Available at: <http://www.ncbi.nlm.nih.gov/pubmed/24362502>.

234. Fuji H, Yoshikawa S, Kasami M, et al. High-dose proton beam therapy for sinonasal mucosal malignant melanoma. *Radiat Oncol* 2014;9:162. Available at: <http://www.ncbi.nlm.nih.gov/pubmed/25056641>.





235. Allen AM, Pawlicki T, Dong L, et al. An evidence based review of proton beam therapy: the report of ASTRO's emerging technology committee. *Radiother Oncol* 2012;103:8-11. Available at: <http://www.ncbi.nlm.nih.gov/pubmed/22405807>.

236. Bhattasali O, Holliday E, Kies MS, et al. Definitive proton radiation therapy and concurrent cisplatin for unresectable head and neck adenoid cystic carcinoma: A series of 9 cases and a critical review of the literature. *Head Neck* 2016;38 Suppl 1:E1472-1480. Available at: <https://www.ncbi.nlm.nih.gov/pubmed/26561041>.

237. Gunn GB, Blanchard P, Garden AS, et al. Clinical outcomes and patterns of disease recurrence after intensity modulated proton therapy for oropharyngeal squamous carcinoma. *Int J Radiat Oncol Biol Phys* 2016;95:360-367. Available at: <https://www.ncbi.nlm.nih.gov/pubmed/27084653>.

238. Sio TT, Lin HK, Shi Q, et al. Intensity modulated proton therapy versus intensity modulated photon radiation therapy for oropharyngeal cancer: first comparative results of patient-reported outcomes. *Int J Radiat Oncol Biol Phys* 2016;95:1107-1114. Available at: <https://www.ncbi.nlm.nih.gov/pubmed/27354125>.

239. Holliday EB, Kocak-Uzel E, Feng L, et al. Dosimetric advantages of intensity-modulated proton therapy for oropharyngeal cancer compared with intensity-modulated radiation: A case-matched control analysis. *Med Dosim* 2016;41:189-194. Available at: <https://www.ncbi.nlm.nih.gov/pubmed/27158021>.

240. Fan M, Kang JJ, Lee A, et al. Outcomes and toxicities of definitive radiotherapy and reirradiation using 3-dimensional conformal or intensity-modulated (pencil beam) proton therapy for patients with nasal cavity and paranasal sinus malignancies. *Cancer* 2020;126:1905-1916. Available at: <https://www.ncbi.nlm.nih.gov/pubmed/32097507>.

241. Fukumitsu N, Okumura T, Mizumoto M, et al. Outcome of T4 (International Union Against Cancer Staging System, 7th edition) or recurrent nasal cavity and paranasal sinus carcinoma treated with proton

beam. *Int J Radiat Oncol Biol Phys* 2012;83:704-711. Available at: <http://www.ncbi.nlm.nih.gov/pubmed/22099036>.

242. Patel S, Kostaras X, Parliament M, et al. Recommendations for the referral of patients for proton-beam therapy, an Alberta Health Services report: a model for Canada? *Curr Oncol* 2014;21:251-262. Available at: <http://www.ncbi.nlm.nih.gov/pubmed/25302033>.

243. Patel SH, Wang Z, Wong WW, et al. Charged particle therapy versus photon therapy for paranasal sinus and nasal cavity malignant diseases: a systematic review and meta-analysis. *Lancet Oncol* 2014;15:1027-1038. Available at: <http://www.ncbi.nlm.nih.gov/pubmed/24980873>.

244. Romesser PB, Cahlon O, Scher E, et al. Proton beam radiation therapy results in significantly reduced toxicity compared with intensity-modulated radiation therapy for head and neck tumors that require ipsilateral radiation. *Radiother Oncol* 2016;118:286-292. Available at: <https://www.ncbi.nlm.nih.gov/pubmed/26867969>.

245. Russo AL, Adams JA, Weyman EA, et al. Long-term outcomes after proton beam therapy for sinonasal squamous cell carcinoma. *Int J Radiat Oncol Biol Phys* 2016;95:368-376. Available at: <https://www.ncbi.nlm.nih.gov/pubmed/27084654>.

246. Dagan R, Bryant C, Li Z, et al. Outcomes of sinonasal cancer treated with proton therapy. *Int J Radiat Oncol Biol Phys* 2016;95:377-385. Available at: <https://www.ncbi.nlm.nih.gov/pubmed/27084655>.

247. Blanchard P, Garden AS, Gunn GB, et al. Intensity-modulated proton beam therapy (IMPT) versus intensity-modulated photon therapy (IMRT) for patients with oropharynx cancer - A case matched analysis. *Radiother Oncol* 2016;120:48-55. Available at: <https://www.ncbi.nlm.nih.gov/pubmed/27342249>.

248. Zenda S, Kohno R, Kawashima M, et al. Proton beam therapy for unresectable malignancies of the nasal cavity and paranasal sinuses. *Int J Radiat Oncol Biol Phys* 2011;81:1473-1478. Available at: <http://www.ncbi.nlm.nih.gov/pubmed/20961697>.





249. Santoni R, Liebsch N, Finkelstein DM, et al. Temporal lobe (TL) damage following surgery and high-dose photon and proton irradiation in 96 patients affected by chordomas and chondrosarcomas of the base of the skull. *Int J Radiat Oncol Biol Phys* 1998;41:59-68. Available at: <http://www.ncbi.nlm.nih.gov/pubmed/9588918>.

250. Munzenrider JE, Liebsch NJ. Proton therapy for tumors of the skull base. *Strahlenther Onkol* 1999;175 Suppl 2:57-63. Available at: <http://www.ncbi.nlm.nih.gov/pubmed/10394399>.

251. Fitzek MM, Thornton AF, Varvares M, et al. Neuroendocrine tumors of the sinonasal tract. Results of a prospective study incorporating chemotherapy, surgery, and combined proton-photon radiotherapy. *Cancer* 2002;94:2623-2634. Available at: <http://www.ncbi.nlm.nih.gov/pubmed/12173330>.

252. Pigneux J, Richaud PM, Lagarde C. The place of interstitial therapy using 192 iridium in the management of carcinoma of the lip. *Cancer* 1979;43:1073-1077. Available at: <http://www.ncbi.nlm.nih.gov/pubmed/427714>.

253. Karam I, Poon I, Lee J, et al. Stereotactic body radiotherapy for head and neck cancer: an addition to the armamentarium against head and neck cancer. *Future Oncol* 2015;11:2937-2947. Available at: <https://www.ncbi.nlm.nih.gov/pubmed/26414213>.

254. Khan L, Tjong M, Raziee H, et al. Role of stereotactic body radiotherapy for symptom control in head and neck cancer patients. *Support Care Cancer* 2015;23:1099-1103. Available at: <https://www.ncbi.nlm.nih.gov/pubmed/25294656>.

255. Ling DC, Vargo JA, Heron DE. Stereotactic body radiation therapy for recurrent head and neck cancer. *Cancer J* 2016;22:302-306. Available at: <https://www.ncbi.nlm.nih.gov/pubmed/27441751>.

256. Iqbal MS, West N, Richmond N, et al. A systematic review and practical considerations of stereotactic body radiotherapy in the treatment of head and neck cancer. *Br J Radiol* 2021;94:20200332. Available at: <https://www.ncbi.nlm.nih.gov/pubmed/32960652>.

257. Colevas AD, Read R, Thornhill J, et al. Hypothyroidism incidence after multimodality treatment for stage III and IV squamous cell carcinomas of the head and neck. *Int J Radiat Oncol Biol Phys* 2001;51:599-604. Available at: <http://www.ncbi.nlm.nih.gov/pubmed/11597798>.

258. Tell R, Lundell G, Nilsson B, et al. Long-term incidence of hypothyroidism after radiotherapy in patients with head-and-neck cancer. *Int J Radiat Oncol Biol Phys* 2004;60:395-400. Available at: <http://www.ncbi.nlm.nih.gov/pubmed/15380571>.

259. Posner MR, Ervin TJ, Miller D, et al. Incidence of hypothyroidism following multimodality treatment for advanced squamous cell cancer of the head and neck. *Laryngoscope* 1984;94:451-454. Available at: <http://www.ncbi.nlm.nih.gov/pubmed/6708688>.

260. Adelstein DJ, Li Y, Adams GL, et al. An intergroup phase III comparison of standard radiation therapy and two schedules of concurrent chemoradiotherapy in patients with unresectable squamous cell head and neck cancer. *J Clin Oncol* 2003;21:92-98. Available at: <http://www.ncbi.nlm.nih.gov/pubmed/12506176>.

261. Lo TC, Wiley AL, Jr., Ansfield FJ, et al. Combined radiation therapy and 5-fluorouracil for advanced squamous cell carcinoma of the oral cavity and oropharynx: a randomized study. *AJR Am J Roentgenol* 1976;126:229-235. Available at: <http://www.ncbi.nlm.nih.gov/pubmed/175693>.

262. Sanchiz F, Milla A, Torner J, et al. Single fraction per day versus two fractions per day versus radiochemotherapy in the treatment of head and neck cancer. *Int J Radiat Oncol Biol Phys* 1990;19:1347-1350. Available at: <http://www.ncbi.nlm.nih.gov/pubmed/2262356>.

263. Browman GP, Cripps C, Hodson DI, et al. Placebo-controlled randomized trial of infusional fluorouracil during standard radiotherapy in locally advanced head and neck cancer. *J Clin Oncol* 1994;12:2648-2653. Available at: <http://www.ncbi.nlm.nih.gov/pubmed/7989940>.





264. Smid L, Lesnicar H, Zakotnik B, et al. Radiotherapy, combined with simultaneous chemotherapy with mitomycin C and bleomycin for inoperable head and neck cancer--preliminary report. *Int J Radiat Oncol Biol Phys* 1995;32:769-775. Available at:

<http://www.ncbi.nlm.nih.gov/pubmed/7540606>.

265. Merlano M, Benasso M, Corvo R, et al. Five-year update of a randomized trial of alternating radiotherapy and chemotherapy compared with radiotherapy alone in treatment of unresectable squamous cell carcinoma of the head and neck. *J Natl Cancer Inst* 1996;88:583-589. Available at:

<http://www.ncbi.nlm.nih.gov/pubmed/8609658>.

266. Brizel DM, Albers ME, Fisher SR, et al. Hyperfractionated irradiation with or without concurrent chemotherapy for locally advanced head and neck cancer. *N Engl J Med* 1998;338:1798-1804. Available at:

<http://www.ncbi.nlm.nih.gov/pubmed/9632446>.

267. Wendt TG, Grabenbauer GG, Rodel CM, et al. Simultaneous radiochemotherapy versus radiotherapy alone in advanced head and neck cancer: a randomized multicenter study. *J Clin Oncol* 1998;16:1318-1324. Available at:

<http://www.ncbi.nlm.nih.gov/pubmed/9552032>.

268. Jeremic B, Shibamoto Y, Milicic B, et al. Hyperfractionated radiation therapy with or without concurrent low-dose daily cisplatin in locally advanced squamous cell carcinoma of the head and neck: a prospective randomized trial. *J Clin Oncol* 2000;18:1458-1464. Available at:

<http://www.ncbi.nlm.nih.gov/pubmed/10735893>.

269. Munro AJ. An overview of randomised controlled trials of adjuvant chemotherapy in head and neck cancer. *Br J Cancer* 1995;71:83-91. Available at:

<http://www.ncbi.nlm.nih.gov/pubmed/7819055>.

270. El-Sayed S, Nelson N. Adjuvant and adjunctive chemotherapy in the management of squamous cell carcinoma of the head and neck region. A meta-analysis of prospective and randomized trials. *J Clin Oncol* 1996;14:838-847. Available at:

<http://www.ncbi.nlm.nih.gov/pubmed/8622032>.

271. Pignon JP, Bourhis J, Domenge C, Designe L. Chemotherapy added to locoregional treatment for head and neck squamous-cell carcinoma: three meta-analyses of updated individual data. MACH-NC Collaborative Group. Meta-Analysis of Chemotherapy on Head and Neck Cancer. *Lancet* 2000;355:949-955. Available at:

<http://www.ncbi.nlm.nih.gov/pubmed/10768432>.

272. Bourhis J, Amand C, Pignon J-P. Update of MACH-NC (Meta-Analysis of Chemotherapy in Head & Neck Cancer) database focused on concomitant chemoradiotherapy [abstract]. *J Clin Oncol* 2004;22(Suppl 14):Abstract 5505. Available at:

http://meeting.ascopubs.org/cgi/content/abstract/22/14_suppl/5505.

273. Pignon JP, le Maitre A, Bourhis J. Meta-analyses of chemotherapy in head and neck cancer (MACH-NC): an update. *Int J Radiat Oncol Biol Phys* 2007;69:S112-114. Available at:

<http://www.ncbi.nlm.nih.gov/pubmed/17848275>.

274. Rubin Grandis J, Melhem MF, Gooding WE, et al. Levels of TGF-alpha and EGFR protein in head and neck squamous cell carcinoma and patient survival. *J Natl Cancer Inst* 1998;90:824-832. Available at:

<https://www.ncbi.nlm.nih.gov/pubmed/9625170>.

275. Zhu X, Zhang F, Zhang W, et al. Prognostic role of epidermal growth factor receptor in head and neck cancer: a meta-analysis. *J Surg Oncol* 2013;108:387-397. Available at:

<https://www.ncbi.nlm.nih.gov/pubmed/24038070>.

276. Bonner JA, Harari PM, Giralt J, et al. Radiotherapy plus cetuximab for squamous-cell carcinoma of the head and neck. *N Engl J Med* 2006;354:567-578. Available at:

<http://www.ncbi.nlm.nih.gov/pubmed/16467544>.

277. Bonner JA, Harari PM, Giralt J, et al. Radiotherapy plus cetuximab for locoregionally advanced head and neck cancer: 5-year survival data from a phase 3 randomised trial, and relation between cetuximab-induced rash and survival. *Lancet Oncol* 2010;11:21-28. Available at:

<http://www.ncbi.nlm.nih.gov/pubmed/19897418>.





278. Ang KK, Zhang Q, Rosenthal DI, et al. Randomized phase III trial of concurrent accelerated radiation plus cisplatin with or without cetuximab for stage III to IV head and neck carcinoma: RTOG 0522. *J Clin Oncol* 2014;32:2940-2950. Available at:

<https://www.ncbi.nlm.nih.gov/pubmed/25154822>.

279. Tao Y, Auperin A, Sire C, et al. Improved outcome by adding concurrent chemotherapy to cetuximab and radiotherapy for locally advanced head and neck carcinomas: results of the GORTEC 2007-01 phase III randomized trial. *J Clin Oncol* 2018;JCO2017762518. Available at: <https://www.ncbi.nlm.nih.gov/pubmed/29878867>.

280. Gillison ML, Trotti AM, Harris J, et al. Radiotherapy plus cetuximab or cisplatin in human papillomavirus-positive oropharyngeal cancer (NRG Oncology RTOG 1016): a randomised, multicentre, non-inferiority trial. *Lancet* 2019;393:40-50. Available at:

<https://www.ncbi.nlm.nih.gov/pubmed/30449625>.

281. Mehanna H, Robinson M, Hartley A, et al. Radiotherapy plus cisplatin or cetuximab in low-risk human papillomavirus-positive oropharyngeal cancer (De-ESCALaTE HPV): an open-label randomised controlled phase 3 trial. *Lancet* 2019;393:51-60. Available at:

<https://www.ncbi.nlm.nih.gov/pubmed/30449623>.

282. Rischin D, King M, Kenny L, et al. Randomized trial of radiation therapy with weekly cisplatin or cetuximab in low-risk HPV-associated oropharyngeal cancer (TROG 12.01) - a Trans-Tasman Radiation Oncology Group Study. *Int J Radiat Oncol Biol Phys* 2021;111:876-886. Available at: <https://www.ncbi.nlm.nih.gov/pubmed/34098030>.

283. Forastiere AA, Zhang Q, Weber RS, et al. Long-term results of RTOG 91-11: a comparison of three nonsurgical treatment strategies to preserve the larynx in patients with locally advanced larynx cancer. *J Clin Oncol* 2013;31:845-852. Available at:

<http://www.ncbi.nlm.nih.gov/pubmed/23182993>.

284. Ko EC, Genden EM, Misiukiewicz K, et al. Toxicity profile and clinical outcomes in locally advanced head and neck cancer patients treated with induction chemotherapy prior to concurrent chemoradiation. *Oncol Rep*

2012;27:467-474. Available at:

<http://www.ncbi.nlm.nih.gov/pubmed/22020564>.

285. Lefebvre JL, Chevalier D, Luboinski B, et al. Larynx preservation in pyriform sinus cancer: preliminary results of a European Organization for Research and Treatment of Cancer phase III trial. EORTC Head and Neck Cancer Cooperative Group. *J Natl Cancer Inst* 1996;88:890-899. Available at: <http://www.ncbi.nlm.nih.gov/pubmed/8656441>.

286. Induction chemotherapy plus radiation compared with surgery plus radiation in patients with advanced laryngeal cancer. The Department of Veterans Affairs Laryngeal Cancer Study Group. *N Engl J Med* 1991;324:1685-1690. Available at:

<http://www.ncbi.nlm.nih.gov/pubmed/2034244>.

287. McNeil BJ, Weichselbaum R, Pauker SG. Speech and survival: tradeoffs between quality and quantity of life in laryngeal cancer. *N Engl J Med* 1981;305:982-987. Available at:

<http://www.ncbi.nlm.nih.gov/pubmed/7278922>.

288. Pignon J-P, le Maitre A, Maillard E, Bourhis J. Meta-analysis of chemotherapy in head and neck cancer (MACH-NC): an update on 93 randomised trials and 17,346 patients. *Radiother Oncol* 2009;92:4-14. Available at: <http://www.ncbi.nlm.nih.gov/pubmed/19446902>.

289. Forastiere AA, Goepfert H, Maor M, et al. Concurrent chemotherapy and radiotherapy for organ preservation in advanced laryngeal cancer. *N Engl J Med* 2003;349:2091-2098. Available at:

<http://www.ncbi.nlm.nih.gov/pubmed/14645636>.

290. Hanna GJ, Haddad RI, Lorch JH. Induction chemotherapy for locoregionally advanced head and neck cancer: past, present, future? *Oncologist* 2013;18:288-293. Available at:

<http://www.ncbi.nlm.nih.gov/pubmed/23442306>.

291. Argiris A, Haraf DJ, Kies MS, Vokes EE. Intensive concurrent chemoradiotherapy for head and neck cancer with 5-Fluorouracil- and hydroxyurea-based regimens: reversing a pattern of failure. *Oncologist*





2003;8:350-360. Available at:

<http://www.ncbi.nlm.nih.gov/pubmed/12897332>.

292. Machtay M, Moughan J, Farach A, et al. Hypopharyngeal dose is associated with severe late toxicity in locally advanced head-and-neck cancer: an RTOG analysis. *Int J Radiat Oncol Biol Phys* 2012;84:983-989. Available at: <http://www.ncbi.nlm.nih.gov/pubmed/23078898>.

293. Lorch JH, Goloubeva O, Haddad RI, et al. Induction chemotherapy with cisplatin and fluorouracil alone or in combination with docetaxel in locally advanced squamous-cell cancer of the head and neck: long-term results of the TAX 324 randomised phase 3 trial. *Lancet Oncol* 2011;12:153-159. Available at: <http://www.ncbi.nlm.nih.gov/pubmed/21233014>.

294. Hitt R, Lopez-Pousa A, Martinez-Trufero J, et al. Phase III study comparing cisplatin plus fluorouracil to paclitaxel, cisplatin, and fluorouracil induction chemotherapy followed by chemoradiotherapy in locally advanced head and neck cancer. *J Clin Oncol* 2005;23:8636-8645. Available at: <http://www.ncbi.nlm.nih.gov/pubmed/16275937>.

295. Posner MR, Hershock DM, Blajman CR, et al. Cisplatin and fluorouracil alone or with docetaxel in head and neck cancer. *N Engl J Med* 2007;357:1705-1715. Available at: <http://www.ncbi.nlm.nih.gov/pubmed/17960013>.

296. Vermorken JB, Remenar E, van Herpen C, et al. Cisplatin, fluorouracil, and docetaxel in unresectable head and neck cancer. *N Engl J Med* 2007;357:1695-1704. Available at: <http://www.ncbi.nlm.nih.gov/pubmed/17960012>.

297. Janoray G, Pointreau Y, Garaud P, et al. Long-term results of a multicenter randomized phase III trial of induction chemotherapy with cisplatin, 5-fluorouracil, +/- docetaxel for larynx preservation. *J Natl Cancer Inst* 2016;108:djv368. Available at: <https://www.ncbi.nlm.nih.gov/pubmed/26681800>.

298. Pointreau Y, Garaud P, Chapet S, et al. Randomized trial of induction chemotherapy with cisplatin and 5-fluorouracil with or without docetaxel for

larynx preservation. *J Natl Cancer Inst* 2009;101:498-506. Available at: <http://www.ncbi.nlm.nih.gov/pubmed/19318632>.

299. Blanchard P, Bourhis J, Lacas B, et al. Taxane-cisplatin-fluorouracil as induction chemotherapy in locally advanced head and neck cancers: an individual patient data meta-analysis of the meta-analysis of chemotherapy in head and neck cancer group. *J Clin Oncol* 2013;31:2854-2860. Available at: <https://www.ncbi.nlm.nih.gov/pubmed/23835714>.

300. Hitt R, Grau JJ, Lopez-Pousa A, et al. A randomized phase III trial comparing induction chemotherapy followed by chemoradiotherapy versus chemoradiotherapy alone as treatment of unresectable head and neck cancer. *Ann Oncol* 2014;25:216-225. Available at: <http://www.ncbi.nlm.nih.gov/pubmed/24256848>.

301. Haddad R, O'Neill A, Rabinowits G, et al. Induction chemotherapy followed by concurrent chemoradiotherapy (sequential chemoradiotherapy) versus concurrent chemoradiotherapy alone in locally advanced head and neck cancer (PARADIGM): a randomised phase 3 trial. *Lancet Oncol* 2013;14:257-264. Available at: <http://www.ncbi.nlm.nih.gov/pubmed/23414589>.

302. Cohen EE, Karrison TG, Kocherginsky M, et al. Phase III randomized trial of induction chemotherapy in patients with N2 or N3 locally advanced head and neck cancer. *J Clin Oncol* 2014;32:2735-2743. Available at: <https://www.ncbi.nlm.nih.gov/pubmed/25049329>.

303. Paccagnella A, Ghi MG, Loreggian L, et al. Concomitant chemoradiotherapy versus induction docetaxel, cisplatin and 5 fluorouracil (TPF) followed by concomitant chemoradiotherapy in locally advanced head and neck cancer: a phase II randomized study. *Ann Oncol* 2010;21:1515-1522. Available at: <http://www.ncbi.nlm.nih.gov/pubmed/20032123>.

304. Ghi MG, Paccagnella A, Ferrari D, et al. Induction TPF followed by concomitant treatment versus concomitant treatment alone in locally advanced head and neck cancer. A phase II-III trial. *Ann Oncol* 2017;28:2206-2212. Available at: <https://www.ncbi.nlm.nih.gov/pubmed/28911070>.





305. Wanebo HJ, Lee J, Burtness BA, et al. Induction cetuximab, paclitaxel, and carboplatin followed by chemoradiation with cetuximab, paclitaxel, and carboplatin for stage III/IV head and neck squamous cancer: a phase II ECOG-ACRIN trial (E2303). *Ann Oncol* 2014;25:2036-2041. Available at: <https://www.ncbi.nlm.nih.gov/pubmed/25009013>.

306. Dietz A, Wichmann G, Kuhnt T, et al. Induction chemotherapy (IC) followed by radiotherapy (RT) versus cetuximab plus IC and RT in advanced laryngeal/hypopharyngeal cancer resectable only by total laryngectomy-final results of the larynx organ preservation trial DeLOS-II. *Ann Oncol* 2018;29:2105-2114. Available at: <https://www.ncbi.nlm.nih.gov/pubmed/30412221>.

307. Specenier PM, Remenar E, Buter J, et al. TPF plus cetuximab induction chemotherapy followed by biochemoradiation with weekly cetuximab plus weekly cisplatin or carboplatin: a randomized phase II EORTC trial. *Ann Oncol* 2017;28:2219-2224. Available at: <https://www.ncbi.nlm.nih.gov/pubmed/28911062>.

308. Haddad RI, Posner M, Hitt R, et al. Induction chemotherapy in locally advanced squamous cell carcinoma of the head and neck: role, controversy, and future directions. *Ann Oncol* 2018;29:1130-1140. Available at: <https://www.ncbi.nlm.nih.gov/pubmed/29635316>.

309. Lefebvre JL, Pointreau Y, Rolland F, et al. Induction chemotherapy followed by either chemoradiotherapy or bioradiotherapy for larynx preservation: the TREMPLIN randomized phase II study. *J Clin Oncol* 2013;31:853-859. Available at: <http://www.ncbi.nlm.nih.gov/pubmed/23341517>.

310. Janoray G, Pointreau Y, Alfonsi M, et al. Induction chemotherapy followed by cisplatin or cetuximab concomitant to radiotherapy for laryngeal/hypopharyngeal cancer: Long-term results of the TREMPLIN randomised GORTEC trial. *Eur J Cancer* 2020;133:86-93. Available at: <https://www.ncbi.nlm.nih.gov/pubmed/32454417>.

311. Geoffrois L, Martin L, De Raucourt D, et al. Induction chemotherapy followed by cetuximab radiotherapy is not superior to concurrent chemoradiotherapy for head and neck carcinomas: results of the

GORTEC 2007-02 phase III randomized trial. *J Clin Oncol* 2018;36:3077-3083. Available at: <https://www.ncbi.nlm.nih.gov/pubmed/30016178>.

312. Al-Sarraf M, LeBlanc M, Giri PG, et al. Chemoradiotherapy versus radiotherapy in patients with advanced nasopharyngeal cancer: phase III randomized Intergroup study 0099. *J Clin Oncol* 1998;16:1310-1317. Available at: <http://www.ncbi.nlm.nih.gov/pubmed/9552031>.

313. Cousins N, MacAulay F, Lang H, et al. A systematic review of interventions for eating and drinking problems following treatment for head and neck cancer suggests a need to look beyond swallowing and trismus. *Oral Oncol* 2013;49:387-400. Available at: <http://www.ncbi.nlm.nih.gov/pubmed/23291294>.

314. Locher JL, Bonner JA, Carroll WR, et al. Prophylactic percutaneous endoscopic gastrostomy tube placement in treatment of head and neck cancer: a comprehensive review and call for evidence-based medicine. *JPEN J Parenter Enteral Nutr* 2011;35:365-374. Available at: <http://www.ncbi.nlm.nih.gov/pubmed/21527598>.

315. Langius JA, van Dijk AM, Doornaert P, et al. More than 10% weight loss in head and neck cancer patients during radiotherapy is independently associated with deterioration in quality of life. *Nutr Cancer* 2013;65:76-83. Available at: <http://www.ncbi.nlm.nih.gov/pubmed/23368916>.

316. August DA, Huhmann MB, American Society for P, Enteral Nutrition Board of D. A.S.P.E.N. clinical guidelines: nutrition support therapy during adult anticancer treatment and in hematopoietic cell transplantation. *JPEN J Parenter Enteral Nutr* 2009;33:472-500. Available at: <http://www.ncbi.nlm.nih.gov/pubmed/19713551>.

317. Garg S, Yoo J, Winquist E. Nutritional support for head and neck cancer patients receiving radiotherapy: a systematic review. *Support Care Cancer* 2010;18:667-677. Available at: <http://www.ncbi.nlm.nih.gov/pubmed/19582484>.

318. Alshadwi A, Nadershah M, Carlson ER, et al. Nutritional considerations for head and neck cancer patients: a review of the





literature. *J Oral Maxillofac Surg* 2013;71:1853-1860. Available at: <https://www.ncbi.nlm.nih.gov/pubmed/23845698>.

319. Deng J, Murphy BA, Dietrich MS, et al. Differences of symptoms in head and neck cancer patients with and without lymphedema. *Support Care Cancer* 2016;24:1305-1316. Available at: <https://www.ncbi.nlm.nih.gov/pubmed/26314703>.

320. Doersam JK, Dietrich MS, Adair MA, et al. A comparison of symptoms among patients with head and neck or truncal lymphedema and normal controls. *Lymphat Res Biol* 2019;17:661-670. Available at: <https://www.ncbi.nlm.nih.gov/pubmed/31381475>.

321. Jackson LK, Ridner SH, Deng J, et al. Internal lymphedema correlates with subjective and objective measures of dysphagia in head and neck cancer patients. *J Palliat Med* 2016;19:949-956. Available at: <https://www.ncbi.nlm.nih.gov/pubmed/27227341>.

322. Ridner SH, Dietrich MS, Niermann K, et al. A prospective study of the lymphedema and fibrosis continuum in patients with head and neck cancer. *Lymphat Res Biol* 2016;14:198-205. Available at: <https://www.ncbi.nlm.nih.gov/pubmed/27305456>.

323. Dysphagia Section OCSGMAoSCiCISoOO, Raber-Durlacher JE, Brennan MT, et al. Swallowing dysfunction in cancer patients. *Support Care Cancer* 2012;20:433-443. Available at: <http://www.ncbi.nlm.nih.gov/pubmed/22205548>.

324. Wilson JA, Carding PN, Patterson JM. Dysphagia after nonsurgical head and neck cancer treatment: patients' perspectives. *Otolaryngol Head Neck Surg* 2011;145:767-771. Available at: <http://www.ncbi.nlm.nih.gov/pubmed/21746839>.

325. Tschiesner U. Preservation of organ function in head and neck cancer. *GMS Curr Top Otorhinolaryngol Head Neck Surg* 2012;11:Doc07. Available at: <http://www.ncbi.nlm.nih.gov/pubmed/23320059>.

326. Bressan V, Bagnasco A, Aleo G, et al. The life experience of nutrition impact symptoms during treatment for head and neck cancer patients: a

systematic review and meta-synthesis. *Support Care Cancer* 2017;25:1699-1712. Available at: <https://www.ncbi.nlm.nih.gov/pubmed/28204992>.

327. Roe JW, Carding PN, Rhys-Evans PH, et al. Assessment and management of dysphagia in patients with head and neck cancer who receive radiotherapy in the United Kingdom - a web-based survey. *Oral Oncol* 2012;48:343-348. Available at: <http://www.ncbi.nlm.nih.gov/pubmed/22130454>.

328. Russi EG, Corvo R, Merlotti A, et al. Swallowing dysfunction in head and neck cancer patients treated by radiotherapy: review and recommendations of the supportive task group of the Italian Association of Radiation Oncology. *Cancer Treat Rev* 2012;38:1033-1049. Available at: <http://www.ncbi.nlm.nih.gov/pubmed/22542950>.

329. Cnossen IC, de Bree R, Rinkel RN, et al. Computerized monitoring of patient-reported speech and swallowing problems in head and neck cancer patients in clinical practice. *Support Care Cancer* 2012;20:2925-2931. Available at: <http://www.ncbi.nlm.nih.gov/pubmed/22395211>.

330. Epstein JB, Thariat J, Bensadoun RJ, et al. Oral complications of cancer and cancer therapy: from cancer treatment to survivorship. *CA Cancer J Clin* 2012;62:400-422. Available at: <http://www.ncbi.nlm.nih.gov/pubmed/22972543>.

331. Vera-Llonch M, Oster G, Hagiwara M, Sonis S. Oral mucositis in patients undergoing radiation treatment for head and neck carcinoma. *Cancer* 2006;106:329-336. Available at: <https://www.ncbi.nlm.nih.gov/pubmed/16342066>.

332. Elting LS, Cooksley CD, Chambers MS, Garden AS. Risk, outcomes, and costs of radiation-induced oral mucositis among patients with head-and-neck malignancies. *Int J Radiat Oncol Biol Phys* 2007;68:1110-1120. Available at: <https://www.ncbi.nlm.nih.gov/pubmed/17398022>.

333. Trotti A, Bellm LA, Epstein JB, et al. Mucositis incidence, severity and associated outcomes in patients with head and neck cancer receiving radiotherapy with or without chemotherapy: a systematic literature review.





Radiother Oncol 2003;66:253-262. Available at:
<https://www.ncbi.nlm.nih.gov/pubmed/12742264>.

334. Bar Ad V, Weinstein G, Dutta PR, et al. Gabapentin for the treatment of pain syndrome related to radiation-induced mucositis in patients with head and neck cancer treated with concurrent chemoradiotherapy. Cancer 2010;116:4206-4213. Available at:
<https://www.ncbi.nlm.nih.gov/pubmed/20564146>.

335. Sroussi HY, Epstein JB, Bensadoun RJ, et al. Common oral complications of head and neck cancer radiation therapy: mucositis, infections, saliva change, fibrosis, sensory dysfunctions, dental caries, periodontal disease, and osteoradionecrosis. Cancer Med 2017;6:2918-2931. Available at: <https://www.ncbi.nlm.nih.gov/pubmed/29071801>.

336. Al-Ansari S, Zecha JA, Barasch A, et al. Oral mucositis induced by anticancer therapies. Curr Oral Health Rep 2015;2:202-211. Available at: <https://www.ncbi.nlm.nih.gov/pubmed/26523246>.

337. Feng M, Eisbruch A. Future issues in highly conformal radiotherapy for head and neck cancer. J Clin Oncol 2007;25:1009-1013. Available at: <https://www.ncbi.nlm.nih.gov/pubmed/17350951>.

338. Hong CHL, Gueiros LA, Fulton JS, et al. Systematic review of basic oral care for the management of oral mucositis in cancer patients and clinical practice guidelines. Support Care Cancer 2019;27:3949-3967. Available at: <https://www.ncbi.nlm.nih.gov/pubmed/31286232>.

339. Saunders DP, Rouleau T, Cheng K, et al. Systematic review of antimicrobials, mucosal coating agents, anesthetics, and analgesics for the management of oral mucositis in cancer patients and clinical practice guidelines. Support Care Cancer 2020;28:2473-2484. Available at: <https://www.ncbi.nlm.nih.gov/pubmed/32052137>.

340. Sio TT, Le-Rademacher JG, Leenstra JL, et al. Effect of doxepin mouthwash or diphenhydramine-lidocaine-antacid mouthwash vs placebo on radiotherapy-related oral mucositis pain: the Alliance A221304 randomized clinical trial. JAMA 2019;321:1481-1490. Available at: <https://www.ncbi.nlm.nih.gov/pubmed/30990550>.

341. Smith DK, Cmelak A, Niermann K, et al. Preventive use of gabapentin to decrease pain and systemic symptoms in patients with head and neck cancer undergoing chemoradiation. Head Neck 2020;42:3497-3505. Available at: <https://www.ncbi.nlm.nih.gov/pubmed/32770612>.

342. Hermann GM, Iovoli AJ, Platek AJ, et al. A single-institution, randomized, pilot study evaluating the efficacy of gabapentin and methadone for patients undergoing chemoradiation for head and neck squamous cell cancer. Cancer 2020;126:1480-1491. Available at: <https://www.ncbi.nlm.nih.gov/pubmed/31869451>.

343. Bossola M. Nutritional interventions in head and neck cancer patients undergoing chemoradiotherapy: a narrative review. Nutrients 2015;7:265-276. Available at: <https://www.ncbi.nlm.nih.gov/pubmed/25569622>.

344. Talwar B, Donnelly R, Skelly R, Donaldson M. Nutritional management in head and neck cancer: United Kingdom National Multidisciplinary Guidelines. J Laryngol Otol 2016;130:S32-S40. Available at: <https://www.ncbi.nlm.nih.gov/pubmed/27841109>.

345. Sachdev S, Refaat T, Bacchus ID, et al. Age most significant predictor of requiring enteral feeding in head-and-neck cancer patients. Radiat Oncol 2015;10:93. Available at: <https://www.ncbi.nlm.nih.gov/pubmed/25896830>.

346. Koyfman SA, Adelstein DJ. Enteral feeding tubes in patients undergoing definitive chemoradiation therapy for head-and-neck cancer: a critical review. Int J Radiat Oncol Biol Phys 2012;84:581-589. Available at: <https://www.ncbi.nlm.nih.gov/pubmed/22857885>.

347. Walker MP, Wichman B, Cheng AL, et al. Impact of radiotherapy dose on dentition breakdown in head and neck cancer patients. Pract Radiat Oncol 2011;1:142-148. Available at: <http://www.ncbi.nlm.nih.gov/pubmed/21857887>.

348. Jensen SB, Pedersen AM, Vissink A, et al. A systematic review of salivary gland hypofunction and xerostomia induced by cancer therapies: prevalence, severity and impact on quality of life. Support Care Cancer





2010;18:1039-1060. Available at:

<http://www.ncbi.nlm.nih.gov/pubmed/20237805>.

349. Deng J, Jackson L, Epstein JB, et al. Dental demineralization and caries in patients with head and neck cancer. *Oral Oncol* 2015;51:824-831. Available at: <https://www.ncbi.nlm.nih.gov/pubmed/26198979>.

350. Lalla RV, Treister N, Sollecito T, et al. Oral complications at 6 months after radiation therapy for head and neck cancer. *Oral Dis* 2017;23:1134-1143. Available at: <https://www.ncbi.nlm.nih.gov/pubmed/28675770>.

351. Epstein JB, Barasch A. Oral and dental health in head and neck cancer patients. *Cancer Treat Res* 2018;174:43-57. Available at: <https://www.ncbi.nlm.nih.gov/pubmed/29435836>.

352. Duarte VM, Liu YF, Rafizadeh S, et al. Comparison of dental health of patients with head and neck cancer receiving IMRT vs conventional radiation. *Otolaryngol Head Neck Surg* 2014;150:81-86. Available at: <http://www.ncbi.nlm.nih.gov/pubmed/24145147>.

353. Murdoch-Kinch CA, Kim HM, Vineberg KA, et al. Dose-effect relationships for the submandibular salivary glands and implications for their sparing by intensity modulated radiotherapy. *Int J Radiat Oncol Biol Phys* 2008;72:373-382. Available at: <http://www.ncbi.nlm.nih.gov/pubmed/18337023>.

354. Little M, Schipper M, Feng FY, et al. Reducing xerostomia after chemo-IMRT for head-and-neck cancer: beyond sparing the parotid glands. *Int J Radiat Oncol Biol Phys* 2012;83:1007-1014. Available at: <http://www.ncbi.nlm.nih.gov/pubmed/22056067>.

355. Chao KS. Protection of salivary function by intensity-modulated radiation therapy in patients with head and neck cancer. *Semin Radiat Oncol* 2002;12:20-25. Available at: <http://www.ncbi.nlm.nih.gov/pubmed/11917280>.

356. Murdoch-Kinch CA, Zwetchkenbaum S. Dental management of the head and neck cancer patient treated with radiation therapy. *J Mich Dent*

Assoc 2011;93:28-37. Available at:

<http://www.ncbi.nlm.nih.gov/pubmed/21888251>.

357. Studer G, Glanzmann C, Studer SP, et al. Risk-adapted dental care prior to intensity-modulated radiotherapy (IMRT). *Schweiz Monatsschr Zahnmed* 2011;121:216-229. Available at: <http://www.ncbi.nlm.nih.gov/pubmed/21534021>.

358. Ben-David MA, Diamante M, Radawski JD, et al. Lack of osteoradionecrosis of the mandible after intensity-modulated radiotherapy for head and neck cancer: likely contributions of both dental care and improved dose distributions. *Int J Radiat Oncol Biol Phys* 2007;68:396-402. Available at: <http://www.ncbi.nlm.nih.gov/pubmed/17321069>.

359. Thariat J, Ramus L, Darcourt V, et al. Compliance with fluoride custom trays in irradiated head and neck cancer patients. *Support Care Cancer* 2012;20:1811-1814. Available at: <http://www.ncbi.nlm.nih.gov/pubmed/21947441>.

360. Chang DT, Sandow PR, Morris CG, et al. Do pre-irradiation dental extractions reduce the risk of osteoradionecrosis of the mandible? *Head Neck* 2007;29:528-536. Available at: <http://www.ncbi.nlm.nih.gov/pubmed/17230555>.

361. Gomez DR, Estilo CL, Wolden SL, et al. Correlation of osteoradionecrosis and dental events with dosimetric parameters in intensity-modulated radiation therapy for head-and-neck cancer. *Int J Radiat Oncol Biol Phys* 2011;81:e207-213. Available at: <http://www.ncbi.nlm.nih.gov/pubmed/21570202>.

362. Lee IJ, Koom WS, Lee CG, et al. Risk factors and dose-effect relationship for mandibular osteoradionecrosis in oral and oropharyngeal cancer patients. *Int J Radiat Oncol Biol Phys* 2009;75:1084-1091. Available at: <http://www.ncbi.nlm.nih.gov/pubmed/19327914>.

363. O'Dell K, Sinha U. Osteoradionecrosis. *Oral Maxillofac Surg Clin North Am* 2011;23:455-464. Available at: <http://www.ncbi.nlm.nih.gov/pubmed/21798443>.





364. Gevorgyan A, Wong K, Poon I, et al. Osteoradionecrosis of the mandible: a case series at a single institution. *J Otolaryngol Head Neck Surg* 2013;42:46. Available at: <http://www.ncbi.nlm.nih.gov/pubmed/24025531>.

365. Jacobson AS, Buchbinder D, Hu K, Urken ML. Paradigm shifts in the management of osteoradionecrosis of the mandible. *Oral Oncol* 2010;46:795-801. Available at: <http://www.ncbi.nlm.nih.gov/pubmed/20843728>.

366. Oh HK, Chambers MS, Martin JW, et al. Osteoradionecrosis of the mandible: treatment outcomes and factors influencing the progress of osteoradionecrosis. *J Oral Maxillofac Surg* 2009;67:1378-1386. Available at: <http://www.ncbi.nlm.nih.gov/pubmed/19531406>.

367. Sohn HO, Park EY, Jung YS, et al. Effects of professional oral hygiene care in patients with head-and-neck cancer during radiotherapy: A randomized clinical trial. *Indian J Dent Res* 2018;29:700-704. Available at: <https://www.ncbi.nlm.nih.gov/pubmed/30588994>.

368. Schiodt M, Hermund NU. Management of oral disease prior to radiation therapy. *Support Care Cancer* 2002;10:40-43. Available at: <http://www.ncbi.nlm.nih.gov/pubmed/11777187>.

369. Rhodus NL, Bereuter J. Clinical evaluation of a commercially available oral moisturizer in relieving signs and symptoms of xerostomia in postirradiation head and neck cancer patients and patients with Sjogren's syndrome. *J Otolaryngol* 2000;29:28-34. Available at: <http://www.ncbi.nlm.nih.gov/pubmed/10709169>.

370. Singh ML, Papas AS. Long-term clinical observation of dental caries in salivary hypofunction patients using a supersaturated calcium-phosphate remineralizing rinse. *J Clin Dent* 2009;20:87-92. Available at: <https://www.ncbi.nlm.nih.gov/pubmed/19711609>.

371. Gorsky M, Epstein JB, Parry J, et al. The efficacy of pilocarpine and bethanechol upon saliva production in cancer patients with hyposalivation following radiation therapy. *Oral Surg Oral Med Oral Pathol Oral Radiol*

Endod 2004;97:190-195. Available at: <http://www.ncbi.nlm.nih.gov/pubmed/14970777>.

372. Dholam KP, Somani PP, Prabhu SD, Ambre SR. Effectiveness of fluoride varnish application as cariostatic and desensitizing agent in irradiated head and neck cancer patients. *Int J Dent* 2013;2013:824982. Available at: <http://www.ncbi.nlm.nih.gov/pubmed/23843793>.

373. Shulman DH, Shipman B, Willis FB. Treating trismus with dynamic splinting: a case report. *J Oral Sci* 2009;51:141-144. Available at: <http://www.ncbi.nlm.nih.gov/pubmed/19325212>.

374. Teguh DN, Levendag PC, Voet P, et al. Trismus in patients with oropharyngeal cancer: relationship with dose in structures of mastication apparatus. *Head Neck* 2008;30:622-630. Available at: <http://www.ncbi.nlm.nih.gov/pubmed/18213726>.

375. Papas A, Russell D, Singh M, et al. Caries clinical trial of a remineralising toothpaste in radiation patients. *Gerodontology* 2008;25:76-88. Available at: <http://www.ncbi.nlm.nih.gov/pubmed/18485139>.

376. Wu F, Weng S, Li C, et al. Submandibular gland transfer for the prevention of postradiation xerostomia in patients with head and neck cancer: a systematic review and meta-analysis. *ORL J Otorhinolaryngol Relat Spec* 2015;77:70-86. Available at: <https://www.ncbi.nlm.nih.gov/pubmed/25823449>.

377. Edge SB, Byrd DR, Compton CC, et al., eds. *AJCC Cancer Staging Manual* (ed 7th). New York: Springer; 2010.

378. Amin M, Edge S, Greene F, et al. *AJCC Cancer Staging Manual*, 8th ed. New York: Springer; 2017.

379. Hosni A, Chiu K, Huang SH, et al. Non-operative management for oral cavity carcinoma: definitive radiation therapy as a potential alternative treatment approach. *Radiother Oncol* 2020;154:70-75. Available at: <https://www.ncbi.nlm.nih.gov/pubmed/32861702>.





380. Fasnula AJ, Greene BH, Timmesfeld N, et al. A meta-analysis of the randomized controlled trials on elective neck dissection versus therapeutic neck dissection in oral cavity cancers with clinically node-negative neck. *Oral Oncol* 2011;47:320-324. Available at: <https://www.ncbi.nlm.nih.gov/pubmed/21459661>.

381. Bulsara VM, Worthington HV, Glenny AM, et al. Interventions for the treatment of oral and oropharyngeal cancers: surgical treatment. *Cochrane Database Syst Rev* 2018;12:CD006205. Available at: <https://www.ncbi.nlm.nih.gov/pubmed/30582609>.

382. Massey C, Dharmarajan A, Bannuru RR, Rebeiz E. Management of N0 neck in early oral squamous cell carcinoma: a systematic review and meta-analysis. *Laryngoscope* 2019;129:E284-E298. Available at: <https://www.ncbi.nlm.nih.gov/pubmed/30570760>.

383. Wermker K, Belok F, Schipmann S, et al. Prediction model for lymph node metastasis and recommendations for elective neck dissection in lip cancer. *J Craniomaxillofac Surg* 2015;43:545-552. Available at: <https://www.ncbi.nlm.nih.gov/pubmed/25753473>.

384. Alkureishi LW, Ross GL, Shoaib T, et al. Sentinel node biopsy in head and neck squamous cell cancer: 5-year follow-up of a European multicenter trial. *Ann Surg Oncol* 2010;17:2459-2464. Available at: <http://www.ncbi.nlm.nih.gov/pubmed/20552410>.

385. Civantos FJ, Zitsch RP, Schuller DE, et al. Sentinel lymph node biopsy accurately stages the regional lymph nodes for T1-T2 oral squamous cell carcinomas: results of a prospective multi-institutional trial. *J Clin Oncol* 2010;28:1395-1400. Available at: <http://www.ncbi.nlm.nih.gov/pubmed/20142602>.

386. Govers TM, Hannink G, Merks MA, et al. Sentinel node biopsy for squamous cell carcinoma of the oral cavity and oropharynx: a diagnostic meta-analysis. *Oral Oncol* 2013;49:726-732. Available at: <http://www.ncbi.nlm.nih.gov/pubmed/23680537>.

387. Samant S. Sentinel node biopsy as an alternative to elective neck dissection for staging of early oral carcinoma. *Head Neck* 2014;36:241-246. Available at: <http://www.ncbi.nlm.nih.gov/pubmed/23729239>.

388. Broglie MA, Haerle SK, Huber GF, et al. Occult metastases detected by sentinel node biopsy in patients with early oral and oropharyngeal squamous cell carcinomas: impact on survival. *Head Neck* 2013;35:660-666. Available at: <http://www.ncbi.nlm.nih.gov/pubmed/22605675>.

389. Kovacs AF, Stefenelli U, Seitz O, et al. Positive sentinel lymph nodes are a negative prognostic factor for survival in T1-2 oral/oropharyngeal cancer—a long-term study on 103 patients. *Ann Surg Oncol* 2009;16:233-239. Available at: <http://www.ncbi.nlm.nih.gov/pubmed/18825461>.

390. Pezier T, Nixon IJ, Gurney B, et al. Sentinel lymph node biopsy for T1/T2 oral cavity squamous cell carcinoma—a prospective case series. *Ann Surg Oncol* 2012;19:3528-3533. Available at: <http://www.ncbi.nlm.nih.gov/pubmed/22411202>.

391. Chone CT, Magalhes RS, Etchehebere E, et al. Predictive value of sentinel node biopsy in head and neck cancer. *Acta Otolaryngol* 2008;128:920-924. Available at: <https://www.ncbi.nlm.nih.gov/pubmed/18607941>.

392. Hokkam E, Gomaa A, Rifaat M, et al. The role of sentinel lymph-node biopsy in managing lip squamous cell carcinoma patients without clinical evidence of nodal metastasis. *Gulf J Oncolog* 2013;1:57-62. Available at: <https://www.ncbi.nlm.nih.gov/pubmed/23996868>.

393. Sollamo EM, Ilmonen SK, Virolainen MS, Suominen SH. Sentinel lymph node biopsy in cN0 squamous cell carcinoma of the lip: A retrospective study. *Head Neck* 2016;38 Suppl 1:E1375-1380. Available at: <https://www.ncbi.nlm.nih.gov/pubmed/26514547>.

394. Kim DH, Kim Y, Kim SW, Hwang SH. Usefulness of sentinel lymph node biopsy for oral cancer: a systematic review and meta-analysis. *Laryngoscope* 2021;131:E459-E465. Available at: <https://www.ncbi.nlm.nih.gov/pubmed/32401367>.





395. Garrel R, Poissonnet G, Moya Plana A, et al. Equivalence randomized trial to compare treatment on the basis of sentinel node biopsy versus neck node dissection in operable T1-T2N0 oral and oropharyngeal cancer. *J Clin Oncol* 2020;38:4010-4018. Available at: <https://www.ncbi.nlm.nih.gov/pubmed/33052754>.

396. Agrawal A, Civantos FJ, Brumund KT, et al. [(99m)Tc]Tilmanocept accurately detects sentinel lymph nodes and predicts node pathology status in patients with oral squamous cell carcinoma of the head and neck: results of a phase III multi-institutional trial. *Ann Surg Oncol* 2015;22:3708-3715. Available at: <https://www.ncbi.nlm.nih.gov/pubmed/25670018>.

397. Marciniow AM, Hall N, Byrum E, et al. Use of a novel receptor-targeted (CD206) radiotracer, 99mTc-tilmanocept, and SPECT/CT for sentinel lymph node detection in oral cavity squamous cell carcinoma: initial institutional report in an ongoing phase 3 study. *JAMA Otolaryngol Head Neck Surg* 2013;139:895-902. Available at: <https://www.ncbi.nlm.nih.gov/pubmed/24051744>.

398. Nag S, Cano ER, Demanes DJ, et al. The American Brachytherapy Society recommendations for high-dose-rate brachytherapy for head-and-neck carcinoma. *Int J Radiat Oncol Biol Phys* 2001;50:1190-1198. Available at: <http://www.ncbi.nlm.nih.gov/pubmed/11483328>.

399. Mazon JJ, Ardiet JM, Haie-Meder C, et al. GEC-ESTRO recommendations for brachytherapy for head and neck squamous cell carcinomas. *Radiother Oncol* 2009;91:150-156. Available at: <http://www.ncbi.nlm.nih.gov/pubmed/19329209>.

400. Branstetter BF, Blodgett TM, Zimmer LA, et al. Head and neck malignancy: is PET/CT more accurate than PET or CT alone? *Radiology* 2005;235:580-586. Available at: <http://www.ncbi.nlm.nih.gov/pubmed/15858097>.

401. Weinberger PM, Yu Z, Haffty BG, et al. Molecular classification identifies a subset of human papillomavirus--associated oropharyngeal cancers with favorable prognosis. *J Clin Oncol* 2006;24:736-747. Available at: <https://www.ncbi.nlm.nih.gov/pubmed/16401683>.

402. Cantley RL, Gabrielli E, Montebelli F, et al. Ancillary studies in determining human papillomavirus status of squamous cell carcinoma of the oropharynx: a review. *Patholog Res Int* 2011;2011:138469. Available at: <https://www.ncbi.nlm.nih.gov/pubmed/21772959>.

403. Prigge ES, Arbyn M, von Knebel Doeberitz M, Reuschenbach M. Diagnostic accuracy of p16INK4a immunohistochemistry in oropharyngeal squamous cell carcinomas: A systematic review and meta-analysis. *Int J Cancer* 2017;140:1186-1198. Available at: <https://www.ncbi.nlm.nih.gov/pubmed/27859245>.

404. Lang Kuhs KA, Wood CB, Wiggleton J, et al. Transcervical sonography and human papillomavirus 16 E6 antibodies are sensitive for the detection of oropharyngeal cancer. *Cancer* 2020;126:2658-2665. Available at: <https://www.ncbi.nlm.nih.gov/pubmed/32129894>.

405. Singhi AD, Westra WH. Comparison of human papillomavirus in situ hybridization and p16 immunohistochemistry in the detection of human papillomavirus-associated head and neck cancer based on a prospective clinical experience. *Cancer* 2010;116:2166-2173. Available at: <https://www.ncbi.nlm.nih.gov/pubmed/20186832>.

406. Thavaraj S, Stokes A, Guerra E, et al. Evaluation of human papillomavirus testing for squamous cell carcinoma of the tonsil in clinical practice. *J Clin Pathol* 2011;64:308-312. Available at: <https://www.ncbi.nlm.nih.gov/pubmed/21345874>.

407. Begum S, Gillison ML, Nicol TL, Westra WH. Detection of human papillomavirus-16 in fine-needle aspirates to determine tumor origin in patients with metastatic squamous cell carcinoma of the head and neck. *Clin Cancer Res* 2007;13:1186-1191. Available at: <http://www.ncbi.nlm.nih.gov/pubmed/17317828>.

408. Lewis JS, Jr., Beadle B, Bishop JA, et al. Human papillomavirus testing in head and neck carcinomas: guideline from the College of American Pathologists. *Arch Pathol Lab Med* 2018;142:559-597. Available at: <https://www.ncbi.nlm.nih.gov/pubmed/29251996>.





409. Prabhu RS, Magliocca KR, Hanasoge S, et al. Accuracy of computed tomography for predicting pathologic nodal extracapsular extension in patients with head-and-neck cancer undergoing initial surgical resection. *Int J Radiat Oncol Biol Phys* 2014;88:122-129. Available at: <https://www.ncbi.nlm.nih.gov/pubmed/24331658>.

410. O'Sullivan B, Huang SH, Su J, et al. Development and validation of a staging system for HPV-related oropharyngeal cancer by the International Collaboration on Oropharyngeal cancer Network for Staging (ICON-S): a multicentre cohort study. *Lancet Oncol* 2016;17:440-451. Available at: <https://www.ncbi.nlm.nih.gov/pubmed/26936027>.

411. Haughey BH, Sinha P, Kallogjeri D, et al. Pathology-based staging for HPV-positive squamous carcinoma of the oropharynx. *Oral Oncol* 2016;62:11-19. Available at: <https://www.ncbi.nlm.nih.gov/pubmed/27865363>.

412. Kaczmar JM, Tan KS, Heitjan DF, et al. HPV-related oropharyngeal cancer: Risk factors for treatment failure in patients managed with primary transoral robotic surgery. *Head Neck* 2016;38:59-65. Available at: <https://www.ncbi.nlm.nih.gov/pubmed/25197014>.

413. Dahlstrom KR, Garden AS, William WN, Jr., et al. Proposed staging system for patients with HPV-related oropharyngeal cancer based on nasopharyngeal cancer N categories. *J Clin Oncol* 2016;34:1848-1854. Available at: <http://www.ncbi.nlm.nih.gov/pubmed/26884553>.

414. Gillison ML. Human papillomavirus and oropharyngeal cancer stage. *J Clin Oncol* 2016;34:1833-1835. Available at: <https://www.ncbi.nlm.nih.gov/pubmed/27114590>.

415. Mehra R, Ang KK, Burtness B. Management of human papillomavirus-positive and human papillomavirus-negative head and neck cancer. *Semin Radiat Oncol* 2012;22:194-197. Available at: <http://www.ncbi.nlm.nih.gov/pubmed/22687943>.

416. Psyrri A, Rampias T, Vermorken JB. The current and future impact of human papillomavirus on treatment of squamous cell carcinoma of the

head and neck. *Ann Oncol* 2014;25:2101-2115. Available at: <http://www.ncbi.nlm.nih.gov/pubmed/25057165>.

417. Mehanna H. Update on de-intensification and intensification studies in HPV. *Recent Results Cancer Res* 2017;206:251-256. Available at: <https://www.ncbi.nlm.nih.gov/pubmed/27699545>.

418. Mehanna H, Rischin D, Wong SJ, et al. De-escalation after DE-ESCALATE and RTOG 1016: a Head and Neck Cancer InterGroup Framework for future de-escalation studies. *J Clin Oncol* 2020;38:2552-2557. Available at: <https://www.ncbi.nlm.nih.gov/pubmed/32496903>.

419. Quon H, Forastiere AA. Controversies in treatment deintensification of human papillomavirus-associated oropharyngeal carcinomas: should we, how should we, and for whom? *J Clin Oncol* 2013;31:520-522. Available at: <http://www.ncbi.nlm.nih.gov/pubmed/23295808>.

420. Masterson L, Moualed D, Masood A, et al. De-escalation treatment protocols for human papillomavirus-associated oropharyngeal squamous cell carcinoma. *Cochrane Database Syst Rev* 2014;2:CD010271. Available at: <http://www.ncbi.nlm.nih.gov/pubmed/24532092>.

421. Kofler B, Laban S, Busch CJ, et al. New treatment strategies for HPV-positive head and neck cancer. *Eur Arch Otorhinolaryngol* 2014;271:1861-1867. Available at: <https://www.ncbi.nlm.nih.gov/pubmed/23934317>.

422. Hinni ML, Zarka MA, Hoxworth JM. Margin mapping in transoral surgery for head and neck cancer. *Laryngoscope* 2013;123:1190-1198. Available at: <http://www.ncbi.nlm.nih.gov/pubmed/23382042>.

423. Cracchiolo JR, Baxi SS, Morris LG, et al. Increase in primary surgical treatment of T1 and T2 oropharyngeal squamous cell carcinoma and rates of adverse pathologic features: National Cancer Data Base. *Cancer* 2016;122:1523-1532. Available at: <http://www.ncbi.nlm.nih.gov/pubmed/26970050>.

424. Nichols AC, Theurer J, Prisman E, et al. Radiotherapy versus transoral robotic surgery and neck dissection for oropharyngeal squamous





cell carcinoma (ORATOR): an open-label, phase 2, randomised trial. *Lancet Oncol* 2019;20:1349-1359. Available at:

<https://www.ncbi.nlm.nih.gov/pubmed/31416685>.

425. Nichols AC, Theurer J, Prisman E, et al. Randomized trial of radiotherapy versus transoral robotic surgery for oropharyngeal squamous cell carcinoma: long-term results of the ORATOR trial. *J Clin Oncol* 2022;40:866-875. Available at:

<https://www.ncbi.nlm.nih.gov/pubmed/34995124>.

426. Palma D, Nichols A. A phase II randomized trial of treatment de-escalation for HPV associated oropharyngeal squamous cell carcinoma: radiotherapy vs. trans-oral surgery (ORATOR 2). *ASTRO 2021*. Available at:

https://www.astro.org/ASTRO/media/ASTRO/Meetings%20and%20Education/PDFs/AM21/ROB27268_HR.PDF.

427. Marur S, Li S, Cmelak AJ, et al. E1308: phase II trial of induction chemotherapy followed by reduced-dose radiation and weekly cetuximab in patients with HPV-associated resectable squamous cell carcinoma of the oropharynx- ECOG-ACRIN Cancer Research Group. *J Clin Oncol* 2017;35:490-497. Available at:

<https://www.ncbi.nlm.nih.gov/pubmed/28029303>.

428. Chen AM, Felix C, Wang PC, et al. Reduced-dose radiotherapy for human papillomavirus-associated squamous-cell carcinoma of the oropharynx: a single-arm, phase 2 study. *Lancet Oncol* 2017;18:803-811. Available at: <https://www.ncbi.nlm.nih.gov/pubmed/28434660>.

429. Chera BS, Amdur RJ, Tepper JE, et al. Mature results of a prospective study of deintensified chemoradiotherapy for low-risk human papillomavirus-associated oropharyngeal squamous cell carcinoma. *Cancer* 2018;124:2347-2354. Available at:

<https://www.ncbi.nlm.nih.gov/pubmed/29579339>.

430. Chera BS, Amdur RJ, Green R, et al. Phase II trial of de-intensified chemoradiotherapy for human papillomavirus-associated oropharyngeal squamous cell carcinoma. *J Clin Oncol* 2019;37:2661-2669. Available at:

<https://www.ncbi.nlm.nih.gov/pubmed/31411949>.

431. Ma DJ, Price KA, Moore EJ, et al. Phase II evaluation of aggressive dose de-escalation for adjuvant chemoradiotherapy in human papillomavirus-associated oropharynx squamous cell carcinoma. *J Clin Oncol* 2019;37:1909-1918. Available at:

<https://www.ncbi.nlm.nih.gov/pubmed/31163012>.

432. Yom SS, Torres-Saavedra P, Caudell JJ, et al. Reduced-dose radiation therapy for HPV-associated oropharyngeal carcinoma (NRG Oncology HN002). *J Clin Oncol* 2021;39:956-965. Available at:

<https://www.ncbi.nlm.nih.gov/pubmed/33507809>.

433. Hegde JV, Shaverdian N, Daly ME, et al. Patient-reported quality-of-life outcomes after de-escalated chemoradiation for human papillomavirus-positive oropharyngeal carcinoma: findings from a phase 2 trial. *Cancer* 2018;124:521-529. Available at:

<https://www.ncbi.nlm.nih.gov/pubmed/29044458>.

434. Ferris RL, Flamand Y, Weinstein GS, et al. Phase II randomized trial of transoral surgery and low-dose intensity modulated radiation therapy in resectable p16+ locally advanced oropharynx cancer: an ECOG-ACRIN Cancer Research Group Trial (E3311). *J Clin Oncol* 2022;40:138-149. Available at:

<https://www.ncbi.nlm.nih.gov/pubmed/34699271>.

435. Iyer NG, Dogan S, Palmer F, et al. Detailed analysis of clinicopathologic factors demonstrate distinct difference in outcome and prognostic factors between surgically treated HPV-positive and negative oropharyngeal cancer. *Ann Surg Oncol* 2015;22:4411-4421. Available at:

<https://www.ncbi.nlm.nih.gov/pubmed/25801358>.

436. Maxwell JH, Ferris RL, Gooding W, et al. Extracapsular spread in head and neck carcinoma: impact of site and human papillomavirus status. *Cancer* 2013;119:3302-3308. Available at:

<https://www.ncbi.nlm.nih.gov/pubmed/23797868>.

437. Sinha P, Kallogjeri D, Gay H, et al. High metastatic node number, not extracapsular spread or N-classification is a node-related prognosticator in transorally-resected, neck-dissected p16-positive oropharynx cancer. *Oral Oncol* 2015;51:514-520. Available at:

<https://www.ncbi.nlm.nih.gov/pubmed/25771076>.





438. An Y, Park HS, Kelly JR, et al. The prognostic value of extranodal extension in human papillomavirus-associated oropharyngeal squamous cell carcinoma. *Cancer* 2017;123:2762-2772. Available at: <https://www.ncbi.nlm.nih.gov/pubmed/28323338>.

439. Haughey BH, Sinha P. Prognostic factors and survival unique to surgically treated p16+ oropharyngeal cancer. *Laryngoscope* 2012;122 Suppl 2:S13-33. Available at: <https://www.ncbi.nlm.nih.gov/pubmed/22926949>.

440. Freitag J, Wald T, Kuhnt T, et al. Extracapsular extension of neck nodes and absence of human papillomavirus 16-DNA are predictors of impaired survival in p16-positive oropharyngeal squamous cell carcinoma. *Cancer* 2020;126:1856-1872. Available at: <https://www.ncbi.nlm.nih.gov/pubmed/32032442>.

441. Zumsteg ZS, Kim S, David JM, et al. Impact of concomitant chemoradiation on survival for patients with T1-2N1 head and neck cancer. *Cancer* 2017;123:1555-1565. Available at: <https://www.ncbi.nlm.nih.gov/pubmed/28001302>.

442. Yoshida EJ, Luu M, Mallen-St Clair J, et al. Stage I HPV-positive oropharyngeal cancer: should all patients receive similar treatments? *Cancer* 2020;126:58-66. Available at: <https://www.ncbi.nlm.nih.gov/pubmed/31536144>.

443. Haughey BH, Hinni ML, Salassa JR, et al. Transoral laser microsurgery as primary treatment for advanced-stage oropharyngeal cancer: a United States multicenter study. *Head Neck* 2011;33:1683-1694. Available at: <http://www.ncbi.nlm.nih.gov/pubmed/21284056>.

444. Garden AS, Kies MS, Morrison WH, et al. Outcomes and patterns of care of patients with locally advanced oropharyngeal carcinoma treated in the early 21st century. *Radiat Oncol* 2013;8:21. Available at: <http://www.ncbi.nlm.nih.gov/pubmed/23360540>.

445. Al-Mamgani A, Van Rooij P, Tans L, et al. Toxicity and outcome of intensity-modulated radiotherapy versus 3-dimensional conformal radiotherapy for oropharyngeal cancer: a matched-pair analysis. *Technol*

Cancer Res Treat 2013;12:123-130. Available at: <http://www.ncbi.nlm.nih.gov/pubmed/23098281>.

446. Deschuymer S, Nevens D, Duprez F, et al. Randomized clinical trial on reduction of radiotherapy dose to the elective neck in head and neck squamous cell carcinoma; update of the long-term tumor outcome. *Radiother Oncol* 2020;143:24-29. Available at: <https://www.ncbi.nlm.nih.gov/pubmed/32044165>.

447. Lefebvre JL, Rolland F, Tesselaar M, et al. Phase 3 randomized trial on larynx preservation comparing sequential vs alternating chemotherapy and radiotherapy. *J Natl Cancer Inst* 2009;101:142-152. Available at: <http://www.ncbi.nlm.nih.gov/pubmed/19176454>.

448. Henriques De Figueiredo B, Fortpied C, Menis J, et al. Long-term update of the 24954 EORTC phase III trial on larynx preservation. *Eur J Cancer* 2016;65:109-112. Available at: <https://www.ncbi.nlm.nih.gov/pubmed/27494036/>.

449. Bray F, Ferlay J, Soerjomataram I, et al. Global cancer statistics 2018: GLOBOCAN estimates of incidence and mortality worldwide for 36 cancers in 185 countries. *CA Cancer J Clin* 2018;68:394-424. Available at: <https://www.ncbi.nlm.nih.gov/pubmed/30207593>.

450. Chang ET, Adami HO. The enigmatic epidemiology of nasopharyngeal carcinoma. *Cancer Epidemiol Biomarkers Prev* 2006;15:1765-1777. Available at: <https://www.ncbi.nlm.nih.gov/pubmed/17035381>.

451. Chen W, Zheng R, Baade PD, et al. Cancer statistics in China, 2015. *CA Cancer J Clin* 2016;66:115-132. Available at: <https://www.ncbi.nlm.nih.gov/pubmed/26808342>.

452. Khor TH, Tan BC, Chua EJ, Chia KB. Distant metastases in nasopharyngeal carcinoma. *Clin Radiol* 1978;29:27-30. Available at: <https://www.ncbi.nlm.nih.gov/pubmed/624198>.

453. Lee AW, Ma BB, Ng WT, Chan AT. Management of nasopharyngeal carcinoma: current practice and future perspective. *J Clin Oncol*





2015;33:3356-3364. Available at:

<https://www.ncbi.nlm.nih.gov/pubmed/26351355>.

454. Dogan S, Hedberg ML, Ferris RL, et al. Human papillomavirus and Epstein-Barr virus in nasopharyngeal carcinoma in a low-incidence population. *Head Neck* 2014;36:511-516. Available at:

<https://www.ncbi.nlm.nih.gov/pubmed/23780921>.

455. Robinson M, Suh YE, Paleri V, et al. Oncogenic human papillomavirus-associated nasopharyngeal carcinoma: an observational study of correlation with ethnicity, histological subtype and outcome in a UK population. *Infect Agent Cancer* 2013;8:30. Available at:

<https://www.ncbi.nlm.nih.gov/pubmed/23938045>.

456. Stenmark MH, McHugh JB, Schipper M, et al. Nonendemic HPV-positive nasopharyngeal carcinoma: association with poor prognosis. *Int J Radiat Oncol Biol Phys* 2014;88:580-588. Available at:

<https://www.ncbi.nlm.nih.gov/pubmed/24521676>.

457. Chua MLK, Wee JTS, Hui EP, Chan ATC. Nasopharyngeal carcinoma. *Lancet* 2016;387:1012-1024. Available at:

<https://www.ncbi.nlm.nih.gov/pubmed/26321262>.

458. Pathmanathan R, Prasad U, Sadler R, et al. Clonal proliferations of cells infected with Epstein-Barr virus in preinvasive lesions related to nasopharyngeal carcinoma. *N Engl J Med* 1995;333:693-698. Available at:

<https://www.ncbi.nlm.nih.gov/pubmed/7637746>.

459. Lewis JS, Jr., Chernock RD. Human papillomavirus and Epstein Barr virus in head and neck carcinomas: suggestions for the new WHO classification. *Head Neck Pathol* 2014;8:50-58. Available at:

<https://www.ncbi.nlm.nih.gov/pubmed/24595417>.

460. Banko AV, Lazarevic IB, Folic MM, et al. Characterization of the variability of Epstein-Barr virus genes in nasopharyngeal biopsies: potential predictors for carcinoma progression. *PLoS One* 2016;11:e0153498. Available at:

<https://www.ncbi.nlm.nih.gov/pubmed/27071030>.

461. Gulley ML, Tang W. Laboratory assays for Epstein-Barr virus-related disease. *J Mol Diagn* 2008;10:279-292. Available at:

<https://www.ncbi.nlm.nih.gov/pubmed/18556771>.

462. Zeng Z, Fan S, Zhang X, et al. Epstein-Barr virus-encoded small RNA 1 (EBER-1) could predict good prognosis in nasopharyngeal carcinoma. *Clin Transl Oncol* 2016;18:206-211. Available at:

<https://www.ncbi.nlm.nih.gov/pubmed/26260913>.

463. Jeon YK, Lee BY, Kim JE, et al. Molecular characterization of Epstein-Barr virus and oncoprotein expression in nasopharyngeal carcinoma in Korea. *Head Neck* 2004;26:573-583. Available at:

<https://www.ncbi.nlm.nih.gov/pubmed/15229899>.

464. Gulley ML. Molecular diagnosis of Epstein-Barr virus-related diseases. *J Mol Diagn* 2001;3:1-10. Available at:

<https://www.ncbi.nlm.nih.gov/pubmed/11227065>.

465. Fung SY, Lam JW, Chan KC. Clinical utility of circulating Epstein-Barr virus DNA analysis for the management of nasopharyngeal carcinoma. *Chin Clin Oncol* 2016;5:18. Available at:

<https://www.ncbi.nlm.nih.gov/pubmed/27121878>.

466. Kimura H, Ito Y, Suzuki R, Nishiyama Y. Measuring Epstein-Barr virus (EBV) load: the significance and application for each EBV-associated disease. *Rev Med Virol* 2008;18:305-319. Available at:

<https://www.ncbi.nlm.nih.gov/pubmed/18494041>.

467. Lin JC, Wang WY, Chen KY, et al. Quantification of plasma Epstein-Barr virus DNA in patients with advanced nasopharyngeal carcinoma. *N Engl J Med* 2004;350:2461-2470. Available at:

<https://www.ncbi.nlm.nih.gov/pubmed/15190138>.

468. Lin JC, Wang WY, Liang WM, et al. Long-term prognostic effects of plasma Epstein-Barr virus DNA by minor groove binder-probe real-time quantitative PCR on nasopharyngeal carcinoma patients receiving concurrent chemoradiotherapy. *Int J Radiat Oncol Biol Phys* 2007;68:1342-1348. Available at:

<https://www.ncbi.nlm.nih.gov/pubmed/17449194>.





469. Prayongrat A, Chakkabat C, Kannarunimit D, et al. Prevalence and significance of plasma Epstein-Barr Virus DNA level in nasopharyngeal carcinoma. *J Radiat Res* 2017;58:509-516. Available at: <https://www.ncbi.nlm.nih.gov/pubmed/28204596>.

470. Jin YN, Yao JJ, Zhang F, et al. Is pretreatment Epstein-Barr virus DNA still associated with 6-year survival outcomes in locoregionally advanced nasopharyngeal carcinoma? *J Cancer* 2017;8:976-982. Available at: <https://www.ncbi.nlm.nih.gov/pubmed/28529609>.

471. Leung SF, Chan AT, Zee B, et al. Pretherapy quantitative measurement of circulating Epstein-Barr virus DNA is predictive of posttherapy distant failure in patients with early-stage nasopharyngeal carcinoma of undifferentiated type. *Cancer* 2003;98:288-291. Available at: <https://www.ncbi.nlm.nih.gov/pubmed/12872347>.

472. Leung SF, Chan KC, Ma BB, et al. Plasma Epstein-Barr viral DNA load at midpoint of radiotherapy course predicts outcome in advanced-stage nasopharyngeal carcinoma. *Ann Oncol* 2014;25:1204-1208. Available at: <https://www.ncbi.nlm.nih.gov/pubmed/24638904>.

473. Zhang W, Chen Y, Chen L, et al. The clinical utility of plasma Epstein-Barr virus DNA assays in nasopharyngeal carcinoma: the dawn of a new era?: a systematic review and meta-analysis of 7836 cases. *Medicine (Baltimore)* 2015;94:e845. Available at: <https://www.ncbi.nlm.nih.gov/pubmed/25997061>.

474. Liu LT, Tang LQ, Chen QY, et al. The prognostic value of plasma Epstein-Barr viral DNA and tumor response to neoadjuvant chemotherapy in advanced-stage nasopharyngeal carcinoma. *Int J Radiat Oncol Biol Phys* 2015;93:862-869. Available at: <https://www.ncbi.nlm.nih.gov/pubmed/26530755>.

475. Chan ATC, Hui EP, Ngan RKC, et al. Analysis of plasma Epstein-Barr virus DNA in nasopharyngeal cancer after chemoradiation to identify high-risk patients for adjuvant chemotherapy: a randomized controlled trial. *J Clin Oncol* 2018;JCO2018777847. Available at: <https://www.ncbi.nlm.nih.gov/pubmed/29989858>.

476. Liang Y, Li J, Li Q, et al. Plasma protein-based signature predicts distant metastasis and induction chemotherapy benefit in nasopharyngeal carcinoma. *Theranostics* 2020;10:9767-9778. Available at: <https://www.ncbi.nlm.nih.gov/pubmed/32863958>.

477. Wang WY, Twu CW, Chen HH, et al. Plasma EBV DNA clearance rate as a novel prognostic marker for metastatic/recurrent nasopharyngeal carcinoma. *Clin Cancer Res* 2010;16:1016-1024. Available at: <https://www.ncbi.nlm.nih.gov/pubmed/20103659>.

478. al-Sarraf M, Pajak TF, Cooper JS, et al. Chemo-radiotherapy in patients with locally advanced nasopharyngeal carcinoma: a radiation therapy oncology group study. *J Clin Oncol* 1990;8:1342-1351. Available at: <https://www.ncbi.nlm.nih.gov/pubmed/2199621>.

479. Chan AT, Leung SF, Ngan RK, et al. Overall survival after concurrent cisplatin-radiotherapy compared with radiotherapy alone in locoregionally advanced nasopharyngeal carcinoma. *J Natl Cancer Inst* 2005;97:536-539. Available at: <http://www.ncbi.nlm.nih.gov/pubmed/15812080>.

480. Lin JC, Jan JS, Hsu CY, et al. Phase III study of concurrent chemoradiotherapy versus radiotherapy alone for advanced nasopharyngeal carcinoma: positive effect on overall and progression-free survival. *J Clin Oncol* 2003;21:631-637. Available at: <https://www.ncbi.nlm.nih.gov/pubmed/12586799>.

481. Wee J, Tan EH, Tai BC, et al. Randomized trial of radiotherapy versus concurrent chemoradiotherapy followed by adjuvant chemotherapy in patients with American Joint Committee on Cancer/International Union against cancer stage III and IV nasopharyngeal cancer of the endemic variety. *J Clin Oncol* 2005;23:6730-6738. Available at: <http://www.ncbi.nlm.nih.gov/pubmed/16170180>.

482. Lee AWM, Tung SY, Ng WT, et al. A multicenter, phase 3, randomized trial of concurrent chemoradiotherapy plus adjuvant chemotherapy versus radiotherapy alone in patients with regionally advanced nasopharyngeal carcinoma: 10-year outcomes for efficacy and toxicity. *Cancer* 2017;123:4147-4157. Available at: <https://www.ncbi.nlm.nih.gov/pubmed/28662313>.





483. Chen L, Hu CS, Chen XZ, et al. Concurrent chemoradiotherapy plus adjuvant chemotherapy versus concurrent chemoradiotherapy alone in patients with locoregionally advanced nasopharyngeal carcinoma: a phase 3 multicentre randomised controlled trial. *Lancet Oncol* 2012;13:163-171. Available at: <http://www.ncbi.nlm.nih.gov/pubmed/22154591>.

484. Wang S, Li S, Shen L. Combined chemoradiation vs radiation therapy alone in stage-II nasopharyngeal carcinoma: A meta-analysis of the published literature. *Curr Probl Cancer* 2018;42:302-318. Available at: <https://www.ncbi.nlm.nih.gov/pubmed/29759802>.

485. Liu F, Jin T, Liu L, et al. The role of concurrent chemotherapy for stage II nasopharyngeal carcinoma in the intensity-modulated radiotherapy era: a systematic review and meta-analysis. *PLoS One* 2018;13:e0194733. Available at: <https://www.ncbi.nlm.nih.gov/pubmed/29566078>.

486. Xu C, Zhang LH, Chen YP, et al. Chemoradiotherapy versus radiotherapy alone in stage II nasopharyngeal carcinoma: a systemic review and meta-analysis of 2138 patients. *J Cancer* 2017;8:287-297. Available at: <https://www.ncbi.nlm.nih.gov/pubmed/28243333>.

487. Huang X, Chen X, Zhao C, et al. Adding concurrent chemotherapy to intensity-modulated radiotherapy does not improve treatment outcomes for stage II nasopharyngeal carcinoma: a phase 2 multicenter clinical trial. *Front Oncol* 2020;10:1314. Available at: <https://www.ncbi.nlm.nih.gov/pubmed/32850414>.

488. Blanchard P, Lee A, Marguet S, et al. Chemotherapy and radiotherapy in nasopharyngeal carcinoma: an update of the MAC-NPC meta-analysis. *Lancet Oncol* 2015;16:645-655. Available at: <https://www.ncbi.nlm.nih.gov/pubmed/25957714>.

489. Ribassin-Majed L, Marguet S, Lee AWM, et al. What is the best treatment of locally advanced nasopharyngeal carcinoma? An individual patient data network meta-analysis. *J Clin Oncol* 2017;35:498-505. Available at: <https://www.ncbi.nlm.nih.gov/pubmed/27918720>.

490. Yang Q, Cao SM, Guo L, et al. Induction chemotherapy followed by concurrent chemoradiotherapy versus concurrent chemoradiotherapy alone in locoregionally advanced nasopharyngeal carcinoma: long-term results of a phase III multicentre randomised controlled trial. *Eur J Cancer* 2019;119:87-96. Available at: <https://www.ncbi.nlm.nih.gov/pubmed/31425966>.

491. Zhang Y, Chen L, Hu GQ, et al. Gemcitabine and cisplatin induction chemotherapy in nasopharyngeal carcinoma. *N Engl J Med* 2019;381:1124-1135. Available at: <https://www.ncbi.nlm.nih.gov/pubmed/31150573>.

492. Chen YP, Tang LL, Yang Q, et al. Induction chemotherapy plus concurrent chemoradiotherapy in endemic nasopharyngeal carcinoma: individual patient data pooled analysis of four randomized trials. *Clin Cancer Res* 2018;24:1824-1833. Available at: <https://www.ncbi.nlm.nih.gov/pubmed/29431618>.

493. Tan TH, Soon YY, Cheo T, et al. Induction chemotherapy for locally advanced nasopharyngeal carcinoma treated with concurrent chemoradiation: A systematic review and meta-analysis. *Radiother Oncol* 2018;129:10-17. Available at: <https://www.ncbi.nlm.nih.gov/pubmed/29555182>.

494. Wang P, Zhang M, Ke C, Cai C. The efficacy and toxicity of induction chemotherapy plus concurrent chemoradiotherapy in locoregionally advanced nasopharyngeal carcinoma: a meta-analysis of randomized controlled trials. *Medicine (Baltimore)* 2020;99:e19360. Available at: <https://www.ncbi.nlm.nih.gov/pubmed/32150078>.

495. Tang M, Jia Z, Zhang J. The evaluation of adding induction chemotherapy to concurrent chemoradiotherapy for locally advanced nasopharyngeal carcinoma: a meta-analysis. *Eur Arch Otorhinolaryngol* 2021;278:1545-1558. Available at: <https://www.ncbi.nlm.nih.gov/pubmed/32700235>.

496. You R, Cao YS, Huang PY, et al. The changing therapeutic role of chemo-radiotherapy for loco-regionally advanced nasopharyngeal carcinoma from two/three-dimensional radiotherapy to intensity-modulated





radiotherapy: a network meta-analysis. *Theranostics* 2017;7:4825-4835. Available at: <https://www.ncbi.nlm.nih.gov/pubmed/29187906>.

497. Lee AWM, Ngan RKC, Ng WT, et al. NPC-0501 trial on the value of changing chemoradiotherapy sequence, replacing 5-fluorouracil with capecitabine, and altering fractionation for patients with advanced nasopharyngeal carcinoma. *Cancer* 2020;126:3674-3688. Available at: <https://www.ncbi.nlm.nih.gov/pubmed/32497261>.

498. Chen YP, Ismaila N, Chua MLK, et al. Chemotherapy in combination with radiotherapy for definitive-intent treatment of stage II-IVA nasopharyngeal carcinoma: CSCO and ASCO Guideline. *J Clin Oncol* 2021;39:840-859. Available at: <https://www.ncbi.nlm.nih.gov/pubmed/33405943>.

499. Chen YP, Liu X, Zhou Q, et al. Metronomic capecitabine as adjuvant therapy in locoregionally advanced nasopharyngeal carcinoma: a multicentre, open-label, parallel-group, randomised, controlled, phase 3 trial. *Lancet* 2021;398:303-313. Available at: <https://www.ncbi.nlm.nih.gov/pubmed/34111416>.

500. Tang LL, Chen YP, Mao YP, et al. Validation of the 8th edition of the UICC/AJCC staging system for nasopharyngeal carcinoma from endemic areas in the intensity-modulated radiotherapy era. *J Natl Compr Canc Netw* 2017;15:913-919. Available at: <https://www.ncbi.nlm.nih.gov/pubmed/28687579>.

501. Guo R, Tang LL, Mao YP, et al. Proposed modifications and incorporation of plasma Epstein-Barr virus DNA improve the TNM staging system for Epstein-Barr virus-related nasopharyngeal carcinoma. *Cancer* 2019;125:79-89. Available at: <https://www.ncbi.nlm.nih.gov/pubmed/30351466>.

502. Sun Y, Li WF, Chen NY, et al. Induction chemotherapy plus concurrent chemoradiotherapy versus concurrent chemoradiotherapy alone in locoregionally advanced nasopharyngeal carcinoma: a phase 3, multicentre, randomised controlled trial. *Lancet Oncol* 2016;17:1509-1520. Available at: <https://www.ncbi.nlm.nih.gov/pubmed/27686945>.

503. Dechaphunkul T, Pruegsanusak K, Sangthawan D, Sunpaweravong P. Concurrent chemoradiotherapy with carboplatin followed by carboplatin and 5-fluorouracil in locally advanced nasopharyngeal carcinoma. *Head Neck Oncol* 2011;3:30. Available at: <http://www.ncbi.nlm.nih.gov/pubmed/21639934>.

504. Songthong A, Chakkabat C, Kannarunimit D, Lertbutsayanukul C. Efficacy of intensity-modulated radiotherapy with concurrent carboplatin in nasopharyngeal carcinoma. *Radiol Oncol* 2015;49:155-162. Available at: <https://www.ncbi.nlm.nih.gov/pubmed/26029027>.

505. Chitapanarux I, Lorvidhaya V, Kamnerdsupaphon P, et al. Chemoradiation comparing cisplatin versus carboplatin in locally advanced nasopharyngeal cancer: randomised, non-inferiority, open trial. *Eur J Cancer* 2007;43:1399-1406. Available at: <http://www.ncbi.nlm.nih.gov/pubmed/17467265>.

506. Rusthoven CG, Lanning RM, Jones BL, et al. Metastatic nasopharyngeal carcinoma: Patterns of care and survival for patients receiving chemotherapy with and without local radiotherapy. *Radiother Oncol* 2017;124:139-146. Available at: <https://www.ncbi.nlm.nih.gov/pubmed/28433411>.

507. Chua GWY, Chua ET. Long-term disease-free survival of a patient with oligometastatic nasopharyngeal carcinoma treated with radiotherapy alone. *Case Rep Oncol* 2018;11:392-398. Available at: <https://www.ncbi.nlm.nih.gov/pubmed/30022942>.

508. Ma J, Wen ZS, Lin P, et al. The results and prognosis of different treatment modalities for solitary metastatic lung tumor from nasopharyngeal carcinoma: a retrospective study of 105 cases. *Chin J Cancer* 2010;29:787-795. Available at: <https://www.ncbi.nlm.nih.gov/pubmed/20800020>.

509. You R, Liu YP, Huang PY, et al. Efficacy and safety of locoregional radiotherapy with chemotherapy vs chemotherapy alone in de novo metastatic nasopharyngeal carcinoma: a multicenter phase 3 randomized clinical trial. *JAMA Oncol* 2020;6:1345-1352. Available at: <https://www.ncbi.nlm.nih.gov/pubmed/32701129>.





510. Zhang L, Huang Y, Hong S, et al. Gemcitabine plus cisplatin versus fluorouracil plus cisplatin in recurrent or metastatic nasopharyngeal carcinoma: a multicentre, randomised, open-label, phase 3 trial. *Lancet* 2016;388:1883-1892. Available at:

<https://www.ncbi.nlm.nih.gov/pubmed/27567279>.

511. Hong S, Zhang Y, Yu G, et al. Gemcitabine plus cisplatin versus fluorouracil plus cisplatin as first-line therapy for recurrent or metastatic nasopharyngeal carcinoma: final overall survival analysis of GEM20110714 phase III study. *J Clin Oncol* 2021;39:3273-3282. Available at: <https://www.ncbi.nlm.nih.gov/pubmed/34379443>.

512. Samlowski WE, Moon J, Kuebler JP, et al. Evaluation of the combination of docetaxel/carboplatin in patients with metastatic or recurrent squamous cell carcinoma of the head and neck (SCCHN): a Southwest Oncology Group Phase II study. *Cancer Invest* 2007;25:182-188. Available at: <http://www.ncbi.nlm.nih.gov/pubmed/17530488>.

513. Gibson MK, Li Y, Murphy B, et al. Randomized phase III evaluation of cisplatin plus fluorouracil versus cisplatin plus paclitaxel in advanced head and neck cancer (E1395): an intergroup trial of the Eastern Cooperative Oncology Group. *J Clin Oncol* 2005;23:3562-3567. Available at: <http://www.ncbi.nlm.nih.gov/pubmed/15908667>.

514. Forastiere AA, Metch B, Schuller DE, et al. Randomized comparison of cisplatin plus fluorouracil and carboplatin plus fluorouracil versus methotrexate in advanced squamous-cell carcinoma of the head and neck: a Southwest Oncology Group study. *J Clin Oncol* 1992;10:1245-1251. Available at: <http://www.ncbi.nlm.nih.gov/pubmed/1634913>.

515. Chan ATC, Hsu M-M, Goh BC, et al. Multicenter, phase II study of cetuximab in combination with carboplatin in patients with recurrent or metastatic nasopharyngeal carcinoma. *J Clin Oncol* 2005;23:3568-3576. Available at: <http://www.ncbi.nlm.nih.gov/pubmed/15809453>.

516. Jin Y, Cai XY, Shi YX, et al. Comparison of five cisplatin-based regimens frequently used as the first-line protocols in metastatic nasopharyngeal carcinoma. *J Cancer Res Clin Oncol* 2012;138:1717-1725. Available at: <http://www.ncbi.nlm.nih.gov/pubmed/22684794>.

517. Jacobs C, Lyman G, Velez-Garcia E, et al. A phase III randomized study comparing cisplatin and fluorouracil as single agents and in combination for advanced squamous cell carcinoma of the head and neck. *J Clin Oncol* 1992;10:257-263. Available at:

<http://www.ncbi.nlm.nih.gov/pubmed/1732427>.

518. Burtneess B, Goldwasser MA, Flood W, et al. Phase III randomized trial of cisplatin plus placebo compared with cisplatin plus cetuximab in metastatic/recurrent head and neck cancer: an Eastern Cooperative Oncology Group study. *J Clin Oncol* 2005;23:8646-8654. Available at: <http://www.ncbi.nlm.nih.gov/pubmed/16314626>.

519. Grau JJ, Caballero M, Verger E, et al. Weekly paclitaxel for platinum-resistant stage IV head and neck cancer patients. *Acta Otolaryngol* 2009;129:1294-1299. Available at:

<http://www.ncbi.nlm.nih.gov/pubmed/19863327>.

520. Guardiola E, Peyrade F, Chaigneau L, et al. Results of a randomised phase II study comparing docetaxel with methotrexate in patients with recurrent head and neck cancer. *Eur J Cancer* 2004;40:2071-2076. Available at: <http://www.ncbi.nlm.nih.gov/pubmed/15341981>.

521. Catimel G, Verweij J, Mattijssen V, et al. Docetaxel (Taxotere): an active drug for the treatment of patients with advanced squamous cell carcinoma of the head and neck. EORTC Early Clinical Trials Group. *Ann Oncol* 1994;5:533-537. Available at:

<http://www.ncbi.nlm.nih.gov/pubmed/7918125>.

522. Stewart JS, Cohen EE, Licitra L, et al. Phase III study of gefitinib compared with intravenous methotrexate for recurrent squamous cell carcinoma of the head and neck [corrected]. *J Clin Oncol* 2009;27:1864-1871. Available at: <http://www.ncbi.nlm.nih.gov/pubmed/19289630>.

523. Fury MG, Pfister DG. Current recommendations for systemic therapy of recurrent and/or metastatic head and neck squamous cell cancer. *J Natl Compr Canc Netw* 2011;9:681-689. Available at:

<http://www.ncbi.nlm.nih.gov/pubmed/21636539>.





524. Price KA, Cohen EE. Current treatment options for metastatic head and neck cancer. *Curr Treat Options Oncol* 2012;13:35-46. Available at: <http://www.ncbi.nlm.nih.gov/pubmed/22252884>.

525. Martinez-Trufero J, Isla D, Adansa JC, et al. Phase II study of capecitabine as palliative treatment for patients with recurrent and metastatic squamous head and neck cancer after previous platinum-based treatment. *Br J Cancer* 2010;102:1687-1691. Available at: <http://www.ncbi.nlm.nih.gov/pubmed/20485287>.

526. Zhang L, Zhang Y, Huang P-Y, et al. Phase II clinical study of gemcitabine in the treatment of patients with advanced nasopharyngeal carcinoma after the failure of platinum-based chemotherapy. *Cancer Chemother Pharmacol* 2008;61:33-38. Available at: <http://www.ncbi.nlm.nih.gov/pubmed/17909810>.

527. Colevas AD. Chemotherapy options for patients with metastatic or recurrent squamous cell carcinoma of the head and neck. *J Clin Oncol* 2006;24:2644-2652. Available at: <http://www.ncbi.nlm.nih.gov/pubmed/16763278>.

528. Forastiere AA, Shank D, Neuberg D, et al. Final report of a phase II evaluation of paclitaxel in patients with advanced squamous cell carcinoma of the head and neck: an Eastern Cooperative Oncology Group trial (PA390). *Cancer* 1998;82:2270-2274. Available at: <http://www.ncbi.nlm.nih.gov/pubmed/9610709>.

529. Yang Y, Qu S, Li J, et al. Camrelizumab versus placebo in combination with gemcitabine and cisplatin as first-line treatment for recurrent or metastatic nasopharyngeal carcinoma (CAPTAIN-1st): a multicentre, randomised, double-blind, phase 3 trial. *Lancet Oncol* 2021;22:1162-1174. Available at: <https://www.ncbi.nlm.nih.gov/pubmed/34174189>.

530. Mai HQ, Chen QY, Chen D, et al. Toripalimab or placebo plus chemotherapy as first-line treatment in advanced nasopharyngeal carcinoma: a multicenter randomized phase 3 trial. *Nat Med* 2021;27:1536-1543. Available at: <https://www.ncbi.nlm.nih.gov/pubmed/34341578>.

531. Hsu C, Lee SH, Ejadi S, et al. Safety and antitumor activity of pembrolizumab in patients with programmed death-ligand 1-positive nasopharyngeal carcinoma: results of the KEYNOTE-028 study. *J Clin Oncol* 2017;35:4050-4056. Available at: <https://www.ncbi.nlm.nih.gov/pubmed/28837405>.

532. Marabelle A, Fakih M, Lopez J, et al. Association of tumour mutational burden with outcomes in patients with advanced solid tumours treated with pembrolizumab: prospective biomarker analysis of the multicohort, open-label, phase 2 KEYNOTE-158 study. *Lancet Oncol* 2020;21:1353-1365. Available at: <https://www.ncbi.nlm.nih.gov/pubmed/32919526>.

533. Delord JP, Hollebecque A, de Boer JP, et al. An open-label, multicohort, phase I/II study to evaluate nivolumab in patients with virus-associated tumors (CheckMate 358): Efficacy and safety in recurrent or metastatic (R/M) nasopharyngeal carcinoma (NPC). [abstract]. Presented at the ASCO Annual Meeting. 6025.

534. Ma BBY, Lim WT, Goh BC, et al. Antitumor activity of nivolumab in recurrent and metastatic nasopharyngeal carcinoma: an international, multicenter study of the Mayo Clinic Phase 2 Consortium (NCI-9742). *J Clin Oncol* 2018;36:1412-1418. Available at: <https://www.ncbi.nlm.nih.gov/pubmed/29584545>.

535. Lee NY, Zhang Q, Pfister DG, et al. Addition of bevacizumab to standard chemoradiation for locoregionally advanced nasopharyngeal carcinoma (RTOG 0615): a phase 2 multi-institutional trial. *Lancet Oncol* 2012;13:172-180. Available at: <http://www.ncbi.nlm.nih.gov/pubmed/22178121>.

536. Ng WT, Soong YL, Ahn YC, et al. International recommendations on reirradiation by intensity modulated radiation therapy for locally recurrent nasopharyngeal carcinoma. *Int J Radiat Oncol Biol Phys* 2021;110:682-695. Available at: <https://www.ncbi.nlm.nih.gov/pubmed/33571626>.

537. Takiar V, Garden AS, Ma D, et al. Reirradiation of head and neck cancers with intensity modulated radiation therapy: outcomes and





analyses. *Int J Radiat Oncol Biol Phys* 2016;95:1117-1131. Available at: <https://www.ncbi.nlm.nih.gov/pubmed/27354127>.

538. Yamazaki H, Ogita M, Himei K, et al. Reirradiation using robotic image-guided stereotactic radiotherapy of recurrent head and neck cancer. *J Radiat Res* 2016;57:288-293. Available at: <https://www.ncbi.nlm.nih.gov/pubmed/26983982>.

539. Koutcher L, Lee N, Zelefsky M, et al. Reirradiation of locally recurrent nasopharynx cancer with external beam radiotherapy with or without brachytherapy. *Int J Radiat Oncol Biol Phys* 2010;76:130-137. Available at: <https://www.ncbi.nlm.nih.gov/pubmed/19467802>.

540. Rodel RM, Steiner W, Muller RM, et al. Endoscopic laser surgery of early glottic cancer: involvement of the anterior commissure. *Head Neck* 2009;31:583-592. Available at: <http://www.ncbi.nlm.nih.gov/pubmed/19132720>.

541. Zouhair A, Azria D, Coucke P, et al. Decreased local control following radiation therapy alone in early-stage glottic carcinoma with anterior commissure extension. *Strahlenther Onkol* 2004;180:84-90. Available at: <http://www.ncbi.nlm.nih.gov/pubmed/14762660>.

542. Silver CE, Beitler JJ, Shaha AR, et al. Current trends in initial management of laryngeal cancer: the declining use of open surgery. *Eur Arch Otorhinolaryngol* 2009;266:1333-1352. Available at: <http://www.ncbi.nlm.nih.gov/pubmed/19597837>.

543. Warner L, Chudasama J, Kelly CG, et al. Radiotherapy versus open surgery versus endolaryngeal surgery (with or without laser) for early laryngeal squamous cell cancer. *Cochrane Database Syst Rev* 2014;2014:CD002027. Available at: <https://www.ncbi.nlm.nih.gov/pubmed/25503538>.

544. Warner L, Lee K, Homer JJ. Transoral laser microsurgery versus radiotherapy for T2 glottic squamous cell carcinoma: a systematic review of local control outcomes. *Clin Otolaryngol* 2017;42:629-636. Available at: <https://www.ncbi.nlm.nih.gov/pubmed/27863075>.

545. Mo HL, Li J, Yang X, et al. Transoral laser microsurgery versus radiotherapy for T1 glottic carcinoma: a systematic review and meta-analysis. *Lasers Med Sci* 2017;32:461-467. Available at: <https://www.ncbi.nlm.nih.gov/pubmed/27966051>.

546. Yoo J, Lacchetti C, Hammond JA, Gilbert RW. Role of endolaryngeal surgery (with or without laser) versus radiotherapy in the management of early (T1) glottic cancer: a systematic review. *Head Neck* 2014;36:1807-1819. Available at: <https://www.ncbi.nlm.nih.gov/pubmed/24115131>.

547. Fang R, Peng L, Chen L, et al. The survival benefit of lymph node dissection in resected T1-2, cN0 supraglottic cancer: a population-based propensity score matching analysis. *Head Neck* 2021;43:1300-1310. Available at: <https://www.ncbi.nlm.nih.gov/pubmed/33372331>.

548. Semrau S, Schmidt D, Lell M, et al. Results of chemoselection with short induction chemotherapy followed by chemoradiation or surgery in the treatment of functionally inoperable carcinomas of the pharynx and larynx. *Oral Oncol* 2013;49:454-460. Available at: <https://www.ncbi.nlm.nih.gov/pubmed/23321550>.

549. Stokes WA, Jones BL, Bhatia S, et al. A comparison of overall survival for patients with T4 larynx cancer treated with surgical versus organ-preservation approaches: A National Cancer Data Base analysis. *Cancer* 2017;123:600-608. Available at: <https://www.ncbi.nlm.nih.gov/pubmed/27727461>.

550. Gowda RV, Henk JM, Mais KL, et al. Three weeks radiotherapy for T1 glottic cancer: the Christie and Royal Marsden Hospital Experience. *Radiation Oncol* 2003;68:105-111. Available at: <https://www.ncbi.nlm.nih.gov/pubmed/12972304>.

551. Katz TS, Mendenhall WM, Morris CG, et al. Malignant tumors of the nasal cavity and paranasal sinuses. *Head Neck* 2002;24:821-829. Available at: <http://www.ncbi.nlm.nih.gov/pubmed/12211046>.

552. Cohen ZR, Marmor E, Fuller GN, DeMonte F. Misdiagnosis of olfactory neuroblastoma. *Neurosurg Focus* 2002;12:e3. Available at: <http://www.ncbi.nlm.nih.gov/pubmed/16119901>.





553. Ejaz A, Wenig BM. Sinonasal undifferentiated carcinoma: clinical and pathologic features and a discussion on classification, cellular differentiation, and differential diagnosis. *Adv Anat Pathol* 2005;12:134-143. Available at: <http://www.ncbi.nlm.nih.gov/pubmed/15900114>.

554. Iezzoni JC, Mills SE. "Undifferentiated" small round cell tumors of the sinonasal tract: differential diagnosis update. *Am J Clin Pathol* 2005;124 Suppl:110-121. Available at: <http://www.ncbi.nlm.nih.gov/pubmed/16468421>.

555. Soldatova L, Campbell RG, Carrau RL, et al. Sinonasal carcinomas with neuroendocrine features: histopathological differentiation and treatment outcomes. *J Neurol Surg B Skull Base* 2016;77:456-465. Available at: <https://www.ncbi.nlm.nih.gov/pubmed/27857871>.

556. Dulguerov P, Jacobsen MS, Allal AS, et al. Nasal and paranasal sinus carcinoma: are we making progress? A series of 220 patients and a systematic review. *Cancer* 2001;92:3012-3029. Available at: <http://www.ncbi.nlm.nih.gov/pubmed/11753979>.

557. Munoz J, Kuriakose P. Antibiotic-refractory sinusitis. *JAMA* 2012;308:2399-2400. Available at: <http://www.ncbi.nlm.nih.gov/pubmed/23232896>.

558. Oprea C, Cainap C, Azoulay R, et al. Primary diffuse large B-cell non-Hodgkin lymphoma of the paranasal sinuses: a report of 14 cases. *Br J Haematol* 2005;131:468-471. Available at: <http://www.ncbi.nlm.nih.gov/pubmed/16281936>.

559. Cantu G, Bimbi G, Miceli R, et al. Lymph node metastases in malignant tumors of the paranasal sinuses: prognostic value and treatment. *Arch Otolaryngol Head Neck Surg* 2008;134:170-177. Available at: <https://www.ncbi.nlm.nih.gov/pubmed/18283160>.

560. Rawal RB, Farzal Z, Federspiel JJ, et al. Endoscopic resection of sinonasal malignancy: a systematic review and meta-analysis. *Otolaryngol Head Neck Surg* 2016;155:376-386. Available at: <https://www.ncbi.nlm.nih.gov/pubmed/27165676/>.

561. Chen NX, Chen L, Wang JL, et al. A clinical study of multimodal treatment for orbital organ preservation in locally advanced squamous cell carcinoma of the nasal cavity and paranasal sinus. *Jpn J Clin Oncol* 2016;46:727-734. Available at: <https://www.ncbi.nlm.nih.gov/pubmed/27207888>.

562. Ock CY, Keam B, Kim TM, et al. Induction chemotherapy in head and neck squamous cell carcinoma of the paranasal sinus and nasal cavity: a role in organ preservation. *Korean J Intern Med* 2016;31:570-578. Available at: <https://www.ncbi.nlm.nih.gov/pubmed/26976150>.

563. Abdelmeguid AS, Teeramatwanich W, Roberts DB, et al. Neoadjuvant chemotherapy for locoregionally advanced squamous cell carcinoma of the paranasal sinuses. *Cancer* 2021;127:1788-1795. Available at: <https://www.ncbi.nlm.nih.gov/pubmed/33567468>.

564. Amit M, Abdelmeguid AS, Watcherporn T, et al. Induction chemotherapy response as a guide for treatment optimization in sinonasal undifferentiated carcinoma. *J Clin Oncol* 2019;37:504-512. Available at: <https://www.ncbi.nlm.nih.gov/pubmed/30615549>.

565. Al-Mamgani A, van Rooij P, Mehilal R, et al. Combined-modality treatment improved outcome in sinonasal undifferentiated carcinoma: single-institutional experience of 21 patients and review of the literature. *Eur Arch Otorhinolaryngol* 2013;270:293-299. Available at: <http://www.ncbi.nlm.nih.gov/pubmed/22476411>.

566. Mourad WF, Hauerstock D, Shourbaji RA, et al. Trimodality management of sinonasal undifferentiated carcinoma and review of the literature. *Am J Clin Oncol* 2013;36:584-588. Available at: <http://www.ncbi.nlm.nih.gov/pubmed/22992621>.

567. Lin EM, Sparano A, Spalding A, et al. Sinonasal undifferentiated carcinoma: a 13-year experience at a single institution. *Skull Base* 2010;20:61-67. Available at: <http://www.ncbi.nlm.nih.gov/pubmed/20808529>.

568. Babin E, Rouleau V, Vedrine PO, et al. Small cell neuroendocrine carcinoma of the nasal cavity and paranasal sinuses. *J Laryngol Otol*





2006;120:289-297. Available at:

<http://www.ncbi.nlm.nih.gov/pubmed/16526967>.

569. Chen AM, Daly ME, El-Sayed I, et al. Patterns of failure after combined-modality approaches incorporating radiotherapy for sinonasal undifferentiated carcinoma of the head and neck. *Int J Radiat Oncol Biol Phys* 2008;70:338-343. Available at:

<http://www.ncbi.nlm.nih.gov/pubmed/18207030>.

570. Mendenhall WM, Mendenhall CM, Riggs CE, Jr., et al. Sinonasal undifferentiated carcinoma. *Am J Clin Oncol* 2006;29:27-31. Available at:

<http://www.ncbi.nlm.nih.gov/pubmed/16462499>.

571. Kim BS, Vongtama R, Juillard G. Sinonasal undifferentiated carcinoma: case series and literature review. *Am J Otolaryngol* 2004;25:162-166. Available at:

<http://www.ncbi.nlm.nih.gov/pubmed/15124164>.

572. Smith SR, Som P, Fahmy A, et al. A clinicopathological study of sinonasal neuroendocrine carcinoma and sinonasal undifferentiated carcinoma. *Laryngoscope* 2000;110:1617-1622. Available at:

<http://www.ncbi.nlm.nih.gov/pubmed/11037813>.

573. Diaz EM, Johnigan RH, Pero C, et al. Olfactory neuroblastoma: the 22-year experience at one comprehensive cancer center. *Head Neck* 2005;27:138-149. Available at:

<http://www.ncbi.nlm.nih.gov/pubmed/15654688>.

574. McLean JN, Nunley SR, Klass C, et al. Combined modality therapy of esthesioneuroblastoma. *Otolaryngol Head Neck Surg* 2007;136:998-1002. Available at:

<http://www.ncbi.nlm.nih.gov/pubmed/17547995>.

575. de Gabory L, Abdulkhaleq HM, Darrouzet V, et al. Long-term results of 28 esthesioneuroblastomas managed over 35 years. *Head Neck* 2011;33:82-86. Available at:

<http://www.ncbi.nlm.nih.gov/pubmed/20848423>.

576. Bachar G, Goldstein DP, Shah M, et al. Esthesioneuroblastoma: The Princess Margaret Hospital experience. *Head Neck* 2008;30:1607-1614. Available at:

<http://www.ncbi.nlm.nih.gov/pubmed/18798301>.

577. Patil VM, Joshi A, Noronha V, et al. Neoadjuvant chemotherapy in locally advanced and borderline resectable nonsquamous sinonasal tumors (esthesioneuroblastoma and sinonasal tumor with neuroendocrine differentiation). *Int J Surg Oncol* 2016;2016:6923730. Available at:

<https://www.ncbi.nlm.nih.gov/pubmed/26955484>.

578. Resto VA, Eisele DW, Forastiere A, et al. Esthesioneuroblastoma: the Johns Hopkins experience. *Head Neck* 2000;22:550-558. Available at:

<https://www.ncbi.nlm.nih.gov/pubmed/10941155>.

579. Dirix P, Nuyts S, Geussens Y, et al. Malignancies of the nasal cavity and paranasal sinuses: long-term outcome with conventional or three-dimensional conformal radiotherapy. *Int J Radiat Oncol Biol Phys* 2007;69:1042-1050. Available at:

<http://www.ncbi.nlm.nih.gov/pubmed/17570610>.

580. Hoppe BS, Stegman LD, Zelefsky MJ, et al. Treatment of nasal cavity and paranasal sinus cancer with modern radiotherapy techniques in the postoperative setting--the MSKCC experience. *Int J Radiat Oncol Biol Phys* 2007;67:691-702. Available at:

<http://www.ncbi.nlm.nih.gov/pubmed/17161557>.

581. Chen AM, Daly ME, Bucci MK, et al. Carcinomas of the paranasal sinuses and nasal cavity treated with radiotherapy at a single institution over five decades: are we making improvement? *Int J Radiat Oncol Biol Phys* 2007;69:141-147. Available at:

<http://www.ncbi.nlm.nih.gov/pubmed/17459609>.

582. Porceddu S, Martin J, Shanker G, et al. Paranasal sinus tumors: Peter MacCallum Cancer Institute experience. *Head Neck* 2004;26:322-330. Available at:

<http://www.ncbi.nlm.nih.gov/pubmed/15054735>.

583. Al-Mamgani A, Monserez D, Rooij P, et al. Highly-conformal intensity-modulated radiotherapy reduced toxicity without jeopardizing outcome in patients with paranasal sinus cancer treated by surgery and radiotherapy





or (chemo)radiation. *Oral Oncol* 2012;48:905-911. Available at:
<http://www.ncbi.nlm.nih.gov/pubmed/22584070>.

584. Dirix P, Vanstraelen B, Jorissen M, et al. Intensity-modulated radiotherapy for sinonasal cancer: improved outcome compared to conventional radiotherapy. *Int J Radiat Oncol Biol Phys* 2010;78:998-1004. Available at: <http://www.ncbi.nlm.nih.gov/pubmed/20338694>.

585. Hoppe BS, Nelson CJ, Gomez DR, et al. Unresectable carcinoma of the paranasal sinuses: outcomes and toxicities. *Int J Radiat Oncol Biol Phys* 2008;72:763-769. Available at: <http://www.ncbi.nlm.nih.gov/pubmed/18395361>.

586. Hoppe BS, Wolden SL, Zelefsky MJ, et al. Postoperative intensity-modulated radiation therapy for cancers of the paranasal sinuses, nasal cavity, and lacrimal glands: technique, early outcomes, and toxicity. *Head Neck* 2008;30:925-932. Available at: <http://www.ncbi.nlm.nih.gov/pubmed/18302261>.

587. Magrini SM, Buglione M, Corvo R, et al. Cetuximab and radiotherapy versus cisplatin and radiotherapy for locally advanced head and neck cancer: a randomized phase II trial. *J Clin Oncol* 2016;34:427-435. Available at: <https://www.ncbi.nlm.nih.gov/pubmed/26644536>.

588. Suntharalingam M, Haas ML, Conley BA, et al. The use of carboplatin and paclitaxel with daily radiotherapy in patients with locally advanced squamous cell carcinomas of the head and neck. *Int J Radiat Oncol Biol Phys* 2000;47:49-56. Available at: <https://www.ncbi.nlm.nih.gov/pubmed/10758304>.

589. Beckmann GK, Hoppe F, Pfreundner L, Flentje MP. Hyperfractionated accelerated radiotherapy in combination with weekly cisplatin for locally advanced head and neck cancer. *Head Neck* 2005;27:36-43. Available at: <https://www.ncbi.nlm.nih.gov/pubmed/15459918>.

590. Medina JA, Rueda A, de Pasos AS, et al. A phase II study of concomitant boost radiation plus concurrent weekly cisplatin for locally advanced unresectable head and neck carcinomas. *Radiother Oncol*

2006;79:34-38. Available at:
<https://www.ncbi.nlm.nih.gov/pubmed/16626826>.

591. Garden AS, Harris J, Vokes EE, et al. Preliminary results of Radiation Therapy Oncology Group 97-03: a randomized phase II trial of concurrent radiation and chemotherapy for advanced squamous cell carcinomas of the head and neck. *J Clin Oncol* 2004;22:2856-2864. Available at: <http://www.ncbi.nlm.nih.gov/pubmed/15254053>.

592. Taylor SG, Murthy AK, Vannetzel JM, et al. Randomized comparison of neoadjuvant cisplatin and fluorouracil infusion followed by radiation versus concomitant treatment in advanced head and neck cancer. *J Clin Oncol* 1994;12:385-395. Available at: <https://www.ncbi.nlm.nih.gov/pubmed/8113846>.

593. Sun XS, Michel C, Babin E, et al. Approach to oligometastatic disease in head and neck cancer, on behalf of the GORTEC. *Future Oncol* 2018;14:877-889. Available at: <https://www.ncbi.nlm.nih.gov/pubmed/29578359>.

594. Bonomo P, Greto D, Desideri I, et al. Clinical outcome of stereotactic body radiotherapy for lung-only oligometastatic head and neck squamous cell carcinoma: Is the deferral of systemic therapy a potential goal? *Oral Oncol* 2019;93:1-7. Available at: <https://www.ncbi.nlm.nih.gov/pubmed/31109688>.

595. Bates JE, De Leo AN, Morris CG, et al. Oligometastatic squamous cell carcinoma of the head and neck treated with stereotactic body ablative radiotherapy: single-institution outcomes. *Head Neck* 2019;41:2309-2314. Available at: <https://www.ncbi.nlm.nih.gov/pubmed/30788878>.

596. Molin Y, Fayette J. Current chemotherapies for recurrent/metastatic head and neck cancer. *Anticancer Drugs* 2011;22:621-625. Available at: <http://www.ncbi.nlm.nih.gov/pubmed/21131821>.

597. Hoffmann TK. Systemic therapy strategies for head-neck carcinomas: Current status. *GMS Curr Top Otorhinolaryngol Head Neck Surg* 2012;11:Doc03. Available at: <http://www.ncbi.nlm.nih.gov/pubmed/23320055>.





598. Browman GP, Cronin L. Standard chemotherapy in squamous cell head and neck cancer: what we have learned from randomized trials.

Semin Oncol 1994;21:311-319. Available at: <http://www.ncbi.nlm.nih.gov/pubmed/7516093>.

599. Clavel M, Vermorken JB, Cognetti F, et al. Randomized comparison of cisplatin, methotrexate, bleomycin and vincristine (CABO) versus cisplatin and 5-fluorouracil (CF) versus cisplatin (C) in recurrent or metastatic squamous cell carcinoma of the head and neck. A phase III study of the EORTC Head and Neck Cancer Cooperative Group. Ann Oncol 1994;5:521-526. Available at:

<http://www.ncbi.nlm.nih.gov/pubmed/7522527>.

600. Vermorken JB, Mesia R, Rivera F, et al. Platinum-based chemotherapy plus cetuximab in head and neck cancer. N Engl J Med 2008;359:1116-1127. Available at:

<http://www.ncbi.nlm.nih.gov/pubmed/18784101>.

601. Burtneß B, Harrington KJ, Greil R, et al. Pembrolizumab alone or with chemotherapy versus cetuximab with chemotherapy for recurrent or metastatic squamous cell carcinoma of the head and neck (KEYNOTE-048): a randomised, open-label, phase 3 study. Lancet 2019;394:1915-1928. Available at: <https://www.ncbi.nlm.nih.gov/pubmed/31679945>.

602. Cohen EEW, Soulieres D, Le Tourneau C, et al. Pembrolizumab versus methotrexate, docetaxel, or cetuximab for recurrent or metastatic head-and-neck squamous cell carcinoma (KEYNOTE-040): a randomised, open-label, phase 3 study. Lancet 2019;393:156-167. Available at:

<https://www.ncbi.nlm.nih.gov/pubmed/30509740>.

603. Ferris RL, Blumenschein G, Jr., Fayette J, et al. Nivolumab for recurrent squamous-cell carcinoma of the head and neck. N Engl J Med 2016;375:1856-1867. Available at:

<https://www.ncbi.nlm.nih.gov/pubmed/27718784>.

604. Bossi P, Miceli R, Locati LD, et al. A randomized, phase 2 study of cetuximab plus cisplatin with or without paclitaxel for the first-line treatment of patients with recurrent and/or metastatic squamous cell

carcinoma of the head and neck. Ann Oncol 2017;28:2820-2826. Available at: <https://www.ncbi.nlm.nih.gov/pubmed/28950305>.

605. Guigay J, Fayette J, Dillies A-F, et al. Cetuximab, docetaxel, and cisplatin (TPEX) as first-line treatment in patients with recurrent or metastatic (R/M) squamous cell carcinoma of the head and neck (SCCHN): Final results of phase II trial GORTEC 2008-03 [abstract]. J Clin Oncol 2012;30(Suppl 15):Abstract 5505. Available at:

http://meeting.ascopubs.org/cgi/content/abstract/30/15_suppl/5505.

606. Herbst RS, Arquette M, Shin DM, et al. Phase II multicenter study of the epidermal growth factor receptor antibody cetuximab and cisplatin for recurrent and refractory squamous cell carcinoma of the head and neck. J Clin Oncol 2005;23:5578-5587. Available at:

<http://www.ncbi.nlm.nih.gov/pubmed/16009949>.

607. Tahara M, Kiyota N, Yokota T, et al. Phase II trial of combination treatment with paclitaxel, carboplatin and cetuximab (PCE) as first-line treatment in patients with recurrent and/or metastatic squamous cell carcinoma of the head and neck (CSPOR-HN02). Ann Oncol 2018;29:1004-1009. Available at:

<https://www.ncbi.nlm.nih.gov/pubmed/29408977>.

608. Guigay J, Auperin A, Fayette J, et al. Cetuximab, docetaxel, and cisplatin versus platinum, fluorouracil, and cetuximab as first-line treatment in patients with recurrent or metastatic head and neck squamous-cell carcinoma (GORTEC 2014-01 TPEXtreme): a multicentre, open-label, randomised, phase 2 trial. Lancet Oncol 2021;22:463-475. Available at:

<https://www.ncbi.nlm.nih.gov/pubmed/33684370>.

609. Sacco AG, Chen R, Worden FP, et al. Pembrolizumab plus cetuximab in patients with recurrent or metastatic head and neck squamous cell carcinoma: an open-label, multi-arm, non-randomised, multicentre, phase 2 trial. Lancet Oncol 2021;22:883-892. Available at:

<https://www.ncbi.nlm.nih.gov/pubmed/33989559>.

610. Haigentz M, Jr., Hartl DM, Silver CE, et al. Distant metastases from head and neck squamous cell carcinoma. Part III. Treatment. Oral Oncol





2012;48:787-793. Available at:

<http://www.ncbi.nlm.nih.gov/pubmed/22516376>.

611. Vermorken JB, Trigo J, Hitt R, et al. Open-label, uncontrolled, multicenter phase II study to evaluate the efficacy and toxicity of cetuximab as a single agent in patients with recurrent and/or metastatic squamous cell carcinoma of the head and neck who failed to respond to platinum-based therapy. *J Clin Oncol* 2007;25:2171-2177. Available at:

<http://www.ncbi.nlm.nih.gov/pubmed/17538161>.

612. Janot F, de Raucourt D, Benhamou E, et al. Randomized trial of postoperative reirradiation combined with chemotherapy after salvage surgery compared with salvage surgery alone in head and neck carcinoma. *J Clin Oncol* 2008;26:5518-5523. Available at:

<https://www.ncbi.nlm.nih.gov/pubmed/18936479>.

613. Vargo JA, Kubicek GJ, Ferris RL, et al. Adjuvant stereotactic body radiotherapy+/-cetuximab following salvage surgery in previously irradiated head and neck cancer. *Laryngoscope* 2014;124:1579-1584.

Available at: <http://www.ncbi.nlm.nih.gov/pubmed/24123056>.

614. Ward MC, Lee NY, Caudell JJ, et al. A competing risk nomogram to predict severe late toxicity after modern re-irradiation for squamous carcinoma of the head and neck. *Oral Oncol* 2019;90:80-86. Available at:

<https://www.ncbi.nlm.nih.gov/pubmed/30846182>.

615. Kyrgias G, Hajioannou J, Tolia M, et al. Intraoperative radiation therapy (IORT) in head and neck cancer: A systematic review. *Medicine (Baltimore)* 2016;95:e5035. Available at:

<https://www.ncbi.nlm.nih.gov/pubmed/27977569>.

616. Tagliaferri L, Bussu F, Fionda B, et al. Perioperative HDR brachytherapy for reirradiation in head and neck recurrences: single-institution experience and systematic review. *Tumori* 2017;103:516-524.

Available at: <https://www.ncbi.nlm.nih.gov/pubmed/28291904>.

617. Münter MW, Köppen U, Ramuscak A, et al. Intraoperative radiotherapy (IORT) in the treatment of head and neck cancer. 2015

2015;4:178-181. Available at: <http://tcr.amegroups.com/article/view/4242>.

618. Strojan P, Corry J, Eisbruch A, et al. Recurrent and second primary squamous cell carcinoma of the head and neck: when and how to reirradiate. *Head Neck* 2015;37:134-150. Available at:

<https://www.ncbi.nlm.nih.gov/pubmed/24481720>.

619. Tanvetyanon T, Padhya T, McCaffrey J, et al. Prognostic factors for survival after salvage reirradiation of head and neck cancer. *J Clin Oncol* 2009;27:1983-1991. Available at:

<https://www.ncbi.nlm.nih.gov/pubmed/19289616>.

620. Lee JY, Suresh K, Nguyen R, et al. Predictors of severe long-term toxicity after re-irradiation for head and neck cancer. *Oral Oncol* 2016;60:32-40. Available at:

<https://www.ncbi.nlm.nih.gov/pubmed/27531870>.

621. Ward MC, Riaz N, Caudell JJ, et al. Refining patient selection for reirradiation of head and neck squamous carcinoma in the IMRT era: a multi-institution cohort study by the MIRI Collaborative. *Int J Radiat Oncol Biol Phys* 2018;100:586-594. Available at:

<https://www.ncbi.nlm.nih.gov/pubmed/28865925>.

622. Stoiber EM, Schwarz M, Debus J, et al. Regional cumulative maximum dose to the spinal cord in head-and-neck cancer: considerations for re-irradiation. *Radiother Oncol* 2013;106:96-100. Available at:

<https://www.ncbi.nlm.nih.gov/pubmed/23260860>.

623. Nieder C, Grosu AL, Andratschke NH, Molls M. Update of human spinal cord reirradiation tolerance based on additional data from 38 patients. *Int J Radiat Oncol Biol Phys* 2006;66:1446-1449. Available at:

<https://www.ncbi.nlm.nih.gov/pubmed/17084560>.

624. Phan J, Sio TT, Nguyen TP, et al. Reirradiation of head and neck cancers with proton therapy: outcomes and analyses. *Int J Radiat Oncol Biol Phys* 2016;96:30-41. Available at:

<https://www.ncbi.nlm.nih.gov/pubmed/27325480>.

625. Romesser PB, Cahlon O, Scher ED, et al. Proton beam reirradiation for recurrent head and neck cancer: multi-institutional report on feasibility





and early outcomes. *Int J Radiat Oncol Biol Phys* 2016;95:386-395. Available at: <https://www.ncbi.nlm.nih.gov/pubmed/27084656>.

626. Verma V, Rwigema JM, Malyapa RS, et al. Systematic assessment of clinical outcomes and toxicities of proton radiotherapy for reirradiation. *Radiother Oncol* 2017;125:21-30. Available at: <https://www.ncbi.nlm.nih.gov/pubmed/28941560>.

627. Caudell JJ, Ward MC, Riaz N, et al. Volume, dose, and fractionation considerations for IMRT-based reirradiation in head and neck cancer: a multi-institution analysis. *Int J Radiat Oncol Biol Phys* 2018;100:606-617. Available at: <https://www.ncbi.nlm.nih.gov/pubmed/29413274>.

628. Prescribing Information for nivolumab; 2022. Available at: https://www.accessdata.fda.gov/drugsatfda_docs/label/2022/125554s1121bl.pdf.

629. Seiwert TY, Burtress B, Mehra R, et al. Safety and clinical activity of pembrolizumab for treatment of recurrent or metastatic squamous cell carcinoma of the head and neck (KEYNOTE-012): an open-label, multicentre, phase 1b trial. *Lancet Oncol* 2016;17:956-965. Available at: <https://www.ncbi.nlm.nih.gov/pubmed/27247226>.

630. Chow LQ, Haddad R, Gupta S, et al. Antitumor activity of pembrolizumab in biomarker-unselected patients with recurrent and/or metastatic head and neck squamous cell carcinoma: results from the phase 1b KEYNOTE-012 expansion cohort. *J Clin Oncol* 2016;34:3838-3845. Available at: <https://www.ncbi.nlm.nih.gov/pubmed/27646946>.

631. Mehra R, Seiwert TY, Gupta S, et al. Efficacy and safety of pembrolizumab in recurrent/metastatic head and neck squamous cell carcinoma: pooled analyses after long-term follow-up in KEYNOTE-012. *Br J Cancer* 2018;119:153-159. Available at: <https://www.ncbi.nlm.nih.gov/pubmed/29955135>.

632. Prescribing Information for pembrolizumab; 2022. Available at: https://www.accessdata.fda.gov/drugsatfda_docs/label/2022/125514s1101bl.pdf.

633. Harrington KJ, Soulieres D, Le Tourneau C, et al. Quality of life with pembrolizumab for recurrent and/or metastatic head and neck squamous cell carcinoma: KEYNOTE-040. *J Natl Cancer Inst* 2021;113:171-181. Available at: <https://www.ncbi.nlm.nih.gov/pubmed/32407532>.

634. Marabelle A, Le DT, Ascierto PA, et al. Efficacy of pembrolizumab in patients with noncolorectal high microsatellite instability/mismatch repair-deficient cancer: results from the phase II KEYNOTE-158 study. *J Clin Oncol* 2020;38:1-10. Available at: <https://www.ncbi.nlm.nih.gov/pubmed/31682550>.

635. Bauml J, Seiwert TY, Pfister DG, et al. Pembrolizumab for platinum- and cetuximab-refractory head and neck cancer: results from a single-arm, phase II study. *J Clin Oncol* 2017;35:1542-1549. Available at: <https://www.ncbi.nlm.nih.gov/pubmed/28328302>.

636. Machiels JP, Haddad RI, Fayette J, et al. Afatinib versus methotrexate as second-line treatment in patients with recurrent or metastatic squamous-cell carcinoma of the head and neck progressing on or after platinum-based therapy (LUX-Head & Neck 1): an open-label, randomised phase 3 trial. *Lancet Oncol* 2015;16:583-594. Available at: <https://www.ncbi.nlm.nih.gov/pubmed/25892145>.

637. Seiwert TY, Fayette J, Cupissol D, et al. A randomized, phase II study of afatinib versus cetuximab in metastatic or recurrent squamous cell carcinoma of the head and neck. *Ann Oncol* 2014;25:1813-1820. Available at: <https://www.ncbi.nlm.nih.gov/pubmed/24928832>.

638. Roh JL, Kim JS, Lee JH, et al. Utility of combined (18)F-fluorodeoxyglucose-positron emission tomography and computed tomography in patients with cervical metastases from unknown primary tumors. *Oral Oncol* 2009;45:218-224. Available at: <https://www.ncbi.nlm.nih.gov/pubmed/18804404>.

639. Hohenstein NA, Chan JW, Wu SY, et al. Diagnosis, staging, radiation treatment response assessment, and outcome prognostication of head and neck cancers using PET imaging: a systematic review. *PET Clin* 2020;15:65-75. Available at: <https://www.ncbi.nlm.nih.gov/pubmed/31735303>.





640. Furniss CS, McClean MD, Smith JF, et al. Human papillomavirus 16 and head and neck squamous cell carcinoma. *Int J Cancer* 2007;120:2386-2392. Available at: <http://www.ncbi.nlm.nih.gov/pubmed/17315185>.

641. Fakhry C, Gillison ML. Clinical implications of human papillomavirus in head and neck cancers. *J Clin Oncol* 2006;24:2606-2611. Available at: <http://www.ncbi.nlm.nih.gov/pubmed/16763272>.

642. Loughrey M, Trivett M, Lade S, et al. Diagnostic application of Epstein-Barr virus-encoded RNA in situ hybridisation. *Pathology* 2004;36:301-308. Available at: <http://www.ncbi.nlm.nih.gov/pubmed/15370127>.

643. Yap Y-Y, Hassan S, Chan M, et al. Epstein-Barr virus DNA detection in the diagnosis of nasopharyngeal carcinoma. *Otolaryngol Head Neck Surg* 2007;136:986-991. Available at: <http://www.ncbi.nlm.nih.gov/pubmed/17547993>.

644. Fakhry C, Lacchetti C, Rooper LM, et al. Human papillomavirus testing in head and neck carcinomas: ASCO Clinical Practice Guideline endorsement of the College of American Pathologists Guideline. *J Clin Oncol* 2018;36:3152-3161. Available at: <https://www.ncbi.nlm.nih.gov/pubmed/30188786>.

645. Boscolo-Rizzo P, Schroeder L, Romeo S, Pawlita M. The prevalence of human papillomavirus in squamous cell carcinoma of unknown primary site metastatic to neck lymph nodes: a systematic review. *Clin Exp Metastasis* 2015;32:835-845. Available at: <https://www.ncbi.nlm.nih.gov/pubmed/26358913>.

646. Bussu F, Sali M, Gallus R, et al. HPV and EBV infections in neck metastases from occult primary squamous cell carcinoma: another virus-related neoplastic disease in the head and neck region. *Ann Surg Oncol* 2015;22 Suppl 3:S979-984. Available at: <https://www.ncbi.nlm.nih.gov/pubmed/26286196>.

647. Frank SJ, Rosenthal DI, Petsuksiri J, et al. Intensity-modulated radiotherapy for cervical node squamous cell carcinoma metastases from

unknown head-and-neck primary site: M. D. Anderson Cancer Center outcomes and patterns of failure. *Int J Radiat Oncol Biol Phys* 2010;78:1005-1010. Available at: <https://www.ncbi.nlm.nih.gov/pubmed/20207504>.

648. Svajdler M, Jr., Kaspirkova J, Hadravsky L, et al. Origin of cystic squamous cell carcinoma metastases in head and neck lymph nodes: addition of EBV testing improves diagnostic accuracy. *Pathol Res Pract* 2016;212:524-531. Available at: <https://www.ncbi.nlm.nih.gov/pubmed/27013059>.

649. Spiro RH. Salivary neoplasms: overview of a 35-year experience with 2,807 patients. *Head Neck Surg* 1986;8:177-184. Available at: <http://www.ncbi.nlm.nih.gov/pubmed/3744850>.

650. Bron LP, Traynor SJ, McNeil EB, O'Brien CJ. Primary and metastatic cancer of the parotid: comparison of clinical behavior in 232 cases. *Laryngoscope* 2003;113:1070-1075. Available at: <http://www.ncbi.nlm.nih.gov/pubmed/12782825>.

651. Nagliati M, Bolner A, Vanoni V, et al. Surgery and radiotherapy in the treatment of malignant parotid tumors: a retrospective multicenter study. *Tumori* 2009;95:442-448. Available at: <http://www.ncbi.nlm.nih.gov/pubmed/19856654>.

652. Garden AS, Weber RS, Morrison WH, et al. The influence of positive margins and nerve invasion in adenoid cystic carcinoma of the head and neck treated with surgery and radiation. *Int J Radiat Oncol Biol Phys* 1995;32:619-626. Available at: <http://www.ncbi.nlm.nih.gov/pubmed/7790247>.

653. Bell RB, Dierks EJ, Homer L, Potter BE. Management and outcome of patients with malignant salivary gland tumors. *J Oral Maxillofac Surg* 2005;63:917-928. Available at: <http://www.ncbi.nlm.nih.gov/pubmed/16003616>.

654. Copelli C, Bianchi B, Ferrari S, et al. Malignant tumors of intraoral minor salivary glands. *Oral Oncol* 2008;44:658-663. Available at: <http://www.ncbi.nlm.nih.gov/pubmed/17996484>.





655. Vander Poorten V, Bradley PJ, Takes RP, et al. Diagnosis and management of parotid carcinoma with a special focus on recent advances in molecular biology. *Head Neck* 2012;34:429-440. Available at: <http://www.ncbi.nlm.nih.gov/pubmed/21618326>.

656. Timoshchuk MA, Dekker P, Hippe DS, et al. The efficacy of neutron radiation therapy in treating salivary gland malignancies. *Oral Oncol* 2019;88:51-57. Available at: <https://www.ncbi.nlm.nih.gov/pubmed/30616797>.

657. Laramore GE, Krall JM, Griffin TW, et al. Neutron versus photon irradiation for unresectable salivary gland tumors: final report of an RTOG-MRC randomized clinical trial. Radiation Therapy Oncology Group. Medical Research Council. *Int J Radiat Oncol Biol Phys* 1993;27:235-240. Available at: <http://www.ncbi.nlm.nih.gov/pubmed/8407397>.

658. Stannard C, Vernimmen F, Carrara H, et al. Malignant salivary gland tumours: can fast neutron therapy results point the way to carbon ion therapy? *Radiother Oncol* 2013;109:262-268. Available at: <http://www.ncbi.nlm.nih.gov/pubmed/24044797>.

659. Cederblad L, Johansson S, Enblad G, et al. Cancer of the parotid gland; long-term follow-up. A single centre experience on recurrence and survival. *Acta Oncol* 2009;48:549-555. Available at: <http://www.ncbi.nlm.nih.gov/pubmed/19140053>.

660. Eppsteiner RW, Fowlkes JW, Anderson CM, et al. Aggressive salivary malignancies at early stage: outcomes and implications for treatment. *Ann Otol Rhinol Laryngol* 2017;126:525-529. Available at: <https://www.ncbi.nlm.nih.gov/pubmed/28474964>.

661. Terhaard CH, Lubsen H, Rasch CR, et al. The role of radiotherapy in the treatment of malignant salivary gland tumors. *Int J Radiat Oncol Biol Phys* 2005;61:103-111. Available at: <https://www.ncbi.nlm.nih.gov/pubmed/15629600>.

662. Tanvetyanon T, Qin D, Padhya T, et al. Outcomes of postoperative concurrent chemoradiotherapy for locally advanced major salivary gland

carcinoma. *Arch Otolaryngol Head Neck Surg* 2009;135:687-692. Available at: <http://www.ncbi.nlm.nih.gov/pubmed/19620591>.

663. Skalova A. Mammary analogue secretory carcinoma of salivary gland origin: an update and expanded morphologic and immunohistochemical spectrum of recently described entity. *Head Neck Pathol* 2013;7 Suppl 1:S30-36. Available at: <https://www.ncbi.nlm.nih.gov/pubmed/23821207>.

664. Hanna GJ, Guenette JP, Chau NG, et al. Tipifarnib in recurrent, metastatic HRAS-mutant salivary gland cancer. *Cancer* 2020;126:3972-3981. Available at: <https://www.ncbi.nlm.nih.gov/pubmed/32557577>.

665. Williams L, Thompson LD, Seethala RR, et al. Salivary duct carcinoma: the predominance of apocrine morphology, prevalence of histologic variants, and androgen receptor expression. *Am J Surg Pathol* 2015;39:705-713. Available at: <https://www.ncbi.nlm.nih.gov/pubmed/25871467>.

666. Udager AM, Chiosea SI. Salivary duct carcinoma: an update on morphologic mimics and diagnostic use of androgen receptor immunohistochemistry. *Head Neck Pathol* 2017;11:288-294. Available at: <https://www.ncbi.nlm.nih.gov/pubmed/28321773>.

667. Simpson RH. Salivary duct carcinoma: new developments--morphological variants including pure in situ high grade lesions; proposed molecular classification. *Head Neck Pathol* 2013;7 Suppl 1:S48-58. Available at: <https://www.ncbi.nlm.nih.gov/pubmed/23821208>.

668. Fan CY, Wang J, Barnes EL. Expression of androgen receptor and prostatic specific markers in salivary duct carcinoma: an immunohistochemical analysis of 13 cases and review of the literature. *Am J Surg Pathol* 2000;24:579-586. Available at: <https://www.ncbi.nlm.nih.gov/pubmed/10757407/>.

669. Schmitt NC, Kang H, Sharma A. Salivary duct carcinoma: an aggressive salivary gland malignancy with opportunities for targeted therapy. *Oral Oncol* 2017;74:40-48. Available at: <https://www.ncbi.nlm.nih.gov/pubmed/29103750>.





670. Drilon A, Laetsch TW, Kummar S, et al. Efficacy of larotrectinib in TRK fusion-positive cancers in adults and children. *N Engl J Med* 2018;378:731-739. Available at: <https://www.ncbi.nlm.nih.gov/pubmed/29466156>.

671. Hong DS, Bauer TM, Lee JJ, et al. Larotrectinib in adult patients with solid tumours: a multi-centre, open-label, phase I dose-escalation study. *Ann Oncol* 2019;30:325-331. Available at: <https://www.ncbi.nlm.nih.gov/pubmed/30624546>.

672. Doebele RC, Drilon A, Paz-Ares L, et al. Entrectinib in patients with advanced or metastatic NTRK fusion-positive solid tumours: integrated analysis of three phase 1-2 trials. *Lancet Oncol* 2020;21:271-282. Available at: <https://www.ncbi.nlm.nih.gov/pubmed/31838007>.

673. Boon E, van Boxtel W, Buter J, et al. Androgen deprivation therapy for androgen receptor-positive advanced salivary duct carcinoma: a nationwide case series of 35 patients in the Netherlands. *Head Neck* 2018;40:605-613. Available at: <https://www.ncbi.nlm.nih.gov/pubmed/29272069>.

674. Yamamoto N, Minami S, Fujii M. Clinicopathologic study of salivary duct carcinoma and the efficacy of androgen deprivation therapy. *Am J Otolaryngol* 2014;35:731-735. Available at: <https://www.ncbi.nlm.nih.gov/pubmed/25087467>.

675. Fushimi C, Tada Y, Takahashi H, et al. A prospective phase II study of combined androgen blockade in patients with androgen receptor-positive metastatic or locally advanced unresectable salivary gland carcinoma. *Ann Oncol* 2018;29:979-984. Available at: <https://www.ncbi.nlm.nih.gov/pubmed/29211833>.

676. Gilbert MR, Sharma A, Schmitt NC, et al. A 20-year review of 75 cases of salivary duct carcinoma. *JAMA Otolaryngol Head Neck Surg* 2016;142:489-495. Available at: <https://www.ncbi.nlm.nih.gov/pubmed/26939990>.

677. Thorpe LM, Schrock AB, Erlich RL, et al. Significant and durable clinical benefit from trastuzumab in 2 patients with HER2-amplified salivary

gland cancer and a review of the literature. *Head Neck* 2017;39:E40-e44. Available at: <https://www.ncbi.nlm.nih.gov/pubmed/28006087>.

678. Correa TS, Matos GDR, Segura M, Dos Anjos CH. Second-line treatment of HER2-positive salivary gland tumor: ado-trastuzumab emtansine (T-DM1) after progression on trastuzumab. *Case Rep Oncol* 2018;11:252-257. Available at: <https://www.ncbi.nlm.nih.gov/pubmed/29867432>.

679. Jhaveri KL, Wang XV, Makker V, et al. Ado-trastuzumab emtansine (T-DM1) in patients with HER2-amplified tumors excluding breast and gastric/gastroesophageal junction (GEJ) adenocarcinomas: results from the NCI-MATCH trial (EAY131) subprotocol Q. *Ann Oncol* 2019;30:1821-1830. Available at: <https://www.ncbi.nlm.nih.gov/pubmed/31504139>.

680. Takahashi H, Tada Y, Saotome T, et al. Phase II trial of trastuzumab and docetaxel in patients with human epidermal growth factor receptor 2-positive salivary duct carcinoma. *J Clin Oncol* 2019;37:125-134. Available at: <https://www.ncbi.nlm.nih.gov/pubmed/30452336>.

681. Kurzrock R, Bowles DW, Kang H, et al. Targeted therapy for advanced salivary gland carcinoma based on molecular profiling: results from MyPathway, a phase IIa multiple basket study. *Ann Oncol* 2020;31:412-421. Available at: <https://www.ncbi.nlm.nih.gov/pubmed/32067683>.

682. Bando H, Kinoshita I, Modi S, et al. Trastuzumab deruxtecan (T-DXd) in patients with human epidermal growth factor receptor 2 (HER2)-expressing salivary duct carcinoma: subgroup analysis of two phase 1 studies. *Journal of Clinical Oncology* 2021;39:6079-6079. Available at: https://ascopubs.org/doi/abs/10.1200/JCO.2021.39.15_suppl.6079.

683. Licita L, Cavina R, Grandi C, et al. Cisplatin, doxorubicin and cyclophosphamide in advanced salivary gland carcinoma. A phase II trial of 22 patients. *Ann Oncol* 1996;7:640-642. Available at: <http://www.ncbi.nlm.nih.gov/pubmed/8879381>.

684. Airoidi M, Pedani F, Succo G, et al. Phase II randomized trial comparing vinorelbine versus vinorelbine plus cisplatin in patients with





recurrent salivary gland malignancies. *Cancer* 2001;91:541-547. Available at: <http://www.ncbi.nlm.nih.gov/pubmed/11169936>.

685. Nakano K, Sato Y, Sasaki T, et al. Combination chemotherapy of carboplatin and paclitaxel for advanced/metastatic salivary gland carcinoma patients: differences in responses by different pathological diagnoses. *Acta Otolaryngol* 2016;136:948-951. Available at: <https://www.ncbi.nlm.nih.gov/pubmed/27094013>.

686. Laurie SA, Siu LL, Winkquist E, et al. A phase 2 study of platinum and gemcitabine in patients with advanced salivary gland cancer: a trial of the NCIC Clinical Trials Group. *Cancer* 2010;116:362-368. Available at: <https://www.ncbi.nlm.nih.gov/pubmed/19924794>.

687. Gilbert J, Li Y, Pinto HA, et al. Phase II trial of taxol in salivary gland malignancies (E1394): a trial of the Eastern Cooperative Oncology Group. *Head Neck* 2006;28:197-204. Available at: <http://www.ncbi.nlm.nih.gov/pubmed/16470745>.

688. Locati LD, Cavalieri S, Bergamini C, et al. Phase II trial with axitinib in recurrent and/or metastatic salivary gland cancers of the upper aerodigestive tract. *Head Neck* 2019;41:3670-3676. Available at: <https://www.ncbi.nlm.nih.gov/pubmed/31355973>.

689. Thomson DJ, Silva P, Denton K, et al. Phase II trial of sorafenib in advanced salivary adenoid cystic carcinoma of the head and neck. *Head Neck* 2015;37:182-187. Available at: <https://www.ncbi.nlm.nih.gov/pubmed/24346857>.

690. Chau NG, Hotte SJ, Chen EX, et al. A phase II study of sunitinib in recurrent and/or metastatic adenoid cystic carcinoma (ACC) of the salivary glands: current progress and challenges in evaluating molecularly targeted agents in ACC. *Ann Oncol* 2012;23:1562-1570. Available at: <https://www.ncbi.nlm.nih.gov/pubmed/22080184>.

691. Keam B, Kim SB, Shin SH, et al. Phase 2 study of dovitinib in patients with metastatic or unresectable adenoid cystic carcinoma. *Cancer* 2015;121:2612-2617. Available at: <https://www.ncbi.nlm.nih.gov/pubmed/25903089>.

692. Tchekmedyian V, Sherman EJ, Dunn L, et al. Phase II study of lenvatinib in patients with progressive, recurrent or metastatic adenoid cystic carcinoma. *J Clin Oncol* 2019;37:1529-1537. Available at: <https://www.ncbi.nlm.nih.gov/pubmed/30939095>.

693. Locati LD, Galbiati D, Calareso G, et al. Patients with adenoid cystic carcinomas of the salivary glands treated with lenvatinib: activity and quality of life. *Cancer* 2020;126:1888-1894. Available at: <https://www.ncbi.nlm.nih.gov/pubmed/32031693>.

694. Marcus DM, Marcus RP, Prabhu RS, et al. Rising incidence of mucosal melanoma of the head and neck in the United States. *J Skin Cancer* 2012;2012:231693. Available at: <http://www.ncbi.nlm.nih.gov/pubmed/23251803>.

695. McLaughlin CC, Wu XC, Jemal A, et al. Incidence of noncutaneous melanomas in the U.S. *Cancer* 2005;103:1000-1007. Available at: <http://www.ncbi.nlm.nih.gov/pubmed/15651058>.

696. Chang AE, Karnell LH, Menck HR. The National Cancer Data Base report on cutaneous and noncutaneous melanoma: a summary of 84,836 cases from the past decade. The American College of Surgeons Commission on Cancer and the American Cancer Society. *Cancer* 1998;83:1664-1678. Available at: <http://www.ncbi.nlm.nih.gov/pubmed/9781962>.

697. Bachar G, Loh KS, O'Sullivan B, et al. Mucosal melanomas of the head and neck: experience of the Princess Margaret Hospital. *Head Neck* 2008;30:1325-1331. Available at: <http://www.ncbi.nlm.nih.gov/pubmed/18704964>.

698. McLean N, Tighiouart M, Muller S. Primary mucosal melanoma of the head and neck. Comparison of clinical presentation and histopathologic features of oral and sinonasal melanoma. *Oral Oncol* 2008;44:1039-1046. Available at: <http://www.ncbi.nlm.nih.gov/pubmed/18396446>.

699. Patel SG, Prasad ML, Escrig M, et al. Primary mucosal malignant melanoma of the head and neck. *Head Neck* 2002;24:247-257. Available at: <http://www.ncbi.nlm.nih.gov/pubmed/11891956>.





700. Meleti M, Leemans CR, de Bree R, et al. Head and neck mucosal melanoma: experience with 42 patients, with emphasis on the role of postoperative radiotherapy. *Head Neck* 2008;30:1543-1551. Available at: <http://www.ncbi.nlm.nih.gov/pubmed/18704960>.

701. Ang KK, Peters LJ, Weber RS, et al. Postoperative radiotherapy for cutaneous melanoma of the head and neck region. *Int J Radiat Oncol Biol Phys* 1994;30:795-798. Available at: <http://www.ncbi.nlm.nih.gov/pubmed/7960981>.

702. Agrawal S, Kane JM, 3rd, Guadagnolo BA, et al. The benefits of adjuvant radiation therapy after therapeutic lymphadenectomy for clinically advanced, high-risk, lymph node-metastatic melanoma. *Cancer* 2009;115:5836-5844. Available at: <http://www.ncbi.nlm.nih.gov/pubmed/19701906>.

703. Douglas CM, Malik T, Swindell R, et al. Mucosal melanoma of the head and neck: radiotherapy or surgery? *J Otolaryngol Head Neck Surg* 2010;39:385-392. Available at: <http://www.ncbi.nlm.nih.gov/pubmed/20643003>.

704. Gavriel H, McArthur G, Sizeland A, Henderson M. Review: mucosal melanoma of the head and neck. *Melanoma Res* 2011;21:257-266. Available at: <http://www.ncbi.nlm.nih.gov/pubmed/21540752>.

705. Temam S, Mamelle G, Marandas P, et al. Postoperative radiotherapy for primary mucosal melanoma of the head and neck. *Cancer* 2005;103:313-319. Available at: <http://www.ncbi.nlm.nih.gov/pubmed/15578718>.

706. Burmeister BH, Henderson MA, Ainslie J, et al. Adjuvant radiotherapy versus observation alone for patients at risk of lymph-node field relapse after therapeutic lymphadenectomy for melanoma: a randomised trial. *Lancet Oncol* 2012;13:589-597. Available at: <http://www.ncbi.nlm.nih.gov/pubmed/22575589>.

707. Moore ES, Martin H. Melanoma of the upper respiratory tract and oral cavity. *Cancer* 1955;8:1167-1176. Available at: <http://www.ncbi.nlm.nih.gov/pubmed/13270234>.

708. Moreno MA, Roberts DB, Kupferman ME, et al. Mucosal melanoma of the nose and paranasal sinuses, a contemporary experience from the M. D. Anderson Cancer Center. *Cancer* 2010;116:2215-2223. Available at: <http://www.ncbi.nlm.nih.gov/pubmed/20198705>.

709. Benlyazid A, Thariat J, Temam S, et al. Postoperative radiotherapy in head and neck mucosal melanoma: a GETTEC study. *Arch Otolaryngol Head Neck Surg* 2010;136:1219-1225. Available at: <http://www.ncbi.nlm.nih.gov/pubmed/21173371>.

710. Saigal K, Weed DT, Reis IM, et al. Mucosal melanomas of the head and neck: the role of postoperative radiation therapy. *ISRN Oncol* 2012;2012:785131. Available at: <http://www.ncbi.nlm.nih.gov/pubmed/22577582>.

711. Owens JM, Roberts DB, Myers JN. The role of postoperative adjuvant radiation therapy in the treatment of mucosal melanomas of the head and neck region. *Arch Otolaryngol Head Neck Surg* 2003;129:864-868. Available at: <http://www.ncbi.nlm.nih.gov/pubmed/12925346>.

712. Gilligan D, Slevin NJ. Radical radiotherapy for 28 cases of mucosal melanoma in the nasal cavity and sinuses. *Br J Radiol* 1991;64:1147-1150. Available at: <http://www.ncbi.nlm.nih.gov/pubmed/1773274>.

713. Shibuya H, Takeda M, Matsumoto S, et al. The efficacy of radiation therapy for a malignant melanoma in the mucosa of the upper jaw: an analytic study. *Int J Radiat Oncol Biol Phys* 1993;25:35-39. Available at: <http://www.ncbi.nlm.nih.gov/pubmed/8416880>.

714. Wada H, Nemoto K, Ogawa Y, et al. A multi-institutional retrospective analysis of external radiotherapy for mucosal melanoma of the head and neck in Northern Japan. *Int J Radiat Oncol Biol Phys* 2004;59:495-500. Available at: <http://www.ncbi.nlm.nih.gov/pubmed/15145168>.

715. Bonnen MD, Ballo MT, Myers JN, et al. Elective radiotherapy provides regional control for patients with cutaneous melanoma of the head and neck. *Cancer* 2004;100:383-389. Available at: <http://www.ncbi.nlm.nih.gov/pubmed/14716775>.





716. Ballo MT, Bonnen MD, Garden AS, et al. Adjuvant irradiation for cervical lymph node metastases from melanoma. *Cancer* 2003;97:1789-1796. Available at: <http://www.ncbi.nlm.nih.gov/pubmed/12655537>.

717. Wu AJ, Gomez J, Zhung JE, et al. Radiotherapy after surgical resection for head and neck mucosal melanoma. *Am J Clin Oncol* 2010;33:281-285. Available at: <http://www.ncbi.nlm.nih.gov/pubmed/19823070>.

718. Anker CJ, Grossmann KF, Atkins MB, et al. Avoiding severe toxicity from combined BRAF inhibitor and radiation treatment: consensus guidelines from the Eastern Cooperative Oncology Group (ECOG). *Int J Radiat Oncol Biol Phys* 2016;95:632-646. Available at: <https://www.ncbi.nlm.nih.gov/pubmed/27131079>.

719. Seetharamu N, Ott PA, Pavlick AC. Mucosal melanomas: a case-based review of the literature. *Oncologist* 2010;15:772-781. Available at: <http://www.ncbi.nlm.nih.gov/pubmed/20571149>.

720. Narasimhan K, Kucuk O, Lin HS, et al. Sinonasal mucosal melanoma: a 13-year experience at a single institution. *Skull Base* 2009;19:255-262. Available at: <http://www.ncbi.nlm.nih.gov/pubmed/20046593>.

721. D'Angelo SP, Larkin J, Sosman JA, et al. Efficacy and safety of nivolumab alone or in combination with ipilimumab in patients with mucosal melanoma: a pooled analysis. *J Clin Oncol* 2017;35:226-235. Available at: <https://www.ncbi.nlm.nih.gov/pubmed/28056206>.

722. Hamid O, Robert C, Ribas A, et al. Antitumour activity of pembrolizumab in advanced mucosal melanoma: a post-hoc analysis of KEYNOTE-001, 002, 006. *Br J Cancer* 2018;119:670-674. Available at: <https://www.ncbi.nlm.nih.gov/pubmed/30202085>.

723. Wolchok JD, Chiarion-Sileni V, Gonzalez R, et al. Long-term outcomes with nivolumab plus ipilimumab or nivolumab alone versus ipilimumab in patients with advanced melanoma. *J Clin Oncol* 2022;40:127-137. Available at: <https://www.ncbi.nlm.nih.gov/pubmed/34818112>.

724. Shoushtari AN, Munhoz RR, Kuk D, et al. The efficacy of anti-PD-1 agents in acral and mucosal melanoma. *Cancer* 2016;122:3354-3362. Available at: <https://www.ncbi.nlm.nih.gov/pubmed/27533633>.

725. Klemen ND, Wang M, Rubinstein JC, et al. Survival after checkpoint inhibitors for metastatic acral, mucosal and uveal melanoma. *J Immunother Cancer* 2020;8:e000341. Available at: <https://www.ncbi.nlm.nih.gov/pubmed/32209601>.

726. Hodi FS, Corless CL, Giobbie-Hurder A, et al. Imatinib for melanomas harboring mutationally activated or amplified KIT arising on mucosal, acral, and chronically sun-damaged skin. *J Clin Oncol* 2013;31:3182-3190. Available at: <http://www.ncbi.nlm.nih.gov/pubmed/23775962>.

727. Guo J, Si L, Kong Y, et al. Phase II, open-label, single-arm trial of imatinib mesylate in patients with metastatic melanoma harboring c-Kit mutation or amplification. *J Clin Oncol* 2011;29:2904-2909. Available at: <http://www.ncbi.nlm.nih.gov/pubmed/21690468>.

728. Carvajal RD, Spencer SA, Lydiatt W. Mucosal melanoma: a clinically and biologically unique disease entity. *J Natl Compr Canc Netw* 2012;10:345-356. Available at: <http://www.ncbi.nlm.nih.gov/pubmed/22393195>.

729. Carvajal RD, Antonescu CR, Wolchok JD, et al. KIT as a therapeutic target in metastatic melanoma. *JAMA* 2011;305:2327-2334. Available at: <http://www.ncbi.nlm.nih.gov/pubmed/21642685>.

730. Torres-Cabala CA, Wang WL, Trent J, et al. Correlation between KIT expression and KIT mutation in melanoma: a study of 173 cases with emphasis on the acral-lentiginous/mucosal type. *Mod Pathol* 2009;22:1446-1456. Available at: <http://www.ncbi.nlm.nih.gov/pubmed/19718013>.

731. Curtin JA, Busam K, Pinkel D, Bastian BC. Somatic activation of KIT in distinct subtypes of melanoma. *J Clin Oncol* 2006;24:4340-4346. Available at: <http://www.ncbi.nlm.nih.gov/pubmed/16908931>.





732. Turri-Zanoni M, Medicina D, Lombardi D, et al. Sinonasal mucosal melanoma: Molecular profile and therapeutic implications from a series of 32 cases. *Head Neck* 2013;35:1066-1077. Available at: <http://www.ncbi.nlm.nih.gov/pubmed/22791410>.

733. Newell F, Kong Y, Wilmott JS, et al. Whole-genome landscape of mucosal melanoma reveals diverse drivers and therapeutic targets. *Nat Commun* 2019;10:3163. Available at: <https://www.ncbi.nlm.nih.gov/pubmed/31320640>.

734. Atkins MB, Lee SJ, Chmielowski B, et al. DREAMseq (Doublet, Randomized Evaluation in Advanced Melanoma Sequencing): a phase III trial—ECOG-ACRIN EA6134. *J Clin Oncol* 2021;39:356154-356154. Available at: https://ascopubs.org/doi/abs/10.1200/JCO.2021.39.36_suppl.356154.

735. Weber J, Mandala M, Del Vecchio M, et al. Adjuvant nivolumab versus ipilimumab in resected stage III or IV melanoma. *N Engl J Med* 2017;377:1824-1835. Available at: <https://www.ncbi.nlm.nih.gov/pubmed/28891423>.

736. Eggermont AMM, Blank CU, Mandala M, et al. Adjuvant pembrolizumab versus placebo in resected stage III melanoma (EORTC 1325-MG/KEYNOTE-054): distant metastasis-free survival results from a double-blind, randomised, controlled, phase 3 trial. *Lancet Oncol* 2021;22:643-654. Available at: <https://www.ncbi.nlm.nih.gov/pubmed/33857412>.

737. Eggermont AM, Chiarion-Sileni V, Grob JJ, et al. Adjuvant ipilimumab versus placebo after complete resection of high-risk stage III melanoma (EORTC 18071): a randomised, double-blind, phase 3 trial. *Lancet Oncol* 2015;16:522-530. Available at: <https://www.ncbi.nlm.nih.gov/pubmed/25840693>.

738. Lian B, Si L, Cui C, et al. Phase II randomized trial comparing high-dose IFN-alpha2b with temozolomide plus cisplatin as systemic adjuvant therapy for resected mucosal melanoma. *Clin Cancer Res* 2013;19:4488-4498. Available at: <https://www.ncbi.nlm.nih.gov/pubmed/23833309>.